

## ORIGINAL ARTICLE

# Role of $^{18}\text{F}$ -FDG-PET/CT in patients with differentiated thyroid cancer with biochemical incomplete or indeterminate response to treatment



Erika Abelleira, María Gabriela García Falcone, Fernanda Bueno, Fabián Pitoia\*

Division of Endocrinology, University of Buenos Aires, Argentina

Received 4 July 2019; accepted 2 February 2020

Available online 10 June 2020

### KEYWORDS

$^{18}\text{F}$ -FDG-PET/CT;  
Biochemical  
incomplete response;  
Indeterminate  
response;  
Differentiated  
thyroid cancer

### Abstract

**Objectives:** To assess the value of  $^{18}\text{F}$ -FDG-PET/CT for detecting recurrent/persistent disease in patients with biochemical incomplete (BIR) or indeterminate response (IR) and to assess the impact of  $^{18}\text{F}$ -FDG-PET/CT on the therapeutic management of these patients.

**Methods:** The study included patients with BIR, in whom  $^{18}\text{F}$ -FDG PET/CT was used within the diagnostic algorithm from our database. Patients with IR referred to our hospital with the  $^{18}\text{F}$ -FDG PET/CT already performed were also enrolled. All patients had neck ultrasonography with no structural changes. A change in therapeutic approach was defined as repeat surgery; administration of external beam radiotherapy; and/or the start of systemic therapy.

**Results:** Sixty patients (85% women) aged 18–86 years were enrolled in this retrospective study. Of these, 75% had BIR and 25% IR. Increased FDG uptake suggesting locoregional lesions was seen in 40% of patients. Sensitivity, specificity, and diagnostic accuracy of  $^{18}\text{F}$ -FDG PET/CT to detect local disease were 95%, 87.5% and 90% respectively. The therapeutic approach was modified in 50% of patients with locoregional lesions.

**Conclusions:** Our study confirmed that  $^{18}\text{F}$ -FDG-PET/CT is a useful tool for detecting locoregional recurrence in thyroid cancer patients with BIR or IR with conflicting findings in standard diagnostic procedures. In 50% of patients with locoregional lesions, there was an immediate change in the treatment approach.

© 2020 SEEN y SED. Published by Elsevier España, S.L.U. All rights reserved.

\* Corresponding author.

E-mail address: [fpitoia@intramed.net](mailto:fpitoia@intramed.net) (F. Pitoia).

**PALABRAS CLAVE**

<sup>18</sup>F-FDG-PET/TC;  
 Respuesta bioquímica  
 incompleta;  
 Respuesta  
 indeterminada;  
 Carcinoma  
 diferenciado de  
 tiroides

## Utilidad de la tomografía por emisión de positrones con <sup>18</sup>F-FDG (<sup>18</sup>F-FDG PET/TC) en pacientes con carcinoma diferenciado de tiroides con respuesta bioquímica incompleta o indeterminada

**Resumen**

**Objetivos:** Evaluar la utilidad de la tomografía por emisión de positrones con <sup>18</sup>F-FDG (<sup>18</sup>F-FDG PET/TC) para detectar enfermedad recurrente o persistente en pacientes con respuesta bioquímica incompleta (RBI) o respuesta indeterminada (RI), y evaluar el impacto de los resultados del PET/TC en el manejo terapéutico de estos pacientes.

**Métodos:** Se incluyeron pacientes con RBI, en los cuales el PET/TC fue utilizado en el algoritmo diagnóstico durante el seguimiento, y además pacientes con RI referidos a nuestro hospital con el estudio realizado. Todos los pacientes presentaban ecografía de cuello sin evidencia de alteraciones estructurales. Se consideró como cambio en el enfoque terapéutico a: 1) realización de nuevas cirugías, 2) administración de radioterapia externa, y/o 3) inicio de terapia sistémica.

**Resultados:** Sesenta pacientes con edad entre 16 a 86 años fueron incluidos retrospectivamente (85% mujeres), el 75% con RBI y el 25% con RI. En el 40% de los pacientes el PET/TC evidenciaron lesiones locorregionales. La sensibilidad, la especificidad y la precisión diagnóstica del PET/TC para detectar enfermedad locorregional fue del 95, 87,5 y 90%, respectivamente. En el 50% de los pacientes con enfermedad locorregional los resultados del PET/TC determinaron un cambio en la conducta terapéutica.

**Conclusiones:** Nuestro estudio demostró que el PET/TC es una herramienta útil en la detección de enfermedad locorregional recurrente o persistente en pacientes con cáncer de tiroides con RBI o RI durante el seguimiento con hallazgos contradictorios en los métodos diagnósticos estándares. En el 50% de los casos con lesiones locorregionales hubo un cambio inmediato en el enfoque terapéutico.

© 2020 SEEN y SED. Publicado por Elsevier España, S.L.U. Todos los derechos reservados.

**Introduction**

Differentiated thyroid cancer (DTC) is generally characterized by good prognosis and low disease-specific mortality.<sup>1,2</sup> The therapeutic approach and follow-up of patients with DTC is currently individualized according to the risk of recurrence (RR). The presence of a structural incomplete response to therapy (SIR) can be observed in 2–75% of patients with DTC<sup>3</sup> and it is usually related to the initial risk of recurrence, and to the dynamic risk assessment performed during the long-term follow-up.<sup>4–6</sup> The frequency of SIR in patients with an initial indeterminate response (IR) has been reported to be around 13–20% over 10 years of follow-up.<sup>4,5</sup> On the other hand, several series have demonstrated that 8–17% of patients with a biochemical incomplete response (BIR) may develop structurally identifiable disease over 5–10 years of follow-up.<sup>4,7–9</sup>

In these patients, it is important to characterize the presence of structural lesions with morphologic imaging methodology to plan a strategic therapeutic approach. These studies may include neck ultrasonography (US), systemic computed tomography (CT), magnetic resonance imaging (MRI), nuclear imaging procedures, such as whole-body scan after a diagnostic or therapeutic radioiodine dose, and/or the use of positron emission tomography/computed tomography using fluorine-18 fluorodeoxyglucose (<sup>18</sup>F-FDG-PET/CT scan).

The <sup>18</sup>F-FDG-PET/CT scan has been used with high sensitivity and specificity in the diagnosis of local recurrences and distant metastases when other imaging methods were negative in the presence of a BIR.<sup>10,11</sup> Additionally, since the <sup>18</sup>F-FDG-PET/CT may reflect disease aggressiveness, it can also provide information about the long-term outcome.<sup>12,13</sup> Therefore, the findings provided by this imaging methodology might modify the therapeutic approach in up to 30% of patients.<sup>14–16</sup>

The aims of this study were: to evaluate the usefulness of <sup>18</sup>F-FDG-PET/CT to detect recurrent/persistent disease in patients with BIR or IR at some point during the follow-up; and to evaluate the impact of <sup>18</sup>F-FDG-PET/CT on patient's management strategies.

**Methods****Data source and study population**

We retrospectively reviewed our database containing 790 files records of patients with DTC who were followed-up from January 2001 to February 2018 in the Division of Endocrinology, Hospital de Clínicas-University of Buenos Aires. We included 60 patients submitted to total thyroidectomy and remnant ablation, who had a biochemical incomplete response at some point during the follow-up, in whom the <sup>18</sup>F-FDG-PET/CT was used within the diagnostic

algorithm to determine the presence of structural disease. We performed <sup>18</sup>F-FDG-PET/CT in patients with conflicting results, that is, patients with biochemical incomplete response with increasing serum Tg or TgAb during the follow-up.

We also included in the analysis, those patients with indeterminate response who was referred to our hospital with the <sup>18</sup>F-FDG-PET/CT already performed, requested by another physician. To be included, patients had to present a minimum follow-up of 12 months after the evaluation with an <sup>18</sup>F-FDG-PET/CT to assess the outcome after the performance of this imaging procedure. All patients with ultrasonographically suspicious lymph nodes were excluded from the study, therefore the total cohort had a cervical ultrasound without findings.

Each patient was stratified using the eighth edition of the American Joint Committee on Cancer/International Union against Cancer (AJCC/UICC) staging system and the risk of recurrence was assessed by using the modified 2015 American Thyroid Association risk stratification system (low, intermediate or high).<sup>3,17</sup> The response to therapy was evaluated in the first 12 months and at the end of follow-up, based on serum thyroglobulin determinations, neck ultrasound (US), diagnostic or post radioiodine dose whole body scanning and appropriate additional functional and cross-sectional imaging according to what it is suggested by the ATA guidelines.<sup>3</sup> An excellent response to therapy was defined as a suppressed Tg < 0.2 ng/ml or stimulated Tg < 1 ng/ml in the absence of anti-thyroglobulin antibodies, with a normal post-operative neck US. The biochemical incomplete response was defined as a suppressed Tg > 1 ng/ml or stimulated Tg > 10 ng/ml or increasing TgAb levels in the absence of localizable disease. Indeterminate response was defined as a non-stimulated Tg < 1 ng/ml or stimulated Tg of 1–10 ng/ml or stable or declining TgAb levels with nonspecific structural findings. Patients with persistent or newly identified locoregional or distant metastases with or without abnormal Tg or TgAb were classified as having structural incomplete response.<sup>3</sup>

Our ablation protocol used fixed radioiodine activities based on the extent of the initial disease. Therapeutic doses of <sup>131</sup>I ranged from 3.7 to 7.4 GBq (100–200 mCi <sup>131</sup>I). Even though in our Hospital we began to apply the ATA guidelines from 2008, the group of low risk patients included in this study received radioiodine remnant ablation with high doses in other centers, and then they were referred to our Hospital.

A low iodine diet was prescribed from two weeks before radioiodine administration through two days afterwards. In 92% with thyroid hormonal withdrawal (THW) at least 3 weeks, starting from thyroidectomy, and in only 8% after recombinant human thyrotrophin (rhTSH) administration (exogenous stimulation). The election of one or another methodology for preparation for remnant ablation usually was related to the reimbursement that each patient has in Argentina for rhTSH, according to his or her health insurance. Radioiodine was administered following that interval, in all cases with TSH levels above 50 mIU/L. A post-therapy scan (WBS) was performed 5–7 days after therapeutic RAI administration.

After ablation, all patients were kept on a suppressed thyrotrophin (TSH) level until January 2008 when all patients

received thyroid hormone therapy according to the Latin American Thyroid Society recommendations for each risk of recurrence group (target TSH: <0.1 mIU/L for intermediate risk; 0.4–1 mIU/L for low risk; and thyroid hormone replacement for very low risk LATS classification.<sup>18</sup> From January 2008 until inclusion all patients received hormonal therapy to keep a TSH level according to the risk of recurrence and response to therapy during the follow up according to what was suggested by the American Thyroid Association guidelines.<sup>3</sup>

A change of the therapeutic approach was defined as: (i) new surgery/surgeries; (ii) administration of external beam radiotherapy; and/or (iii) initiation of systemic therapy determined by the findings detected by the <sup>18</sup>F-FDG-PET/CT.

### Serum thyroglobulin and anti-thyroglobulin antibodies measurement

Serum Tg and TgAb were assessed in one of two reference laboratories using either of two commercial immunometric assays and the same assay was used throughout a patient's follow-up. Serum Tg level was measured by Elecsys Tg Electrochemiluminescence Immunoassay (Roche Diagnostics GmbH, Mannheim, Germany), and the Immulite 2000 Tg Chemiluminescence Assay (Siemens Corp., Los Angeles, CA, USA). The functional sensitivities of both methods were 0.1 ng/ml and 0.3 ng/ml, respectively.

TgAb assays comprised the Elecsys Anti-Tg Electrochemiluminescence Immunoassay (RSR Ltd., Pentwyn, Cardiff, UK), or the Immulite 2000 Anti-TG Ab chemiluminescent immunometric assay method (Siemens). The serum TgAb level was considered positive when it was 20 IU/ml or greater, in accord with the manufacturer's recommendations.

### Neck ultrasonography

Thyroid ultrasonography was performed by experienced sonographers in the outpatient clinic using a 13-MHz linear transducer. Ultrasonographically suspicious nodes >10 mm in diameter underwent fine-needle aspiration biopsy (FNAB) for cytology with Tg measurement in the needle washout fluid.

### Additional conventional imaging procedures

Additional conventional imaging procedures performed for suspicious lesions regarding metastasis or recurrence included: high resolution computed tomography ( $n=12$ , 20%), and bone scintigraphy ( $n=6$ , 10%) without positive findings. Twenty-five percent of patients with negative CT had positive findings on <sup>18</sup>F-FDG-PET/CT. Only one patient had a negative diagnostic whole-body scan (5mCi <sup>131</sup>I).

### <sup>18</sup>F-FDG-PET/CT technique

Positron emission tomography combined with computed tomography were obtained with a Gemini Philips scanner with 16 rows of detectors. Each patient fasted for at least 6 h before an intravenous administration of fluorine-18

fluorodeoxyglucose (0.11 mCi/kg). Blood glucose levels lower than 200 mg/dL. Whole-body PET and CT images were performed 60 min after marker injection. PET images were obtained from the base of the skull to half of the thighs, with an acquisition time of 3 min per bed position. The reconstruction was made in 3 basic planes after correction for attenuation based on CT examination. CT scan was acquired with a Survey of 90 kVp and 20 mAs. A full-body acquisition with 120 kVp, 250 mAs and a high-resolution thorax acquisition of 120 kVp, 200 mAs with images reconstructed every 5 and 1 mm, respectively.

Maximum standardized uptake value (SUVmax) was the semi-quantitative PET/CT parameter used in the study. It was calculated according to a standard protocol on a dedicated workstation. Maximum standardized uptake value corrected for body weight was computed by standard methods from the activity at the most intense voxel in three-dimensional tumor regions from the transaxial whole-body slices on attenuation-corrected PET/CT images. Transaxial, sagittal, and coronal images were shown on a computer display monitor. A visually abnormal focus of  $^{18}\text{F}$ -FDG accumulation was defined as a focal uptake relatively higher than that of the surrounding tissue with no similar activity seen in the contralateral side of the body indicative of metastasis/recurrence reinforced by the related CT findings.

Positron emission tomography and neck CT findings were compared with the histopathological examination results if the lesions were surgically removed or biopsied. If those lesions detected by  $^{18}\text{F}$ -FDG PET/CT were confirmed by histopathology by surgery or biopsy, the findings provided by the  $^{18}\text{F}$ -FDG-PET/CT were classified as true-positive. If recurrence was excluded by histopathological examination in patients with positive lesions on  $^{18}\text{F}$ -FDG PET/CT and neck CT, the imaging findings were classified as false-positive results. In the case that recurrence was confirmed by histopathological examinations in patients with negative  $^{18}\text{F}$ -FDG PET/CT, the classification of these findings was defined as false-negative results. Finally, negative  $^{18}\text{F}$ -FDG PET/CT in patients with negative histopathological examination was classified as true-negative results.

In the last 10 years, we performed the  $^{18}\text{F}$ -FDG-PET/CT under suppressed TSH, based on evidence of an uncertain clinical benefit of performing  $^{18}\text{F}$ -FDG PET/CT under stimulated TSH. Twenty-seven percent ( $n = 16$ ) of  $^{18}\text{F}$ -FDG-PET/CT was done under TSH stimulation, in 44% after recombinant human thyrotrophin (rhTSH) administration (exogenous stimulation), whereas in the remaining 56% after THW. Of these 16 patients in whom  $^{18}\text{F}$ -FDG PET/CT was performed under stimulated TSH, 5 with an IR referred to our center, and the study was performed before the new methodological approach in 11 patients with a BIR.

## Statistical analysis

Epidemiological data are presented as the mean  $\pm$  SEM, with median and range when appropriate. For categorical variables, the number and percentage of patients and/or scans was calculated within each category. The diagnostic capacity of the  $^{18}\text{F}$ -FDG-PET/CT to identify (regional and distant) metastasis was estimated. The crude estimations were adjusted by TSH value (with and without stimulation)

and thyroglobulin levels ( $\geq$  and  $<10$  ng/ml). The categorical variables were compared by Pearson Chi-square and Fisher exact tests.  $P < 0.05$  was used to statistical significance. For each instance, the likelihood ratio (ratio between sensitivity and false positive) and their respective 95% confidence intervals were estimated, checking the statistical significance with the overlapping range width. Receiver operating characteristic (ROC) curve analysis was used to define the SUVmax as a predictor of structural disease. The area under the curve (AUC) was mentioned with the best cut-off estimated.

## Results

Sixty patients (85% women) aged 18–86 years (median 50 years), were enrolled in this retrospective study. Based on the risk of recurrence classification, 17%, 38%, and 40% were low risk, intermediate risk, and high risk, respectively.<sup>3</sup> Seventy-five percent of included patients had a BIR and 25% an IR when the  $^{18}\text{F}$ -FDG-PET/CT was performed.

Baseline characteristics of included patients can be observed in Table 1.

Increased  $^{18}\text{F}$ FDG uptake suspicious for locoregional lesions was observed in 24 (40%) of the patients, while in the remaining 36 patients had no pathological  $^{18}\text{F}$ FDG uptake. The distribution of the lesions in the former 24 patients was as follows: cervical and mediastinal lymphatic nodes in 18 patients, thyroid bed in 4 patients and, thyroid bed together with cervical lymph nodes in 2 cases. The median size of the diagnosed lymph nodes was 13 mm (range 7–23 mm) with a mean SUVmax of 7.18 ( $\pm$  4.94). In 14 of these 24 patients with positive  $^{18}\text{F}$ -FDG-PET/CT results, the final diagnosis was made by histopathological examination and in 5 patients, the diagnosis of locoregional recurrence was determined during clinical follow-up. The remaining 5 patients were considered as false positive (three patients had negative fine-needle aspiration biopsy of cervical lymph nodes and in two patients the cervical lymph nodes disappeared during the follow-up). The therapeutic approach was modified based on  $^{18}\text{F}$ -FDG-PET/CT findings in half of the patients with locoregional lesions (in 46% surgical intervention and 4% the use of external beam radiotherapy was indicated).

Initially, distant metastases detected by the  $^{18}\text{F}$ -FDG-PET/CT were in lungs ( $n = 5$ ) and in bone ( $n = 1$ ). Of the 5 patients with lung metastases, 1 patient had positive  $^{18}\text{F}$ FDG uptake (SUV max 4.5) and 4 patients had small pulmonary nodules ( $<1$  cm) detected by the CT scan procedure without any  $^{18}\text{F}$ FDG uptake. One patient developed progressive disease, and sorafenib 800 mg/day was then prescribed. We inferred that this patient did not have FDG uptake due to the size of the pulmonary nodules which were below the resolution of  $^{18}\text{F}$ -FDG-PET/CT. In the remaining 3 patients, the pulmonary nodules disappeared during the follow-up, and they were considered as a false positive result. One patient had a bone uptake, only one focus (L1 vertebrae, SUVmax 3.4), with negative additional images (MRI and bone scintigraphy). Therefore, it was also considered as a false positive result. This patient had had a spinal trauma 5 years before.

Finally, the prevalence of distant metastases detected by  $^{18}\text{F}$ -FDG-PET/CT was 3.3% ( $n = 2$ , lung localization). Those two patients had also locoregional lesions.

**Table 1** Baseline characteristics (n = 60).

<b>Sex (n, %)</b>	
Female	53 (88%)
Male	7 (12%)
<b>Age (years)</b>	
Mean (SD)	50 (± 15)
<b>Histology and variant (n, %)</b>	
Classic PTC	43 (72%)
Follicular PTC	11 (19%)
Oncocytic variant PTC	2 (3%)
Tall cell >40%	2 (3%)
Follicular thyroid cancer	2 (3%)
<b>Stage at diagnosis (n, %)</b>	
I	39 (65%)
II	12 (20%)
III	3 (5%)
IV	3 (5%)
Unknown	3 (5%)
<b>Initial risk of recurrence (n, %)</b>	
Low	10 (17%)
Intermediate	23 (38%)
High	24 (40%)
Unknown	3 (5%)
<b>Cumulative radioiodine dose (mCi)</b>	
Mean (SD)	304 (± 288)
<b>Response to treatment when the <sup>18</sup>F-FDG PET/CT was performed (n, %)</b>	
Biochemical Incomplete	45 (75%)
Tg	40 (89%)
TgAb	5 (11%)
Indeterminate	15 (25%)
Tg	5 (33%)
TgAb	10 (67%)
<b>TSH when the <sup>18</sup>F-FDG PET/CT was performed (n, %)</b>	
Suppressed TSH	44 (73%)
Stimulated TSH	16 (27%)
THW	9 (56%)
rhTSH	7 (44%)
<b>Time of follow-up (years)</b>	
Median (range)	3 (1–13)

SD: standard deviation; DTC: differentiated thyroid cancer; Tg: thyroglobulin; TgAb: anti-thyroglobulin antibodies; TSH: thyrotropin; THW: thyroid hormone withdrawal; rhTSH: recombinant human thyrotropin.

The only variable that was statistically significant when comparing positive and negative <sup>18</sup>F-FDG-PET/CT was age at diagnosis of DTC, patients with negative <sup>18</sup>F-FDG-PET/CT were younger than those patients with positive ( $p=0.004$ ). There were no statistically significant differences considering gender ( $p=0.92$ ), initial lymph node dissection ( $p=0.574$ ), histology ( $p=0.05$ ) or PCT histological variant ( $p=0.694$ ), multicentricity ( $p=0.141$ ), bilateral disease ( $p=0.179$ ), presence of thyroiditis ( $p=0.35$ ), capsular invasion ( $p=0.189$ ), tumor diameter ( $p=0.2883$ ), extrathyroidal invasion ( $p=0.109$ ), BIR and IR ( $p=0.086$ ).

**Table 2** Sensitivity, specificity, and diagnostic accuracy of <sup>18</sup>F-FDG PET/CT in patients with locoregional disease.

	Locoregional disease
Sensitivity	95%
Specificity	87.5%
False positive	12.5%
False negative	5%
True positive	79.2%
True negative	97.2%
Accuracy	90%

The diagnostic values (sensitivity, specificity, and diagnostic accuracy) of the <sup>18</sup>F-FDG-PET/CT to detect locoregional disease were calculated as follows: 95%, 87.5% and 90%, respectively (Table 2).

The sensitivity of <sup>18</sup>F-FDG-PET/CT carried out under TSH suppression was 93.3%, while when the examination was performed after TSH stimulation, it was 100% ( $p=0.90$ ). When the <sup>18</sup>F-FDG-PET/CT was done after TSH stimulation, its sensitivity did not differ significantly considering the way TSH stimulation was performed (endogenous or exogenous). The specificity was similar independently of the serum TSH levels at the time of the performance of the <sup>18</sup>F-FDG-PET/CT. We found no significant differences in the diagnostic performance of <sup>18</sup>F-FDG-PET/CT when done with or without TSH stimulation (Table 3).

### Diagnostic accuracy of <sup>18</sup>F-FDG-PET/CT and serum thyroglobulin levels

The cut-off value of serum Tg level that carried to the indication of <sup>18</sup>F-FDG-PET/CT influenced its sensitivity. We compared the sensitivity, specificity, and accuracy of <sup>18</sup>F-FDG-PET/CT for different thyroglobulin levels under hormonal therapy: (i) 1–10 ng/ml and (ii) >10 ng/ml. The sensitivity was 83% in patients with Tg levels under thyroid hormone therapy between 1 and 10 ng/ml and 100% for those with Tg levels >10 ng/ml ( $p=0.19$ ) (Table 4).

On the other hand, the PET/CT was not useful to identify structural disease in patients with indeterminate response defined by thyroglobulin levels (non-stimulated Tg < 1 ng/mL or stimulated Tg < 10 ng/mL). The <sup>18</sup>F-FDG-PET/CT was negative in 100% of patients with suppressed thyroglobulin levels <1 ng/mL, and in 80% with stimulated thyroglobulin levels between 1 and 10 ng/mL.

The median stimulated Tg levels in patients with and without structural disease were 119 ng/ml (range 14–288 ng/ml) and 10.2 ng/ml (2–53 ng/ml), respectively ( $p=0.03$ ). On the other hand, the median suppressed Tg level was 15 ng/mL (range 2.5–788 ng/mL) in patients with a structural disease, and 4.05 ng/ml (range 0.9–231) in patients without a structural disease ( $p=0.41$ ).

### Diagnostic accuracy of <sup>18</sup>F-FDG-PET/CT and serum anti-thyroglobulin antibodies

Of the entire cohort, 15 patients had positive anti-thyroglobulin antibodies. Three patients (20%) had positive

**Table 3** Diagnostic yield in relation to TSH levels at the time of  $^{18}\text{F}$ -FDG-PET/CT.

Variables	Stimulated TSH(n = 16)	Supressed TSH(n = 44)	<i>p</i>
Positive (n, %)	7 (43%)	17 (39%)	0.77
Negative (n, %)	9 (56%)	27 (61%)	0.72
True positive (n, %)	5 (26%)	14 (32%)	0.655
True negative (n, %)	9 (47%)	26 (59%)	0.407
False positive (n, %)	2 (12.5%)	3 (7%)	0.49
False negative (n, %)	0	1 (2%)	0.68
Sensitivity (%)	100%	93.3%	0.90 NS
Specificity (%)	81.8%	89.7%	0.50 NS
PPV (%)	71.4%	82.3%	0.55 NS
NPV (%)	100%	96.3%	0.55 NS
Accuracy (%)	87.5%	90.9%	0.69 NS
Management change (%)	25%	20%	0.67 NS

PPV: positive predictive value; NPV: negative predictive value; NS: not significant.

**Table 4** Diagnostic performance of  $^{18}\text{F}$ -FDG PET/CT for different thyroglobulin levels under hormonal therapy.

Variables	Tg 1–10 ng/ml(n = 15)	Tg > 10 ng/ml(n = 9)	<i>p</i>
Positive (n, %)	5 (33%)	6 (66%)	0.11
Negative (n, %)	10 (66%)	3 (33%)	0.11
True-positive (n)	5 (33%)	6 (66%)	0.11
True-negative (n)	9 (60%)	3 (33%)	0.20
False negative (n)	1 (6%)	0	0.42
Sensitivity (%)	83%	100%	0.19
Specificity (%)	100%	100%	1
PPV (%)	100%	100%	1
NPV (%)	90%	100%	0.32
Accuracy (%)	93%	100%	0.41

PPV: positive predictive value; NPV: negative predictive value.

$^{18}\text{F}$ -FDG-PET/CT findings, with a sensitivity of 100% and a specificity of 91%.

### Standardized uptake value (SUV) as a predictor of structural disease

Mean SUVmax value was 7.18 (median: 6.3, range: 2–19). The ROC curve for SUVmax can be observed in Fig. 1. A cutoff value of 3.2 for SUVmax was able to detect metastasis/recurrence locoregional with a sensitivity of 63% and a specificity of 95%.

### Discussion

$^{18}\text{F}$ -fluorodeoxyglucose is a glucose analog that provides unique information about the glucose metabolism of normal or abnormal tissues.<sup>19</sup> Due to the increased glucose metabolism of malignant cells,  $^{18}\text{F}$ FDG uptake is frequently increased. Thus, positron emission tomography performed with  $^{18}\text{F}$ FDG is a commonly used imaging methodology for various tumors.<sup>19</sup>  $^{18}\text{F}$ -FDG-PET/CT could be considered as an additional image procedure in patients with DTC and elevated serum Tg level (> 10 ng/ml) and negative  $^{131}\text{I}$  whole-body scans (WBS).<sup>3,18</sup> FDG uptake is a negative predictive factor for therapeutic response to radioactive iodine in metastatic DTC, and it is also an independent prognostic

factor for survival.<sup>12,13</sup> Lesions with high  $^{18}\text{F}$ FDG uptake (standardized uptake value) may be more aggressive and should be targeted for therapy or followed-up closely.<sup>12,13</sup>

In our investigation,  $^{18}\text{F}$ -FDG-PET/CT had a sensitivity of 95% and a specificity of 87.5% to detect locoregional disease similar to other reported studies<sup>20,21</sup> and changed the therapeutic approach in 50% of our patients. The rate of false positive was 12.5%.

There were controversial reports about the need of performing the  $^{18}\text{F}$ -FDG-PET/CT after TSH stimulation. Wang et al. did not report any improvement in the detection of DTC foci after TSH stimulation.<sup>22</sup> However, Moog et al. suggested to carry out  $^{18}\text{F}$ -FDG-PET/CT after TSH stimulation, proposing that glucose uptake by DTC cells would depend on serum TSH concentration.<sup>23</sup> Additionally, Leboulleux et al. found that the detection of more DTC foci was observed after rhTSH stimulation.<sup>24</sup> However, the clinical benefit of identifying these additional small foci remains to be proven.<sup>24</sup> In our study, TSH stimulation did not improve the sensitivity of  $^{18}\text{F}$ -FDG-PET/CT.

On the other side, there is no consensus on the cut-off value of the Tg level that characterizes sufficient diagnostic accuracy of  $^{18}\text{F}$ -FDG-PET/CT to detect recurrences or metastases. Some authors recommend that, to obtain a benefit from this image study, the Tg level should be higher than 10ng/ml, measured under TSH suppression,<sup>25–26</sup> whereas others among them ATA guidelines recommend that



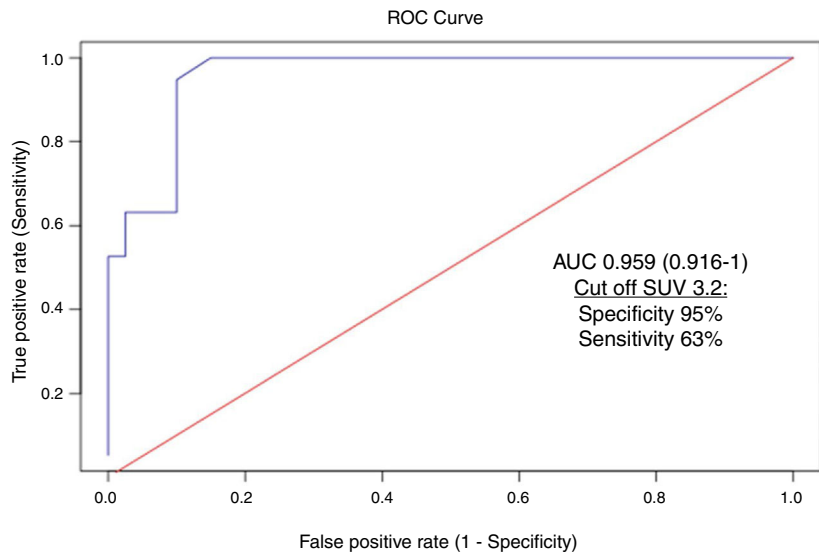

**Figure 1** Standardized uptake value (SUV) as a predictor of structural disease.

a stimulated Tg level higher than 10ng/ml may be sufficient to determine the indication of an  $^{18}\text{F}$ -FDG-PET/CT.<sup>3</sup> In patients with a stimulated Tg level < 10ng/mL, the sensitivity of  $^{18}\text{F}$ -FDG-PET/CT is generally low, ranging from <10 to 30%.<sup>3</sup> However, some authors showed higher sensitivity rates with Tg levels < 10 ng/mL.<sup>27–29</sup> Moreover, Giovanella et al. determined that the best Tg threshold for the selection of patients who should undergo  $^{18}\text{F}$ -FDG-PET/CT in clinical practice was 4.6 ng/ml under thyroid hormone therapy.<sup>28</sup> Given these findings, it appears that the cut-off value of the Tg level has not been established yet. We evaluated the cut-off value under TSH suppression, is that in 73% of the cohort the Tg measurement was carried out under hormonal therapy. The sensitivity of  $^{18}\text{F}$ -FDG-PET/CT was 83% in patients with non-stimulated Tg levels between 1 and 10 ng/ml and 100% with Tg levels higher than 10 ng/ml.

Furthermore, in our study, the  $^{18}\text{F}$ -FDG-PET/CT was not useful to identify structural disease in patients with indeterminate response defined by thyroglobulin levels (non-stimulated Tg < 1 ng/mL or stimulated Tg < 10 ng/mL). As mentioned previously we included these patients who were referred to our hospital with the  $^{18}\text{F}$ -FDG-PET/CT already performed, requested by another physician.

On the other hand, in patients with persistent anti-thyroglobulin antibodies, the level of serum Tg cannot be reliably assessed and  $^{18}\text{F}$ -FDG-PET/CT might help to localize structural disease. In our study,  $^{18}\text{F}$ -FDG-PET/CT detected recurrence/metastasis in 20% of these patients. We found a sensitivity of 100% and a specificity of 91% like other reports.<sup>30–33</sup>

Additionally, we found that the ideal cut-off value for SUVmax to detect structural disease was of 3.2, with a sensitivity of 63% and a specificity of 95%.

## Conclusion

Our study confirmed that  $^{18}\text{F}$ -FDG-PET/CT is a useful tool in the detection of recurrences in patients with DTC with conflicting results of standard imaging procedures. The sensitivity of  $^{18}\text{F}$ -FDG-PET/CT was high for detecting locore-

gional lesions and it helped to change the immediate therapeutic approach in half of our patients with locoregional lesions and in 20% of all included patients. Despite this, the location of metastatic tissue by itself is an element to be taken into consideration for individualized follow-up and future therapeutic alternatives. However, this method had a low sensitivity for detecting structural disease in patients with an indeterminate response.

## Conflict of interest

The authors declare that they have no conflict of interest.

## Ethical approval

The study was approved by the Institutional Review Board.

## Informed consent

Informed consent was obtained from all individual participants included in the study.

## References

1. Tubiana M, Schlumberger M, Rougier P, Laplanche A, Benhamou E, Gardet P, et al. Long-term results and prognostic factors in patients with differentiated thyroid carcinoma. *Cancer*. 1985;55:794–804.
2. DeGroot LJ, Kaplan EL, Mc Cormick M, Straus FH. Natural history, treatment, and course of papillary thyroid carcinoma. *J Clin Endocrinol Metabol*. 1990;71:414–24.
3. Haugen BR, Alexander EK, Bible KC, Doherty G, Mandel SJ, Nikiforov YE, et al. 2015 American Thyroid Association Management Guidelines for Adult Patients with Thyroid Nodules and Differentiated Thyroid Cancer: The American Thyroid Association Guidelines Task Force on Thyroid Nodules and Differentiated Thyroid Cancer. *Thyroid*. 2016;26:1–133.
4. Tuttle RM, Tala H, Shah J, Leboeuf R, Ghossein R, Gonen M, et al. Estimating risk of recurrence in differentiated thyroid cancer after total thyroidectomy and radioactive iodine rem-

- nant ablation: using response to therapy variables to modify the initial risk estimates predicted by the new American Thyroid Association staging system. *Thyroid*. 2010;20:1341–9.
5. Castagna MG, Maino F, Cipri C, Belardini V, Theodoropoulou A, Cevenini G, et al. Delayed risk stratification, to include the response to initial treatment (surgery and radioiodine ablation), has better outcome predictivity in differentiated thyroid cancer patients. *Eur J Endocrinol*. 2011;165:441–6.
  6. Pitoia F, Jerkovich F, Urciuoli C, Schmidt A, Abelleira E, Bueno F, et al. Implementing the modified 2009 American Thyroid Association Risk Stratification System in thyroid cancer patients with low and intermediate risk of recurrence. *Thyroid*. 2015;25:1235–42.
  7. Vaisman F, Momesso D, Bulzico DA, Pessoa CH, Dias F, Corbo R, et al. Spontaneous remission in thyroid cancer patients after biochemical incomplete response to initial therapy. *Clin Endocrinol (Oxf)*. 2012;77:132–8.
  8. Vaisman F, Tala H, Grewal R, Tuttle RM. In differentiated thyroid cancer, an incomplete structural response to therapy is associated with significantly worse clinical outcomes than only an incomplete thyroglobulin response. *Thyroid*. 2011;21:1317–22.
  9. Pitoia F, Abelleira E, Tala H, Bueno F, Urciuoli C, Cross G. Biochemical persistence in thyroid cancer: is there anything to worry about? *Endocrine*. 2014;46:532–7.
  10. Leboulleux S, Schroeder PR, Schlumberger M, Ladenson PW. The role of PET in follow-up of patients treated for differentiated epithelial thyroid cancers. *Nat Clin Pract Endocrinol Metab*. 2007;3:112–21.
  11. Haslerud T, Brauckhoff K, Reisæter L, Küfner-Lein R, Heinecke A, Varhaug JE, et al. F18-FDG-PET for recurrent differentiated thyroid cancer: a systematic meta-analysis. *Acta Radiol*. 2016;57:1193–200.
  12. Robbins RJ, Wan Q, Grewal RK, Reibke R, Gonen M, Strauss HW, et al. Real-time prognosis for metastatic thyroid carcinoma based on 2-[18F] fluoro-2-deoxy-D-glucose-positron emission tomography scanning. *J Clin Endocrinol Metab*. 2006;91:498–505.
  13. Deandreis D, Al Ghuzlan A, Leboulleux S, Lacroix L, Garsi JP, Talbot M, et al. Do histological, immunohistochemical, and metabolic (radioiodine and fluorodeoxyglucose uptakes) patterns of metastatic thyroid cancer correlate with patient outcome? *Endocr Relat Cancer*. 2011;18:159–69.
  14. Palmedo H, Bucerius J, Joe A, Strunk H, Hortling N, Meyka S, et al. Integrated PET/CT in differentiated thyroid cancer Diagnostic Accuracy and Impact on Patient Management. *J Nucl Med*. 2006;47:616–24.
  15. Nahas Z, Goldenberg D, Fakhry C, Ewertz M, Zeiger M, Ladenson PW, et al. The role of positron emission tomography/computed tomography in the management of recurrent papillary thyroid carcinoma. *Laryngoscope*. 2005;115:237–43.
  16. Helal BO, Merlet P, Toubert ME, Franc B, Schwartz C, Gauthier-Koeslnikov H, et al. Clinical impact of (18) F-FDG PET in thyroid carcinoma patients with elevated thyroglobulin levels and negative (131) I scanning results after therapy. *J Nucl Med*. 2001;42:1464–9.
  17. Amin MB, Edge S, Greene F, Byrd DR, Brookland RK, Washington MK, et al., editors. *AJCC cancer staging manual*. 8th ed. New York: Springer; 2017.
  18. Pitoia F, Ward L, Wohllk N, Friguglietti C, Tomimori E, Gauna A, et al. Recommendations of the Latin American Thyroid Society on diagnosis and management of differentiated thyroid cancer. *Arq Bras Endocrinol Metabol*. 2009;53:884–7.
  19. Almuhaideb A, Papatheanasiou N, Bomanji J. 18F-FDG PET/CT imaging in oncology. *Ann Saudi Med*. 2011;31:3–13.
  20. Lu CZ, Cao SS, Wang W, Liu J, Fu N, Lu F. Usefulness of PET/CT in the diagnosis of recurrent or metastasized differentiated thyroid carcinoma. *Oncol Lett*. 2016;11:2420–3.
  21. Wiebel JL, Esfandiari NH, Papaleontiou M, Worden FP, Haymart MR. Evaluating positron emission tomography use in differentiated thyroid cancer. *Thyroid*. 2015;25:1026–32.
  22. Wang W, Macapinlac H, Larson SM, Yeh SD, Akhurst T, Finn RD, et al. [18F]-2-fluoro-2-deoxy-D-glucose positron emission tomography localizes residual thyroid cancer in patients with negative diagnostic (131) I whole body scans and elevated serum thyroglobulin levels. *J Clin Endocrinol Metab*. 1999;84:2291–302.
  23. Moog F, Linke R, Manthey N, Tiling R, Knesewitsch P, Tatsch K, et al. Influence of thyroid-stimulating hormone levels on uptake of FDG in recurrent and metastatic differentiated thyroid carcinoma. *J Nucl Med*. 2000;41:1989–95.
  24. Leboulleux S, Schroeder PR, Busaidy NL, Auperin A, Corone C, Jacene HA, et al. Assessment of the incremental value of recombinant thyrotropin stimulation before 2-[18F]-fluoro-2-deoxy-D-glucose positron emission tomography/computed tomography imaging to localize residual differentiated thyroid cancer. *J Clin Endocrinol Metab*. 2009;94:1310–6.
  25. Leboulleux S, El Bez I, Borget I, Elleuch M, Déandreis D, Al Ghuzlan A, et al. Postradioiodine treatment whole-body scan in the era of 18-fluorodeoxyglucose positron emission tomography for differentiated thyroid carcinoma with elevated serum thyroglobulin levels. *Thyroid*. 2012;22:832–8.
  26. Salvatori M, Biondi B, Rufini V. Imaging in endocrinology: 2-[18F]-fluoro-2-deoxy-D-glucose positron emission tomography/computed tomography in differentiated thyroid carcinoma: clinical indications and controversies in diagnosis and follow-up. *Eur J Endocrinol*. 2015;173:R115–30.
  27. Vera P, Kuhn-Lansoy C, Edet-Sanson A, Hapdey S, Modzelewski R, Hitzel A, et al. Does recombinant human thyrotropin-stimulated positron emission tomography with [18F]fluoro-2-deoxy-D-glucose improve detection of recurrence of well-differentiated thyroid carcinoma in patients with low serum thyroglobulin? *Thyroid*. 2010;20:15–23.
  28. Giovannella L, Ceriani L, De Palma D, Suriano S, Castellani M, Verburg FA. Relationship between serum thyroglobulin and <sup>18</sup>F-FDG-PET/CT in <sup>131</sup>I-negative differentiated thyroid carcinomas. *Head Neck*. 2012;34:626–31.
  29. Mariscal Labrador E, García Burillo A, Castell-Conesa J, Obiols Alfonso G, Kisiel González N, Barios Profitós M, et al. Positron emission tomography-computed tomography with (18)F-fluorodeoxyglucose in patients with recurrent differentiated thyroid carcinoma and negative radioiodine scan. Diagnostic performance and relation with thyroglobulin levels. *Rev Esp Med Nucl Imagen Mol*. 2013;32:146–51.
  30. Ozkan E, Aras G, Kucuk NO. Correlation of <sup>18</sup>F-FDG PET/CT findings with histopathological results in differentiated thyroid cancer patients who have increased thyroglobulin or antithyroglobulin antibody levels and negative <sup>131</sup>I whole-body scan results. *Clin Nucl Med*. 2013;326:31–7.
  31. Bogsrud TV, Hay ID, Karantanis D, Nathan MA, Mullan BP, Wiseman GA, et al. Prognostic value of <sup>18</sup>F-fluorodeoxyglucose-positron emission tomography in patients with differentiated thyroid carcinoma and circulating antithyroglobulin autoantibodies. *Nucl Med Commun*. 2011;32:245–51.
  32. Morbelli S, Ferrarazzo G, Pomposelli E, Pupo F, Pesce G, Calamia I, et al. Relationship between circulating anti-thyroglobulin antibodies (TgAb) and tumor metabolism in patients with differentiated thyroid cancer (DTC): prognostic implications. *J Endocrinol Invest*. 2017;40:417–24.
  33. Qiu ZL, Wei WJ, Shen CT, Song HJ, Zhang XY, Sun ZK, et al. Diagnostic performance of <sup>18</sup>F-FDG PET/CT in papillary thyroid carcinoma with negative <sup>131</sup>I-WBS at first postablation negative Tg and progressively increased TgAb level. *Sci Rep*. 2017;7:2849.