



Enfermedades Infecciosas y Microbiología Clínica

www.elsevier.es/eimc



Scientific letter

Tapia's syndrome and pronation in a patient with pneumonia due to COVID-19: About a case[☆]



Síndrome de Tapia y pronación en paciente con neumonía por COVID-19: a propósito de un caso

The COVID-19 pandemic has led to the admission of numerous patients to intensive care units (ICUs) with acute respiratory distress syndrome (ARDS) and severe respiratory failure. Most of these patients require invasive mechanical ventilation with prolonged orotracheal intubation times and intermittent prone positioning sessions.

We present the case of a 56-year-old man, with no history of interest, who was admitted to the pulmonology department ward in November 2020 with a diagnosis of acute respiratory failure in the context of bilateral SARS-CoV-2 pneumonia. He worsened rapidly, with severe hypoxaemia refractory to the use of oxygen and elevated FiO₂, and orotracheal intubation was decided on. This was maintained for 26 days with invasive mechanical ventilation, requiring up to 18 prone positioning sessions, lasting between 13 and 20 h each. After being extubated without incident, the patient suffered from dysphagia and dysphonia not present on admission. He was assessed by otorhinolaryngology and neurology, observing complete paralysis of the right vocal cord and right hemitongue with ipsilateral deviation, as well as paresis of the contralateral vocal cord (Fig. 1A). A diagnosis of Tapia syndrome was established.

Tongue deviation to the right along with loss of strength in the ipsilateral hemitongue in the absence of mechanical restriction suggest mononeuropathy of the 12th cranial nerve, while dysphagia, dysphonia and paralysis of the right vocal cord suggest mononeuropathy of the 10th cranial nerve.

At a topographical level, the absence of dysgeusia and the correct mobility of the soft palate make nuclear involvement of the 10th and 12th cranial nerves due to medulla oblongata lesion unlikely. The most likely lesional topography would be infranuclear, at the level of peripheral 10th and 12th cranial nerves. Although the 12th cranial nerve exits the cranium through the hypoglossal canal and the 10th cranial nerve does so through the jugular foramen, when emerging into the retrostyloid space, the hypoglossal nerve crosses the vagus nerve in the lateral portion of the transverse process of the atlas, with both nerves then remaining in proximity at the piriformis fossa^{1,2} (Fig. 1B).³

This syndrome is a rare complication that can be associated with invasive airway management. Two cases of patients with Tapia syndrome have been reported in relation to mechanical ventilation processes in patients with SARS-CoV-2 infection. In the case reported by Decavel et al.,⁴ the patient did not require prone positioning, while the patient described by Yatim et al.⁵ did.

Probable neurotropism of SARS-CoV-2 is known and its presence in the medulla oblongata of infected patients has been described,⁶ but not selectively in the nuclei of the 10th and 12th cranial nerves. Cerebral involvement, extrinsic compression and inflammatory disease were ruled out by craniocervical

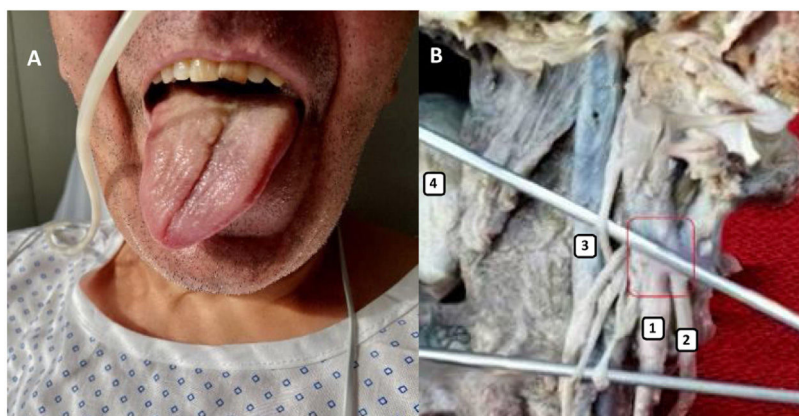

Fig. 1. A) Right hemitongue deviation due to ipsilateral 12th cranial nerve paralysis. B) 1: vagus nerve; 2: hypoglossal nerve; 3: internal carotid artery; 4: soft palate. Box: point of anatomical proximity between the vagus and hypoglossal nerve.

DOL of original article: <https://doi.org/10.1016/j.eimc.2021.06.019>

[☆] Please cite this article as: Cardozo AR, Ruiz I, de la Rosa Carrillo D, Peñacoba P. Síndrome de Tapia y pronación en paciente con neumonía por COVID-19: a propósito de un caso. *Enferm Infecc Microbiol Clin.* 2022;40:519–520.

neuroimaging, with traumatic cause considered the most likely aetiology.

Although prone positioning ventilation is a strategy that reduces mortality in patients with ARDS,^{7,8} it is not without risk and, while it cannot be confirmed unequivocally, in our case in the context of mechanical ventilation and prone positioning, traumatic aetiology was postulated as the most likely. Incorrect use of the laryngoscope and prolonged pressure on the trachea due to excessive inflation of the endotracheal tube cuff have been suggested as the most common mechanisms of injury in ventilated patients.⁹

The treatment of this syndrome involves establishing a speech therapy and swallowing rehabilitation programme. In this case, the patient experienced complete clinical recovery of swallowing and speech capacity after six months of rehabilitation, with complete mobility of the vocal cords confirmed via control fiberoptic laryngoscopy. This clinical course points to mild neuropraxia or axonotmesis as the mechanism of injury.

Although the scientific evidence is limited, the majority of diagnosed cases are neuropraxia-type injuries, which, by definition, is a reversible process.¹⁰ The definitive diagnosis is established by electromyography. However, it is not performed routinely due to difficult access to the muscles of the larynx and because it is an uncomfortable technique. As such, a favourable clinical course would confirm such injury. The therapy aims to reduce recovery time and achieve early functionality.

Finally, the neurological repercussions that orotracheal intubation can cause related to prone positioning changes must be stressed. Although most cases of this syndrome are mild, irreversible damage could occur, requiring the use of a nasogastric tube or gastrostomy to avoid the risk of bronchial aspiration.

References

1. Rouvière H, Delmas A. *Anatomía humana: descriptiva topográfica y funcional*. Tomo 1. Cabeza y Cuello. 11th ed. Barcelona: Masson; 2005.

2. Gevorgyan A, Nedzelski JM. A late recognition of Tapia syndrome. *Laryngoscope*. 2013;123:2423–7. <http://dx.doi.org/10.1002/lary.24070>.
3. Halga A. Vagus and glossopharyngeal nerves. 2011, October 31, Wikipedia Commons. Available from: <https://commons.m.wikimedia.org/wiki/File:Vagusandglossopharyngealnerve.jpg>. [Accessed 26 July 2021].
4. Decavel P, Petit C, Tatu L. Tapia syndrome at the time of the COVID-19 pandemic: lower cranial neuropathy following prolonged intubation. *Neurology*. 2020;95:312–3. <http://dx.doi.org/10.1212/WNL.00000000000010011>.
5. Yatim N, Bonnet N, Wing Tin SN, Cohen Y, Degos B. Persistent bilateral Tapia syndrome following critical COVID-19. *Clin Neurophysiol*. 2020;132:505–6. <http://dx.doi.org/10.1016/j.clinph.2020.12.007>.
6. Matschke J, Lütgehetmann M, Hagel C, Sperhake JP, Schröder AS, Edler C, et al. Neuropathology of patients with COVID-19 in Germany: a post-mortem case series. *Lancet Neurol*. 2020;19:919–29.
7. Shelhamer MC, Wesson PD, Solari IL, Jensen DL, Steele WA, Dimitrov VG, et al. Prone positioning in moderate to severe acute respiratory distress syndrome due to COVID-19: a cohort study and analysis of physiology. *Intensive Care Med*. 2021;36:241–52. <http://dx.doi.org/10.1177/0885066620980399>.
8. Guérin C, Reigner J, Richard JC, Beuret P, Gacouin A, Boulain T, et al. Prone positioning in severe acute respiratory distress syndrome. *N Engl J Med*. 2013;368:2159–68. <http://dx.doi.org/10.1056/NEJMoa1214103>.
9. Mumtaz S, Henry A, Singh M. Tapia's syndrome. *Anesth Prog*. 2018;65:129–30. <http://dx.doi.org/10.2344/anpr-65-04-06>.
10. Ghorbani J, Dabir S, Givehchi G, Najafi M. Co-presentation of Tapia's syndrome and pressure alopecia – a rare event after septorhinoplasty: a case report and literature review. *Acta Anaesthesiol Taiwan*. 2014;52:38–40.

Alejandra Romano Cardozo^{a,*}, Iñigo Ruiz^b,
David de la Rosa Carrillo^c, Patricia Peñacoba^c

^a Servicio de Oncología Médica, Hospital de la Santa Creu i Sant Pau, Universitat Autònoma de Barcelona, Barcelona, Spain

^b Servicio de Neurología, Hospital de la Santa Creu i Sant Pau, Universitat Autònoma de Barcelona, Barcelona, Spain

^c Servicio de Neumología, Hospital de la Santa Creu i Sant Pau, Universitat Autònoma de Barcelona, Barcelona, Spain

* Corresponding author.

E-mail address: romanocalejandra@gmail.com (A.R. Cardozo).

<https://doi.org/10.1016/j.eimce.2022.06.003>

2529-993X/ © 2022 Published by Elsevier España, S.L.U.

on behalf of Sociedad Española de Enfermedades Infecciosas y Microbiología Clínica.

De novo emergence of the mutation E484K in a SARS-CoV-2 B.1.1.7 lineage variant[☆]



Aparición de novo de la mutación E484K en una variante del linaje B.1.1.7 de SARS-CoV-2

Since its first description in December 2020¹, the SARS-CoV-2 variant of concern VOC-202112/01 (also known as lineage B.1.1.7, 20I/501Y.V1 or, recently, according to the WHO, simply alpha²) has been spreading all over the world. In our geographical area, it became predominant from the beginning of March 2021, accounting for more than 90% of new infections in June 2021³. This is mainly due to the mutations that this variant accumulates in the gene that encodes the spike (S gene), especially in the receptor-binding domain (RBD). These mutations, especially the N501Y mutation that it shares with the beta (B.1.351 or 20H/501Y.V2) and gamma (P.1 20J/501Y.V3) variants of concern, among others, are related to an increased binding affinity of the spike with angiotensin-converting enzyme II and an increase in transmissibility⁴. These

last two variants also share the E484K mutation, also in the RBD, which could be related to a certain degree of escape from the action of the vaccines⁵. Therefore, when the first sequences of the B.1.1.7 lineage with the E484K mutation emerged, the British authorities declared them variants of concern VOC-202102/02⁶. However, the cluster in which these variants were framed does not seem to have been as successful and represents only 0.225% of the sequences of the B.1.1.7 lineage included in the GISAID (Global Initiative on Sharing All Influenza Data).

In accordance with our centre's variant screening protocol, all SARS-CoV-2 positive samples with Ct <32 are tested using the Allplex™ SARS-CoV-2 Variants I Assay kit (Seegene, Korea), which simultaneously detects H69/V70, E484K and N501Y mutations. At the end of April, we identified a sample which was positive for all three targets studied. In addition to the sample from the patient who had all three mutations, samples from the other three positive cases from the family cluster of which the patient had been a close contact were sequenced, presenting a profile compatible with the B.1.1.7 lineage but without the E484K mutation. For the sequencing of the viral genome, the Ion AmpliSeq SARS-CoV-2 Research Panel (Thermo Fisher Scientific, USA) was used⁷. Libraries were prepared following the manufacturer's instructions and loaded onto a 540 chip and the Ion GeneStudio™ S5 (Thermo Fisher Scientific, USA)

[☆] Please cite this article as: Urrutikoetxea-Gutierrez M, Ugalde Zarraga E, Gallego Rodrigo M, Díaz de Tuesta del Arco JL. Aparición de novo de la mutación E484K en una variante del linaje B.1.1.7 de SARS-CoV-2. *Enferm Infecc Microbiol Clin*. 2022;40:520–522.