

Scientific letters

Merkel cell carcinoma caused by Merkel cell polyomavirus following trauma



Carcinoma de células de Merkel por poliomavirus de células de Merkel tras traumatismo

Merkel cell carcinoma (MCC) is a rare aggressive neuroendocrine tumour. Prognosis is poor and metastasis frequent. Merkel cell polyomavirus (MCPyV) is the principal aetiological agent, involved in 80% of cases.¹ Pathogenesis is not well understood and there is no one agreed management.

We report the case of a 65-year old woman presenting in the emergency department with a circular, raised pigmented skin lesion of 2.0 × 2.0 cm, without signs of infection, on her left forearm which had appeared following a trauma three months earlier. Physical examination revealed no evidence of axillary adenopathy.

An excisional biopsy was conducted under local anaesthetic and sent to the anatomical pathology service. Examination revealed

MCC with dermal proliferation and subcutaneous cellular tissue comprising small round cells with a penetrating nodular growth pattern and a rate of 7 mitosis/mm², but no vascular or perineural invasion. Immunohistochemistry staining was positive for cytokeratin-20 in the form of paranuclear “dots” throughout the tumour, 80% of which stained positive for Ki67, and for synaptophysin and neuronal specific erolase (Fig. 1). Because tumoral edges were found in this sample, a second more extensive excision was performed. A core needle biopsy of the left axillary ganglion proved negative. One month later a PEC-TC was conducted and no metastasis at the axillary ganglion was found.

The first biopsy underwent genome purification (MagnaPureLC2.0, Roche) following overnight digestion with proteinaseK and trypsin. Genetic material was added to a PCR-TR mixture with MCPyV-specific primers and MGB-specific probes which targeted the VP1 gene,² following the protocol of the laboratory. The betaglobin gene was also amplified simultaneously to test sample quality and obtain a normalised viral load should MCPyV be present.

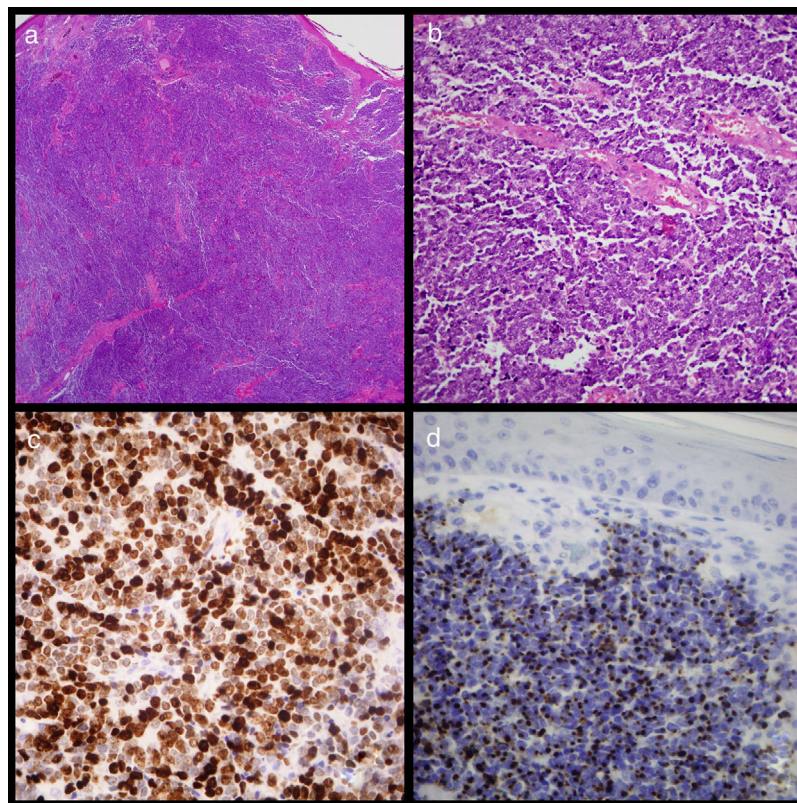

Fig. 1. (a) Image of cutaneous tumour which affected the dermis but not the epidermis showing the widespread growth of small round cells (haematoxylin eosin ×20). (b) Detail of the widespread growth of cells with little cytoplasm and granular chromatin nucleus with abundant mitosis and apoptosis. (c) Widespread positive Ck20 staining shown by paranuclear “dots” (Cytokeratin-20 ×400). (d). Ki67 staining showing elevated proliferation activity of around 80% (Ki67 ×400).

The amplification identified 94,717,3416 (7.98log)copies/ 10×5 cells of MCPyV.

MCC can often be confused with melanoma or lymphoma. Although the literature suggests MCC is more common in men, in this case the patient's age and the features and location of the lesion led to MCC being considered, and confirmed: patient over 50 years; painless, fast growing lesion on upper limb;³ lesion measuring more than average tumour size at diagnosis (1.7 cm), alongside presence of MCPyV.

In most cases, cell transformation occurs through virus replication in mechanoreceptors⁴ and other cell types.⁵ However, the specifics of MCPyV host cell tropism(s) remain unclear, and it may be that the mechanism is mediated by oncogenes. One known trigger is UVA light although other trigger mechanisms have been identified in experimental trials,³ including, as in this case, trauma injury. That said, only one other clinical similar case has been described in the literature, in a patient who received a blow to an area affected by Bowen's disease.⁶

In general MCCs produced by MCPyV have a better prognosis¹ when detected and diagnosed early, mortality being 30% at 2 years in such circumstances compared to 50% in patients diagnosed at advanced stages, where life expectancy can be as little as 9 months following diagnosis.⁷

There is no consensus in terms of treatment for MCC, although surgery is recommended at diagnosis, which may be complemented with radiotherapy and/or chemotherapy.

With this patient, two excisions were carried out as the first showed the tumour edges were affected. The second was thus made employing a safety margin of 1–2 cm.⁸ Since no metastasis was found, radiotherapy or any other therapy was delayed.

The high viral load found suggests very active viral reproduction, and could imply rapid clinical progression (as is usual with this type of tumour). It also indicates the lesion was at an early stage, as does the absence of any metastasis in the axillary ganglion, which is observed in 70% of patients at diagnosis, and thus surgery was considered sufficient treatment to eradicate the tumour.

In conclusion, in undifferentiated skin lesions, when other common pathologies can be discounted and the patient has experienced a trauma, MCC should be considered and MCPyV tested for early.

Funding

There is no external funding source.

This study has been approved by the Ethics Committee of the Central University Hospital of Asturias (HUCA).

Conflict of interest

No.

References

1. Kassem A, Schopflin A, Diaz C, Weyers W, Stickeler E, Werner M, et al. Frequent detection of Merkel cell polyomavirus in human Merkel cell carcinomas and identification of a unique deletion in the VP1 gene. *Cancer Res.* 2008;68:5009–13.
2. Álvarez-Argüelles ME, Melón S, Rojo S, Fernandez-Blazquez A, Boga JA, Palacio A, et al. Detección and quantification of Merkel cell polyomavirus. Analysis of Merkel cell carcinoma cases from 1977 to 2015. *J Med Virol.* 2017;89:2224–9.
3. Heath M, Jaimes N, Lemos B, Mostaghimi A, Wang LC, Peñas PF, et al. Clinical characteristics of Merkel cell carcinoma at diagnosis in 195 patients: the AEIOU features. *J Am Acad Dermatol.* 2008;58:375–81.
4. Becker M, Dominguez M, Greune L, Soria-Martinez L, Pfeleiderer MM, Schowalter R, et al. Infectious entry of Merkel cell polyomavirus. *J Virol.* 2019;93.
5. Wright MC, Logan CJ, Bolock AM, Kubicki AC, Hemphill AJ, Sanders TA, et al. Merkel cells are long-lived cells whose production is stimulated by skin injury. *Dev Biol.* 2017;422:4–13.
6. Osamu O, Yoshiyama M, Takayasu S, Yokoyama S. Merkel cell carcinoma: report of three cases. *J Dermatol.* 1998;25:45–50.
7. Hodgson NC. Merkel cell carcinoma: changing incidence trends. *J Surg Oncol.* 2005;89:1–4.
8. Sanai AT, Miles BA. Merkel cell carcinoma of head and neck: pathogenesis, current and emerging treatment options. *Onco Targets Ther.* 2015;8:2157–67.

Marta E. Álvarez-Argüelles^{a,*}, Susana Rojo Alba^a, Blanca Vivanco Allende^b, Santiago Melón García^a

^a Servicio de Microbiología, Hospital Universitario Central de Asturias, Oviedo, Spain

^b Servicio de Anatomía Patológica, Hospital Universitario Central de Asturias, Oviedo, Spain

* Corresponding author.

E-mail address: martaalvarez@gmail.com

(M.E. Álvarez-Argüelles).

<https://doi.org/10.1016/j.eimc.2019.05.001>

0213-005X/ © 2019 Elsevier España, S.L.U. and Sociedad Española de Enfermedades Infecciosas y Microbiología Clínica. All rights reserved.

Hemolytic anemia in pediatric patients treated with artesunate for severe malaria[☆]



Anemia hemolítica tardía en niños tratados con artesunato intravenoso por malaria grave

Dear Editor:

Intravenous artesunate is currently the recommended first-line treatment in cases of severe malaria, with a reduction in death rates of 23% in children compared with quinine. Although it demonstrates an acceptable safety profile compared with other drugs, the potential for haemolytic anaemia associated with its use has been described.^{1–3}

Three cases of paediatric patients treated with artemisinin derivatives for severe imported malaria who subsequently developed haemolytic anaemia have been described. The three patients were born in Spain, with no personal history of previous malaria.

Two sisters aged 6 and 4 years old were diagnosed with severe *Plasmodium falciparum* (*P. falciparum*) malaria at our centre, with parasitaemia of 5% and 15% respectively. There was history of a recent stay in Senegal without antimalarial prophylaxis. They received treatment with intravenous artesunate (2.4 mg/kg/dose, every 12 h for the first two doses, and subsequently every 24 h), with a cumulative number of 5 doses for the older sister and 4 doses for the younger, followed by piperazine-artenimol for 3 days. Both were afebrile with disappearance of the parasitaemia during the first 48 h. In laboratory test follow-up, parameters compatible with haemolytic anaemia were observed at 10 days after start of treatment: drop in haemoglobin to 7.4 mg/dl (in the follow-up 5 days before, haemoglobin was 9 g/dl) in the older sister and 6.3 mg/dl (in the follow-up 5 days before, haemoglobin was 8.8 g/dl) in the younger, increase in LDH to 751 U/L (previous follow-up 674 U/L) and 1831 U/L (previous follow-up 738 U/L)

[☆] Please cite this article as: Rabaneda-Gutiérrez L, Alcalá-Minagorre PJ, Sánchez-Bautista A. Anemia hemolítica tardía en niños tratados con artesunato intravenoso por malaria grave. *Enferm Infecc Microbiol Clin.* 2019. <https://doi.org/10.1016/j.eimc.2019.06.003>