Revista Colombiana

www.elsevier.es/rcreuma

REUMATOL



Case report

Corneal melt as a complication of a peripheral ulcerative keratitis in a patient with rheumatoid arthritis $^{\diamond}$



Miguel Antonio Mesa Navas^{a,b,*}, Carlos Jaime Velásquez Franco^{a,b}, Isabel Cristina Gómez Suárez^c, Julio César Montoya Ramírez^{b,d}

^a Servicio de Reumatología, Clínica Universitaria Bolivariana, Medellín, Colombia

^b Facultad de Medicina, Escuela de Ciencias de la Salud, Universidad Pontificia Bolivariana, Medellín, Colombia

^c Oftalmología, Facultad de medicina, Universidad Pontificia Bolivariana, Medellín, Colombia

^d Servicio de Oftalmología, Clínica Universitaria Bolivariana, Medellín, Colombia

ARTICLE INFO

Article history: Received 24 June 2019 Accepted 6 April 2020 Available online 22 January 2021

Keywords: Rheumatoid arthritis Corneal ulcer Keratitis Corneal melt

Palabras clave:

Artritis reumatoide

úlcera corneana

ABSTRACT

Ocular signs of rheumatoid arthritis are severe extra-articular manifestations, which usually require aggressive management. In this report, A case is presented here of patient with peripheral ulcerative keratitis associated with corneal melt syndrome triggered by abrupt suspension of antirheumatic medication and non-ocular surgery. They symptoms responded favourably to methylprednisolone and cyclophosphamide.

© 2021 Published by Elsevier España, S.L.U. on behalf of Asociación Colombiana de Reumatología.

de

Derretimiento corneal como complicación de queratitis ulcerativa periférica en un paciente con artritis reumatoide

RESUMEN

Las manifestaciones oculares de la artritis reumatoide son manifestaciones graves que requieren manejo agresivo. En el presente reporte presentamos un caso de queratitis

PII of original article: S0121-8123(20)30044-X

^{*} Please cite this article as: Mesa Navas MA, Velásquez Franco CJ, Gómez Suárez IC, Montoya Ramírez JC. Derretimiento corneal como complicación de queratitis ulcerativa periférica en un paciente con artritis reumatoide. Rev Colomb Reumatol. 2021;28:69–75.

^{*} Corresponding author.

E-mail address: miguel71369450@hotmail.com (M.A. Mesa Navas).

^{2444-4405/© 2021} Published by Elsevier España, S.L.U. on behalf of Asociación Colombiana de Reumatología.

Queratitis Derretimiento corneano asociada a derretimiento corneal desencadenado por suspensión abrupta de su medicación reumatológica y cirugía no ocular, y que respondió de forma favorable al manejo con metilprednisolona y ciclofosfamida.

© 2021 Publicado por Elsevier España, S.L.U. en nombre de Asociación Colombiana de Reumatología.

Introduction

Rheumatoid arthritis (RA) is usually considered a disease primarily affecting the joints. However, the autoimmune process is in itself multisystemic, with a broad range of manifestations beyond the synovial tissue, which are called extraarticular manifestations.¹ Among this group, the ocular manifestations are particularly important, not only because of the consequences on the patient's quality of life, but because of the implications for the natural course of the disease.² This case report discusses a case of RA-associated ocular complications and its treatment.

Patient information

65-year old mestizo patient, with a history of 20 years of RA, diagnosed according to the 1987 criteria.³ At that time, the patient presented with symmetrical polyarthritis with inflammatory pain associated with high titers of positive rheumatoid factor and who received treatment with chloroquine 150 mg/day and leflunomide 20 mg/day. With this treatment, the patient was in clinical remission, with no swollen or tender joints but with established joint deformities (caput ulnae, ulnar drift, Z-thumb, and swan neck deformity). Of relevance was the patient's personal history of coronary disease and acute myocardial infarction 3 years earlier, leading to catheterization and placement of 3 drug-eluting stents. One year prior to the patient's admission due to dry eye symptoms, the patient visited the ophthalmologist who identified dry eye symptoms, but with no Sjögren's syndrome; the patient received topical management with 0.4%sodium hyaluronate, polyacrylic acid and 0.1% cyclosporine, with partial control of symptoms.

The clinic began to evolve one month before the patient's admission to the emergency department, when the patient was required to discontinue all of his rheumatoid arthritis medications to undergo bilateral hallux valgus corrective surgery. Fifteen days after surgery, the patient developed bilateral red eye, with ocular pain and photophobia. These symptoms progressed and became disabling, with a reduction in visual acuity and purulent secretion that led the patient to consult.

Physical examination

During the physical examination the patient was hemodynamically stable, with no remarkable findings, except for osteomuscular pathology with ankylosis of the elbows and knees, in addition to the previously described deformities of

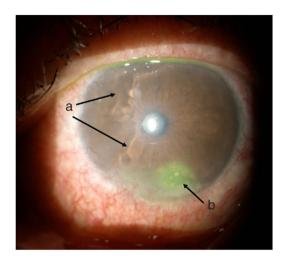

Figure 1 – Left eye. a) nasal corneal melt. b) inferior ulcer with fluorescein stain uptake.

the hands and feet, with no evidence of synovitis or pain. The ophthalmological examination reported redness of the conjunctiva and ocular pain, particularly in the left eye. The practitioner was unable to perform an eye fundus due to the severe photophobia the patient presented.

Timeline

The G.P. prescribed treatment with ophthalmic moxifloxacin, one drop every 12h, and 30 mg of hydrocortisone every 12 h. The patient was assessed 2 h later by the rheumatology service when corneal melt was suspected, and the patient was referred for urgent consultation with ophthalmology to confirm the diagnosis and rule out any concomitant infections that could contraindicate aggressive immunosuppressive therapy. The ophthalmologist examined the patient 4h later and found a right eye visual acuity of 20/100 (stenopeic: 20/50) and left eye: 20/80 (stenopeic: 20/50). Additionally, a slit lamp biomicroscopy with fluorescein instillation was performed, reporting mild right corneal stain dots, with no other findings in the anterior or posterior segments, compatible with moderate dry eye. The most relevant findings were in the left eye (Figs. 1 and 2), indicating moderate conjunctival hyperemia, generalized corneal stain with inferior $2 \times 3 \text{ mm}$ corneal ulcer, in addition to punched out lesions in the periphery of the cornea from 6 to 12, compatible with corneal melt.

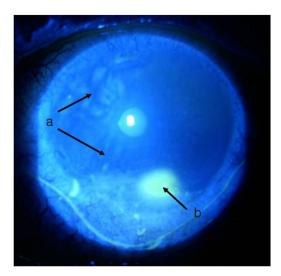

Figure 2 – Left eye fluorescein stain and visualization under cobalt blue light. a) nasal corneal melt, negative staining by pooling of fluorescein in irregular areas of the corneal surface. b) Stain uptake of inferior ulcer.

Table 1 – Relevant paraclinical tests.					
Paraclinical test	Value (reference range)				
Hemoglobin	14.7 g/dL (13,3–18 g/dL)				
Leukocytes	6820 cell/mm ³ (4500–11500 cell/mm ³)				
Neutrophils	4878 cell/mm ³ (2500–7500 cell/mm ³)				
Lymphocytes	1470 cell/mm ³ (1300–4000 cell/mm ³)				
Platelets	231 × 10 ³ /μL (150–350 × 10 ³ /μL)				
C-reactive protein	1.1 mg/dL (<0.5 mg/dL)				
Erythrocyte sedimentation rate	68 mm/h (0–15 mm/h)				
Creatinine	0.9 mg/dL (0.7–1.3 mg/dL)				
Rheumatoid factor	711 U/ml (<40 U/ml)				
Anti-HCV test	Negative				
Anti-HBV surface antigen	Negative				
Anti-HIV antibodies	Negative				
ANCA (IFI)	Negative				
ENA: Ro, La, Sm, RNP (ELISA)	Negative				

ELISA: enzyme-linked immunoadsorption assay; IFI: indirect immunofluorescence.

The paraclinical tests ruled out any infectious causes and confirmed the high RF positivity, with no acute phase reactants elevation (Table 1).

Therapeutic interventions

Based on the above information and following antiparasitic therapy, immunosuppressive therapy was initiated with IV methylprednisolone 500 mg/day for three days, and single dose IV cyclophosphamide 750 mg, administered the day after the patient was admitted. The topical treatment prescribed continued unchanged, and following the administration of the methylprednisolone pulses, prednisone 50 mg/day was continued.

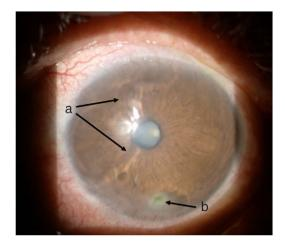

Figure 3 – Left eye, after one week of treatment: a) melting zone with improved corneal surface; b) smaller inferior ulcer.

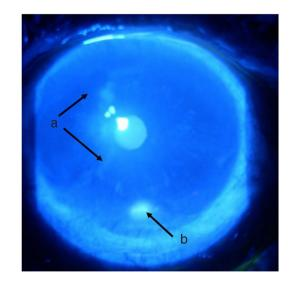

Figure 4 – Left eye, one week after initiation of treatment; fluorescein stain and visualization with cobalt blue. a) Nasal area improved surface, no negative stain. b) Smaller size inferior ulcer.

Follow-up and outcomes

After 48 h of initiation of therapy, the patient's symptoms improved significantly. One week later he was assessed by ophthalmology, showing a marked improvement of the ocular signs and symptoms (Figs. 3 and 4), with a reduction in the ulcer area and improved corneal surface. The patient was discharged with ongoing prednisolone therapy and a prescription for the administration of a new dose of cyclophosphamide according to a monthly regimen for six months.

Discussion

This case illustrates a rare ocular complication of RA, with corneal melt. In order to understand the reasons for this complication it is important to recall the characteristics of the cornea as a complex structure, responsible for allowing the passage of light into the retina. To fulfill this purpose, the cornea must be free of any vascular structures that obstruct the passage of light, and in case of inflammation allow for the entrance of cell particles, that may result in a functional catastrophe.⁴ This is why humor immunity is essential and becomes an "immunological sanctuary" in the eye.⁵

Although the cornea looks like a homogeneous structure, the sclerocorneal limbus has some peculiarities which make it susceptible to the deposit of immune complexes: closeness to the scleral and episcleral vascular network, the presence of Langerhans cells, and the high levels of immunoglobulin M and C1, that favor the development of immune complexes and the activation of the classical complement pathway, respectively.⁶ This is indeed relevant when considering that a similar process is involved in the development of a number of complications such as rheumatoid vasculitis and corneal melt.7 The deposit of immune complexes activates the classical complement pathway, leading to chemotaxis of the inflammatory cells, particularly neutrophils and macrophages, which release collagenases and proteases, and cause a reduction in their respective inhibitors leading to an imbalance that destroys the corneal stroma.^{8,9} Moreover, the proinflammatory cytokines, such as IL1, stimulate the production of matrix metalloproteinases by the keratinocytes, which in turn accelerates the destructive process, giving rise to the development of peripheral ulcers and, in more advanced stages, to the progressive thinning of the corneal margins until perforation occurs; this is called corneal melting and the process leading to this event is called peripheral ulcerative keratitis (PUK). Finally, some studies have identified a significant presence of antibodies against corneal antigens (91%)¹⁰; however, these are currently considered an epiphenomenon following the initial inflammatory process and do not play a major role in its physiopathology.¹¹

There are multiple causes for PUK that may be grossly divided into local or systemic (Table 2). The purpose of this article is to review its association with RA; nevertheless, due to the repercussions in these patients, it is always prudent to rule out any other causes, particularly infectious processes. Among the potential non-infectious systemic causes, RA is the most common pathology present in 34% of the patients, followed closely by polyangiitis with granulomatosis.¹² The other diseases associated with PUK are listed in Table 2.

From a different perspective, ocular involvement in RA may be frequent, representing 25% of the patients.¹⁷ Its principal manifestation is keratoconjunctivitis sicca, followed by scleritis, episcleritis, and PUK.^{18,19} The latter manifestation is relatively rare and has been reported in 1.4–2.5% of the patients,^{19,20} with an incidence of 3.01 cases per 1,000,000 inhabitants,⁹ though its incidence tends to decrease, probably as a result of improved treatment over the last few years.

When analyzing the characteristics of these patients with ocular complications from RA, they are usually people over 60 years old, with long standing disease and RF positive. Watanabe et al.,¹⁵ conducted a follow-up study from 2003 (the year in which biologic therapy became available), and found 8 patients with a mean age of 73 years and 12 years of disease duration. In this series, 100% of the patients were RF positive and all of them had at least with a low disease activity accord-

ing to the clinimetrics^{11,20}; this is a most significant finding, since high levels of activity are usually expected in patients with RA-associated complications. While PUK may develop spontaneously,^{11,20} there is usually a trigger, particularly eye surgery, since it facilitates the deposit of immune complexes and the onset of local vasculitis, together with an intensive T-lymphocyte response, in average 14 weeks after surgery.²¹ Similarly, although the reports are more sporadic, PUK may also be triggered by the discontinuation of immunosuppressive therapy,²⁰ as was the case with this particular patient, who abruptly discontinued the medication due to the hallux valgus surgery.

Clinically, corneal melt presents with conjunctival injection, eye pain, blepharospasm, photophobia, and decreased visual acuity. Usually a crescent shape corneal ulcer may be identified, which in some cases may be localized in the upper eye region and may be overlooked if the eyelid is not raised during the assessment.¹¹ This inflammation presents in 70% of the cases associated with scleritis,⁹ which tends to distract the attention of the treating physician. Hence, any patient with RA and scleritis should be assessed to rule out PUK. From the ophthalmological perspective, it is important to define whether the ulceration is central or peripheral, since in the former case, infectious causes or dry eye-associated should be suspected¹⁵; however, central ulcerations associated with RA have a worse prognosis.²² Additionally, it is important to assess the presence of dry symptoms or Sjögren's syndrome, since these two conditions significantly increase the probability of developing PUK.²³ The explanation for this phenomenon is not totally clear, but it may be probably due to the increased osmolarity resulting from corneal dryness, which favors an inflammatory state and the activation of the metalloproteinase matrix-type 4 enzymes. Bearing in mind the range of differential diagnoses for ocular inflammation, it is necessary to make an accurate diagnosis of the specific eye involvement. Table 3 lists the different types of involvement and their major semiological differences.

Once the diagnosis of PUK has been made, the treatment must be aggressive and aimed at avoiding both the local and the systemic complications, since if untreated, PUK may lead to poor visual outcomes and a mortality of around 30%, usually because of the development of a subsequent rheumatoid vasculitis.²⁰ A case series by Squirrell et al., in 1999, documented the visual and systemic results of 9 patients with RA and PUK, identifying a prevalence of patients with vision below 20/200 or no light perception; 2 patients required emergency surgery. This is why treatment must be interdisciplinary, combining the various tools available.

Two of the various options for topical management include local lubricants and cyclosporine A; the latter – at least from a theoretical perspective –, could be the preferred choice because of its impact on T-lymphocytes via the inhibition of IL-2 production.²⁴ It should be mentioned that topical steroids shall not be used, because while they do suppress the inflammation, they also inhibit collagen production, hence delaying epithelization and predisposing to infection. Finally, surgical treatment is usually reserved for refractory cases or with imminent ocular perforation; the surgical options include cyanoacrylate glue application, which is useful in cases of imminent perforation or in perforations less than 2 mm^{17,25};

Table 2 - Causes of inflammatory corneal thinning.

Peripheral ulcerative keratitis

Group of destructive corneal inflammatory diseases resulting in thinning of the peripheral cornea due to loss of epithelial cells and keratolysis.¹³

Approximately 50% of the patients with PUK have an associated systemic disease, mostly vascular collagen diseases

uiseases.			
Ocular, non-infectious:	Ocular, infectious:	Systemic, non-infectious ^{14–16} :	Systemic, infectious: Rare
Idiopathic	Bacterial: Staphylococcus,	Rheumatoid Arthritis	Gonococcal infection
	Streptococcus		
Rosacea	Viral: herpes simplex	Anti-neutrophil	Bacillary dysentery
	and herpes zoster	cytoplasmic	
		antibody-associated	
		vasculitis	
Postsurgical or post-traumatic	Parasitic: Acanthamoeba	Polyarteritis nodosa	Tuberculosis
Due to exposure	Fungal	Systemic lupus	Varicella zoster
-	-	erythematous	
Mooren ulcer			Helminthiasis

Terrien marginal degeneration

Table 3 – Differential red eye diagnoses in patients with rheumatoid arthritis.

	Keratitis sicca	Peripheral ulcerative keratitis/ corneal melt	Scleritis	Episcleritis	Anterior uveitis
What happens	Inflammation of the corneal epithelium due to poor quality or reduction of the tear film	Inflammation and destruction of the corneal stroma leading to the development of ulcers and subsequent melting	Painful scleral inflammation. 65% of the cases are associated with underlying systemic disease	Episcleral inflammation. Over 50% of the cases are idiopathic	Inflammation of the iris and anterior segment of the ciliary body
Symptoms	Foreign body sensation	Foreign body sensation	Intense eye pain	Mild eye pain	Mild to moderate eye pain
	Burning pain	Mild to moderate pain Photophobia, tearing	Photophobia		Photophobia
Vision	Blurred. Mild to moderate loss	Blurred. Moderate loss	Mild loss	Minimal loss	Variable involvement, depends on intensity.
Conjunctiva	Mild hyperemia	Mild to moderate hyperemia, more prominent around the limbus	Moderate to severe, focal hyperemia. Purplish vessels	Mild hyperemia with pink vessels	Hyperemia around the limbus (perikeratitic)
Cornea	Corneal stain from dotted sectorial to global or even corneal ulcer	Peripheral ulcer	Normal	Normal	Normal
		Punched out lesions with a melting cornea appearance Corneal vascularization			
Pupil	Normal	Normal	Normal	Normal	Tendency to myosis due to pupil sphincter spasm, irregular due to posterior synechiae

patch graft for intermediate defects,¹⁴ and corneal transplant for large perforations, but the latter exhibits a poor prognosis.²⁶ Here again, it should be highlighted that the conjunctival flap should be avoided, since the vascularization of the conjunctiva may aggravate the lesion.

In addition to local management, it is necessary to complement treatment with systemic immunosuppressive therapy, which includes various drugs such as methotrexate and azathioprine,¹¹ as well as cyclophosphamide and cyclosporine,¹⁵ which in theory is an ideal agent based on the

above characteristics. Moreover, biologic therapy has also been used in these cases, and the best studied agents are the tumor necrosis factor blockers^{27–30} and rituximab, which has proven its effectiveness in other severe RA manifestations, but paradoxically may trigger PUK by disrupting the antigen–antibody ratio, secondary to its effect on B cells.³¹

Whilst the initial purpose of therapy is to enable corneal scarring, it should be kept in mind that these patients are highly likely to develop subsequent rheumatoid vasculitis,³² so it is not just the patient's vision that is at stake, and the

use of immunosuppressors is the only intervention that will impact mortality,³³ as shown by the studies comparing historical cohorts, with a reduction in both mortality (28 vs. 15%) and ocular complications such as perforation 34 vs. 3.4%, and enucleation 10 vs. 0.6%. This makes it mandatory to use immunosuppressors in RA-associated cases.

Our case is quite illustrative of several important factors: an extra-articular involvement dissociated from the articular inflammatory activity, the absence of scleritis as an associated ocular compromise, the need for an ophthalmological assessment for adequate diagnosis, and the discontinuation of therapy as a trigger of the clinical condition. Such a combination of factors requires the clinician to consider a high diagnostic suspicion, not just to preserve the vision, but also because of the association with severe complications such as rheumatoid vasculitis.

In summary, PUK is a severe extra-articular manifestation of RA experienced by patients with established disease and is unrelated with the articular activity. Usually it presents associated with scleritis and aggravates in the presence dry eye symptoms. The management of this condition should be aggressive, not only to prevent vision loss, but also to prevent severe systemic complications such as rheumatoid vasculitis, for which systemic therapy offers the best results.

Ethical considerations

This case received the consent and approval of the Ethics Committee of the Clínica Universitaria Bolivariana.

Conflict of interests

The authors have no conflict of interest to disclose.

REFERENCES

- 1. Smolen JS, Aletaha D, Barton A, Burmester GR, Emery P, Firestein GS, et al. Rheumatoid arthritis. Nat Rev Dis Prim. 2018;4.
- Galor A, Thorne JE. Scleritis and peripheral ulcerative keratitis. Rheum Dis Clin North Am. 2007;33:835–54, http://dx.doi.org/10.1016/j.rdc.2007.08.002.
- Arnett FC, Edworthy SM, Bloch DA, McShane DJ, Fries JF, Cooper NS, et al. The American Rheumatism Association 1987 revised criteria for the classification of rheumatoid arthritis. Arthritis Rheum. 1988;31:315–24, http://dx.doi.org/10.1016/j.rdc.2007.08.002.
- Farjo AA, McDermott ML, Kaz Soong H. Corneal anatomy, physiology, and wound healing. En: Ophthalmology. 2009:203–8.
- Niederkorn YJ. Cornea: window to ocular immunology. Curr Immunol Rev. 2011;7:328–35, http://dx.doi.org/10.2174/157339511796196593.
- Gomes BAF, Santhiago MR, Jorge PA, Kara-José N, Moraes HV, Kara-Junior N. Corneal involvement in systemic inflammatory diseases. Eye Contact Lens Sci Clin Pract. 2015;41:141–4, http://dx.doi.org/10.1097/ICL.00000000000141.
- Ntatsaki E, Mooney J, Scott DGI, Watts RA. Systemic rheumatoid vasculitis in the era of modern immunosuppressive therapy. Rheumatology (Oxford,

England). 2014;53:145-52,

http://dx.doi.org/10.1093/rheumatology/ket326.

- Shiuey Y, Foster CS. Peripheral ulcerative keratitis and collagen vascular disease. Int Ophthalmol Clin. 1998;38:21–32, http://dx.doi.org/10.1097/00004397-199803810-00004.
- Petrushkin HJD., Stanford M, Fortune F, Jawad A. Improving morbidity and mortality in peripheral ulcerative keratitis associated with rheumatoid arthritis. Clin Exp Rheumatol. 34(1 Suppl 95):S18–9.
- John SL, Morgan K, Tullo AB, Holt PJL. Corneal autoimmunity in patients with peripheral ulcerative keratitis (PUK) in association with rheumatoid arthritis and Wegener's granulomatosis. Eye. 1992;6:630–6, http://dx.doi.org/10.1038/eye.1992.136.
- Jifi-Bahlool H, Saadeh C, O'Connor J. Peripheral ulcerative keratitis in the setting of rheumatoid arthritis: treatment with immunosuppressive therapy. Semin Arthritis Rheum. 1995;25:67–73,

http://dx.doi.org/10.1016/s0049-0172(95)80019-0.

- Yagci A. Update on peripheral ulcerative keratitis. Clin Ophthalmol. 2012;6:747, http://dx.doi.org/10.2147/OPTH.S24947.
- 13. Smith JR, Mackensen F, Rosenbaum JT. Therapy insight: scleritis and its relationship to systemic autoimmune disease. Nat Clin Pract Rheumatol. 2007;3:219–26, http://dx.doi.org/10.1038/ncprheum0454.
- 14. Fynn-Thompson N, Goldstein M. Management of corneal thinning, melting, and perforation. In: Ophthalmology. 4th ed; 2019. p. 322–5.
- 15. Watanabe R, Ishii T, Yoshida M, Takada N, Yokokura S, Shirota Y, et al. Ulcerative keratitis in patients with rheumatoid arthritis in the modern biologic era: a series of eight cases and literature review. Int J Rheum Dis. 2017;20:225–30, http://dx.doi.org/10.1111/1756-185X.12688.
- Knox Cartwright NE, Tole DM, Georgoudis P, Cook SD. Peripheral ulcerative keratitis and corneal melt: a 10-year single center review with historical comparison. Cornea. 2014;33:27–31, http://dx.doi.org/10.1097/ICO.000000000000008.
- Ladas JG, Mondino BJ. Systemic disorders associated with peripheral corneal ulceration. Curr Opin Ophthalmol. 2000;11:468–71,
 - http://dx.doi.org/10.1097/00055735-200012000-00014.
- Gokhale NS. Rheumatoid corneal melting. Indian J Ophthalmol. 1997;45:238.
- 19. Messmer EM, Foster CS. Vasculitic peripheral ulcerative keratitis. Surv Ophthalmol. 43(5):379–96.
- Squirrell DM, Winfield J, Amos RS. Peripheral ulcerative keratitis "corneal melt" and rheumatoid arthritis: a case series. Rheumatology (Oxford). 1999;38:1245–8, http://dx.doi.org/10.1093/rheumatology/38.12.1245.
- Sainz de la Maza M, Foster CS. Necrotizing scleritis after ocular surgery. A clinicopathologic study. Ophthalmology. 1991;98:1720–6,
- http://dx.doi.org/10.1093/rheumatology/38.12.1245.
- McKibbin M, Isaacs JD, Morrell AJ. Incidence of corneal melting in association with systemic disease in the Yorkshire Region, 1995–7. Br J Ophthalmol. 1999;83:941–3, http://dx.doi.org/10.1136/bjo.83.8.941.
- Lamba N, Lee S, Chaudhry H, Foster CS. A review of the ocular manifestations of rheumatoid arthritis. Cogent Med. 2016;3(1).
- Deveci H, Kobak S. The efficacy of topical 0.05% cyclosporine A in patients with dry eye disease associated with Sjögren's syndrome. Int Ophthalmol. 2014;34:1043–8, http://dx.doi.org/10.1007/s10792-014-9901-4.
- 25. Leahey AB, Gottsch JD, Stark WJ. Clinical experience with N-butyl cyanoacrylate (Nexacryl) tissue adhesive.

Ophthalmology. 1993;100:173–80, http://dx.doi.org/10.1016/s0161-6420(93)31674-x.

- Nobe JR, Moura BT, Robin JB, Smith RE. Results of penetrating keratoplasty for the treatment of corneal perforations. Arch Ophthalmol (Chicago, Ill 1960). 1990;108:939–41, http://dx.doi.org/10.1001/archopht.1990.01070090041035.
- Pham M, Chow CC, Badawi D, Tu EY. Use of infliximab in the treatment of peripheral ulcerative keratitis in Crohn disease. Am J Ophthalmol. 2011;152:183–8, http://dx.doi.org/10.1016/j.ajo.2011.01.059, e2.
- Huerva V, Ascaso FJ, Grzybowski A. Infliximab for peripheral ulcerative keratitis treatment. Medicine (Baltimore). 2014;93:e176.
- 29. Korsten P, Bahlmann D, Patschan SA. Rapid healing of peripheral ulcerative keratitis in rheumatoid arthritis with prednisone, methotrexate and adalimumab combination therapy. Rheumatology. 2017;56:1094, http://dx.doi.org/10.1093/rheumatology/kex007.

- Antao SF, Ayoub T, Tahir H, Parmar DN. Stabilization of bilateral progressive rheumatoid corneal melt with infliximab. Case Rep Ophthalmol Med. 2012;2012:1–3, http://dx.doi.org/10.1155/2012/173793.
- Goodisson L-A, Bourne JT, Maharajan S. A case of bilateral peripheral ulcerative keratitis following treatment with rituximab. Rheumatology. 2010;49:609–10, http://dx.doi.org/10.1093/rheumatology/kep390.
- 32. Erhardt CC, Mumford PA, Venables PJ, Maini RN. Factors predicting a poor life prognosis in rheumatoid arthritis: an eight year prospective study. Ann Rheum Dis. 1989;48:7–13, http://dx.doi.org/10.1136/ard.48.1.7.
- 33. Foster CS, Forstot SL, Wilson LA. Mortality rate in rheumatoid arthritis patients developing necrotizing scleritis or peripheral ulcerative keratitis. Effects of systemic immunosuppression. Ophthalmology. 1984;91:1253–63, http://dx.doi.org/10.1016/s0161-6420(84)34160-4.