



IMAGES IN GASTROENTEROLOGY AND HEPATOLOGY

Gelatinous Ascites: A Characteristic Finding of a Rare Entity



Ascite Gelatinosa: Um Achado Característico de uma Entidade Rara

Susana Marques*, Joana Carmo, Miguel Bispo, Cristina Chagas

Gastroenterology Department, Centro Hospitalar Lisboa Ocidental, Lisbon, Portugal

Received 16 June 2015; accepted 3 July 2015

Available online 1 September 2015

KEYWORDS

Ascites;
Pseudomyxoma Peritonei

PALAVRAS-CHAVE

Ascite;
Pseudomixoma Peritoneal

A 70-year-old man with significant past medical history of hypertension, atrial fibrillation and cerebral vascular disease was admitted for anorexia, weight loss (10 kg) and increased abdominal girth for the past 3 months. On examination, a voluminous ascites was noted, with no signs of chronic liver disease. Laboratory studies showed an isolated elevation of serum inflammatory markers (C-reactive protein and erythrocyte sedimentation rate). Abdominal ultrasound (US) and computed tomography (CT) were performed and revealed CT low-attenuation heterogeneous ascites that scalloped the margins of the liver and spleen (Fig. 1). Diagnostic paracentesis revealed thick gelatinous ascitic fluid, rich in mucin on cytology examination

(Figs. 2 and 3). Ascitic fluid cell count was not possible due to high viscosity and cultures were negative.

The radiologic and cytologic findings were crucial to support the diagnosis of pseudomyxoma peritonei (PMP). Despite being proposed for surgery, there was a rapid clinical deterioration and the patient died 11 weeks after the diagnosis.

PMP is a rare and intractable clinical syndrome, with an estimated incidence of 1–2 per million per year. It



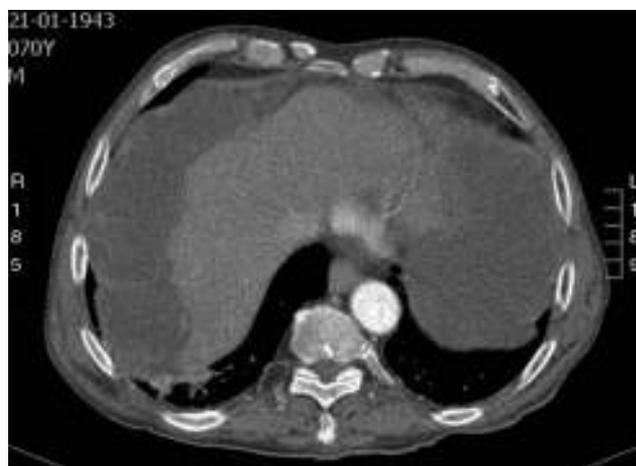

Figure 1 Abdominal CT axial view: low-attenuation heterogeneous ascites scalloping the margins of the liver and spleen.

* Corresponding author.

E-mail address: xsusanamarx@gmail.com (S. Marques).



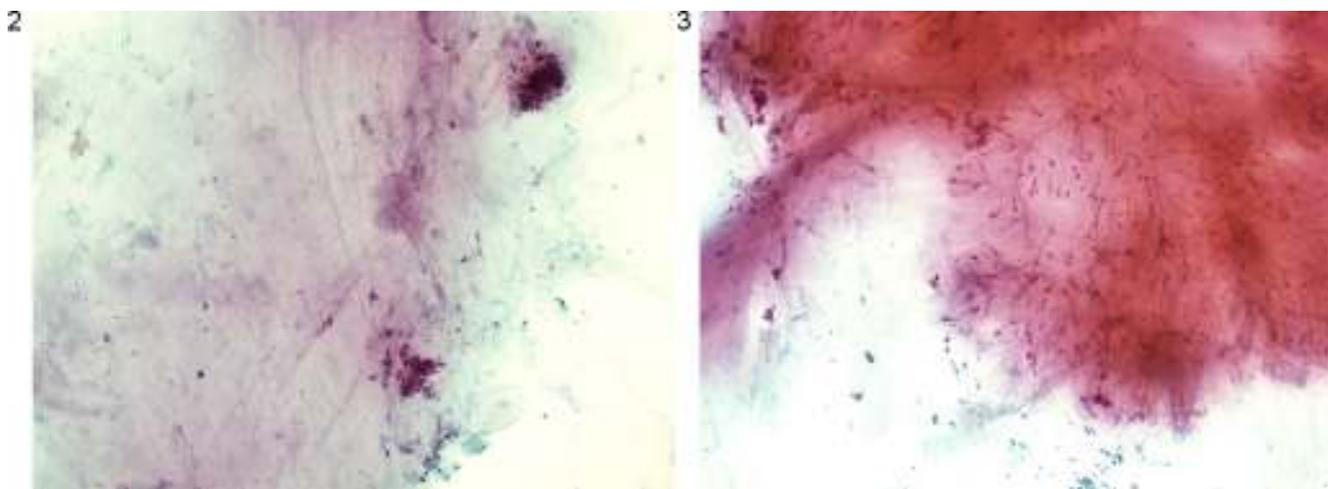

Figures 2 and 3 Cytology, Papanicolaou stain, 100×: Ascitic fluid with abundant extracellular mucus.

is characterized by copious amounts of mucinous ascites and mucinous peritoneal implants, leading to progressive obliteration of the peritoneal cavity and intestinal obstruction. The most common sites of origin are tumors of the appendix and ovary and in up to 5% of the patients the origin remains unknown. Despite being a rare cause of ascites, with approximately one hundred cases reported worldwide, PMP must be considered in the differential diagnosis of ascites, particularly if gelatinous. Imaging is key to the initial diagnosis, revealing typical findings on US, CT and magnetic resonance imaging such as heterogeneous ascites scalloping the visceral surface of the liver and spleen. Diagnostic confirmation is made by ascitic fluid cytology showing abundant extracellular mucus. Treatment is controversial and the most satisfactory and effective approach is a combination modality of cytoreductive surgery and intraoperative chemotherapy.¹⁻³

Ethical disclosures

Protection of human and animal subjects. The authors declare that no experiments were performed on humans or animals for this study.

Right to privacy and informed consent. The authors declare that no patient data appear in this article.

Confidentiality of data. The authors declare that no patient data appear in this article.

Author contributions

Susana Marques did the writing of the manuscript. Joana Carmo, Miguel Bispo and Cristina Chagas were responsible for the revision of its contents.

Conflict of interest

All authors have approved the manuscript and agree with its submission to *GE – Portuguese Journal of Gastroenterology*. All authors have nothing to disclose.

References

1. Zhong Y, Deng M, Xu R, Kokudo N, Tang W. Pseudomyxoma peritonei as an intractable disease and its preoperative assessment to help improve prognosis after surgery: a review of the literature. *Intractable Rare Dis Res.* 2012;1:115–21.
2. Moran BJ, Cecil TD. The etiology, clinical presentation, and management of pseudomyxoma peritonei. *Surg Oncol Clin N Am.* 2003;12:585–603.
3. Smeenk RM, Bruin SC, van Velthuysen ML, Verwaal VJ. Pseudomyxoma peritonei. *Curr Probl Surg.* 2008;45:527–75.