

NEUROLOGÍA



www.elsevier.es/neurologia

LETTERS TO THE EDITOR

Transient cerebral changes in magnetic resonance after isolated epileptic seizures $\stackrel{\text{\tiny{}}}{\approx}$

Alteraciones cerebrales transitorias en resonancia magnética tras crisis epilépticas aisladas

Sir,

Transient cerebral alterations in epilepsy patients were first highlighted in 1980 by Rumack et al.¹ Most of those described in the literature refer to patients with partial or generalized *status epilepticus*, with scant reports in patients with isolated epileptic seizures.²

In both computed tomography and magnetic resonance (MR) imaging, these lesions may imitate other pathological entities; therefore, it is important to recognize them in order to avoid unnecessary diagnostic procedures such as cerebral biopsy or invasive vascular studies.³

We describe the case of a female patient presenting a transient cerebral lesion on MR imaging after suffering a partial complex seizure.

A female, aged 29, was diagnosed three years previously as having secondarily generalized focal epilepsy. The seizures consisted in bouts of forced leftward oculocephalic version, lasting for 1-2 min. The patient had previously remained asymptomatic with pharmacological treatment (valproate 500 mg/12 h per os). She returned to the emergency department after presenting several focal crises with characteristics similar to those at the time of diagnosis. The general and neurological examinations were normal. Her general work-up, electrocardiogram and chest X-ray showed no pathological findings. Three days after admission, an MRI scan was performed and it revealed the existence of a cortical-subcortical lesion in the right middle frontal gyrus, with poor definition, hyperintense in T2, DP and FLAIR sequences, diffusely enhanced after administration of intravenous (IV) contrast (Fig. 1). The electroencephalogram showed normal baseline cerebral activity, with slowirritative focality in the frontal region of the right cerebral hemisphere. In view of these results, treatment was begun with oral valproate and IV levetiracetam, with an immediate improvement being observed with remission of the seizures.

The patient was re-assessed three months later and remained asymptomatic, presenting normal general and neurological examinations. The follow-up MRI did not show any of the parenchymatous lesions reported earlier (Fig. 2).

Recent advances in MRI provide new opportunities for the early identification of neuronal damage and the areas affected in an epileptic seizure.⁴ Generally speaking, the radiological changes reflected in MRI are related to metabolic response, increased neuronal activity and greater vascular provision during the seizure.⁵

Vasogenic oedema may occur due to the bursting of the blood-brain barrier and increased vascular flow at the focus of the epileptogenous activity, manifested through MRI by hyperintensity in T2 and FLAIR, areas of cerebral hypervascularization in the angio-MRI perfusion study and leptomeningeal or gyriform enhancement with the administration of IV contrast.⁶ There is also cytotoxic oedema, revealing restriction of diffusion in DWI images,⁴ thus supporting the idea that there is cell damage, reversible in these cases.⁵

Both types of oedema and especially cytotoxic oedema correlate with the frequency and duration of the crises. This justifies their more frequent description after status epilepticus and the fact that certain tests, such as cerebral angio-MRI and MRI with diffusion sequences, are normal in cases of isolated crises and even in short-lasting status epilepticus.⁶

Furthermore, increased energy demand during the seizure leads to an increase in the concentration of lactate in spectroscopic images. More controversial is the increase in N-acetylaspartate, which diminishes immediately after the convulsions.⁷

These lesions do not present any mass effect; on occasions, they may not take up any contrast and may affect different parts of the brain (with the temporal lobe most frequently involved). They may be unilateral or bilateral and their main characteristic is their transient nature, with an extremely variable interval until their resolution, ranging between 1 and 12 months.⁶

In view of these radiological findings, differential diagnosis must fundamentally rule out transient ischaemic

^{*} Please cite this article as: Gallardo Muñoz I, et al. Alteraciones cerebrales transitorias en resonancia magnética tras crisis epilépticas aisladas. Neurología 2011;26:434–6.

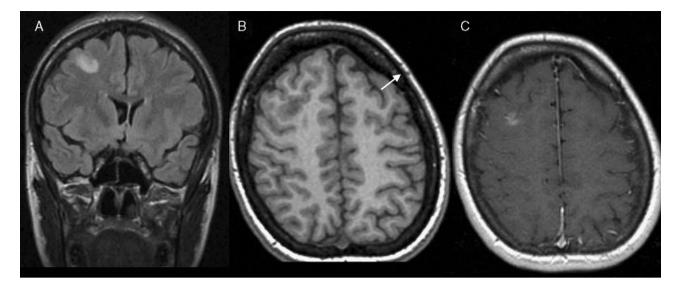

Figure 1 MRI of the brain showing hyperintensity of the FLAIR signal (A) in the grey matter of the right middle frontal gyrus. In T1-weighted EG 3D sequences (B) it is possible to observe a hypointense lesion enhanced after administration of gadolinium in the T1-weighted SE sequence (C).

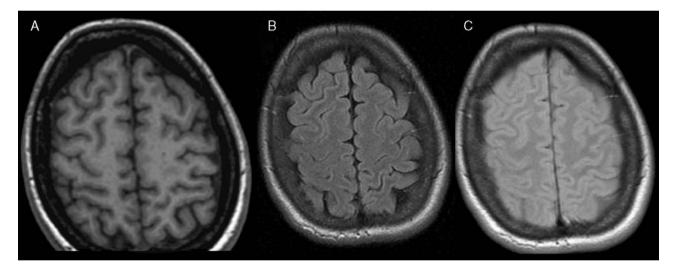

Figure 2 The follow-up study with T1-weighted EG 3D (A), DP (B) and FLAIR (C) sequences, performed after 3 months, shows the disappearance of the findings encountered on the previous MRI.

infarction, tumours such as astrocytoma, complicated migraine and infectious processes such as cerebritis.

Therefore, recognizing this kind of lesion in patients who have presented a convulsive seizure may avoid the need for invasive procedures such as cerebral biopsy. After several months have elapsed following the bout, we must conduct a further check-up with MRI, in order to ensure the transient and benign nature of the lesions.

References

- Rumack CM, Guggenheim MA, Fasules JW, Burdick D. Transient positive postictal computer tomographic scan. J Pediatr. 1980;97:263–4.
- Cohen-Gadol AA, Britton JW, Worrell GA, Meyer FB. Transient cortical abnormalities on magnetic resonance imaging after status epilepticus: case report. Surg Neurol. 2004;61: 479–82.
- Hicdonmez T, Utku U, Turgut N, Cobanoglu S, Birgilis B. Reversible postictal MRI change mimicking structural lesion. Clin Neurol Neurosurg. 2003;105:288–90.
- 4. Huang YC, Weng HH, Tsai YT, Huang YC, Hsiao MC, Wu CY, et al. Periictal magnetic resonance imaging in status epilepticus. Epilepsy Res. 2009;86:72–81.
- 5. Cole AJ. Status epilepticus and periictal imaging. Epilepsia. 2004;45:72-7.
- 6. Campello-Morer I, Sánchez-Huelva A, Deya-Arbona E, De Miguel-Sebastián P, Chulilla JL. Lesiones focales transitorias en

resonancia magnética tras una primera crisis epiléptica. Rev Neurol. 2005;41:317–9.

7. Briellmann RS, Wellard RM, Jackson GD. Seizure-associated abnormalities in epilepsy: Evidence from MR imaging. Epilepsia. 2005;46:760–6.

- I. Gallardo Muñoz^{a,*}, M. Portero de la Torre^a,
- F. Bravo-Rodríguez^a, S. Valenzuela Alvarado^b

^a Sección de Neurorradiología Diagnóstica y Terapéutica, Servicio de Radiología, Hospital Universitario Reina Sofía, Córdoba, Spain ^b Servicio de Neurología, Hospital Universitario Reina Sofía, Córdoba, Spain

* Corresponding author. *E-mail address*: inmaculadagallardo@yahoo.es (I. Gallardo Muñoz)

doi:10.1016/j.nrleng.2011.01.005

Magnetic resonance and ophthalmoscopy in a case of fat embolism syndrome $^{\dot{x},\dot{x}\dot{x}}$

Resonancia magnética y oftalmoscopia en un caso de síndrome de embolismo graso

Sir,

Fatty Embolism Syndrome (FES) is an uncommon yet potentially fatal complication of long bone fractures. Its hallmark is the classic triad consisting of hypoxaemia, neurological alteration, and petechial skin rash. Minor diagnostic criteria include tachycardia, fever, anaemia, thrombocytopenia, abnormal ophthalmoscopic findings, and fatty particles in sputum, or urine. According to Gurd's criteria (Table 1), the diagnosis is made when at least one major and four minor criteria are present.¹

The diagnosis is largely clinical, but cerebral magnetic resonance imaging (MRI) can reveal characteristic acute lesions in the central nervous system (CNS).

We report a new case of FES with distinctive findings on the MRI and on ophthalmoscopic images.

A 25 year old previously healthy male patient presented a bilateral femoral fracture following a cycling accident, without evidence of head trauma. He was admitted to our centre with a score of 15 on the Glasgow scale (GCS) and without any alterations in the neurological examination; bone traction was immediately put into place. Twenty-four hours later, he developed respiratory failure and decreased level of consciousness requiring emergency oro-tracheal intubation and mechanical ventilation. In view of the severity and vital urgency of the clinical picture, a neurological examination was not performed prior to intubation. A cranial computerized tomography (CT) was normal and a chest CT revealed bilateral alveolar consolidation. The examination of the *fundus oculi* revealed cotton wool exudate and bilateral macular oedema (Fig. 1). Surgical reduction with internal fixation of the fractures was performed 20 days after admission. On the cerebral

Table 1 Gurd's criteria.

| Major criteria |
|---|
| Petechiae |
| Respiratory symptoms + bilateral radiographic |
| abnormalities |
| Brain signs unrelated to other conditions |
| Minor criteria |
| Tachycardia > 110 bpm |
| Pyrexia > 38.5 °C |
| Emboli present in the retina on ophthalmoscopic |
| examination |
| Fatty particles present in urine |
| Unexplained drop in haematocrit or platelet count |
| Increased GSR |
| Fatty particles in sputum |
| |

GSR, glomerular sedimentation rate.

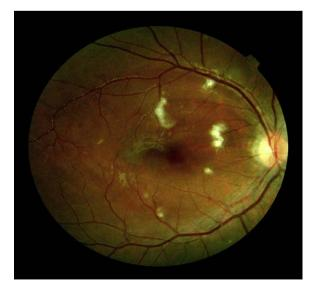

Figure 1 Cotton-wool exudates and macular oedema on oph-thalmoscopic examination.

^{*} Presented in part as a poster at the 19th Congress of the European Neurological Society. Milan, June, 2009.

^{**} Please cite this article as: Resonancia magnética y oftalmoscopia en un caso de síndrome de embolismo graso. Neurología 2011;26:436–8.