

CIRUGÍA ESPAÑOLA

www.elsevier.es/cirugia



Image of the month

Perforated cecal diverticulum mimicking acute appendicitis☆



Divertículo cecal perforado que simula apendicitis aguda

Javier Gómez Sánchez,* Rocio Forneiro Pérez, María Dolores Hernández García, Benito Mirón Pozo

Cirugía General, Hospital Clínico San Cecilio, Granada, Spain

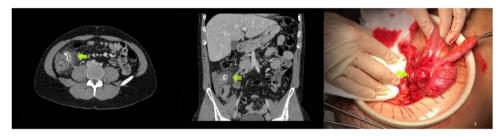



A 33-year-old man consulted for abdominal pain of 2 days' evolution radiating to the right iliac fossa with fever of 38.3 °C. Laboratory tests showed leukocytosis of 13,480 cells/mL and C-reactive protein of 56 mg/l. An abdominal CT scan was performed, showing a thickened tubular structure with calcifications in its interior depending on the cecum, with inflammatory changes suggestive of acute appendicitis (Fig. 1).

A laparotomy was performed where a normal calibre appendix was visualised and the presence of a perforated cecal diverticulum with enterolithiasis inside it, adjacent to the ileocaecal valve was observed (Fig. 1), so an ileocecectomy with mechanical lateral anastomosis was performed.

Financing

This article received no funding.

Conflict of interests

The authors have no conflict of interests to declare.

^{*} Please cite this article as: Gómez Sánchez J, Forneiro Pérez R, Hernández García MD, Mirón Pozo B. Divertículo cecal perforado que simula apendicitis aguda. Cir Esp. 2021. https://doi.org/10.1016/j.ciresp.2021.06.008

^{*} Corresponding author.

E-mail address: Javiergomezsanchez.jg@gmail.com (J. Gómez Sánchez).

^{2173-5077/ 🔘 2021} AEC. Published by Elsevier España, S.L.U. All rights reserved.