

# CIRUGÍA ESPAÑOLA

#### www.elsevier.es/cirugia



### **Original article**

## Scarless Neck Thyroidectomy Using Bilateral Axillo-breast Approach: Initial Impressions After Introduction in a Specialized Unit and a Review of the Literature<sup>☆</sup>



## Enrique Mercader Cidoncha,<sup>a,1,\*</sup> Iñaki Amunategui Prats,<sup>a,1</sup> José Luis Escat Cortés,<sup>a</sup> Irene Grao Torrente,<sup>a</sup> Hyunsuk Suh<sup>b</sup>

<sup>a</sup> Sección de Cirugía Endocrino-Metabólica, Servicio de Cirugía General y Aparato Digestivo, Hospital Universitario Gregorio Marañón, Madrid, Spain

<sup>b</sup> Department of Surgery, Mount Sinai Hospital, New York, NY, USA

#### ARTICLE INFO

Article history: Received 23 August 2018 Accepted 25 November 2018 Available online 16 February 2019

Keywords:

Endoscopic thyroidectomy Scarless thyroidectomy Bilateral axillo-breast approach BABA endoscopic thyroidectomy

#### ABSTRACT

Introduction: The extracervical approach for thyroidectomy remains widely unknown in our country. Its main aim is to avoid a cervical scar while maintaining the same safety profile of conventional thyroidectomy. The objective is to communicate our experience after the first 15 cases using the endoscopic bilateral axillo-breast approach (BABA) and to review critical points described in literature.

*Methods*: Between June 2017 and June 2018, 15 endoscopic thyroidectomies were performed using the BABA extracervical approach, locating incisions in axillary folds and areolar borders. Indications were benign goiter and suspicious nodule (Bethesda 3 and 4).

*Results:* All 15 cases (12 patients) were treated using the extracervical endoscopic technique. We performed 5 total thyroidectomies, 7 hemithyroidectomies and 3 completion thyroidectomies. Mean surgical time for total thyroidectomy was 285 min and 210 min for hemithyroidectomy. The average hospital stay was 1.67 days. With a mean follow-up of 7.73 months, rates of transient and definitive hypoparathyroidism were 37% and 0%, and transient recurrent nerve palsy occurred in one case. Anterior chest paraesthesia rate was 80%, which were mild and resolved within the first month. The degree of cosmetic satisfaction is very high.

*Conclusion:* Our experience with endoscopic bilateral axillo-breast approach thyroidectomy is short but satisfactory. It is a reproducible procedure that requires extensive experience in endocrine and endoscopic surgery. Extracervical approaches are an alternative for selected

\* Corresponding author.

2173-5077/ 🔘 2018 AEC. Published by Elsevier España, S.L.U. All rights reserved.

<sup>\*</sup> Please cite this article as: Mercader Cidoncha E, Amunategui Prats I, Escat Cortés JL, Grao Torrente I, Suh H. Tiroidectomía sin incisión cervical por abordaje endoscópico biaxilo-biareolar. Primeras impresiones tras su introducción en una unidad especializada. Revisión de la literatura. Cir Esp. 2019;97:81–88.

E-mail address: emercadercidoncha@gmail.com (E. Mercader Cidoncha).

<sup>&</sup>lt;sup>1</sup> Enrique Mercader and Iñaki Amunategui are coauthors in this publication.

patients who are especially concerned about cervical scarring and are not intended to displace conventional thyroidectomy, which is the current gold standard. Our Scientific Society should explore these approaches to establish coherent indications and limitations. © 2018 AEC. Published by Elsevier España, S.L.U. All rights reserved.

#### Tiroidectomía sin incisión cervical por abordaje endoscópico biaxilobiareolar. Primeras impresiones tras su introducción en una unidad especializada. Revisión de la literatura

#### RESUMEN

Introducción: El abordaje extracervical para tiroidectomía es poco conocido en nuestro país. Su principal fin es evitar la cicatriz cervical, manteniendo el perfil de seguridad de la tiroidectomía convencional. El objetivo es comunicar nuestra experiencia tras los primeros 15 casos empleando el abordaje endoscópico biaxilo-biareolar (BA-BA) así como revisar los puntos críticos descritos en la literatura.

*Métodos*: Entre junio de 2017 y junio de 2018 se realizaron 15 tiroidectomías endoscópicas empleando abordaje extracervical BA-BA, ubicando incisiones en pliegues axilares y bordes areolares. Las indicaciones fueron bocio benigno y nódulo sospechoso (Bethesda 3/4).

Resultados: Los 15 casos (12 pacientes) se abordaron completamente por BA-BA. Se realizaron 5 tiroidectomías totales, 7 hemitiroidectomías y 3 totalizaciones. El tiempo quirúrgico medio para tiroidectomía total fue de 285 min y para hemitiroidectomía, de 210 min. El tiempo medio de ingreso fue de 1,67 días. Con un seguimiento medio de 7,73 meses, la tasas de hipoparatiroidismo transitorio y definitivo fueron del 37% y del 0% y se produjo parálisis recurrencial transitoria en un caso. Tasa de disestesias centrotorácicas del 80%, leves y resueltas en el primer mes. El grado de satisfacción cosmética es muy elevado.

Conclusión: Nuestra experiencia empleando el abordaje BA-BA es corta pero satisfactoria. Es un procedimiento reproducible que requiere experiencia en cirugía endocrina y endoscópica. Los abordajes extracervicales son una alternativa para pacientes seleccionados con especial preocupación por la cicatriz cervical y no pretenden desplazar a la tiroidectomía convencional, el *gold estandard* actual. Nuestra sociedad científica debe explorar estos abordajes para sentar indicaciones y limitaciones coherentes.

© 2018 AEC. Publicado por Elsevier España, S.L.U. Todos los derechos reservados.

#### Introduction

Remote access thyroidectomy procedures aimed at avoiding cervical scars after thyroidectomy have recently appeared on the scene of Spanish endocrine surgery. These techniques first appeared in Asia, where cervical scars have a deleterious social impact.<sup>1–4</sup>

Although direct cervical endoscopic approaches have previously been developed in Europe, such as the videoassisted thyroidectomy by Miccoli,<sup>5–8</sup> conventional thyroidectomy (ConT) remains the gold standard, with very low morbidity rates and whose only permanent sequela is the visible cervical scar.

Today, the role of extracervical endoscopic approaches (bilateral axillo-areolar, transoral with vestibular or transaxillary approach) in our setting has yet to be defined. Their clearest advantage is the avoidance of cervical scars, an issue that concerns our patients, although it has yet to be resolved whether this technique provides other advantages.

The implementation of these approaches requires an experience in endocrine and laparoscopic surgery. At the very

least, these techniques should be required to meet the safety profile of ConT.  $^{9\mathchar`-12}$ 

Our unit decided to explore these procedures by selecting a safe, reproducible and economically feasible approach: the endoscopic bilateral axillo-breast approach (BABA). The use of this technique is widespread in Asia, and series with large patient groups have reported excellent results.<sup>10,11</sup>

The aim of this article is to communicate our first impressions after the implementation of the BABA endoscopic approach, as well as to compare certain key points with reports by experienced authors.

#### Methods

We designed a descriptive study based on prospectively collected data from a cohort of 15 cases with thyroid pathology who underwent partial or total thyroidectomy (TT) between June 2017 and June 2018 by the endoscopic BABA approach.

The entire cohort was diagnosed following the standard protocol of our unit: ultrasound with FNA of the dominant or most suspicious nodule in accordance with the ACR TI-RADS calculator and the Bethesda system.<sup>13,14</sup>

Palabras clave: Tiroidectomía endoscópica Abordaje extracervical Tiroidectomía sin cicatriz cervical Abordaje biaxilo-biareolar, BA-BA

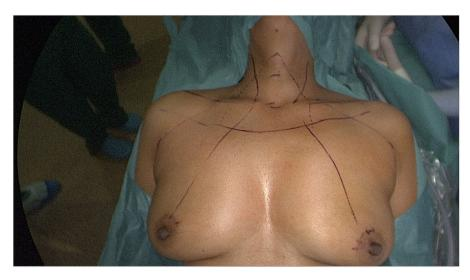

Fig. 1 - Placement of the patient and anatomic reference points.

The selection criteria to indicate the BABA approach were: (1) Bethesda 1–4 nodules measuring less than 5 cm; and (2) body mass index (BMI) <30. Excluded from the study were patients with oncological diagnosis, Graves Basedow's disease and patients with previous open surgery. Sex and age were not conditioning factors, nor was the coexistence of parathyroid pathology.

Patients who met the requirements for this approach gave their signed informed consent.

Demographic and diagnostic data were collected, as were data for surgical variables, including: technique, operative time, data related to nerve monitoring, number of visualized parathyroid glands and technical complications. Postoperative variables included: rate of hypoparathyroidism and recurrent paralysis, postoperative hematoma and the need for reoperation, central thoracic dysesthesia and infectious complications. Likewise, definitive anatomic pathology results and the need for re-admission were recorded.

#### Statistical Study

The SPSS program v21 (IBM, SPSS, Chicago, IL, USA) was used to calculate descriptive statistics: median±range.

#### Description of the Procedure

Under general anesthesia, the patient is placed in the supine position. A TriVantage<sup>TM</sup> endotracheal tube for nerve monitoring (Medtronic, Jacksonville, USA) is used and the main anatomical references are marked (Fig. 1). An adrenaline solution is injected in the future subcutaneous pathways. For both TT and hemithyroidectomy, 4 trocars are placed: two 5 mm trocars in the axillae and two 10–11 mm on the edge of the areolae.

With blunt dissection, subcutaneous tunnels are created that converge at the suprasternal notch, and  $CO_2$  is insufflated at 7 mmHg. Under endoscopic vision, the subplatysmal space is dissected to the thyroid cartilage. When there is enough working space, the surgery proceeds in a manner similar to conventional thyroidectomy, dividing the isthmus first and proceeding medial to lateral, caudal to cranial. Neuromonitoring is routinely used (NIM<sup>®</sup> 3.0 system Medtronic, Jacksonville, USA), following international protocols for intermittent monitoring.<sup>15</sup> Due to its high negative predictive value, an absolute value of V2 >200  $\mu$ V was considered a safety criterion. With a potential less than 100  $\mu$ V after lobectomy, the procedure is completed, in case of TT, given the risk of possible recurrent paralysis.<sup>16</sup>

During dissection, the parathyroid glands, RLN and EBSLN are identified and avoided. Finally, 20 cc of 0.25% bupivacaine are administered in the subplatysmal space. Drains are not used, and a compression bandage is applied over the flap.

Oral tolerance and ambulation are initiated 6 h later. All cases are managed with analgesia based on NSAIDs. Depending on pain control and calcemia, the patients are discharged 24–48 h later. It is recommended to keep the dressing on the flap for 3 days to favor skin/fascia adhesion.

Table 1 – Demographic Data of the Series.				
Case	Age	BMI	ASA	
1	67	23	2	
2	77	29	2	
3	58	27	2	
4	41	22	2	
5	43	27	1	
6	48	24	3	
7	62	27	2	
8	56	23	2	
9	53	24	1	
10	48	24	3	
11	54	29	1	
12	56	23	2	
13	26	17	2	
14	49	21	2	
15	53	24	1	
ASA: accos	smont of anosthotic r	ick according to the	Amorican	

ASA: assessment of anesthetic risk according to the American Society of Anesthesiologists score; BMI: body mass index.

Table 2 – Preoperative Thyroid Pathology Data.					
Case	Largest nodule (cm) measured by ultrasound	Indication	FNA (Bethesda)		
1	2	MNG+PHPT	2		
2	3	MNG	2		
3	3.3	MNG	2		
4	0.9	Suspicious nodule	4		
5	2.5	Suspicious nodule	4		
6	1.2	Suspicious nodule	3		
7	3	MNG	2		
8	1.5	Suspicious nodule	4		
9	2.5	MNG	2		
10	-	Contralateral cancer	-		
11	3.2	MNG	2		
12	0.7	Contralateral cancer	-		
13	1.5	Suspicious nodule	4		
14	3.5	MNG	2		
15	3.5	MNG (completion)	2		

MNG: multinodular goiter; PHPT: primary hyperparathyroidism; FNA: fine-needle aspiration.

#### Results

Between June 2017 and June 2018, 15 thyroidectomies were performed on 12 patients using the BABA endoscopic approach.

All the patients were women with a mean age of 52 and a mean BMI of  $24.69 \text{ kg/m}^2$  (Table 1).

The most frequent indication for surgery was benign nodular pathology (7 cases), one of which presented associated localized hypercalcemic primary hyperparathyroidism. The second most frequent indication was a suspicious thyroid nodule (Bethesda 3/4) (5 cases). Three completion hemithyroidectomies were performed: 2 due to differentiated contralateral cancer and deferred thyroidectomy in a case of bilateral MNG due to intraoperative signal loss. The measurements of the dominant nodules, FNA results and diagnoses are shown in Table 2. The techniques are described in Table 3. Patient number 1 underwent associated left upper parathyroidectomy. The mean duration of TT was 285 min (270–300 min), extended hemithyroidectomy 210 min (150–270 min) and that of completion hemithyroidectomy 195 min (150–240 min).

No conversion to open surgery was required in any case. There were also no major hemorrhagic complications. Anatomic pathology data are shown in Table 3.

The mean hospital stay was 1.67 days (1–3 days). Although a specific pain assessment scale was not used, information from drug administration records did not differ from the usual amount administered in conventional thyroidectomy. No narcotic pain medication was necessary.

With a mean follow-up time of 7.73 months (2–14 months), postoperative morbidity is shown in Table 4.

Complications related to the approach included: (a) clinically significant seroma in a patient that spontaneously reabsorbed in the first 2 weeks; and (b) 12 of the 15 patients (80%) presented central thoracic dysesthesias, all of which — except one—were mild in nature, did not require pharmacological treatment or only low doses of NSAIDs. The duration did not exceed 3 weeks, except in the aforementioned case, which presented significant hyperesthesia for almost 4 weeks.

There were no cases of cervical hematoma or reoperations. In addition, no cases of superficial or deep infection were observed. We detected no complications associated with the use of gas. There were no readmissions. Although a specific patient satisfaction survey was not used, the subjective perception of the surgical team when interviewing patients during follow-up is that all of them were very satisfied and would recommend this procedure.

#### Discussion

Today, ConT is the gold standard technique for thyroid disease, with a mortality of 0.065% and a low rate of complications in specialized units.<sup>17</sup>

Case	Surgical indication	FNA	Surgical technique	Definitive diagnosis
1	MNG+PHPT	2	TT+PT	Nodular hyperplasia+parathyroid adenoma
2	MNG	2	TT	Nodular hyperplasia
3	MNG	2	TT	Nodular hyperplasia
4	Suspicious nodule	4	Left hemi	Papillary microcarcinoma
5	Suspicious nodule	4	Right hemi	Follicular adenoma
6	Suspicious nodule	3	Right hemi	Papillary carcinoma T1b
7	MNG	2	TT	Nodular hyperplasia
8	Suspicious nodule	4	Left hemi	Follicular cancer T1b
9	MNG	2	Left hemi	Nodular hyperplasia
10	Contralateral cancer	-	Left hemi	Normal thyroid
			Comp	
11	MNG	2	TT	Nodular hyperplasia
12	Contralateral cancer	-	Right hemi Comp	Nodular hyperplasia, Hashimoto's thyroiditis
13	Suspicious nodule	4	Right hemi	Nodular hyperplasia
14	MNG	2	Right hemi	Nodular hyperplasia, Incidental microcarcinoma (3 mr
15	MNG	2	Right hemi Comp	Nodular hyperplasia

MNG: multinodular goiter; Hemi: hemithyroidectomy; PHPT: primary hyperparathyroidism; FNA: fine-needle aspiration; PT: parathyroidectomy; Comp: completion thyroidectomy; TT: total thyroidectomy.

Table 4 – Complications of the BABA Approach.			
Complications	n (%)		
Hypoparathyroidism (8 TT)			
Transient	3 (37)		
Permanent	0		
Recurrent laryngeal nerve injury			
Transient	1 (6.7)		
Permanent	0		
Cervical hematoma	0		
Thoracic hematoma	0		
Thoracic seroma	1		
Surgical site infection	0		
Tracheal injury	0		
Esophageal injury	0		
Central thoracic dysesthesia <30 days	12 (80)		
Central thoracic dysesthesia >30 days	0		
TT: total thyroidectomy.			

The only permanent sequela after this procedure is the cervical scar. This has led to extracervical approaches being developed in Asian countries, where extensive experience has shown favorable results, especially with the robotic version of this technique (Table 5).

This is the first characteristic to highlight: these are not new techniques, but new approaches. The BABA approach requires acquiring new knowledge for the creation of subcutaneous tunnels to access the thyroid, but once the work space is created, the technique is very similar to ConT. The anatomic view is familiar; therefore, it is a reproducible technique that allows surgeons to apply their experience in thyroid surgery. Although the location of the trocars provides adequate triangulation, endoscopic maneuverability will be the main difficulty we encounter, so a good background in endoscopic surgery is necessary.

Adequate patient selection is essential during the learning curve. In no case should the approach condition the indication or technique. Therefore, foreseeable difficulties should be avoided, such as those associated with obese patients, Graves-Basedow disease and pathologies with preoperative oncological diagnosis due to the possibility of associated central lymphadenectomy, a procedure that is not accessible during the learning curve. We included 5 patients with suspicious lesions (Bethesda 3/4), whose indication was diagnostic thyroidectomy, and if completion was required, this was able to be done with the same approach. Completion procedures were necessary in 2 patients with differentiated cancers. In case number 4, no completion was performed, in accordance with consensus guidelines.<sup>18</sup> In addition, one patient (number 9) had a type 1 loss of signal during the initial lobectomy that was not recovered, so the contralateral thyroidectomy was postponed. This patient presented vocal cord paresis for 30 days and had a subsequent completion procedure (case 15). The reoperations were performed by the BABA approach after a 3-month wait, and we have not observed any special technical difficulties.

The oncological indication is not a contraindication at hospitals with experience, and there are Korean series with more than one thousand patients. They are limited to low risk papillary cancer measuring less than 4 cm, with or without lymphadenectomy. The suspicion of RLN or visceral invasion are contraindications. The results do not seem to find differences in complete resection, and there are still no series with a sufficiently long follow-up, although Chai does not find significant differences in recurrence after 40.2 months in papillary thyroid carcinomas measuring 3–4 cm.<sup>19–22</sup>

Conventional laparoscopic surgery material with 4K imaging systems provides excellent image quality (Fig. 2). We have systematically used intermittent nerve monitoring adapted to endoscopic devices. The systematic review by Diogini about neuromonitoring in endoscopic surgery reported that only 30% monitor the vagus and 25% the EBSLN.<sup>23</sup> In our experience, dissection of the vascular bundle and vagus nerve monitoring are not an added difficulty.

We have also observed no subcutaneous emphysema or anesthetic complications related to the administration of subcutaneous  $CO_2$ , such as hypercapnia, pneumothorax or hemodynamic disorders,<sup>24</sup> although it is true that we work with low  $CO_2$  pressures (6–7 mmHg) as a preventive measure, as recommended by Ochiai et al.<sup>25</sup>

The surgical time is much longer and statistically significant in all the studies, from 1.5 to 2 times longer than ConT. In the series by Kim, the operative time for ConT was 82 min, compared to 130 min for an endoscopic BABA and 190 min for the robotic technique. Even in hospitals with experience, these times have not been reduced, and future reductions seem unlikely.<sup>11,19,26,27</sup> In our series, the TT time was 2.5 times longer than ConT (285 min vs 105 min), similar to hemithyroidectomy, and they are much higher than those of referral hospitals. Operative times are expected to start falling after 35–0 cases. However, in hemithyroidectomies, we have already observed a decreasing trend (Fig. 3).

We instilled the area of the subcutaneous flap with a local anesthetic. The effect of this maneuver improves pain control

Table 5 – Asian Experience With the BABA Approach.							
Author	Number of patients	Surgical time (min)	Hospital stay (days)	Transient recurrent laryngeal nerve palsy (%)	Permanent recurrent laryngeal nerve palsy (%)	Transient hypoparathyroidism (%)	Permanent hypoparathyroidism (%)
Kim <sup>40</sup>	123	NR	NR	4.9	0	23.4	0
Kwon <sup>41</sup>	44	178	3.4	11.4	0	18.2	2.3
Cho <sup>31</sup>	109	290	3.5	6.4	0.9	33	1.8
Kim <sup>42</sup>	300	175	3.9	2.6	0	23	1.3
Kwak <sup>30</sup>	206	239	3.4	0.5	NR	14.6	0.5
He <sup>22</sup>	50	118	5.1	2	0	20	0

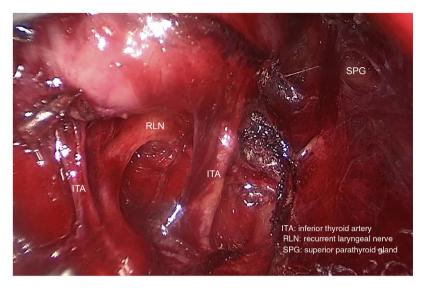

Fig. 2 - Endoscopic view of the left side.

and the consumption of postoperative analgesics the first 48 h after the intervention, in keeping with the study by Lee.<sup>28,29</sup>

We have not had cases of reoperation for hematoma related to asphyxia. The Korean series do not describe an increase in the incidence of postoperative hematoma, but given the greater dissection space where blood can accumulate, very active monitoring is necessary.<sup>19,26,30</sup>

In the immediate or deferred postoperative evaluation, several points are of interest:

- Postoperative pain was adequately controlled with NSAIDs.
  Some studies have even suggested a lower consumption of analgesics in the BABA approach, but our findings generally coincide with most of the literature.<sup>22,31</sup>
- Our mean hospital stay was 1.67 days, which is no different than in ConT. In Asian series, the hospitalization time is much longer (2.8–3 days), perhaps due to more complex procedures or cultural issues.<sup>26,27</sup>
- The rate of hypoparathyroidism was similar to ConT. Three of the eight patients with total thyroidectomies (in either one or two surgeries) had transient hypoparathyroidism

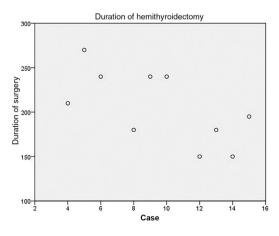

Fig. 3 - Evolution of hemithyroidectomy time.

(37%). All three recovered in the first 6 weeks. The 3 cases were also the first procedures performed (cases 1, 2 and 3) and were perhaps due to not having performed meticulous parathyroid dissection. From the fourth case on, none of the patients presented hypoparathyroidism. These same results are observed in the literature.<sup>10,27</sup>

- The rate of definitive recurrent paralysis was 0%, and we had one case of transient recurrent laryngeal nerve palsy in a particularly complicated left nerve (one injury out of 20 nerves at risk). It is in these situations where we have most noticed the limitation in maneuverability, which must be compensated with a meticulous surgical technique. The robotic approach provides a significant improvement in ergonomics, easing this difficulty. Although it is true that in Kim's series there is no significant difference observed between the endoscopic and robotic techniques in the rate of injury due to transient or permanent recurrence (3.8% vs 4.5%, P=.677, and 0.3% vs 0.7%, P=1), other authors have observed differences in the rate of recurrent palsy in oncological pathology, but without reaching statistical significance. On the other hand, although the robotic approach implies an increase in the cost per procedure, there are studies that highlight a shorter recovery time of the parathyroid function and the recurrent laryngeal nerve, in cases of injury, in the interventions performed using a robotic approach vs ConT. Likewise, there is literature that suggests a subjective improvement in voice quality and, perhaps, swallowing compared to ConT.<sup>26,27,32-34</sup>
- Regarding the rate of central thoracic dysesthesia, 2 prospective studies conducted by Kim have found alterations in sensitivity in 41.2% of patients with a resolution time of 3 months.<sup>35,36</sup> In our series, we asked our patients specific questions, and 80% reported some type of dysesthesia, usually mild and short in duration, except for one patient, with significant dysesthesia lasting one month. After reviewing the video of said surgery, we observed accidental injury to the pectoral fascia during the creation of the subcutaneous tunnel. This was the cause of the pain, and we believe that it is a critical technical point.

No other alterations have been described in the soft tissues used for access. Yu et al.<sup>37</sup> reviewed the interferences caused by the approach on imaging studies used to evaluate breast pathologies, finding no interferences during either diagnosis or breast surgery. This is logical considering that the plane of dissection is always subcutaneous.

Finally, satisfaction with the cosmetic outcome was very high in all the patients we have treated. This is the essence of extracervical approaches, and all the studies agree on their superiority to ConT.<sup>38,39</sup>

In our initial experience, thyroidectomy with the BABA approach is a reproducible procedure that requires surgical teams with experience in endocrine and endoscopic surgery. It would be difficult to say that remote-access thyroidectomy is superior to ConT, as the results of the latter are excellent and the former is technically more demanding. Its aim is to offer an alternative option to patients who do not want a neck scar. Extracervical approaches should not vary the indications for surgery and should have the same safety profile and results as ConT; therefore, proper patient section and indication are essential. The future of these approaches in our country is still uncertain, but we think there is a place for this and other approaches, although it has yet to be defined. In these decisions, our scientific society should play an active role to lay the foundations for its progression and limits.

#### Funding

This study has received no funding.

#### **Conflict of Interests**

Enrique Mercader, Iñaki Amunategui and José Luis Escat Cortés collaborate with Medtronic Ibérica S.A. as medical consultants.

#### Acknowledgements

The authors would like to thank Dr. William B. Inabnet, III and his team at Mount Sinai Hospital, Nueva York, for his generosity.

#### REFERENCES

- Ikeda Y, Takami H, Niimi M, Kan S, Sasaki Y, Takayama J. Endoscopic thyroidectomy by the axillary approach. Surg Endosc. 2001;15:1362–4. <u>http://dx.doi.org/10.1007/</u> <u>s004640080139</u> [accessed 30.07.18].
- Ikeda Y, Takami H, Tajima G, Sasaki Y, Takayama J, Kurihara H, et al. Total endoscopic thyroidectomy: axillary or anterior chest approach. Biomed Pharmacother. 2002;56 Suppl. 1). 72s–8s. Available from: http://www.ncbi.nlm.nih.gov/ pubmed/12487257 [accessed 30.07.18]
- 3. Ohgami M, Ishii S, Arisawa Y, Ohmori T, Noga K, Furukawa T, et al. Scarless endoscopic thyroidectomy: breast approach

for better cosmesis. Surg Laparosc Endosc Percutan Tech. 2000;10:1–4. Available from: http://www.ncbi.nlm.nih.gov/ pubmed/10872517 [accessed 30.07.18]

- Bärlehner E, Benhidjeb T. Cervical scarless endoscopic thyroidectomy: axillo-bilateral-breast approach (ABBA). Surg Endosc. 2008;22:154–7. <u>http://dx.doi.org/10.1007/</u> <u>s00464-007-9393-7</u> [accessed 30.07.18].
- Henry J-F, Sebag F. [Lateral endoscopic approach for thyroid and parathyroid surgery]. Ann Chir. 2006;131:51–6. Available from: http://linkinghub.elsevier.com/retrieve/pii/ S0003394405002063 [accessed 30.07.18]
- Gagner M, Inabnet BW, Biertho L. [Endoscopic thyroidectomy for solitary nodules]. Ann Chir. 2003;128:696– 701. Available from: http://www.ncbi.nlm.nih.gov/pubmed/ 14706880 [accessed 30.07.18]
- Inabnet WB, Jacob BP, Gagner M. Minimally invasive endoscopic thyroidectomy by a cervical approach. Surg Endosc. 2003;17:1808–11. <u>http://dx.doi.org/10.1007/s00464-002-8760-7</u> [accessed 30.07.18].
- Miccoli P, Berti P, Conte M, Bendinelli C, Marcocci C. Minimally invasive surgery for thyroid small nodules: preliminary report. J Endocrinol Investig. 1999;22:849–51. <u>http://dx.doi.org/10.1007/BF03343657</u> [accessed 30.07.18].
- Abdelgadir Adam M, Speicher P, Pura J, Dinan MA, Reed SD, Roman SA, et al. Robotic thyroidectomy for cancer in the US: patterns of use and short-term outcomes. Ann Surg Oncol. 2014;21:3859–64. Available from: http://www.ncbi.nlm.nih. gov/pubmed/24934584 [accessed 31.07.18]
- Alramadhan M, Choe JH, Lee JH, Kim JH, Kim JS. Propensity score-matched analysis of the endoscopic bilateral axillobreast approach (BABA) versus conventional open thyroidectomy in patients with benign or intermediate fineneedle aspiration cytology results, a retrospective study. Int J Surg. 2017;48:9–15. Available from: http://www.ncbi.nlm. nih.gov/pubmed/29017861 [accessed 31.07.18]
- Choi JY, Lee KE, Chung KW, Kim SW, Choe JH, Koo DH, et al. Endoscopic thyroidectomy via bilateral axillo-breast approach (BABA): review of 512 cases in a single institute. Surg Endosc Other Interv Tech. 2012;26:948–55.
- Anuwong A, Ketwong K, Jitpratoom P, Sasanakietkul T, Duh Q-Y. Safety and outcomes of the transoral endoscopic thyroidectomy vestibular approach. JAMA Surg. 2018;153:21. Available from: http://www.ncbi.nlm.nih.gov/pubmed/ 28877292 [accessed 24.05.18]
- Tessler FN, Middleton WD, Grant EG, Hoang JK, Berland LL, Teefey SA, et al. ACR Thyroid Imaging, Reporting and Data System (TI-RADS): white paper of the ACR TI-RADS Committee. J Am Coll Radiol. 2017;14:587–95. <u>http:// dx.doi.org/10.1016/j.jacr.2017.01.046</u>.
- Cibas ES, Ali SZ. The 2017 Bethesda system for reporting thyroid cytopathology. J Am Soc Cytopathol. 2017;6:217–22.
- Randolph GW, Dralle H. Electrophysiologic recurrent laryngeal nerve monitoring during thyroid and parathyroid surgery: international standards guideline statement. Laryngoscope. 2011;121 Suppl. 1:1–16.
- Stopa M, Barczyński M. Prognostic value of intraoperative neural monitoring of the recurrent laryngeal nerve in thyroid surgery. Langenbeck's Arch Surg. 2016;402:1–8. <u>http://dx.doi.org/10.1007/s00423-016-1441-0</u>.
- 17. Gómez-Ramírez J, Sitges-Serra A, Moreno-Llorente P, Zambudio AR, Ortega-Serrano J, Rodríguez MTG, et al. Mortality after thyroid surgery, insignificant or still an issue? Langenbeck's Arch Surg. 2015;400:517–22.
- Haugen BR, Alexander EK, Bible KC, Doherty G, Mandel SJ, Nikiforov YE, et al. 2015 American Thyroid Association Management Guidelines for adult patients with thyroid nodules and differentiated thyroid cancer. Thyroid. 2015;26. thy.2015.0020.

- Liu SY-W, Kim JS. Bilateral axillo-breast approach robotic thyroidectomy: review of evidences. Gland Surg. 2017;6:250– 7. Available from: http://gs.amegroups.com/article/view/ 14762/15497
- Yu HW, Chai YJ, Kim S, Choi JY, Lee KE. Robotic-assisted modified radical neck dissection using a bilateral axillobreast approach (robotic BABA MRND) for papillary thyroid carcinoma with lateral lymph node metastasis. Surg Endosc. 2018;32:2322–7. Available from: http://www.ncbi.nlm.nih. gov/pubmed/29101559 [accessed 24.05.18]
- 21. Chai YJ, Suh H, Woo J-W, Yu HW, Song R-Y, Kwon H, et al. Surgical safety and oncological completeness of robotic thyroidectomy for thyroid carcinoma larger than 2 cm. Surg Endosc. 2017;31:1235–40. Available from: http://www.ncbi. nlm.nih.gov/pubmed/27422244
- 22. He QQ, Zhu J, Zhuang DY, Fan ZY, Zheng LM, Zhou P, et al. Comparative study between robotic total thyroidectomy with central lymph node dissection via bilateral axillobreast approach and conventional open procedure for papillary thyroid microcarcinoma. Chin Med J (Engl). 2016;129:2160–6.
- Dionigi G, Kim HY, Wu C-W, Lavazza M, Materazzi G, Lombardi CP, et al. Neuromonitoring in endoscopic and robotic thyroidectomy. Updates Surg. 2017;69:171–9. Available from: http://www.ncbi.nlm.nih.gov/pubmed/ 28439772 [accessed 02.08.18]
- 24. Lee SN, Lee JH, Lee EJ, Lee JY, Kim JI, Son Bin Y. Anesthetic course and complications that were encountered during endoscopic thyroidectomy—a case report. Korean J Anesthesiol. 2012;63:363–7.
- Ochiai R, Takeda J, Noguchi J, Ohgami M, Ishii S. Subcutaneous carbon dioxide insufflation does not cause hypercarbia during endoscopic thyroidectomy. Anesth Analg. 2000;90:760–2. Available from: http://www.ncbi.nlm. nih.gov/pubmed/10702471 [accessed 02.08.18]
- 26. Kim SK, Woo JW, Park I, Lee JH, Choe JH, Kim JH, et al. Propensity score-matched analysis of robotic versus endoscopic bilateral axillo-breast approach (BABA) thyroidectomy in papillary thyroid carcinoma. Langenbeck's Arch Surg. 2017;402:243–50. <u>http://dx.doi.org/10.1007/</u> s00423-016-1528-7.
- 27. Kim WW, Kim JS, Hur SM, Kim SH, Lee SK, Choi JH, et al. Is robotic surgery superior to endoscopic and open surgeries in thyroid cancer? World J Surg. 2011;35:779–84.
- Lee J-H, Suh YJ, Song R-Y, Yi JW, Yu HW, Kwon H, et al. Preoperative flap-site injection with ropivacaine and epinephrine in BABA robotic and endoscopic thyroidectomy safely reduces postoperative pain. Medicine (Baltimore). 2017;96:e6896. Available from: http://www.ncbi.nlm.nih. gov/pubmed/28562541 [accessed 03.08.18]
- 29. Ryu J-H, Yom CK, Kwon H, Kim KH, Choi JY, Jung JW, et al. A prospective, randomized, controlled trial of the postoperative analgesic effects of spraying 0.25% levobupivacaine after bilateral axillo-breast approach robotic thyroidectomy. Surg Endosc. 2015;29:163–9. Available from: http://www.ncbi.nlm.nih.gov/pubmed/ 25119540 [accessed 03.08.18]
- 30. Kwak HY, Kim HY, Lee HY, Jung SP, Woo SU, Son GS, et al. Robotic thyroidectomy using bilateral axillo-breast approach: comparison of surgical results with open conventional thyroidectomy. J Surg Oncol. 2015;111:141–5. Available from: http://www.ncbi.nlm.nih.gov/pubmed/ 24898201 [accessed 24.05.18]
- 31. Cho JN, Park WS, Min SY, Han SA, Song JY. Surgical outcomes of robotic thyroidectomy vs conventional open

thyroidectomy for papillary thyroid carcinoma. World J Surg Oncol. 2016;14:1–7. <u>http://dx.doi.org/10.1186/s12957-016-</u>0929-y.

- Lee J, Chung WY. Robotic surgery for thyroid disease. Eur Thyroid J. 2013;752:93–101. Available from: https://www. karger.com/Article/FullText/350209
- 33. Bae DS, Koo DH. A propensity score-matched comparison study of surgical outcomes in patients with differentiated thyroid cancer after robotic versus open total thyroidectomy. World J Surg. 2018. Available from: http:// link.springer.com/10.1007/s00268-018-4802-8 [accessed 20.11.18]
- 34. Tae K, Kim KY, Yun BR, Ji YB, Park CW, Kim DS, et al. Functional voice and swallowing outcomes after robotic thyroidectomy by a gasless unilateral axillo-breast approach: comparison with open thyroidectomy. Surg Endosc. 2012;26:1871–7. <u>http://dx.doi.org/10.1007/s00464-011-2116-0</u> [accessed 20.11.18].
- 35. Kim S-J, Lee KE, Myong JP, Koo DH, Lee J, Youn Y-K. Prospective study of sensation in anterior chest areas before and after a bilateral axillo-breast approach for endoscopic/ robotic thyroid surgery. World J Surg. 2013;37:1147–53. <u>http://dx.doi.org/10.1007/s00268-013-1934-8</u> [accessed 06.08.18].
- 36. Kim S, Lee KE, Myong JP, Kwon MR, Youn Y-K. Recovery of sensation in the anterior chest area after bilateral axillobreast approach endoscopic/robotic thyroidectomy. Surg Laparosc Endosc Percutan Tech. 2011;21:366–71. Available from: http://content.wkhealth.com/linkback/ openurl?sid=WKPTLP:landingpage&an=00129689-201110000-00015 [accessed 06.08.18]
- Yu HW, Chai YJ, Kwon H, Kim S-J, Choi JY, Lee KE. Bilateral Axillo-Breast Approach Robotic Thyroidectomy (BABA RT) does not interfere with breast image follow-up. World J Surg. 2017;41:2020–5. <u>http://dx.doi.org/10.1007/s00268-017-3997-4</u> [accessed 06.08.18].
- 38. Koo DH, Kim DM, Choi JY, Lee KE, Cho SH, Youn Y-K. Indepth survey of scarring and distress in patients undergoing bilateral axillo-breast approach robotic thyroidectomy or conventional open thyroidectomy. Surg Laparosc Endosc Percutan Tech. 2015;25:436–9. Available from: http://www. ncbi.nlm.nih.gov/pubmed/26271022 [accessed 06.08.18]
- 39. Kwak HY, Kim HY, Lee HY, Jung SP, Woo SU, Son GS, et al. Robotic thyroidectomy using bilateral axillo-breast approach: comparison of surgical results with open conventional thyroidectomy. J Surg Oncol. 2015;111:141–5. <u>http://dx.doi.org/10.1002/jso.23674</u> [accessed 06.08.18].
- Kim BS, Kang KH, Kang H, Park SJ. Central neck dissection using a bilateral axillo-breast approach for robotic thyroidectomy: comparison with conventional open procedure after propensity score matching. Surg Laparosc Endosc Percutan Tech. 2014;24:67–72. Available from: http:// content.wkhealth.com/linkback/openurl?sid=WKPTLP: landingpage&an=00129689-201402000-00011 [accessed 19.11.18]
- Kwon H, Yi JW, Song R-Y, Chai YJ, Kim S, Choi JY, et al. Comparison of bilateral axillo-breast approach robotic thyroidectomy with open thyroidectomy for Graves' disease. World J Surg. 2016;40:498–504. <u>http://dx.doi.org/</u> <u>10.1007/s00268-016-3403-7</u> [accessed 19.11.18].
- Kim WW, Jung JH, Park HY. A single surgeon's experience and surgical outcomes of 300 robotic thyroid surgeries using a bilateral axillo-breast approach. J Surg Oncol. 2015;111:135–40. <u>http://dx.doi.org/10.1002/jso.23793</u> [accessed 19.11.18].