



## Image of the month

Massive Hepatolithiasis Due to Sump Syndrome<sup>☆</sup>

## Hepatolitiasis masiva secundaria a síndrome del sumidero

Unai de Andres Olabarria,<sup>\*</sup> Lorena García Bruña, Roberto Maniega Alba, Francisco Javier Ibáñez Aguirre

Servicio de Cirugía General y Digestiva, Hospital Galdakao-Usansolo, Galdakao, Bizkaia, Spain

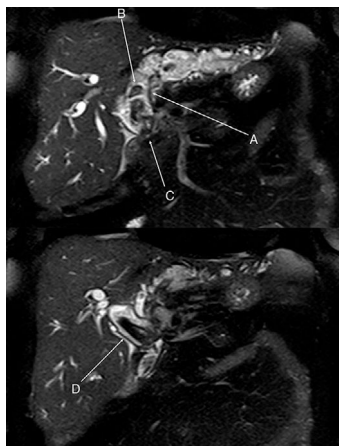

Fig. 1

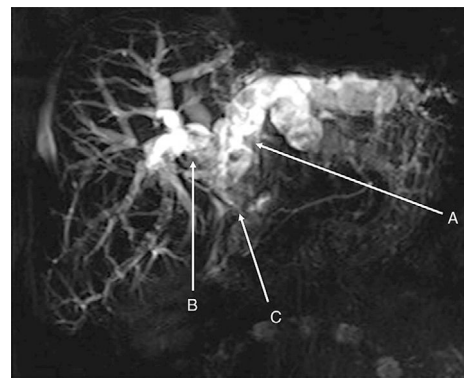

Fig. 2

The patient is a 77-years-old female with cholecystectomy for cholelithiasis at 27 years old. At 65 years old choledochoduodenostomy for choledocholithiasis was practiced, suffering after that a sump syndrome with numerous cholangitis.

After initial endoscopic treatment and given the bad evolution a magnetic resonance was conducted, showing a cholangitis with severe dilatation and lithiasis of the biliary tree except in the intrahepatic branches of the right hepatic duct and left hepatic fibrosis (Figs. 1 and 2).

Finally, a left hepatectomy, intraoperative right hepatic endoscopic lithotomy, choledochoduodenostomy resection and new Roux-en-Y hepaticojejunostomy was carried out.

The anatomopathological examination described an acute and chronic cholangitis with moderate steatosis (Grade II in Brunt scale) and portal and periportal fibrosis (Grade II in Metavir scale).

<sup>☆</sup> Please cite this article as: de Andres Olabarria U, García Bruña L, Maniega Alba R, Ibáñez Aguirre FJ. Hepatolitiasis masiva secundaria a síndrome del sumidero. Cir Esp. 2019;97:176.

<sup>\*</sup> Corresponding author.

E-mail address: [UNAI.DEANDRESOLABARRIA@osakidetza.net](mailto:UNAI.DEANDRESOLABARRIA@osakidetza.net) (U. de Andres Olabarria).