



## Video of the month

## Laparoscopic Assisted Repair of Morgagni Hernia and Extended Right Colectomy for Colon Cancer<sup>☆</sup>

### Reparación laparoscópica de la hernia de Morgagni y hemicolectomía derecha ampliada por neoplasia de colon

Antonio Rabal Fueyo,<sup>\*</sup> Irene Gómez Torres, Jesús Bollo Rodríguez, Eduard María Targarona Soler

Servicio de Cirugía General y del Aparato Digestivo, Hospital de la Santa Creu i Sant Pau, Barcelona, Spain



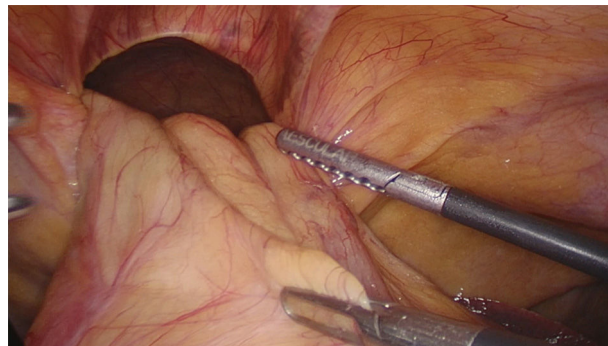

Video

We present the case of a 49-year-old woman who was referred to our department for abdominal pain and toxic syndrome. A CT scan revealed a transverse colon neoplasm associated with a right anterior diaphragmatic defect (Morgagni hernia) containing the entire colon proximal to the neoplasm. The patient was scheduled for extended right hemicolectomy and laparoscopy-assisted hernia repair.

The first step was to reduce the content of the diaphragmatic hernia, followed by the resection of the hernia sac. The defect had a diameter of 5 cm and was repaired using Proceed<sup>®</sup> mesh (15×15 cm) affixed with transcutaneous polypropylene sutures and with metal tackers. Afterwards, an extended right hemicolectomy was performed through a mini upper abdominal midline laparotomy. The patient presented a postoperative period without incident and was discharged on the 7th postoperative day (Video).

#### Appendix A. Supplementary Data

Supplementary material related to this article can be found, in the online version, at [doi:10.1016/j.ciresp.2018.02.016](https://doi.org/10.1016/j.ciresp.2018.02.016).

<sup>☆</sup> Please cite this article as: Rabal Fueyo A, Gómez Torres I, Bollo Rodríguez J, Targarona Soler EM. Reparación laparoscópica de la hernia de Morgagni y hemicolectomía derecha ampliada por neoplasia de colon. Cir Esp. 2018;96:300.

<sup>\*</sup> Corresponding author.

E-mail address: [arabal@santpau.cat](mailto:arabal@santpau.cat) (A. Rabal Fueyo).