

CIRUGÍA ESPAÑOLA

www.elsevier.es/cirugia



Original Article

Multicentre Study on Hepatic Adenomas st

José Manuel Ramia,^{a,*} Carmen Bernardo,^b Andrés Valdivieso,^c Cristina Dopazo,^d José María Jover,^e M. Teresa Albiol,^f Fernando Pardo,^g José Luis Fernandez Aguilar,^h Alberto Gutierrez Calvo,ⁱ Alejandro Serrablo,^j Luis Diez Valladares,^k Fernando Pereira,¹ Luis Sabater,^m Karim Muffak,ⁿ Joan Figueras^f

^a Unidad Hepatobiliopancreática, Servicio de Cirugía, Hospital Universitario de Guadalajara, Guadalajara, Spain

^b Sección Hepatobiliopancreática y de Trasplante Hepático, Servicio de Cirugía, Hospital Central de Asturias, Oviedo, Spain

^c Unidad Hepatobiliopancreática y de Trasplante Hepático, Servicio de Cirugía, Hospital de Cruces, Bilbao, Spain

^d Unidad Hepatobiliopancreática y de Trasplante Hepático, Servicio de Cirugía, Hospital Vall d'Hebron, Barcelona, Spain

^e Unidad Hepatobiliopancreática, Servicio de Cirugía, Hospital de la Cruz Roja, Getafe, Madrid, Spain

^fUnidad Hepatobiliopancreática, Servicio de Cirugía, Hospital Josep Trueta, Girona, Spain

^gUnidad Hepatobiliopancreática, Servicio de Cirugía, Clínica Universitaria de Navarra, Pamplona, Spain

^h Unidad Hepatobiliopancreática, Unidad de Gestión Clinica de Cirugía General, Digestiva y Trasplantes, Servicio de Cirugía, Hospital Carlos Haya, Málaga, Spain

ⁱ Unidad Hepatobiliopancreática, Servicio de Cirugía, Hospital Príncipe de Asturias, Alcalá de Henares, Madrid, Spain

^j Unidad Hepatobiliopancreática, Servicio de Cirugía, Hospital Miguel Servet, Zaragoza, Spain

^k Unidad Hepatobiliopancreática, Servicio de Cirugía, Hospital Clínico San Carlos, Madrid, Spain

¹Servicio de Cirugía, Hospital de Fuenlabrada, Fuenlabrada, Madrid, Spain

^m Unidad Hepatobiliopancreática, Servicio de Cirugía, Hospital Clínico Universitario, Valencia, Spain

ⁿ Unidad Hepatobiliopancreática, Servicio de Cirugía, Hospital Virgen de las Nieves, Granada, Spain

ARTICLE INFO

Article history: Received 18 September 2012 Accepted 16 December 2012 Available online 12 March 2014

Keywords: Adenoma Liver Surgery Review

ABSTRACT

Introduction: Hepatic adenomas (HA) are benign tumours which can present serious complications, and hence all were resected in the past. It has now been shown that those smaller than 3 cm not expressing β -catenin only result in complications in exceptional cases and therefore the therapeutic strategy has been changed.

Materials and method: Retrospective study in 14 HPB units. Inclusion criteria: patients with resected and histologically confirmed HA. Study period: 1995–2011.

Results: 81 patients underwent surgery. Age: 39.5 years (range: 14–75). Sex: female (75%). Consumption of oestrogen in women: 33%. Size: 8.8 cm (range, 1–20 cm). Only 6 HA (7.4%) were smaller than 3 cm. The HA median was 1 (range: 1–12). Nine patients had adenomatosis (>10 HA). A total of 51% of patients displayed symptoms, the most frequent (77%) being abdominal pain. Eight patients (10%) began with acute abdomen due to rupture and/or haemorrhage. A total of 67% of the preoperative diagnoses were correct. Surgery was scheduled for 90% of patients. The techniques employed were: major hepatectomy (22%), minor hepatectomy (77%), and one liver transplantation. A total of 20% were performed laparoscopically. The morbidity rate was 28%. There were no cases of mortality. Three

* Corresponding author.

^{*} Please cite this article as: Ramia JM, Bernardo C, Valdivieso A, Dopazo C, Jover JM, Albiol MT, et al. Estudio multicéntrico sobre adenomas hepáticos. Cir Esp. 2014;92:120–125.

E-mail address: jose_ramia@hotmail.com (J.M. Ramia).

^{2173-5077/\$ –} see front matter 🕜 2012 AEC. Published by Elsevier España, S.L. All rights reserved.

patients had malignisation (3.7%). The follow-up period was 43 months (range 1–192). Two recurrences were detected and resected.

Discussion: Patients with resected HA are normally women with large lesions and oestrogen consumption was lower than expected. Its correct preoperative diagnosis is acceptable (70%). The major hepatectomy rate is 25% and the laparoscopy rate is 20%. There was a low morbidity rate and no mortality.

© 2012 AEC. Published by Elsevier España, S.L. All rights reserved.

Estudio multicéntrico sobre adenomas hepáticos

RESUMEN

Introducción: El adenoma hepático (AH) es un tumour benigno que puede presentar graves complicaciones por lo que, clásicamente, todos eran resecados. Actualmente se ha demostrado que los menores de 3 cm, y si no expresan β -catenina, solo se complican excepcionalmente, lo que ha cambiado la estrategia terapéutica.

Material y métodos: Estudio retrospectivo en 14 unidades HPB. Criterio de inclusión: pacientes con AH resecado y confirmado histológicamente. Periodo de estudio: 1995–2011.

Resultados: Fueron intervenidos 81 pacientes. Edad: 39,5 años (rango: 14-75). Sexo: mujeres (75%). Consumo de estrógenos en mujeres: 33%. Tamaño: 8,8 cm (rango: 1-20 cm). Solo 6 AH (7,4%) eran menores de 3 cm. La mediana de AH fue 1 (rango: 1-12). Nueve pacientes presentaban adenomatosis (> 10 AH). El 51% de los pacientes presentaban síntomas; el más frecuente (77%) era dolor abdominal. Ocho pacientes (10%) comenzaron con abdomen agudo por rotura o hemorragia. El 67% de los diagnósticos preoperatorios fueron correctos. La cirugía fue programada en el 90% de los pacientes. Las técnicas fueron: hepatectomías mayores (22%), menores (77%) y un trasplante hepático. Un 20% fueron realizadas por laparoscopia. La morbilidad fue 28%. No hubo mortalidad. Tres pacientes presentaron malignización (3,7%). El seguimiento fue 43 meses (rango: 1-192). Se detectaron 2 recidivas que fueron resecadas.

Discusión: Los pacientes con AH resecados son habitualmente mujeres con lesiones grandes, con un consumo de estrógenos inferior al esperado. Su diagnóstico preoperatorio correcto es aceptable (70%). La tasa de hepatectomías mayores es 25% y la de laparoscopia, 20%. Hemos obtenido una baja morbilidad y nula mortalidad.

© 2012 AEC. Publicado por Elsevier España, S.L. Todos los derechos reservados.

Hepatic adenoma (HA) is a benign liver tumour which can present serious complications (rupture, haemorrhage, malignisation...). For this reason, traditionally most diagnosed HA have been resected.^{1–6} Some series have demonstrated that HA of less than 5 cm that do not express certain markers (β -catenin) only rarely produce complications.^{1,7} Therefore, it is now being suggested that some HA^{1,7} should be treated conservatively. Given this therapeutic change, the Hepato-Biliary Pancreatic (HPB) section of the AEC (Spanish Association of Surgeons) suggested performing a retrospective study of resected HA prior to undertaking a prospective study of the current treatment of hepatic adenoma.

Materials and Methods

This was a retrospective study performed in 14 HBP surgical units from January 1995 to December 2011. The inclusion criteria were patients with HA that had been resected and confirmed histologically. We were not able to establish how many patients with HA were assessed but not resected.

Data were gathered using a questionnaire which included the following variables: age, gender, oestrogen consumption, presence of HA related disease (glycogenosis, polyposis, tyrosinaemia...), size and number of HA, symptoms caused by the HA, preoperative radiological diagnosis and preoperative embolisation, type of surgery (elective or emergency), surgical technique used, and type of approach (laparotomy vs laparoscopy). Morbidity was measured using the Dindo-Clavien⁸ classification, histological studies were included and follow-up to quantify recurrence. Adenomatosis was defined as more than 10 HA.

Results

81 patients with HA underwent surgical resection (Table 1). The average age was 39.5 (range: 14–75). 75% of the patients were women. The mean body mass index was: 27 kg/m² (range: 21–41) Only 33% of the women had taken oral contraceptives (OC). No patient acknowledged having taken androgens or other anabolic steroids. One patient presented glycogenosis. The average size of the HA was 8.8 cm (range: 1–20 cm). The radiological diagnosis was made by ultrasound and computerised axial tomography (CT) in 100% of cases, and complemented with magnetic resonance imaging (MRI) in 67% of the patients. Only 6 HA (7.4%) were under 3 cm. The median nodules count in the patients who did not have

Palabras clave: Adenoma Hígado Cirugía Review

	Series	Males	Females	Р
n	81	20	61	
Age (years)	37.5	40.8	37.9	NS
BMI	27	29.1	26.4	NS
OC Consumption (%)	25	0	33	<.05
Size (cm) (range)	8.8 (1.5–20)	8.9 (1.5–20)	8.4 (3–20)	NS
Number of HA (mean)	1.1	1	1.32	NS
Adenomatosis	9 (11%)	2 (10%)	7 (11.5%)	NS
Symptomatic HA	41 (51%)	8 (40%)	33 (54%)	<.05
Abdominal pain	33 (77%)	5 (62.5%)	28 (84%)	<.05
Rupture/haemorrhage	8 (23%)	3 (37.5%)	5 (16%)	<.001
Correct preoperative diagnosis	54 (67%)	11 (55%)	43 (70%)	<.05
Emergency surgery	7 (8.6%)	4 (25%)	3 (5%)	<.001
Major hepatectomy	18 (22%)	4 (25%)	14 (23%)	NS
Laparoscopic surgery	16 (20%)	2 (10%)	14 (23%)	>.05
Morbidity	23 (28%)	11 (55%)	12 (19.6%)	<.001

adenomatosis was 1 (range 1–6). Nine patients presented adenomatosis

(>10 HA) (11%): 8 multifocal and one massive.⁹ 51% of the patients presented symptoms, the most common being abdominal pain. Preoperative diagnosis of HA was correct in 67% of the patients (n=54). The most common incorrect preoperative diagnoses were: hepatocarcinoma (n=5), focal nodular hyperplasia (FNH) (n=4), angiomyolipoma (n=1), and metastasis (n=1). In the remainder (n=16) there were doubts between FNH and HA.

Surgery was elective in 90% of cases (73/81). The 7 emergency operations were performed on complicated HA (rupture/haemorrhage); the eighth patient with haemorrhage was embolised and underwent elective surgery. The techniques used were: major hepatectomy (22%), minor hepatectomy (77%) and a liver transplant after prior resection as new lesions had appeared (right-sided hepatectomy). 20% of the operations were performed using a laparoscopic approach. Morbidity was 28% (n=23). The morbidity was divided into two groups according to severity: Clavien I–II: 82% (n=19) and major Clavien: III–IV: 18% (n=4). There was no mortality. In the histological study, 2 patients presented malignisation of

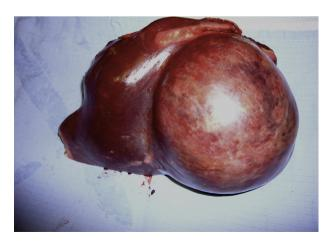

Fig. 1 – 11 cm hepatic adenoma with intra-tumoral bleeding in the left lateral sector.

the HA to hepatocarcinoma, and foci of severe dysplasia were found in another patient, which represented 3.7% of the total patients. Of these patients, one was a male with a single tumour of 11 cm (Fig. 1) and 2 were women: one had a tumour of 6 cm and the other had hepatic adenomatosis. The very few patients with malignisation do not enable statistical conclusions to be extracted on any parameter associated with malignisation. The median follow-up was 43 months (range: 1–192). 2 recurrences were detected and they were reoperated on.

A comparison of the parameters studied was performed between males and females (Table 1). The fundamental difference is a greater number of males presenting with rupture and haemorrhage, which implied more emergency surgery, greater morbidity and a lower rate of laparoscopic surgery. The women more frequently presented with abdominal pain.

We made a comparison between the patients presenting with acute abdomen (rupture/haemorrhage) and those which were uncomplicated (Table 2). The size, presence of adenomatosis and postoperative morbidity was greater in the group of complicated patients (P<.05).

Discussion

HA is an uncommon benign hepatic tumour, first described by Frerichs in 1861.^{1–5,10–14} They generally appear in healthy livers, there is usually only one and they tend to be of a variable size.^{1,2,13,15–18} Their incidence is approximately 1.3– 5 cases per million inhabitants.^{2,4,6,10,12,19} They mainly, but not exclusively, occur in young women (15–45) who have received treatment with OC, ^{1,2,5,10,16,18–20} and they only appear in 4.3% of males who have generally consumed anabolic steroids.^{1,13,21} Other risk factors for HA in males are: alcoholism, smoking and a high body mass index.¹⁹In our multicentre study 2 epidemiological findings are worthy of note: the high percentage of males comprising the series (25%), and the very low consumption of OC in the women (33%). This data is probably biased by retrospective gathering of information, because the rate of CO consumption in European patients with Table 2 - Comparison Between the Patients who Started With Acute Abdomen (Rupture/Haemorrhage) and Those who

Were Uncomplicated.						
	Series	Patients with rupture/haemorrhage	Patients without rupture/haemorrhage	Р		
n	81	8	73			
Age (years)	37.5	34.6	37.9	NS		
Females (%)	75	62.5	75	<.05		
Size (cm)	8.8	11.9	8.4	<.01		
Adenomatosis	9 (11%)	4 (50%)	5 (6.9%)	<.001		
Major hepatectomy	18 (22%)	2 (25%)	16 (22%)	NS		
Morbidity	23 (28%)	7 (88%)	16 (22%)	<.001		

HA is usually 85%–95%.¹⁶ Curiously, both of these findings, the high amount of males and low OC consumption, have been observed in a different study performed on HA in China.¹⁰

The etiopathogenesis of HA has not been fully clarified, although the relationship between the consumption of OC or anabolic steroids containing androgens and the formation of HA is obvious, and is also dose-dependent.^{1,2,4,5,13,14,21}HA is more frequent in patients with type Ia, III, and VI glycogenosis, where there is a greater risk of the HA becoming malignant, tyrosinaemias, galactosaemia, β -thalassaemias, steatohepatitis, haemochromatosis, familial polyposis and Fanconi because of the use of androgens as treatment.^{1,5,6,11,13,16,19,22,23} One of our patients presented glycogenosis as a disease associated with the HA.

Depending on the genotype, HA are classified as: HA with mutations in the HNF1 α gene, HA with mutations of the β -catenin gene and with no markers.^{16,19,20,23,24} This classification has prognostic importance, as the HA group with mutation of the β -catenin gene has a greater risk of malignisation.^{6,19,20} For reasons of financial costs, genotype markers are not used routinely in Spain. Histologically, they are subdivided into steatosic (when they present more than 60% macronodular steatosis), inflammatory or telangiectasic and unclassifiable.¹ This classification is important for therapeutic decision-making because, for example, telangiectasic HA have a greater tendency to rupture.¹

Diagnosing HA radiologically is not easy.^{10,25} The combined diagnostic sensitivity of the radiological techniques was 80%.^{12,17} In our series, which involved a long period of time, it was 54%. Traditional ultrasound, eco-Doppler and contrast ultrasound, multiphase CT scan and MRI,^{6,24,26–28} in particular,

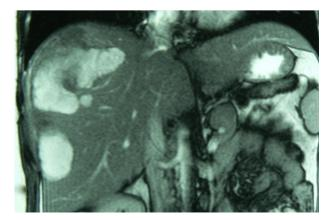

Fig. 2 - MRI: ruptured hepatic adenoma.

were the diagnostic methods most commonly used (Fig. 2). MRI with hepato-specific contrast can achieve 97% sensitivity and also enables the HA to be classified according to phenotype (steatosic vs inflammatory) which has therapeutic implications.^{24,27} PET/CT has been used to differentiate HA and FNH, obtaining promising results in a short series.^{6,26,27}

The first measure after diagnosis of HA is for the patient to stop taking CO or anabolic steroids, if they had been taking them, and for patients with glycogenosis to start dietary measures, and a radiological reassessment should be made after 3–6 months.^{4,6,7,10,16,28} A reduction in size and even the complete disappearance of lesions has been observed.^{2,4–6,16,28} Subsequently it has to be decided whether the HA should be resected.

The therapeutic strategy has changed in recent years. Traditionally, almost all HA were resected because of possible complications,^{1,5,7} but currently a more conservative strategy is being adopted and it is only accepted that HA greater than 5 cm^{6,11,16,22,29} should be resected. This cut-off point is because the risk of HA smaller than 5 cm becoming malignant or haemorrhaging is extremely low.^{2,13,22,29} Another accepted indication for resection is an HA which grows more than 1 cm between 2 successive controls,^{2,13} and another more contentious indication is to resect all HA diagnosed in males or in patients with glycogenosis because of the greater risk of complications.^{16,19,23}

There are differing opinions as to how to act with tumours under 5 cm. The debate concerns those measuring between 3 and 5 cm in particular, as there is a degree of consensus that HA of less than 3 cm should be monitored initially.^{1,2,13} There are no established protocols for the follow-up of unresected HA, although the most accepted is an annual MRI scan.^{4,16} Some authors recommend, almost systematically, puncture of the HA and inmunohistochemical analysis of the material obtained. If the result is positive for β -catenin, they recommend resection, because of the greater risk of malignant transformation. But not all authors agree with this approach, as it involves biopsy of all HA, which can entail complications, and the results with β -catenin are not all that reliable.^{1,7,13,16,23}

Surgery can be via laparotomy, or by the increasingly common laparoscopic approach, when feasible.^{4,7} The percentage of major hepatectomies in our series is similar to that published in the literature (25%).¹⁰ In elective surgery, mortality does not usually exceed 1% (none in our study) and morbidity varies between 5% and 30% (28% in our series). These figures rise considerably in emergency surgery.²⁹ The recurrence rate after resection in patients with single tumours is exceptional.¹⁶

The most serious long-term complication of HA, although uncommon, is malignisation.^{2,13,19,22,25} The exact mechanisms of malignant transformation are not known.²³ An evolution from adenoma to carcinoma due to the presence of a carcinoma inside the adenomatous tissue has been suggested, but it has not been possible to confirm this. Preoperative differentiation using imaging tests of HA which have become malignant and those which have not is very difficult.⁷ Serum α -fetoprotein is not helpful as it is usually normal.^{10,22}

The real incidence of malignisation of HA has not been clearly defined and is placed between 5% and 18%. ^{1,6,7,22} The systematic review of the literature on HA and malignisation undertaken in 2010 by Stoot et al. found an incidence of malignant transformation of 4.2% in all HA studied, and 4.5% in resected HA.¹³ This rate of malignant change is very similar to that of our series (3.7%). The average size of published cases of HA which have become malignant is large (10.5 cm), but the relationship between the size of the tumour and traditionally accepted malignant change could not be confirmed statistically.^{13,28} The smallest published case of a tumour which become malignant only measured 4 cm, but only 4.4% of HA which become malignant measure less than 5 cm.^{10,13}

It would be of the greatest interest to be able to define which HA are at a higher risk of malignisation in order to be able to remove them immediately.^{2,7} The following have been cited as possible factors: the consumption of androgens or anabolic steroids, male gender, patients with glycogenosis, patients with polyposis, the presence of dysplasia in percutaneous biopsy, the expression of high levels of β -catenin, non-steatosic HA and those larger than 5 cm.^{10,2,6,13,23,24}

Rupture or haemorrhage is another serious complication of HA.^{3,4,6} A systematic review of the literature undertaken in 2012 set the incidence of haemorrhage at 27% and of intraperitoneal rupture at 17.5%.³ Our series presents an incidence of 10%. Previous ingestion of OC and a size larger than 7 cm have been associated with rupture, although the rupture of an HA of 1 cm² has been described. No relationship has been observed between the number of HA and the appearance of this complication.³ In our study, the patients who presented rupture and haemorrhage had larger tumours (8.4 vs 11.9 cm) and a greater percentage of adenomatosis (44% vs 7%). Rupture is more common in inflammatory or telangiectasic HA.

When an HA ruptures, it is a serious situation which requires urgent action. Patients are usually (70% of cases) unaware that they have an HA, and suffer extreme abdominal pain and haemodynamic instability.^{4,6} After initial stabilisation, transarterial embolisation of the HA has been shown to be a very valuable therapeutic tool, as it avoids emergency surgery which has very high morbidity, 81% in our series, and embolisation can even avoid resection in certain cases (small tumours, patients with comorbidities...).^{0,5,25,28,29} But the major disadvantage is that embolisation is not always available, or, in a few cases, is ineffective. In these cases, emergency laparotomy is the treatment of choice, which includes resection or packing and excision at a second stage.^{7,25,28,29} Of our 8 cases which started with haemorrhage or rupture, 7 were operated on, and only one was embolised and underwent elective surgery. We believe that this is due to a combination of reasons: the low availability of emergency

embolisation in Spanish hospitals and because, in the earlier cases, it was not yet considered.

Hepatic adenomatosis is a very uncommon entity of unknown aetiology and there are barely a hundred published cases. It was described by Flejou in 1985 and defined as the presence of more than 10 adenomas in a healthy liver parenchyma; it occurs more commonly in women.^{3–6,12,16–18,30} It has been suggested that glucose metabolism disorders, obesity, HNF1- α mutations and steatohepatitis can be aetiological factors.^{4,5,18} There are 2 forms: multifocal and massive.^{6,9} Eight of our patients presented the multifocal form and one the massive form. The appearance of complications (bleeding, malignant change...) or symptoms (abdominal pain) with adenomatosis seem to be more common than with single adenomas.^{5,6,16–18,30} There is controversy over their treatment, although currently, it is increasingly conservative for patients with adenomatosis.¹⁸ Treatment varies between monitoring and liver transplant, although resection of lesions greater than 5 cm, especially if the β -catenin is positive, and monitoring of the other lesions is currently more common, as complete removal of all lesions is difficult because bilobar involvement is frequent.^{6,12,17,18,30} Our series includes 9 patients with adenomatosis who were treated by resection of the predominant lesions. One of the first patients was treated with a major hepatectomy and then transplant. Liver transplant is hardly ever used for this entity nowadays.¹

Radiofrequency ablation and transarterial embolisation are new therapeutic strategies which are used but have not yet been validated in the treatment of HA.^{1,4,6,10,13,21,31} The indications which are most accepted for this technique involve central or multiple lesions which require complex hepatectomies, steatosic livers, patients who are not suitable for surgery or women who wish to become pregnant.^{6,31} Radiofrequency ablation is particularly useful in lesions of less than 4 cm which should not be treated but simply monitored initially.^{6,31}

Conflict of Interest

The authors have no conflict of interests to declare.

REFERENCES

- Dokmak S, Paradis V, Vilgrain V, Sauvanet A, Farges O, Valla D, et al. A single-center surgical experience of 122 patients with single and multiple hepatocellular adenomas. Gastroenterology. 2009;137:1698–705.
- 2. Deneve JL, Pawlik TM, Cunningham S, Clary B, Reddy S, Scoggins CR, et al. Liver cell adenoma: a multicenter analysis of risk factors for rupture and malignancy. Ann Surg Oncol. 2009;16:640–8.
- Van Aalten SM, Man RA, Izjermans JNM, Terkivatan T. Systematic review of haemorrhage and rupture of hepatocellular adenomas. Br J Surg. 2012;99:911–6.
- 4. Huurman VA, Schaapherder AF. Management of ruptured hepatocellular adenoma. Dig Surg. 2010;27:56–60.
- 5. Ramia JM, Muffak K, Villar J, Garrote D, Ferron JA. Tumores hepáticos sólidos benignos. Cir Esp. 2005;77:247–53.
- 6. Van Aalten SM, Witjes CDM, de Man RA, Izjermans JNM, Terkivatan T. Can a decision-making model be justified in the

management of hepatocellular adenoma? Liver Int. 2012;32:28–37.

- 7. Cho SW, Marsh JW, Steel J, Holloway SE, Heckman JT, Ochoa ER, et al. Surgical management of hepatocellular adenoma. Take it or leave it? Ann Surg Oncol. 2008;15:2795–803.
- Clavien PA, Barkun J, de Oliveira ML, Vauthey JN, Dindo D, Schulick RD, et al. The Clavien-Dindo classification of surgical complications: Five-year experience. Ann Surg. 2009;250:187–96.
- 9. Chiche L, Dao T, Salame E, Galais MP, Bouvard N, Schmutz G, et al. Liver adenomatosis: reappraisal, diagnosis and surgical management: eight cases and review of the literature. Ann Surg. 2000;231:74–81.
- Lin H, van den Esschert J, Liu C, van Gulik TM. Systematic review of hepatocellular adenoma in China and other regions. J Gastroenterol Hepatol. 2011;26:28–35.
- Noels JE, van Aalten SM, van der Windt DJ, Kok NFM, de Man RA, Terkivatan T, et al. Management of hepatocellular adenoma during pregnancy. J Hepatol. 2011;54:553–8.
- 12. Moya A, Torres R, Mir J. Trasplante hepático en paciente con lesiones hepáticas benignas. Cir Esp. 2008;84:60–6.
- **13.** Stoot JHMB, Coelen RJS, de Jond MC, Dejong CHC. Malignant transformation of hepatocellular adenomas into hepatocellular carcinomas: a systematic review including more than 1600 cases. HPB. 2010;12:509–22.
- Farges O, Dokmak S. Malignant transformation of liver adenoma: an analysis of literature. Dig Surg. 2010;27:32–8.
- 15. Bioulac-Sage P, Laumonier H, Cubel G, Zucman Rossi J, Balabaud C. Hepatic resection for inflammatory hepatocellular adenomas: pathologic identification of micronodules expressing inflammatory proteins. Liver Int. 2010;30:149–54.
- 16. Shanbhouge A, Shah SN, Zaheer A, Prasad SR, Takahashi N, Vikram R. Hepatocellular adenomas: current update on genetics, taxonomy and management. J Comput Assist Tomogr. 2011;35:159–66.
- 17. Greaves WOC, Bhattacharya B. Hepatic adenomatosis. Arch Pathol Lab Med. 2008;132:1951–5.
- Vetelainen R, Erdogan D, de Graaf W, Ten Kate F, Jansen PLM, Gouma DJ, et al. Liver adenomatosis: re-evaluation of aetiology and management. Liver Int. 2008;28:499–508.
- 19. Bioulac-Sage P, Laumonier H, Couchy G, Le Bail B, Sa Cunha A, Rullier A, et al. Hepatocellular adenoma management and

phenotypic classification: The Bordeaux experience. Hepatology. 2009;50:481–9.

- 20. Marin N, Fernandez JL, Sanchez B, Suarez MA, Santoyo J. De la hiperplasia nodular focal al adenoma inflamatorio hepático. Cir Esp. 2011;90:200–1.
- 21. Socas L, Zumbado M, Perez-Luzardo O, Ramos C, Perez C, Hernandez JR, et al. Hepatocellular adenomas associated with anabolic androgenic abuse in bodybuilders: a report of two cases and a review of literature. Br J Sports Med. 2005;39:e27.
- 22. Farges O, Ferreira N, Dokmak S, Belghiti J, Bedossa P, Paradis V. Changing trends in malignant transformation of hepatocellular adenoma. Gut. 2011;60:85–9.
- Bioulac-Sage P, Balabaud C, Zucman Rossi J. Subtype classification of hepatocellular adenomas. Dig Surg. 2010;27:39–45.
- 24. Ronot M, Bahrami S, Calderro J, Valla DC, Bedossa P, Belghiti J, et al. Hepatocellular adenomas: accuracy of magnetic resonance imaging and liver biopsy in subtype classification. Hepatology. 2011;53:1182–91.
- Fontenelle MA, Chaib E, Abrao W, Carneiro LA, Cecconello I. Surgical management of spontaneous ruptured hepatocellular adenoma. Clinics. 2009;64:775–9.
- 26. Van den Esschert J, Bieze M, Beuers UH, van Gulik TM, Bennink RJ. Differentiation of hepatocellular adenoma and focal nodular hiperplasia using 18F-fluorcholine PET/CT. Eur J Nucl Med Mol Imaging. 2011;38:436–40.
- Van den Esschert JW, van Gulik TM, Phoa SSKS. Imaging modalities for focal nodular hyperplasia and hepatocellular adenoma. Dig Surg. 2010;27:46–55.
- Stoot JHMB, van der Linden E, Terpsttra OT, Schaapherder AFM. Life-saving therapy for haemorrhaging liver adenomas using selective arterial embolization. Br J Surg. 2007;94:1249–53.
- 29. Terkivatan T, de wilt JHW, de Man RA, van Rijn RR, Tilanus HW, Izjermans JNM. Treatment of ruptured hepatocellular adenoma. Br J Surg. 2001;88:207–9.
- Marin C, Robles R, Lopez A, Parrilla P. Adenomatosis hepatica multiple tratada con reseccion quirúrgica y radiofrecuencia. Cir Esp. 2010;88:337–8.
- 31. Van Vleeder MG, van Aalten SM, Terkivatan T, de Man RA, Leertouwer T, Ijzermans JNM. Safety and efficacy of radiofrequency ablation for hepatocellular adenoma. J Vasc Interv Radiol. 2011;22:787–93.