

José Manuel Lorente-Herce\*, Pablo Parra-Membrives, Daniel Díaz-Gómez, Darío Martínez-Baena, Macarena Márquez-Muñoz, Francisco Javier Jiménez-Vega

Unidad de Gestión Clínica, Enfermedades Digestivas, Hospital Universitario Virgen de Valme, Sevilla, Spain

\*Corresponding author.

E-mail address: [lorente82@gmail.com](mailto:lorente82@gmail.com) (J.M. Lorente-Herce).

2173-5077/\$ – see front matter

© 2011 AEC. Published by Elsevier España, S.L. All rights reserved.

## Paget-Schroetter Syndrome

### Síndrome de Paget-Schroetter

Paget-Schroetter Syndrome is a relatively uncommon but especially important disease as it affects healthy, young subjects.<sup>1</sup> Its management is controversial and usually requires medical, surgical and endovascular treatment.

We present the case of a 48-year-old woman, a smoker (20 pack-years) without any other prior medical history, who came to our Emergency Department due to pain and edema in the upper right extremity of less than 24 h duration. General physical examination was normal. The right upper limb presented venous congestion, also seen in the anterior chest. On venous ultrasound, no flow was observed in the right subclavian vein.

With the diagnosis of deep vein thrombosis of the upper right limb, we decided to carry out phlebography with a hollow fibrinolysis guide (0.035 mm) and at the same time intra-thrombus fibrinolysis was initiated with urokinase at an initial dose of 250 000 U and later 60 000 U/h. We ordered a series of radiological controls to follow the evolution and to be able to reposition the catheter. Forty-eight hours afterwards, and after having confirmed the lysis of the thrombus, it was decided to suspend fibrinolysis, perform angioplasty with an 8 mm×40 mm balloon, and initiate anticoagulation until surgery (Fig. 1). Four weeks afterwards, decompression surgery was performed with transaxillary resection of the first rib. On the routine post-operative phlebography examination, significant residual stenosis and the presence of abundant collateral circulation were observed, and an 8 mm×40 mm stent was implanted to correct the stenosis (Fig. 2). Currently, one year after surgery, the patient remains asymptomatic.

Paget-Schroetter syndrome is a primary thrombosis of the subclavian vein in the subclavian-axillary junction. It is caused by compression of the subclavian vein as it passes through the triangle created by the anterior scalene muscle, the first rib and the subclavius muscle and tendon.<sup>2</sup>

The incidence of this syndrome is 2 per 100 000 inhabitants. It affects young adults (mean age 32), mainly males (2:1),<sup>3</sup> in the dominant upper extremity. Some 80% of patients report

prior important physical activity with movements of external rotation and separation.

Classical symptoms include pain, edema and sensation of heaviness in the affected limb.<sup>4</sup> Onset is abrupt: in 85%<sup>1</sup> of cases, the symptoms start within 24 h of doing exercise.

Doppler ultrasound<sup>5</sup> is the first diagnostic technique required. In expert hands, it is very sensitive (78%–100%) and specific (82%–100%).<sup>6</sup> The following step is phlebography, with which thrombosis of the subclavian-axillary vein in the costoclavicular union and presence of abundant collateral circulation can be observed.<sup>1</sup> If an obstruction is not observed, the presence of collateral circulation always indicates a certain degree of stenosis. Provocation maneuvers, such as the separation of the extremity, may help in the diagnosis.<sup>1</sup>

There is no clear consensus regarding treatment. Nowadays, most authors agree that anticoagulants as a monotherapy offers poor results,<sup>7</sup> and it is therefore recommended to use associated fibrinolysis and surgical and/or endovascular treatment.<sup>8</sup>

Fibrinolysis with intra-thrombus urokinase or streptokinase in the acute phase (within 10 days) is very effective (up to 100%) and safe, making it the treatment of choice.<sup>5</sup> Given that



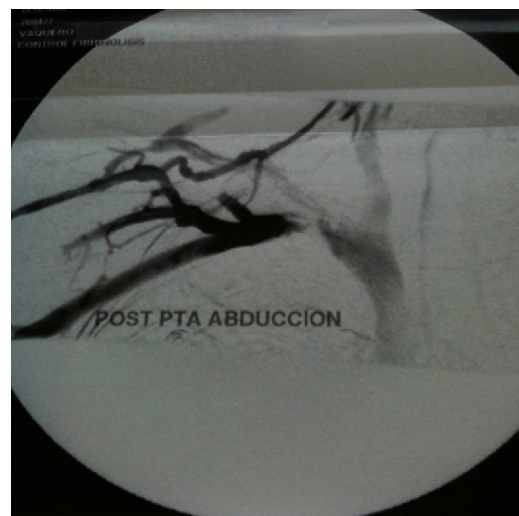

**Fig. 1 – Initial phlebography 48 h after onset, after fibrinolysis and angioplasty with provocation maneuvers.**

\* Please cite this article as: Botas Velasco M, Calvín Álvarez P, Vaquero Lorenzo F, Álvarez Salgado A, Álvarez Fernández LJ. Síndrome de Paget-Schroetter. *Cir Esp.* 2013;91:392-393.



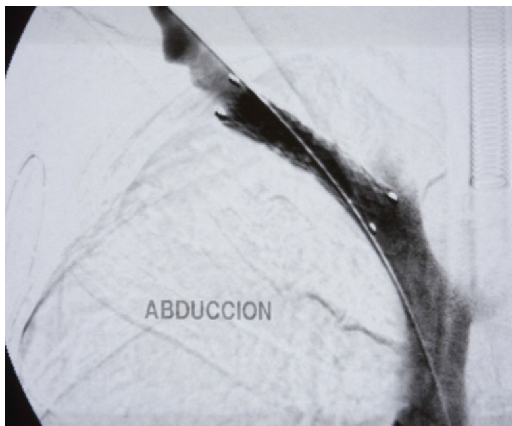

**Fig. 2 – Final result after resection of the first rib and stent implantation.**

the disappearance of the thrombus does not resolve the symptoms nor does it eliminate the venous compression, decompression surgery is recommended. Prior to surgery, angioplasty or the use of a stent are not indicated as they may further damage the endothelium and the joint may obstruct or even break the stent.<sup>4</sup>

The most widely used decompression technique<sup>2</sup> is transaxillary first rib resection as it has low morbidity and excellent esthetic results. Its main complications are injury to the long thoracic nerve, hemothorax and resection of the second rib. Other approaches, such as sternal dearticulation, claviclectomy or supra/infraclavicular approaches, have also been described. One of the advantages of the latter is the possibility to perform complete venous reconstruction<sup>9</sup> in cases with persistent symptoms or hemodynamic defects.

The timing of surgery is still a subject of debate. Some authors recommend 3 months after fibrinolysis, since the rate of complications is lower,<sup>5</sup> while the most recent series propose immediate surgery due to the risk of recurrence before surgery, and recovery is also faster.<sup>7</sup> Either way, patients should take anticoagulants for 3-6 months after decompression.

In the cases in which the results are suboptimal after surgery, angioplasty or stent placement can be considered, although, if possible, their use should be preferably avoided.<sup>7</sup>

In conclusion, Paget-Schroetter syndrome is an underdiagnosed pathology that affects young individuals in their dominant extremity. The most widely accepted management

is fibrinolysis as soon as possible, decompression surgery and anticoagulation, after which there are fewer side effects and more than 90% of patients return to their usual activities.

#### REFERENCES

1. Illig KA, Doyle AJ. A comprehensive review of Paget-Schroetter syndrome. *J Vasc Surg.* 2010;51:1538-47.
2. Azakie A, McElhinney DB, Thompson RW, Raven RB, Messina LM, Stoney RJ. Surgical management of the subclavian-vein effort thrombosis as a result of thoracic outlet compression. *J Vasc Surg.* 1998;28:777-86.
3. Guzzo JL, Chang K, Demos J, Black JH, Freischlag JA. Preoperative thrombolysis and venoplasty affords no benefit in patency following first rib resection and scalenectomy for subacute and chronic subclavian vein thrombosis. *J Vasc Surg.* 2010;52:658-63.
4. Schenider DB, Dimuzio PJ, Martin ND, Gordon RL, Wilson MW, Laberge JM, et al. Combination treatment of venous thoracic outlet syndrome: open surgical decompression and intraoperative angioplasty. *J Vasc Surg.* 2004;40:599-603.
5. Lee JT, Karwowski JK, Harris J, Haukoos JS, Olcott C. Long-term thrombotic recurrence after nonoperative management of Paget-Schroetter syndrome. *J Vasc Surg.* 2006;43:1236-43.
6. Chin EE, Zimmerman PT, Grant EG. Sonographic evaluation of upper extremity deep venous thrombosis. *J Ultrasound Med.* 2005;24:829-38.
7. Molina JE, Hunter DW, Dietz CA. Paget-Schroetter syndrome treated with thrombolytics and immediate surgery. *J Vasc Surg.* 2007;45:328-34.
8. Landry GJ, Liem TK. Endovascular management of Paget-Schroetter syndrome. *Vascular.* 2007;15:290-6.
9. Doyle A, Wolford HY, Davies MG, Adams JT, Singh MJ, Saad WE, et al. Management of effort thrombosis of the subclavian vein: today's treatment. *Ann Vasc Surg.* 2007;21:723-9.

Marta Botas Velasco\*, Pablo Calvín Álvarez,  
Fernando Vaquero Lorenzo, Andrés Álvarez Salgado,  
Luis Javier Álvarez Fernández

Servicio de Cirugía Vasculard, Hospital de Cabueñes, Gijón, Asturias,  
Spain

\*Corresponding author.

E-mail address: [martabotas@hotmail.com](mailto:martabotas@hotmail.com) (M. Botas Velasco).

2173-5077/\$ – see front matter

© 2011 AEC. Published by Elsevier España, S.L. All rights reserved.