

Revista Española de Cirugía Ortopédica y Traumatología



www.elsevier.es/rot

ORIGINAL ARTICLE

Long-term follow-up of tantalum monoblock acetabular component $\!\!\!\!\!\!\!^{\boldsymbol{\alpha}}$

R. Fernández-Fernández*, R. Barco-Laakso, E. Gil Garay

Servicio de Cirugía Ortopédica y Traumatología, Hospital La Paz, Madrid, Spain

Received 14 March 2011; accepted 15 May 2011

KEYWORDS	Abstract									
Total hip replacement;	<i>Objective:</i> To evaluate the clinical and radiological results of a tantalum acetabular monoblock with a mean follow-up of 12 years.									
Cementless implant; Tantalum; Osseointegration	Material and method: A prospective follow-up was performed on 23 hip replacements in 23 patients. The most frequent diagnosis was primary coxarthrosis (9 cases) and avascular necrosis (7 cases). The clinical results were assessed using the Merle D'Aubigne-Postel scale. The orientation of the components, the integration of the acetabula, and the presence of post-operative hiatus, or the appearance of radiolucent lines were evaluated. The polyethylene wear was measured using the Kim method. <i>Results:</i> The mean follow-up of the series was 12 years. All the implants were osseointegrated at the end of follow-up. The mean values of, pain, ability in walking, and mobility on the Merle D'Aubigne-Postel scale were 5.4, 5.2 and 4.4, respectively, at the end of follow-up. A post-operative hiatus had not been filled in one acetabulum, and 4 implants had non-progressive radiolucent lines in the area of the DeLee zone 1. <i>Conclusions:</i> Tantalum acetabular monoblocks have an excellent survival with follow-ups longer than ten years in primary hip surgery. © 2011 SECOT. Published by Elsevier España, S.L. All rights reserved.									
PALABRAS CLAVE										
Prótesis total de	Componente acetabular monobloque de tantalio. Seguimiento a largo plazo									
cadera;	Resumen									
Prótesis no cementada;	<i>Objetivo:</i> Valorar los resultados clínicos y radiológicos de un cotilo monobloque de tantalio con un seguimiento medio de 12 años.									
Tantalio; Osteointegración	Material y método: Se siguieron prospectivamente 23 prótesis de cadera en 23 pacientes. Los diagnósticos más frecuentes fueron coxartrosis primaria (9 casos) y necrosis avascular (7 casos). Los resultados clínicos fueron valorados con la escala de Merle D'Aubigne-Postel. Se midieron la orientación de los componentes, la integración de los cotilos y la presencia de hiatos post-operatorios o aparición de líneas radiolúcidas. El desgaste del polietileno fue medido con el método de Kim.									

* Please cite this article as: Fernández-Fernández R, et al. Componente acetabular monobloque de tantalio. Seguimiento a largo plazo. Rev esp cir ortop traumatol. 2011;55(5):352-357.

* Corresponding author.

1988-8856/\$ - see front matter © 2011 SECOT. Published by Elsevier España, S.L. All rights reserved.

E-mail address: rfdezfdez@yahoo.com (R. Fernández-Fernández).

Resultados: El seguimiento medio de la serie fue de 12 años. Todos los implantes se encontraban osteointegrados al final del seguimiento. Los valores medios de dolor, capacidad de deambulación y movilidad en la escala de Merle D'Aubigne-Postel fueron 5,4, 5,2 y 4,4 respectivamente al final del seguimiento. En un cotilo un hiato postoperatorio no se había rellenado y 4 implantes tenían líneas radiolúcidas no progresivas en la parte de la zona 1 de DeLee.

Conclusiones: Los cotilos monobloque de tantalio presentan una excelente supervivencia con seguimientos superiores a diez años en cirugía primaria de cadera.

© 2011 SECOT. Publicado por Elsevier España, S.L. Todos los derechos reservados.

Introduction

At present, cementless fixation of the acetabular component is the most widespread in primary arthroplasty of the hip. The survival of these implants depends on a series of factors, including the material, design, manufacturing process and method of sterilization, the osteoinductive and osteoconductive properties of the implant, and on the stability of the initial fixation of the acetabular cup.^{1–4} Good primary stability will foster osseointegration of the acetabular cup.⁵

New materials and designs have been developed in an attempt to improve implant survival. In 1997, tantalum began to be used in primary hip surgery. This material has certain characteristics that make it very attractive for the development of implants for orthopaedic surgery. It has a high friction coefficient with bone, which offers an outstanding primary fixation. Second, it is a material with close to 80% porosity and a pore size of 550 μ m, which favours osseointegration.⁶⁻⁹ Third, its 3 GPa modulus of elasticity is similar to that of subchondral bone (2 GPa), which, in addition to facilitating the growth of bone on the implant, also makes the distribution of loads more physiological, thereby decreasing bone resorption.⁸⁻¹⁰

Monoblock components are associated with a lower rate of wear between the polyethylene and the implant. The wear particles do not have access to the fundus of the implant since there are no holes for the insertion of screws. Because it does not require a system of fixation for the insert, the acetabular component can be thinner, making it possible to implant thicker polyethylenes.¹⁰⁻¹² The hypothesis of this paper is to determine whether the greater integration capacity of tantalum would improve the survival rate of these uncemented acetabular cups.

Material and method

Between March 1998 and March 1999, one of the authors (EGG) implanted 23 Hedrocel monoblock acetabular components (Implex Corp., Allendale, NJ) in our centre as part of a prospective study. The cup used was an elliptical tantalum acetabular cup with an equatorial diameter 2 mm greater than the polar diameter. The conventional polyethylene insert was compression moulded on the tantalum cup, penetrating to a depth of between 1 and 2 mm, leaving 2–3 mm of tantalum for the osseointegration of the implant.¹³ The acetabular cups had been sterilized in nitrogen with 30 kGy of cobalt gamma radiation (Table 1).

The series included 23 patients (10 males and 13 females): 12 left hips and 11 right hips. The mean age at the time of surgery was 63 years (range: 50–70 years) for men and 57 (range: 31–80) for women. Four patients were under the age of 40; 19 were between 50 and 70 years of age, and 4 patients were over the age of 70. The diagnoses included 9 primary arthrosis, 7 avascular necrosis, 2 pseudoarthrosis following subcapital fractures synthesized with cannulated screws, 1 post-traumatic arthrosis, 1 ankylosing spondylitis, and 1 hip dysplasia.

All the surgical interventions were performed with the patients lying on their side using a direct lateral approach (after Hardinge)¹⁴. The acetabulum was prepared with ball reamers. The component implanted was 1 mm larger than the last reamer in 6 cases and 2 mm larger in 2 cases. In the remaining 15 cases, the reamer and the implant were the same size, since the latter had a peripheral diameter that was oversized. This design did not allow for supplementary fixation with screws, as it was a monoblock implant. In 8 cases, milled autograft (taken from the last reamings) was added in the bottom of the acetabular cup.

On the femoral side, the decision as to the choice of implant depended on the patient's age, the femoral bone stock, and on the morphology of the proximal femur. In 17 cases, an uncemented Meridian stem (Howmedica, Rutherford, NJ, USA) was used. In the remaining 6 cases a cemented, Charnley Elite stem (Depuy, Warsaw, IN, USA) was used. In all cases, a 28-mm chromium-cobalt head was implanted.

All the patients received prophylactic intravenous antibiotic treatment, consisting of 1 g of cephazolin every 8 hours for 48 hours and anti-thrombotic prophylaxis with 40 mg of subcutaneous enoxaparin daily for 4 weeks. Drains were removed after 48 hours. Rehabilitation of walking was started at 48 hours using two canes and partial loading. Full loading was begun at six weeks.

All patients were prospectively assessed with postoperative clinical-radiological evaluations performed at 3, 6, and 12 months and then yearly after that. The clinical evaluation included the assessment of pain, function, and degree of joint mobility as per the Merle D'Aubigné-Postel rating scale that varies from 1 (continuous, disabling pain in any position, patients cannot walk and total mobility is less than 30°) up to 6 (patients are pain-free, walk normally, and their degree of joint mobility is greater than 211°). Degrees 5 and 6 are considered to be a good clinical outcome and degrees 4 and less are considered to represent a poor outcome.¹⁵

Case	Age	Side	Stem	Reamer	Cup	Graft	Diagnosis	Abs-0	Alt-0	Med-0	Hiatus	Abd-final	Alt-f	Med-f	Lines	Oste	eolysis
1	54	L	Meridian	52	52	Yes	Avascular necrosis	60	15	34		60	18	38	0	0	
2	52	R	Elite	50	50	Yes	Rheumatoid arthritis	46	32	26		46	31	28	0	0	
3	49	R	Elite	60	60	Yes	Rheumatoid arthritis	40	26	35		40	24	34	0	0	Dislocatior
4	75	R	Meridian	52	52	0	Coxarthrosis	50	32	28		50	32	28	0	0	
5	80	L	Elite	52	52	0	Coxarthrosis	50	25	35		48	24	32	Zones 1, 2	0	
6	67	R	Meridian	49	50	Yes	Coxarthrosis									Lost to follow-up	
7	75	R	Elite	49	50	0	Coxarthrosis	40	25	26		39	26	30	0	0	
8	31	R	Meridian	48	48	Yes	Avascular necrosis	54	15	25		54	25	25	0	0	
9	31	L	Meridian	48	48	Yes	Avascular necrosis	54	32	32		54	32	32	0	0	
10	53	R	Meridian	54	54	0	Avascular necrosis	45	26	35		44	27	37	0	0	
11	66	L	Meridian	49	50	0	Coxarthrosis	52	32	28	Zone 2	50	27	31	0	0	
12	70	R	Meridian	49	50	0	Avascular necrosis		25								Deceased
13	64	L	Meridian	56	56	0	Coxarthrosis	41		37	Zone 2	42	30	38	Hiatus persists	0	
14	47	R	Meridian	50	50	0	Post-traumatic coxarthrosis	41	25	38		44	25	35	0	0	
15	55	L	Meridian	49	49	Yes	Avascular necrosis	55	25	30	Zone 2	56	25	30	Zone 1	0	
16	74	L	Meridian	52	52	0	Coxarthrosis	46	32	34		48	24	36	0	0	
17	66	L	Meridian	52	52	0	Coxarthrosis	38	31	36		37	8	35	0	0	
18	67	R	Meridian	50	50	0	Subcapital fracture	48	28	26		47	28	28	0	0	Fracture
19	68	L	Meridian	58	58	0	Avascular necrosis	45		28		45	28	32	0	0	
20	61	R	Meridian	52	52	0	Subcapital fracture	42	26	30		40	16	33	0	0	
21	68	L	Elite	51	51	Yes	Coxarthrosis	46	25	29		45	18	25	Zone 1	0	
22	73	L	Elite	56	56	0	Ankylosing spondylitis	50	25	40		55		42	Zone 1	0	
23	32	L	Meridian	50	50	0	Bilateral dysplasia	50	22	30		48		37	0	0	

 Table 1
 Summary of the most significant values from the series studied, with differences between reaming size and the diameter of the implant used, and the association of post-operative hiatus and radiolucent lines.

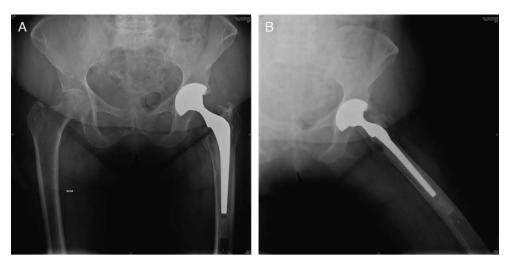

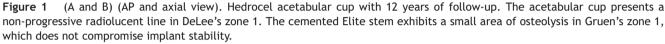

The radiological assessment included an anteroposterior X-ray of the pelvis and a lateral Lauenstein projection. All the X-rays were analyzed by an independent observer (RFF), who had not been involved in any of the surgeries and was unaware of the patients' clinical outcomes. The abduction angle of the acetabular cups was measured taking the line between the bases of both Köhler's tear drops as a reference. The vertical distance from the centre of hip rotation to this line was also measured in order to assess possible vertical migrations of the acetabular cups and the horizontal distance between the centre of hip rotation and Köhler's line to evaluate medial migration.

Post-operative hiatus, radiolucent lines, and osteolysis were identified in the three zones described by DeLee and Charnley.¹⁶ The regions in which the surface of the implant was not in contact with native bone on the immediate post-operative X-ray were classified as post-operative hiatus.¹⁷ The regions where lines appeared were defined as radiolucencies if there had not been any post-operative hiatus. These lines were checked on a yearly basis to evaluate progression, if any.

An acetabular component was considered to be radiographically loosened when a linear migration of 3 mm or more, a change in the abduction angle of more than 5°, or a complete radiolucent line 2 mm thick or thicker was observed.¹⁸ Polyethylene wear was measured as per the method described by Kim et al., considering the zero position as the measurement performed based on the 3month post-operative X-ray.¹⁹ The known diameter of the femoral head (28 mm) was used to standardize measurements. Statistical analyses were carried out using the SPSS 11.0 statistical software package for Windows, and the level of statistical significance was considered as a value of p < 0.05.

Results

The mean follow-up of the series was 12 years (range: 2-13). One patient died a year and a half after the intervention due

to reasons unrelated to the surgery itself. Another patient was lost to follow-up three years after surgery. Both implants had been clinically and radiographically correct at the time of the last check-up. These implants were excluded from the study. This acetabular cup had a 100% 12-year survival rate for loosening.

The 23 hips in this series had a mean pre-operative pain score of 3 on the Merle D'Aubigné-Postel rating scale; this value improved to 5.4 at the end of the first year and was maintained until completion of follow-up. Pre-operative walking capacity was 2.7 and improved to 5.3 one year following the procedure and was 5.2 at the end of the follow-up period. The degree of articular mobility prior to surgery was 3.0 (61–100°) and improved to values of between 4.0 and 5.0 (101–160° and 161–210°) post-operatively, with a mean of 4.4 at last revision. All the patients displayed a good clinical outcome. None of the patients reported pain in the gluteal region or in the groin when asked specifically about this at the end of follow-up.

The mean value of the abduction angle of the acetabular components was 47.29° (range: $38-60^{\circ}$). The mean height at the centre of rotation of the hip was 23.62 mm (range: 10-32). The mean horizontal distance was 31.52 mm (range: 25-40).

On the initial post-operative X-ray, post-operative hiatus was identified in three cases (two with a difference between the reamer size and the implant diameter of 2 mm and a third one with 3 mm of difference). In two cases, these gaps were filled in and in the hiatus only persisted in zone 2 at 12 years of follow-up. Non-progressive, radiolucent lines of less than 2 mm in DeLee and Charnley's zone 1 appeared in 4 cases (Fig. 1). None of the acetabular components exhibited osteolysis. All components are currently considered to be osseointegrated. The mean linear wear took place at a rate of 0.158 mm/year. At present, the mean wear is 1.9 mm (range: 0.6-3.1). No statistically significant associations have been found between the age of the patient or the abduction angle of the acetabular component and the rate of wear of the polyethylene (p = 0.99 and p = 0.68, respectively).

Insofar as complications are concerned, we had one incomplete, intra-operative femoral fracture when inserting the uncemented stem; the fracture was treated intraoperatively by means of two cerclages. This did not affect the subsequent integration of the stem. We have had one episode of posterior traumatic luxation of the hip 4 years post-operatively; it was successfully treated with conservative therapeutic measures. Another patient presented deep vein thrombosis during the immediate post-operative period.

Discussion

Tantalum acetabular cups exhibit excellent survival rates with 10 years of follow-up.²⁰ Studies of classical, uncemented components reveal osseointegration rates of around 30%.²¹ Tantalum has a porosity of close to 80%, which fosters greater integration. Integration is good even in cases in which the bone on which it is implanted is compromised, such as in high dysplasia. Macheras has reported an osseointegration rate of 100% in 27 hips with high dysplasia.²² Load transfer in acetabular cups made of tantalum is more similar to that of cemented polyethylene acetabular cups. The load is transferred physiologically to the superomedial area of the acetabulum, since tantalum's modulus of elasticity is close to that of the host bone. This is reflected in good clinical outcomes, as demonstrated by the fact that not a single patient reported pain in the groin.

Monoblock acetabular cups raise certain additional technical issues. They do not allow for additional fixation with screws when the initial fixation is not satisfactory. Visualization of the acetabular cup in the patient through the metal implant is hindered by the fact that the polyethylene is already there. In addition, this design has a high friction coefficient and adheres to soft tissues if we have not been careful in retracting them. Furthermore, if we fail to centre the implant properly in the acetabular ring, when impacting it, the acetabular cup may shift cranially when it hits the edge of the acetabulum.¹² In this series, the orientation of the components has proved satisfactory. Studies with digital radiographic assessment systems, such as EBRA (Ein-Bild-Rontgen-Analyse method) prove how tantalum acetabular cups do not display significant migration.^{10,20,23} We have also not detected significant migrations.

On the other hand, the elliptical design and the larger peripheral diameter mean that when it adheres strongly to the peripheral bone, it keeps it from sitting in the fundus of the acetabular cup; this conditions the presence of polar hiatus on the post-operative X-rays. Tantalum's osteoconductive capacity causes these hiatuses between implant and bone to be filled by bone growth in the fundus of the acetabular cup, with hiatus of up to 5 mm being filled in within 24 weeks. There is an incidence of up to 29% in some series; as the authors gained experience with the implant, these post-operative gaps became less common.²⁰ The size of the hiatus is generally related to the difference between the reamer and the size of the implant. McKenzie²⁴ found hiatus of less than 1 mm when the reamer matched the implant size, and 1.4 or 3.9 when the difference with respect to the reamer was 2 or 4 mm, respectively. Gruen²⁵ finds more hiatus with the tantalum designs than in titanium designs,

but the latter fill in completely. In a series of 574 tantalum acetabular cups, this author found hiatus in 80 hips (19%), although 84% of them had filled in. In our series, we detected post-operative hiatus in three implants, two of which had filled in. Grafting in the fundus of the acetabulum in 8 cases and the fact that the implants had not been very oversized appears to have had an influence on this rate being lower than in the series of these other authors who did not graft.¹⁰

The incidence of radiolucent lines with tantalum implants is very low. Some series do not present a single one.^{10,20} In Gruen's series, the incidence rate is 9%, 30 out of 334 hips, all of them less than 1 mm, non-progressive, and located in a single zone.²⁵ We found radiolucent lines in four implants, none of which were progressive. The incidence of radiolucent lines in tantalum implants is lower than that of titanium implants. In the latter, there is a higher incidence of acetabular cups with stable fibrous fixation.²⁵ Our series shows how integration of the tantalum acetabular cups is good and is maintained long term.

The monoblock design avoids wear between the polyethylene insert and the cup; this reduces the number of wear particles generated. Moreover, because peripheral integration is good and there are no screwholes, the particles do not have access to the bone-implant interface and no osteolytic cavities were seen. In the different series reviewed using this design, we have not found any reference to periimplant osteolysis.^{10,20,25} In our series, none of the implants presented areas of osteolysis.

Although in series such as that reported by Macheras,²⁰ with 8–10 years of follow-up, the authors report that they have not found any wear in the polyethylene, that has not been the case with our series. The rate of wear in our series has been 0.158 mm/year, which is very much in keeping with that of other contemporary designs, as well as with the classical, non-high density, cross-linked polyethylene.²⁶ We do not know whether the wear in the polyethylene may compromise the survival of these implants over the long run.

The limitation of this series is that it includes few patients, although given the prospective nature of the series, this has enhanced the quality of the follow-up. On the other hand, the patient group presents a heterogeneous make-up in terms of ages and diagnoses, making it a nonuniform series, lacking a control group. In addition, the acetabular cups were used with two different stem designs, which may have a bearing on the evolution of the acetabular cups.

We can conclude that the use of acetabular components made of trabecular metal in primary joint replacement surgery provides outstanding clinical and radiographic results. Longer follow-up times are needed to assess whether the wear of the polyethylene in monoblock implants may condition the survival of acetabular cups despite good integration. Another area of concern has to do with the possibility of having to revise integrated acetabular cups due to the wear of the polyethylene without the possibility of only replacing the insert.

Level of evidence

Level of evidence II.

Protection of human and animal subjects

The authors declare that no experiments were performed on humans or animals for this investigation.

Confidentiality of data

The authors declare that no patient data appear in this article.

Right to privacy and informed consent

The authors declare that no patient data appear in this article.

Conflicts of interest

The authors have no conflict of interests to declare.

References

- 1. Bobyn JD, Toh KK, Hacking SA, Tanzer M, Krygier JJ. Tissue response to porous tantalum acetabular cups. J Arthroplasty. 1999;14:347–54.
- Engh CA, Griffin WL, Marx CL. Cementless acetabular components. J Bone Joint Surg Br. 1990;72:53–9.
- Smith SE, Estok II DM, Harris WH. Average 12-year outcome of a chrome-cobalt, beaded, bony ingrowth acetabular component. J Arthroplasty. 1998;13:50–60.
- Kim Y-H, Kim J-S, Cho S-H. Primary total hip arthroplasty with a cementless porous-coated anatomic total hip prosthesis: 10- to 12-year results of prospective and consecutive series. J Arthroplasty. 1999;14:538–48.
- 5. Freeman MA. Acetabular cup migration: prediction of aseptic loosening. J Bone Joint Surg Br. 1997;79-B:342–3.
- Bobyn JD, Stackpool GJ, Hacking SA, Tanzer M, Krygier JJ. Characteristics of bone ingrowth and interface mechanics of a new porous tantalum biomaterial. J Bone Joint Surg Br. 1999;81-B:907-14.
- Bobyn JD, Toh KK, Hacking SA, Tanzer M, Krygier JJ. Tissue response to porous tantalum acetabular cups: a canine model. J Arthroplasty. 1999;14:347–54.
- Bobyn JD, Pilliar RM, Cameron HU, Weatherly GC. The optimun pore size for the fixation of porous-surfaced metal implants by the ingrowth of bone. Clin Orthop Relat Res. 1980;150:263–70.
- 9. Fernández-Fairén M, Murcia A, Iglesias A, Querales V, Sevilla P, Gil J. Osteointegración de vástagos de tantalio poroso implantados en necrosis avasculares de la cadera. Acta Ortop Mex. 2008;22:215–21.
- Macheras GA, Papagelopoulos PJ, Kateros K, Kostakos AT, Baltas D, Karachalios TS. Radiological evaluation of the metal-bone

interface of a porous tantalum monoblock acetabular component. J Bone Joint Surg Br. 2006;88-B:304-9.

- Astion DJ, Saluan P, Stulberg BN, Rimnac CM, Li S. The porous-coated anatomic total hip prosthesis: failure of the metal-backed acetabular component. J Bone Joint Surg Am. 1996;78-A:755-66.
- 12. Sculco T. The acetabular component. J Arthroplasty. 2002;17:118–21.
- 13. Poggie RA, Cohen RC, Averill RG. Characterization of a porous metal, direct compression molded UHMWPE junction. Trans Orthop Res Soc. 1998;23:777.
- 14. Hardinge K. The direct lateral approach to the hip. J Bone Joint Surg Br. 1982;64B:17–9.
- Merle D'Aubigné R, Postel M. Functional results of hip arthroplasty with acrylic prosthesis. J Bone Joint Surg Am. 1954;36-A:451-75.
- De Lee JG, Charnley J. Radiological demarcation of cemented sockets in total hip replacement. Clin Orthop Relat Res. 1976;121:20–32.
- 17. Schmalzried TP, Harris WH. The Harris-Galante porous-coated acetabular component with screw fixation. Radiographic analysis of eighty-three primary hip replacements at a minimum of five years. J Bone Joint Surg Am. 1992;74A:1130–9.
- Massin P, Schmidt L, Engh CA. Evaluation of cementless acetabular component migration. J Arthroplasty. 1989;4:245–51.
- Kim YH, Kim JS, Cho SH. A comparison of polyethylene wear in hips with cobaltchrome or zirconia heads: a prospective, randomised study. J Bone Joint Surg Br. 2001;83-B:742-50.
- Macheras GA, Kateros K, Kostakos A, Koutsostathis S, Danomaras D, Papagelopoulos PJ. Eight- to ten-year clinical and radiographic outcome of a porous tantalum monoblock acetabular component. J Arthroplasty. 2009;24:705–9.
- Collier JP, Bauer TW, Boebaum RD. Results of implant retrieval from post-mortem specimens in patients with well-functioning long-term total hip replacement. Clin Orhop Relat Res. 1992;274:97–112.
- 22. Macheras GA, Rateros K, Koutsostathis SD, Tsakotos G, Galanazos S, Papadakis SA. The trabecular metal monoblock acetabular component in patients with high congenital hip dislocation. A prospective study. J Bone Joint Surg Br. 2010;92-B:624-8.
- 23. Kostakos AT, Macheras GA, Frangakis CE, Stafilas KS, Baltas D, Xenakis TA. Migration of the trabecular metal monoblock acetabular cup system. J Arthroplasty. 2010;25:35–40.
- 24. MacKenzie JR, Callaghan JJ, Pedersen DR, Brown TD. Areas of contact and extent of gaps with implantation of oversized acetabular components in total hip arthroplas. Clin Orthop Relat Res. 1994;298:127-36.
- Gruen TA, Poggie RA, Lewalen DG, Hanssen AD, Lewis RJ, O'Keefe TJ, et al. Radiographic evaluation of a monoblock acetabular component. J Athroplasty. 2005;20:369–78.
- 26. García-Rey E, García-Cimbrelo E, Cordero-Ampuero J. Outcome of a hemispherical porous-coated acetabular component with a proximally hydroxyapatite-coated anatomical femoral component. J Bone Joint Surg Br. 2010;91-B:327–32.