



REVIEW ARTICLE

Clinical and genetic aspects of Turner's syndrome



M. Ibarra-Ramírez*, L.E. Martínez-de-Villarreal

Department of Genetics at the "Dr. José Eleuterio González" University Hospital of the Autonomous University of Nuevo León, Monterrey, Mexico

Received 27 November 2015; accepted 26 January 2016

Available online 17 May 2016

KEYWORDS

Turner syndrome;
X chromosome;
Short stature

Abstract Turner's syndrome, or monosomy X, is defined as the total or partial loss of the second sex chromosome. The clinical phenotype is highly variable and includes short stature, gonadal dysgenesis, *pterygium colli*, *cubitus valgus* and low hairline. The variable expressivity of height and other physical features may be only partially related to the chromosomal formula. Currently, the delay in the diagnosis of Turner's syndrome remains a problem, as only 15–30% of patients are diagnosed during their first year of life. Understanding its complex etiology and learning more about its clinical variability and complications will allow us to advance the therapeutic and management approach of such patients. This review summarizes the clinical characteristics of, and diagnostic tests for, Turner's syndrome and the advances in the study of its underlying genetic factors.

© 2016 Universidad Autónoma de Nuevo León. Published by Masson Doyma México S.A. This is an open access article under the CC BY-NC-ND license (<http://creativecommons.org/licenses/by-nc-nd/4.0/>).

Introduction

Turner's syndrome, or monosomy X, is defined as the total or partial loss of the second sex chromosome, either X or Y.¹ Clinical phenotype is highly variable and includes short stature, gonadal dysgenesis, *pterygium coli*, *cubitus valgus* and low hairline.^{2,3} It was first described by Ullrich in Germany in 1930.⁴ In 1938, Turner's described a group of seven

women, ages between 15 and 23, who presented a series of physical alterations, mainly characterized by a short size and gonadal dysgenesis.⁵ In 1959, Ford et al. recognized the syndrome's chromosomal base, they found that patients presented 45 chromosomes with a single X chromosome.⁶

Turner's syndrome occurs in 1 every 2500–3000 live births and it is the only full monosomy which is compatible with life.^{2–4} Advances in the study of underlying genetic advances allows for a greater understanding of associated co-morbidities. Since just 30% of TS cases are diagnosed early, a proper and timely management, with a subsequent improvement in quality of life, is not accomplished in most patients. This paper reviews the main clinical characteristics, diagnostic tools and advances in the study of its underlying genetic factors.

* Corresponding author at: Departamento de Genética, Hospital Universitario "Dr. José Eleuterio González" de la UANL, Av. Francisco I, Madero s/n, Mitras Centro, Monterrey, Nuevo León 64460, Mexico. Tel.: +52 81 83294217; fax: +52 81 83483704.

E-mail address: m.ibarrar25@gmail.com (M. Ibarra-Ramírez).

Chart 1 Clinical characteristics of patients with Turner syndrome.

Clinical characteristics	Frequency (%)
Low height	99
Short neck	50
<i>Cubitus valgus</i>	70
<i>Pterigium colli</i>	25
Low hair line	80
Edema of the hands and feet	80
Hyperconvex and/or deep nails	70
Characteristic dermatoglyphs	35
Gonadal dysgenesis	96
Cardiovascular disorders	50
Kidney malformations	40
Pigmented nevi	50
Eyelid ptosis	11
Hearing impairment	50
Hashimoto's thyroiditis	30
Carbohydrate intolerance	40

Clinical characteristics

The variable expressivity of height and other physical features may be only partially related to the chromosomal formula, even when most recent studies do not show a clear genotype-phenotype correlation. Sometimes the phenotype may be practically normal, which occurs more frequently in cases due to partial monosomy or mosaicism.² The frequency of structural and functional malformations are described in Chart 1.

Clinical phenotype

Short stature is the most constant data, it is present in over 90% of cases,^{2,4} it varies depending on country of origin and it is usually 20–22 cm under the average population.⁷ TS's spontaneous growth is characterized by a moderate intrauterine growth delay, slow growth from childhood, with a progressive separation from the average population's size, absence of puberty development and bone maturation delay.

A characteristic sign is a relative widening of the thorax "shield chest", sometimes linked to *pectum excavatum*. Extremity alterations are frequent, *cubitus valgus* and shortened metacarpal IV are both classic, more constant signs. Less frequent, however more suggesting is Madelung wrist deformity, observed from 5 to 6 years of age and characterized by a lower growth of the radius with respect to the ulna, generating a progressive dorsal deformity of the radial ulnar joint or the "Dinner fork sign". Regarding the lower limbs, *genu varum* and metatarsal shortening may be found.

Some anomalies in facial bone development contribute to the configuration of the "sphinx" face. These include microethrognathia and an underdeveloped superior maxilla, which result in an ogival palate and dental malocclusion. Other frequent facial features include palpebral ptosis, strabismus, oblique palpebral openings from top to bottom, a thin upper lip with downward commissures and a long filtrum, epicanthal folds and ear implantation with posterior



Figure 1 Craniofacial dysmorphias in a patient with TS. Down-slanting eyelid openings, ptosis, low-set pinnae and a wide and short neck can be observed.

rotation as a consequence of the abnormal development of the bones at the base of the cranium (Fig. 1). These bone anomalies predispose a greater risk of presenting otitis media.

One of the most typical findings during the neonatal period is lymphedema in the feet and hands, which is a result of a drainage deficit due to hypoplasia of the lymphatic vessels and is usually transitory, yet it leaves as a sequelae hypoplastic, narrow and convex nails. Said abnormal drainage has visible and persistent consequences in the neck, where *pterigium colli* or webbed neck, secondary to nuchal hygroma during fetal life, as well as skin folds and a low hair line and ear implantation are attributed to hygrome absorption. Pigmentary nevus are frequent, along with telangectasias and keloid scars.

Cardiovascular features

Congenital structural heart diseases affect approximately 40% of TS patients and are an important cause of early mortality.⁸ These anomalies include narrowing of the aorta, a bicuspid aortic valve and abnormal pulmonary venous returns. Aortic dilatation occurs in 15–30% of girls with TS¹ and depending on the size, carries a significant risk of dissection. Aortic dissection incidence in TS is estimated at 0.6–1.4% with a median age of 30–35 years of age.⁹

Adult patients with TS frequently show electrocardiographic abnormalities, including axis deviation to the right, T-wave abnormalities, accelerated AV conduction and prolongation of the QT-interval, often independent from structural defects.¹⁰ Essential hypertension affects up to a 25% of adolescents and 50% of adult patients.

Endocrine and reproductive features

A greater susceptibility to endocrine and autoimmune diseases is well-documented in these patients.¹¹ Thyroid disease has been reported in up to 30%, with hypothyroidism

secondary to Hashimoto thyroiditis being the most prevalent affection. Moreover, a pro-atherogenic lipid profile and glucose intolerance with progression to type II diabetes mellitus are also frequent (2–4 times higher risk than the general population), abnormalities which, with a probable intrinsic vasculopathy, explains the high mortality rates by coronary and cerebrovascular diseases.⁴ Approximately 85% of patients with a chromosomal formula 45, X have a total loss of germinal cells at birth, 10–15% of these have enough germinal cells to develop a pubertal response and 5% of them have enough germinal cells to allow for pubertal development and spontaneous menstrual cycles, with a premature menopause at around 30 years of age.^{12–14} Natural pregnancy is produced in approximately 1–2% of all women with TS, but with a greater risk of loss.¹⁴

Other associated features

Congenital malformations of the urinary system occur in 30–40% of patients.¹⁵ The most frequent malformations are collecting system alterations (20%), horseshoe kidney (10%) and positional abnormalities (5%). Strabismus and farsightedness occur in 25–35% of these girls, increasing the risk of amblyopia. Green-red color blindness occurs in ~8%, a higher prevalence than that observed in women without TS due to color blindness deficiency has an X linked inheritance.¹⁶ Likewise, other monogenic disorders linked to chromosome X, like Duchenne muscular dystrophy or hemophilia (both A and B), can affect patients with TS.

Genetic aspects

This aneuploidy originates for the most part from a non-disjunction phenomenon which affects the paternal genome in 60–80% of cases.³ Around 50–60% of patients present a full X monosomy, which is defined as the absence of the second sexual chromosome and expressed with formula 45, X. Between 20 and 40% represent mosaics of two or more cell lines derived from the same zygote (Chart 2). Mosaicism may be limited to tissues that do not include peripheral blood, making its diagnosis difficult unless studying the affected tissue.²

Structural alterations of the X chromosome can be found in 20% of cases (Fig. 2), the isochromosome of the long arm being most frequent. Moreover, there can also be rings and X

chromosome deletion of both the short and the long arms; in 3–5% we are able to find cell lines with a 46, XY complement or Y chromosome derived chromosomal markers.

The X chromosome contains 155 million pairs of bases (pb) and over 1000 genes¹⁶ while the Y chromosome has a length of 60 million pb and contains over 200 genes, from which only 48 are codifiers.¹⁷ Inactivation of the X chromosome in women allows for an equilibrium in gene doses with respect to men; however, the so-called pseudoautosomic regions (PAR1 and PAR2) escape X chromosome inactivation and their genes are counterparts to those within PAR1 and PAR2 of the Y chromosome. Hence, a proper expression and function of these genes requires both alleles. Additionally, only in said regions is there a meiotic recombination among X and Y chromosomes.

The PAR1 region covers 2.6 Mb of the short arm of X and Y human chromosomes.^{18,19} It contains at least 24 genes, all of which escape X inactivation.⁶ The PAR2 region is in the distal end of the long arm, and is much smaller since it only covers 320 kb⁷. It presents a lower recombination frequency and is composed of pseudogenes, for the most part. Four genes have been identified in this region (*HSPRY3*, *VAMP7*, *IL9R* and *CXYorf1*) located in a telomeric center direction.

The Turner's syndrome phenotype can be explained by a haploinsufficiency of the genes which are normally expressed in both sexual chromosomes and which escape X inactivation. The *SHOX* gene (short-stature homeobox) located in Xp22.23 (PAR1) belongs to the homeobox gene family, which is a transcriptional regulator and key controller of multiple processes during embryonic development. Location of the *SHOX* expression during embryogenesis is correlated to many phenotypic features of Turner's syndrome, since it intervenes in the development of the elbow and knee, its haploinsufficiency is associated with skeletal alterations such as *cubitus valgum*, *genu valgum* and Madelung deformity. Its expression in the first and second pharyngeal arches takes part in the formation of the upper and lower maxillary, ears and external hearing meatus,²⁰ hence its link to a narrow palate and retrognathia. Short size is explained by the *SHOX* haploinsufficiency, which acts as a transcription factor over the B-type natriuretic peptide (BNP), expressed mainly in cardiac tissue and better known by its vasodilator properties. However, BNP is also expressed in other tissues, including cartilage, where it is necessary for normal chondrogenesis.²¹ Other genes located in the short arm of the X chromosome may contribute to the variability observed in the delay in growth. As mentioned above, BPN's predominant expression in cardiac tissue and its transcriptional control by the *SHOX* gene may explain cardiac alterations in these patients.

Although there are no genetic findings which explain visceral and soft tissue affection, some phenotypical data such as lymphedema, *pterygium colli* and cardiac abnormalities have been linked with lymphatic hypoplasia attributable to other genes which escape X chromosome inactivation and are located in the Xp11.39 region. Immunohistochemical studies conducted in fetuses with TS showed a decrease in the expression of endothelial and vascular growth factor (*FLT4*, *PTN63*, *LYVE1*, *Prox1*) receptors, a decrease that may be linked to abnormal lymphatic genesis.^{22,23}

Since structural alterations of the heart and vascular system are much more common in girls with cystic hygroma

Chart 2 Distribution of chromosomal alterations present in Turner's syndrome.

Chromosomal formulas	Percentage
45,X	50–60
mos 45,X/46,XX	20
mos 45,X/47,XXX/46,XX	3–5
mos 45,X/46,XY	
45,X/46,X,i(Xq)	10–23
45,X/46,X,+ring	
45,X/46,X,+mar	
46,X, del(Xq)	
46,X, del(Xp)	

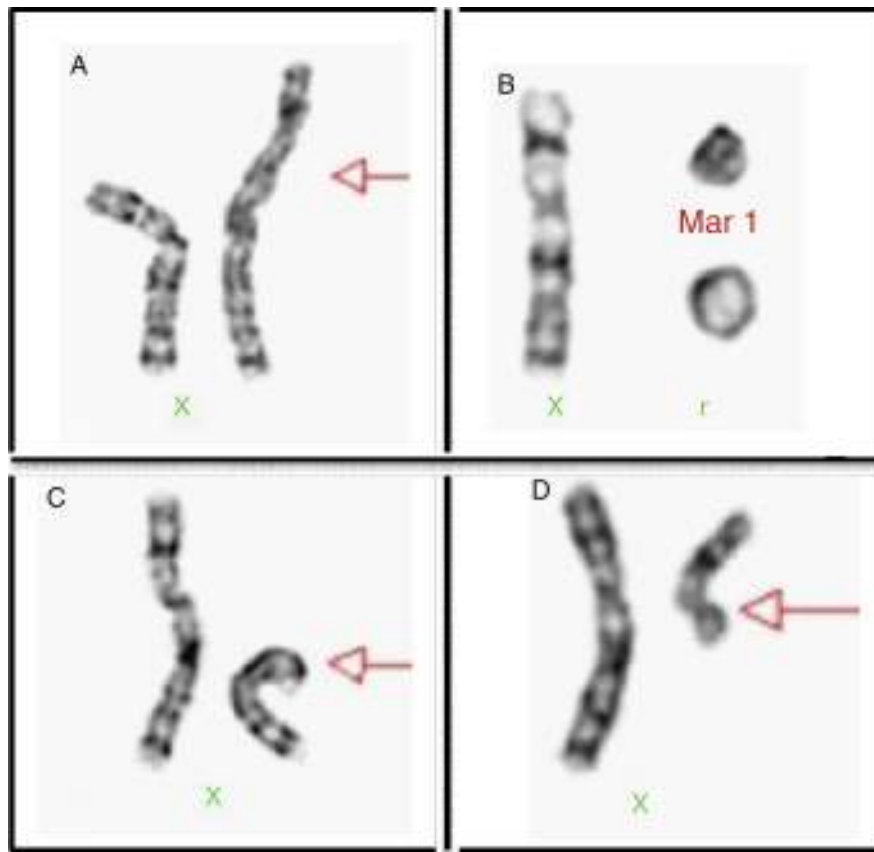

Figure 2 Examples of chromosome X structural alterations. (A) Isochromosome of the long arm of X. (B) Chromosomal mark and a ring. (C) Deletion of the short arm of the X chromosome. (D) Deletion of the long arm of X chromosome.

or lymphedema, it has been suggested that abnormal lymph nodes are involved in the development of these heart diseases. Moreover, it has been speculated that aortic coarctation is the result of abnormal lymphatic flow, which is characteristic of TS. On the other hand, there is the hypothesis that myocardial hypoplasia is a primary defect caused by lymphedema; since over 90% of fetuses with TS course with hydrops, the heart weighs under the 2.5th percentile (in relation to the weight of other organs and gestational age) while an altered heart weight was less common in those fetuses with hydrops of other etiologies.²⁴

Zinn et al. suggested a hypothesis where a still undiscovered gene located in PAR1 causes all the neurocognitive problems of TS. They identified a region of 8.3Mb Xp22.33 whose haploinsufficiency is enough for the expression of TS neurocognitive phenotypes.^{25,26} The *VSPA* (Xp22.33) gene is clearly related to visuospatial alterations of patients with TS.²⁷ The *NLGN4X* gene, proximal to PAR1 but within the 8.3Mb critical region, is another candidate to explain said neurocognitive deficit. Nevertheless, it is probable for neurocognitive manifestations characteristic of TS to be of multifactorial origin, a result of interactions between genetic and hormonal abnormalities and other unknown determinants.²⁸

Two regions of the X chromosome contain crucial genes for the development and function of the ovary: The premature ovarian failure region 1 known as POF1, located in

Xq26-28, and the premature ovarian failure region II (POF2), in Xq13.3-2.2²⁹, include known genes as well as candidate genes. In POF1, there are candidate genes *HS6ST2*, *TDPf3*, and *GPC3*, as well as the *FMR1* gene, which is clearly linked to premature ovarian failure.³⁰ There are genes linked to ovarian failure in POF2, such as *RPS4X* (a gene which codifies an isoform of the S4 ribosomal protein) and *DIAPH2* (Drosophila homologue diaphone).

Other genes outside of POF regions, such as *DFFRX* or *USP9X* (Drosophila fat facets related to X) in Xp11.4, *ZFX* (zinc finger) in Xp22.11, *UBA1* (ubiquitin-like enzyme activator-modifier) in Xp11.23 and *DBX* (Dead/H BOX 3, X-linked) also escape X chromosome inactivation and are related to the development and maintenance of ovarian function.¹⁴

Women with TS have a greater prevalence of autoimmune diseases such as Hashimoto thyroiditis, celiac disease and ulcerative colitis. As a matter of fact, Hashimoto thyroiditis occurs in 37% of patients with TS.³¹ There are at least ten genes located in the X chromosome that have possible immune regulatory functions. One of them is *FOXP3*, which codes a transcription factor essential for natural regulatory T-cell function (a subgroup of CD4 lymphocytes), which suppresses peripheral auto-reactive T-cells. Since mutations of this gene create a syndrome called immunodysregulation, polyendocrinopathy and enteropathy linked to the X chromosome and its haploinsufficiency would explain part of the

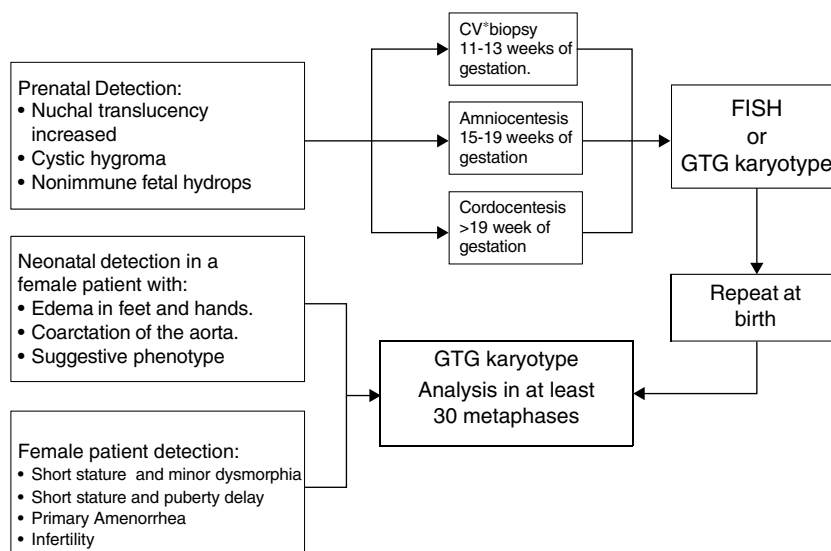

Figure 3 Diagnostic algorithm for Turner syndrome. *Chronic villus.

increase in the prevalence of these diseases in TS patients. It is important to mention that the risk of autoimmune diseases, especially thyroid disease, is particularly greater in patients who present an isochromosome formation in the long arm of the X chromosome (Xq).³²

Diagnosis

Diagnosis is suspected in the function of clinical and hormonal findings. However, it requires a confirmation, by a conventional Karyotype (GTG bands) or other cytogenetic analysis, of the subjacent aneuploidy. The cytogenetic study ought to include a recount of at least 30 metaphases in order to be able to exclude mosaics in 10% with a confidence interval of 95%.³³ In those cases where there is a great suspicion of TS and the peripheral blood karyotype is normal, studying a second tissue is indicated, usually in fibroblasts, thus ruling out a mosaicism.

Approximately 3–6% of women with TS have a 45X/46, XY mosaic and with it the risk of presenting gonadoblastoma throughout their lives is between 7% and 30%.² Hence, ruling out the existence of sequences of the SRY gene by using molecular cytogenetic techniques such as fluorescence by “in situ” hybridization (FISH) or polymerase chain reaction techniques (PCR) is important (Fig. 3).^{34,35}

Prenatal diagnosis

There are certain ultrasonographic findings which suggest TS. An increase in nuchal translucency is seen in TS, but it can also be observed in other chromosome disorders. The presence of septated cystic hygroma makes a TS diagnosis more likely.³⁶ Other suggestive echo-graphic findings are aorta coarctation and/or structural heart defects, brachycephaly, malformations, polyhydramnios, oligohydramnios and growth delay. Abnormal results in triple or quadruple marker analysis in maternal serum (fetus-protein, beta chorionic gonadotropin, unconjugated estriol and inhibit A) may also suggest a TS diagnosis and justify invasive studies

such as chorionic villus biopsy or amniocentesis in order to perform a Karyotype or FISH² (Fig. 3).

Neonatal screening

Sub-diagnosis and delays in TS diagnosis remain a problem.^{37,38} Even in countries where prenatal diagnosis is common, reports show that between 15–30% of patients are not diagnosed until after 12 years of age. It is important to stress the fact that early detection allows for proper identification and timely management of related complications. There are molecular techniques which may be applied to neonatal detection of aneuploidies of sexual chromosomes, thus defeating diagnostic delay.^{23,39–41} However, these have not been validated in newborn population.

Treatment

Treatment for these patients ought to be multidisciplinary, with the participation of pediatricians, endocrinologists, ophthalmologists, otorhinolaryngologists, cardiologists, geneticists, psychologists, gynecologists and reproduction biologists.

Today, growth hormone and estrogen replacement therapy results are fundamental for these patients.⁴² Moreover, there is reliable information stating that the combination of very low estrogen doses with growth hormones during childhood can improve the final size and provide other potential benefits linked to early estrogen replacement.⁴³

Assisted reproduction allows for patients to get pregnant, if they chose to do so; furthermore, early TS detection allows for oocyte cryopreservation consideration and later a pregnancy in adult life.

Follow-up of these patients throughout their lives is important, with the purpose of a timely detection of concurrent diseases and prevention of possible complications. In Chart 3 there is a guide of periodic evaluations and recommended complementary studies.

Chart 3 Multi-disciplinary management in patients with Turner's syndrome.

All patients

Cardiovascular evaluation
Renal ultrasound
Hearing evaluation by a specialist
Screening for scoliosis/kyphosis
Neuropsychological evaluation; referral to support groups
Evaluation of growth and pubertal development

Age 0–4 years

Evaluation for hip dislocation
Thyroid function tests (T4, TSH)
Ophthalmological examination (if age ≥ 1 year)

Age 4–10 years

Thyroid function (T4, TSH) and Celiac Disease (TTG Ab) tests
Education/psychosocial assessments
Dental evaluation (if age >7 years)

Age >10 years

Thyroid function (T4, TSH) and Celiac Disease (TTG Ab) tests
Education/psychosocial assessments
Dental evaluation
Fasting glucose or glucose tolerance curve
Assessment of ovarian function/estrogen replacement
Liver function tests, lipid profile, creatinine, BUN, urea and complete blood count
Bone densitometry (if age >18 years)

Conclusion

Turner's syndrome is a chromosomal disorder, a result of the partial or total absence of the second sexual chromosome. A relatively frequent alteration (1:2500 newborn girls), it presents a phenotypical variability which may cause a sub-diagnosis of its cases.

It is important to know the clinical and genetic aspects which will lead to a timely detection of cases, and thus a proper management of associated co-morbidities to this genetic condition.

Conflict of interest

The authors have no conflicts of interest to declare.

Acknowledgements

We want to express our sincere appreciation to Dr. Horacio Rivera Ramírez for all his support and collaboration in this review.

References

- Sybert VP, McCauley E. Turner's syndrome. *N Engl J Med*. 2004;351:1227–38.
- Ranke MB, Saenger P. Turner's syndrome. *Lancet*. 2001;358:309–14.
- Pinsker JE. Clinical review: Turner syndrome: updating the paradigm of clinical care. *J Clin Endocrinol Metab*. 2012;97:E994–1003.
- Wiedemann HR, Glatzl J. Follow-up of Ullrich's original patient with "Ullrich-Turner" syndrome. *Am J Med Genet*. 1991;41:134–6.
- Turner HH. Classic pages in obstetrics and gynecology by Henry H Turner. A syndrome of infantilism, congenital webbed neck, and cubitus valgus. *Endocrinology*, vol. 23, pp. 566–574, 1938. *Am J Obstet Gynecol*. 1972;113:279.
- Ford CE, Jones KW, Polani PA, et al. A sex-chromosome anomaly in a case of gonadal dysgenesis (Turner's syndrome). *Lancet*. 1959;1:711–3.
- Savendahl L, Davenport ML. Delayed diagnoses of Turner's syndrome: proposed guidelines for change. *J Pediatr*. 2000;137:455–9.
- Bondy CA. Heart disease in Turner syndrome. *Minerva Endocrinol*. 2007;32:245–61.
- Ostberg JE, Brookes JA, McCarthy C, et al. A comparison of echocardiography and magnetic resonance imaging in cardiovascular screening of adults with Turner syndrome. *J Clin Endocrinol Metab*. 2004;89:5966–71.
- Dulac Y, Pienkowski C, Abadir S, et al. Cardiovascular abnormalities in Turner's syndrome: what prevention? *Arch Cardiovasc Dis*. 2008;101:485–90.
- Bakalov VK, Gutin L, Cheng CM, et al. Autoimmune disorders in women with turner syndrome and women with karyotypically normal primary ovarian insufficiency. *J Autoimmun*. 2012;38:315–21.
- Reindollar RH, Novak M, Tho SP, et al. Adult-onset amenorrhea: a study of 262 patients. *Am J Obstet Gynecol*. 1986;155:531–43.
- Birkebaek NH, Cruger D, Hansen J, et al. Fertility and pregnancy outcome in Danish women with Turner syndrome. *Clin Genet*. 2002;61:35–9.
- Moore AK, Lynch K, Arny MJ, Grow DR. Turner mosaicism (45,X/46,XX) diagnosed in a young woman subsequent to low oocyte maturity and failed ICSI. *Fertil Steril*. 2008;90:2012–5.
- Bilge I, Kayserili H, Emre S, et al. Frequency of renal malformations in Turner syndrome: analysis of 82 Turkish children. *Pediatr Nephrol*. 2000;14:1111–4.
- Denniston AK, Butler L. Ophthalmic features of Turner's syndrome. *Eye (Lond)*. 2004;18:680–4.
- Bianchi I, Lleo A, Gershwin ME, Invernizzi P. The X chromosome and immune associated genes. *J Autoimmun*. 2012;38:J187–92.
- Li Z, Haines CJ, Han Y. "Micro-deletions" of the human Y chromosome and their relationship with male infertility. *J Genet Genomics*. 2008;35:193–9.
- Blaschke RJ, Rappold G. The pseudoautosomal regions, SHOX and disease. *Curr Opin Genet Dev*. 2006;16:233–9.
- Mangs H, Morris BJ. The human pseudoautosomal region (PAR): origin, function and future. *Curr Genomics*. 2007;8:129–36.
- Marchini A, Rappold G, Schneider KA. SHOX at a glance: from gene to protein. *Arch Physiol Biochem*. 2007;113:116–23.
- Marchini A, Hacker B, Marttila T, et al. BNP is a transcriptional target of the short stature homeobox gene SHOX. *Hum Mol Genet*. 2007;16:3081–7.
- Von Kaisenberg CS, Nicolaides KH, Brand-Saberi B. Lymphatic vessel hypoplasia in fetuses with Turner syndrome. *Hum Reprod*. 1999;14:823–6.
- Von Kaisenberg CS, Wilting J, Dörk T, et al. Lymphatic capillary hypoplasia in the skin of fetuses with increased nuchal translucency and Turner's syndrome: comparison with trisomies and controls. *Mol Hum Reprod*. 2010;16:778–89.
- Barr M, Oman-Ganes L. Turner syndrome morphology and morphometrics: cardiac hypoplasia as a cause of midgestation death. *Teratology*. 2002;66:65–72.

26. Zinn AR, Tonk VS, Chen Z, et al. Evidence for a Turner syndrome locus or loci at Xp11.2-p22.1. *Am J Hum Genet.* 1998;63:1757–66.
27. Zinn AR, Roeltgen D, Stefanatos G, et al. A Turner syndrome neurocognitive phenotype maps to Xp22.3. *Behav Brain Funct.* 2007;3:24.
28. Ross JL, Roeltgen D, Kushner H, Wei F, Zinn AR. The Turner syndrome-associated neurocognitive phenotype maps to distal Xp. *Am J Hum Genet.* 2000;67:672–81.
29. Knickmeyer RC. Turner syndrome: advances in understanding altered cognition, brain structure and function. *Curr Opin Neurol.* 2012;25:144–9.
30. Reindollar RH. Turner syndrome: contemporary thoughts and reproductive issues. *Semin Reprod Med.* 2011;29:342–52.
31. Davison RM, Fox M, Conway GS. Mapping of the POF1 locus and identification of putative genes for premature ovarian failure. *Mol Hum Reprod.* 2000;6:314–8.
32. Elsheikh M, Wass JA, Conway GS. Autoimmune thyroid syndrome in women with Turner's syndrome – the association with karyotype. *Clin Endocrinol (Oxf).* 2001;55:223–6.
33. Barch MJ, Knutsen T, Spurbeck JL. The AGT cytogenetics laboratory manual. 3rd ed; 1997.
34. Gravholt CH, Fedder J, Naeraa RW, et al. Occurrence of gonadoblastoma in females with Turner syndrome and Y chromosome material: a population study. *J Clin Endocrinol Metab.* 2000;9:199–202.
35. Osipova GR, Karmanov ME, Kozlova SI, et al. PCR detection of Y-specific sequences in patients with Ullrich–Turner syndrome: clinical implications and limitations. *Am J Med Genet.* 1998;76:283–7.
36. Bronshtein M, Zimmer EZ, Blazer S. A characteristic cluster of fetal sonographic markers that are predictive of fetal Turner syndrome in early pregnancy. *Am J Obstet Gynecol.* 2003;188:1016–20.
37. Massa G, Verlinde F, De Sheeper J, et al. Trends in age at diagnosis of Turner syndrome. *Arch Dis Child.* 2005;90:267–8.
38. Meng H, Hager K, Rivkees SA, Gruen JR, et al. Detection of Turner syndrome using high-throughput quantitative genotyping. *J Clin Endocrinol Metab.* 2005;90:3419–22.
39. Longui CA, Rocha MN, Martinho LC, et al. Molecular detection of XO – Turner syndrome. *Genet Mol Res.* 2002;1:266–70.
40. Rocha MN, Longui CA, Kochi C, et al. Applicability of real-time PCR methodology in the neonatal detection of Turner syndrome. *Horm Metab Res.* 2010;42:677–81.
41. Rivkees SA, Hager K, Hosono S, et al. A highly sensitive, high-throughput assay for the detection of Turner syndrome. *J Clin Endocrinol Metab.* 2011;96:699–705.
42. Menéndez M, Rumie K, García H. Inducción de la pubertad en el síndrome de Turner. *Rev Chil Pediatr.* 2011;82:432–8.
43. Ross JL, Quigley CA, Cao D, et al. Growth hormone plus childhood low-dose estrogen in Turner's syndrome. *N Engl J Med.* 2011;364:1230–42.