Annals of **Hepatology**

LETTER TO EDITOR

January-February, Vol. 11 No.1, 2012: 150-151

Unusual cause of common bile duct dilatation in asymptomatic elderly patient: right hepatic artery syndrome

Adnan Tas,* Seyfettin Koklu**

* Research Fellow, Department of Gastroenterology, Ankara Education and Research Hospital, Ankara, Turkey.

** Associate professor, Department of Gastroenterology, Ankara Education and Research Hospital, Ankara, Turkey.

To the Editor

Obstructive jaundice by vascular compression is extremely rare. Luttwak and Schwartz first described jaundice due to an obstruction of the common hepatic duct by an aberrant artery.¹ Compression of extrahepatic bile duct (EBD) by right hepatic artery was defined as right hepatic artery syndrome. We present here a rare case of asymptomatic biliary obstruction due to compression of the common bile duct by right hepatic artery.

A 74-year-old female presented with slight epigastric pain. Her past medical history and physical examination were unremarkable. On laboratory examination, alkaline phosphatase, gamma-glutamyl transpeptidase, total biluribin, aspartate aminotransferase and alanine aminotransferase were normal. Ultrasonography revealed moderate dilatation of common bile duct and intrahepatic ducts. Abdominal computerized tomography (CT) showed compression from the dorsum and stenosis of the EBD by the right hepatic artery, but did not reveal a mass or lymph node swelling around EBD. Proximal and distal choleduct was 9.7 mm and 6.8 mm, respectively (Figures 1A, 1B). MRCP showed a stenotic lesion at the level of the upper common hepatic duct. Hepatic artery was normal at CT angiography. Since she was asymptomatic, we decided on regularly follow-up in the out-patient.

Compression of the EBD by the right hepatic artery has been reported as a right hepatic artery syndrome. Anatomic variations of biliary tract are found frequently. Among these variations, some re-

Correspondence and reprint request: Adnan Tas, M.D. Erzurum mahallesi, Dumlupýnar caddesi, Eceabant sokak, No:14/4 Cebeci/ Çankaya/Ankara, Turkey 05305405079 E-mail: dradnantas@gmail.com Manuscript received: July 2

Manuscript received: July 29, 2011. Manuscript accepted: October 10, 2011. ports have described anatomically variable vasculature of the hepatic artery.² Koops represented that the finding of 604 selective angiographies showed normal anatomy of the hepatic artery in 79.1% and the anomalous arterial patterns in the remaining.³

Because of previous cases were symptomatic, almost all were operated.^{4,5} Our case was asymptomatic, hence we advice to regular follow-up as out-patient.

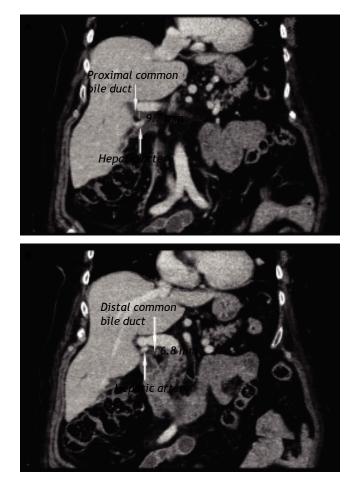

Figure 1. A and **B**. Abdominal computerized tomography (CT): compression of the extrahepatic bile duct by the right hepatic artery.

In conclusion, arterial compression should be among the differential diagnosis of extrahepatic biliary obstruction.

DISCLOSURE OF INTEREST

There is no financial support.

There is no conflict of interests among the authors.

REFERENCES

1. Luttwak EM, Schwartz A. Jaundice due to obstruction of the common duct by aberrant artery: demonstration

of celiac anomaly by translumbar aortography and simultaneous choledochogram. *Ann Surg* 1961; 153: 134-7.

- Covey AM, Brody LA, Maluccio MA, Getrajdman GI, Brown KT. Variant hepatic arterial anatomy revisited: digital subtraction angiography performed in 600 patients. *Radiology* 2002; 224: 542-7.
- 3. Koops A, Wojciechowski B, Broering DC, Adam G, Krupski-Berdien G. Anatomic variations of the hepatic arteries in 604 selective celiac and superior mesenteric angiographies. Surg Radiol Anat 2004; 26: 239-44.
- 4. Miyashita K, Shiraki K, Ito T. The right hepatic artery syndrome. World J Gastroenterol 2005; 11(19): 3008-9.
- Baek YH, Choi SR, Lee JH. Obstructive jaundice due to compression of the common bile duct by right hepatic artery originated from gastroduodenal artery. *Korean J Gastroenterol* 2008; 52: 394-8.