



Revista Española de
Cirugía Oral y
Maxilofacial

www.elsevier.es/recom



Review

Oral squamous cell carcinoma after dental implant treatment



Philip J. Brabyn*, Luis Naval, Ian Zylberberg, Mario Fernando Muñoz-Guerra

Oral and Maxillofacial Surgery Department, Hospital Universitario La Princesa, Madrid, Spain

ARTICLE INFO

Keywords:

Oral squamous cell carcinoma
Peri-implantitis
Dental implants

ABSTRACT

Peri-implantitis is an inflammatory response of the soft tissue surrounding osteointegrated implants. Squamous cell carcinoma can be sometimes confused clinically with peri-implantitis, and there have been various cases published of squamous cell carcinoma development in areas surrounding dental implants.

Between 2008 and 2017, 6 cases of SCC surrounding implants were reported. 66.6% had a previous history of OSCC and association with risk factors (tobacco or alcohol consumption) was present in three patients.

A literature search retrieved 54 cases (25 articles) published between 1996 and 2017. 42.6% of the patients had a previous history of OSCC, 42.6% of them also had risk factors, and 51.9% of the patients had some type of pre-malignant lesion. Of the 18 patients that had no past oncological history or pre-malignant lesion (33.3%), 8 of them did not have any risk factors either.

The incidence rate of oral squamous cell carcinoma surrounding implants seems to be higher in patients with previous oral tumors. Therefore, a close follow-up of these at-risk patients (tobacco or alcohol consumption, or previous history of cancer) should be carried out, especially those that present peri-implantitis.

© 2018 SECOM. Published by Elsevier España, S.L.U. This is an open access article under the CC BY-NC-ND license (<http://creativecommons.org/licenses/by-nc-nd/4.0/>).

Carcinoma epidermoide intraoral después del tratamiento implantológico dental

RESUMEN

La periimplantitis es una respuesta inflamatoria del tejido blando de alrededor de los implantes osteointegrados. El carcinoma epidermoide en ocasiones se puede confundir clínicamente con la periimplantitis, y se han reportado numerosos casos del desarrollo de carcinoma epidermoide en una región de la cavidad oral asiento de un tratamiento implantológico.

Palabras clave:

Carcinoma epidermoide intraoral
Periimplantitis
Implantes dentales

* Corresponding author.

E-mail address: philipbrabyn@gmail.com (P.J. Brabyn).

<https://doi.org/10.1016/j.maxilo.2018.02.003>

1130-0558/© 2018 SECOM. Published by Elsevier España, S.L.U. This is an open access article under the CC BY-NC-ND license (<http://creativecommons.org/licenses/by-nc-nd/4.0/>).

Entre los años 2008 y 2017 se diagnosticaron 6 casos de carcinoma epidermoide alrededor de implantes. El 66,6% de los casos presentaban una historia previa de carcinoma epidermoide intraoral, y la asociación con factores de riesgo (tabaco o alcohol) estaba presente en 3 pacientes.

De la revisión de la literatura se encontraron 54 casos (en 25 artículos) publicados entre 1996 y 2017. Un 42,6% de los pacientes tenían historia previa de carcinoma epidermoide intraoral, el 42,6% de ellos también presentaban factores de riesgo y un 51,9% tenían alguna lesión premaligna. De los 18 pacientes sin historia oncológica previa ni presencia de lesión premaligna (33,3%), 8 tampoco tenían ningún factor de riesgo.

La incidencia de carcinoma epidermoide intraoral alrededor de implantes dentales parece ser mayor en pacientes con tumores orales previos. Por ello se debe recomendar un seguimiento cercano de estos pacientes de riesgo (fumadores y consumo de alcohol, o historia previa de cáncer), especialmente estos pacientes que presentan periimplantitis.

© 2018 SECOM. Publicado por Elsevier España, S.L.U. Este es un artículo Open Access bajo la licencia CC BY-NC-ND (<http://creativecommons.org/licenses/by-nc-nd/4.0/>).

Introduction

Oral cancer is one of the most frequent cancers of the head and neck region, and represents between 2 and 4% of all malignant tumors. Approximately 90% of oral malignancies are squamous cell carcinoma (SCC). Oral SCC (OSCC) is more frequent in males and in patients older than 60 years, and its etiology is multifactorial. It is frequently associated with habits of tobacco or alcohol consumption or bad oral hygiene, but other factors, such as infections (viral or bacterial) or immunosuppression can also be implicated.^{1,2} This type of cancer originates from the stratified squamous epithelium of the oral cavity, and irritative or traumatic factors seem to play a role in its development.²

OSCC has a local recurrence rate of about 20%.³ Second primary tumors of the mouth are also not infrequent, and there is currently an increase in the female population and in patients younger than 40, even in non-smokers. When a suspicious lesion appears in a patient with a past history of oral tumors, a differential diagnosis between local recurrence and second primary should take place. To exclude the possibility of local recurrence the following must be considered: a second primary tumor has to be at least 2 cm away from the primary tumor, and 3 years must have passed from the diagnosis of the primary tumor.⁴

Osteointegrated implants are a safe and efficient technique for dental rehabilitation, and also for oral rehabilitation after surgical resection of oral tumors.^{4,5} Dental implants (DI) are used more and more by implantologists and maxillofacial surgeons due to their success in these past decades, but they are not free of complications. One of the most common complications of DI is peri-implantitis (PI), which is an inflammatory process that affects the soft tissues and the bone surrounding the implants. Its cause is multifactorial, and usually presents itself as a swelling of the gum (erythema, hyperplasia or ulcer), with formation of peri-implant pockets due to surrounding bone loss.^{1,4–8} Clinically, OSCC could be confused with PI (gingival inflammation, tendency to bleed and bone loss), so a correct differential diagnosis is necessary and one must recur to a histologic diagnosis in many cases.^{7,8} A biopsy is recommended mainly in highly-suspicious cases, for example in a

long-lasting swelling of an area surrounding a dental implant that has not healed after conventional treatment,⁹ or if its appearance is sudden and severe.⁴

The objective of this article is to revise a cohort of patients with a past history of cancer who were rehabilitated with dental implants (DI). Additionally, we detected 2 cases of carcinoma that appeared in patients that did not have a past history of cancer. A systematic review of published articles and case reports was also done to find an association between dental implants and OSCC.

Materials and methods

A retrospective study was done of cases of implant-related malignancies diagnosed in our center between 2008 and 2017. Data of age, gender, risk factors, clinical presentation, tumor location, previous treatments, follow-up and time-lapse between implant placement and tumor diagnosis was also retrieved. The patients were free of tumor, or had no apparent lesion at the time of the implant placement.

A systematic review of articles and case reports published in medical literature was conducted (up to May 2017) using Medline (PubMed), Cochrane Database and Google Scholar, using the search terms “cancer”, “squamous cell carcinoma”, “oral cancer” and “dental implants”, “dental rehabilitation” “dental implant complications”. The Boolean operator “AND” was used to find an association between dental implants and OSCC. Searches were also carried out of the articles listed in the Bibliography of the articles reviewed to identify relevant studies that might have been omitted. The search was restricted to articles published in English or Spanish, or abstracts in English.

Results

Between 2008 and 2017, a total of 6 cases of implant-related SCC reported. There were only four cases (66.6%) in which the patient had a previous history of OSCC, all of them treated and in follow-up in our center. Two patients developed malignancies surrounding implants with no past history of cancer or

Table 1 – Summary of 6 cases of SCC surrounding implants diagnosed in our center.

[illegible]



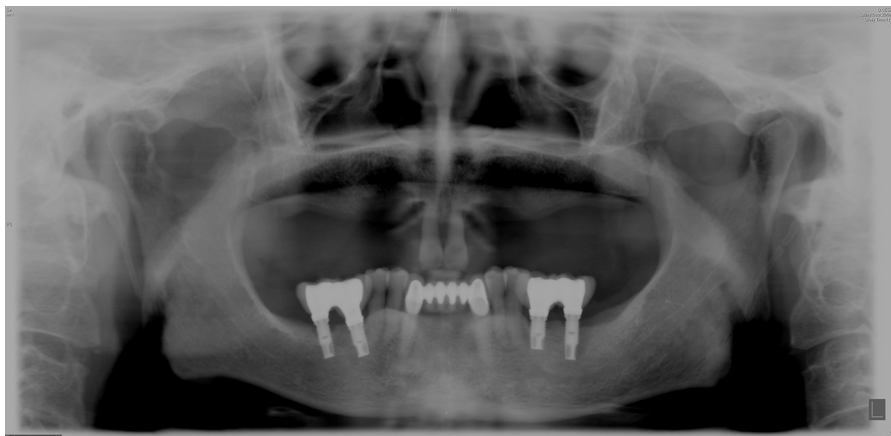

Fig. 1 – Panoramic X-ray of case 1 showing bone loss surrounding implant on the left side.

of pre-malignant lesions; one of them was a smoker and the other patient did not even have any risk factors.

Four of the patients were women and two of them were men, and the mean age was 66.8 years old at the time of diagnosis ($SD \pm 9.9$, range 51–79). Three of the patients had typical risk factors (tobacco or alcohol consumption), and two of them had previously received radiotherapy. The average time lapse between the placement of the implants and the diagnosis of the neoplastic lesion was 57.9 months ($SD \pm 34.2$, range 24–96 months). In five of the patients, the tumor was located in the mandible, and in one of them it was of the maxilla.

The patient's characteristics are summarized in [Table 1](#).

Case 1

Female patient with no risk factors or previous history of cancer was diagnosed of OSCC at the age of 79 years old after the appearance of a lesion in the posterior sector of the jaw, accompanied by a bone loss of 3 cm surrounding one of two dental implants placed 3 years previous ([Fig. 1](#)). The tumor was resected, and the patient received adjuvant radio and chemotherapy due to the diagnosis of basaloid-SCC with presence of multiple ipsilateral lymph nodes. The progress of the disease was quick, and the patient died four months after the initial diagnosis.

Case 2

Male patient, an ex-smoker and ex-alcoholic, had a past history of OSCC located in the floor of the mouth on the right side. The patient presented a tumoral relapse four years later and was treated with a segmental resection of the jaw, reconstructed with a vascularized osteocutaneous fibula flap, and rehabilitated with implants 2 years later. 14 years after the primary tumor, the patient was diagnosed with a second primary tumor of the posterior sector of the jaw on the left side, receiving conservative surgery and radiation therapy. Following the surgery, the patient presented various episodes of mucositis surrounding the anterior implants (located in the skin paddle) that were treated conservatively. Eight years after placement of the DI and a year after the diagnosis of the second primary

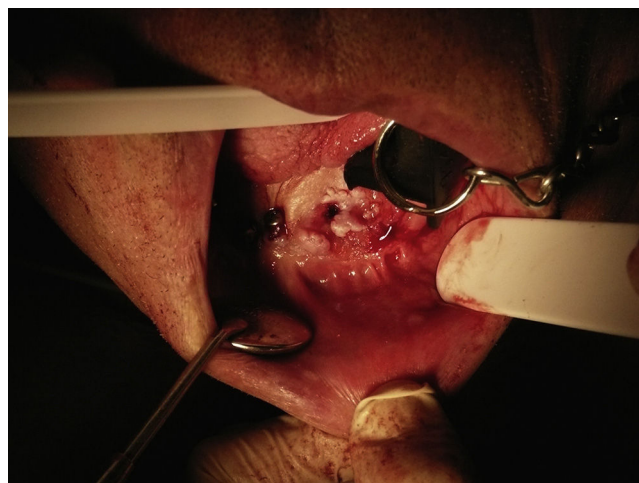

Fig. 2 – Lesion at the border of the mucosa and the island of skin of the fibula flap of case 2.

tumor, a lesion appeared between the mucosa and the island of skin of the fibula flap ([Fig. 2](#)), and was diagnosed with a third primary tumor (poorly differentiated SCC). Osseous resective surgery was carried out, and reconstructed with another fibula flap. The patient received adjuvant radiotherapy, and currently is in follow-up 6 years after treatment.

Case 3

Female patient, ex-smoker, had a past history of SCC of the lower jaw. Two years after the placement of DI in the upper maxilla, the patient was diagnosed with a verrucous-type SCC ([Fig. 3](#)), and reconstructed with a buccal fat pad. Afterwards, the patient presented tumoral recurrence and second primary tumors of the mouth, which all required surgical treatment.

Case 4

Female patient, with a past history of leukoplakia, moderate-to-intense dysplasias and SCC of the jaw, was treated with surgery and reconstructed using a forearm flap. The patient



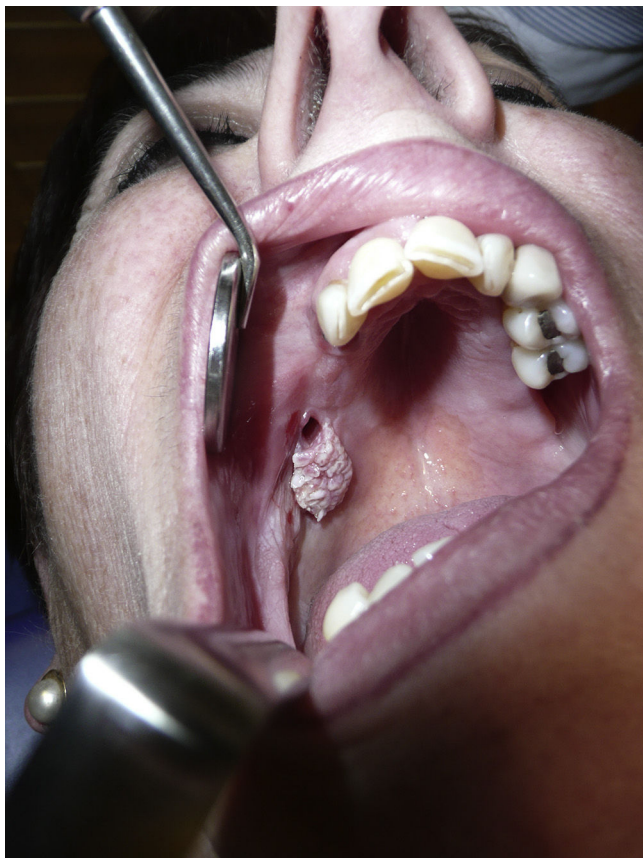

Fig. 3 – Verrucous lesion in upper maxilla of case 3.

was rehabilitated with DI in the upper maxilla and the jaw. 6 years later, a leukoplasic-granulomatous lesion appeared in the lower jaw (Fig. 4) adjacent to one of the implants (Fig. 5), which turned out to be a moderately differentiated SCC. A resection of the lesion and a marginal mandibulectomy was done, reconstructed with a buccinator muscle-based myomucosal flap. Years later, the patient has presented various second primary tumors, which have required surgical treatment and chemo and/or radiotherapy. Thirteen years after the primary tumor, the patient was diagnosed with progression of



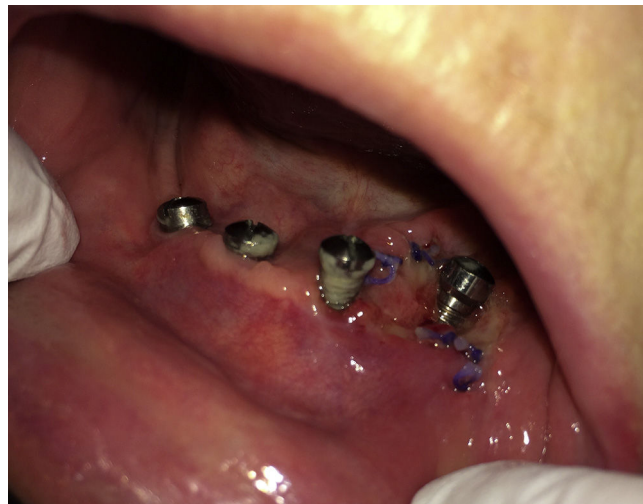

Fig. 4 – Leukoplasic-granulomatous lesion in the lower jaw of case 4.

the disease, with local recurrence, extension to lymph nodes and distant metastasis resulting in the death of the patient.

Case 5

Female patient, with a past history of carcinoma of the tongue, treated with a partial glossectomy, ipsilateral neck dissection and adjuvant radiotherapy, was rehabilitated with implants in the jaw. Eight years after their placement, the patient presented cellulitis of the mental region with no bone lesions, but with loss of dental implant integration. Removal of the implant and curettage was done, obtaining the diagnosis of a well-differentiated OSCC. A segmented resection of the lesion was done, and reconstructed with a fibula free flap. The patient currently is in follow-up.

Case 6

Male patient, with no previous history of cancer and tobacco as a sole risk factor, presented a lesion surrounding implants of the anterior sector of the mandible, with infiltration of the floor of the oral cavity and of the lip (Fig. 6). Biopsy was

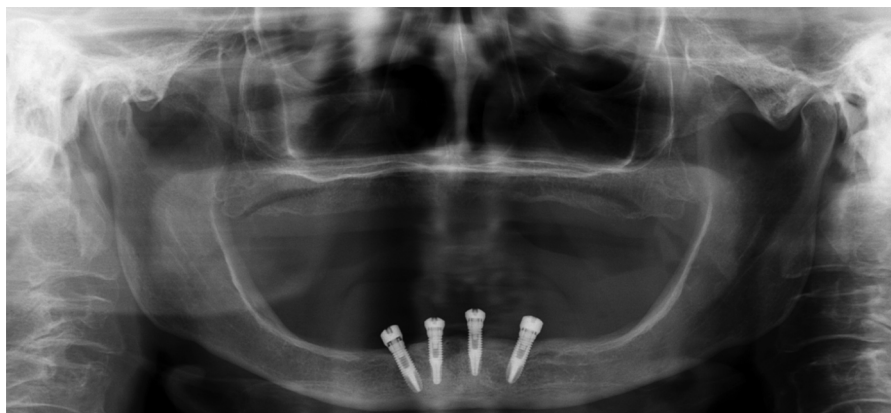

Fig. 5 – Panoramic X-ray of case 4 previous to tumoral resection of the third quadrant.



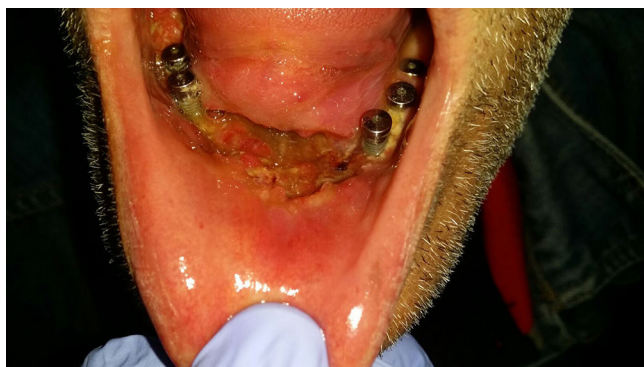

Fig. 6 – Lesion surrounding dental implants of the anterior sector of the jaw of case 6.

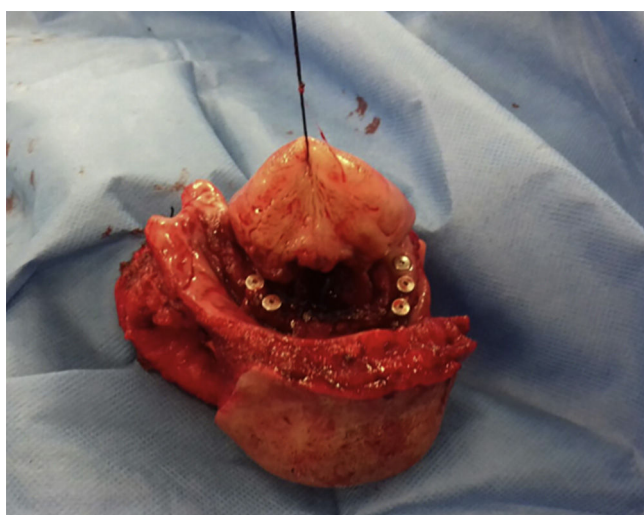

Fig. 7 – Sample of the resection of case 6, which included the jaw (from angle to angle), the ventral face of the tongue and the skin of the chin.

positive for OSCC. The patient was operated on, with resection of the mandible (from angle to angle), the ventral face of the tongue, and the skin of the chin (Fig. 7); the patient was reconstructed with a fibula free flap and a pectoralis major flap. The patient died of grade IV hepatic encephalopathy and septic shock during hospitalization after surgery.

A literature search was carried out to find an association between dental implants and OSCC. This search retrieved 54 cases (in 25 articles) published between 1996 and 2017 (Table 2).^{1,4-27} Of these, 23 patients (42.6%) had a previous history of OSCC (1 of them verrucous-type), and the remaining 31 (57.4%) did not.

42.6% of the patients had the risk factor of tobacco or alcohol consumption, 35.2% of them did not, and in 22.2% of them this information was unknown. 51.9% of the patients ($n=28$) had some type of pre-malignant lesion: 10 cases of lichen planus, 15 of leukoplakia, 2 of erythroplakia and 1 of mild dysplasia; the remaining 26 patients (48.1%) did not have any of these lesions (Fig. 8). In reference to the location, 48 of the tumors were of the jaw, 5 of the maxilla and 2 of the tongue. Of the 18 patients that had no past oncological history or

pre-malignant lesion (33.3%), 8 of them (14.8% of the global number) did not have any risk factors either.

Discussion

Carcinoma surrounding implants seems to be a possibility that needs to be diagnosed as soon as possible as its clinical similarity to processes of PI can result in a delay in diagnosis. According to articles published, SCC surrounding implants can present itself as a mass, as a simple inflammation or as an ulcerated lesion. The male:female ratio is 1:1.5, and there is a preference for the mandibular mucosa.⁸

Bhatavadekar et al.⁶ calculated a theoretical SIR (standardized incidence ratio) of SCC after dental implant placement of 0.00017 per 1,000,000 people per year. In comparison, the SIR of cancer after irradiation is 20 per 1,000,000 people per year. Considering the great number of implants that are placed, and the low number of associated SCC reported (49 published, although this number could be higher), the risk can be considered to be very low. To recommend a biopsy of every PI would be considered out of proportion.

Moergel et al.²⁶ carried out a retrospective analysis of the patients who received dental implants over a period of 16 years to find an association between implants and the appearance of OSCC. Of the 2893 patients that received implants, 15 were diagnosed with tumors that emerged directly next to an implant (incidence rate of 0.051%). But in the sub-cohort of patients rehabilitated with implants after tumoral resection ($n=297$), 9 of them developed SCC surrounding an implant, with a calculated incidence rate of 3%. This 3% is not very alarming, as the overall risk of tumoral recurrence of OSCC has been reported of up to one-third of the patients diagnosed.^{28,29}

Different authors have different hypotheses of which factors intervene in the malignant degeneration of the tissue surrounding a dental implant. Some authors argue that a possible carcinogenic effect of the metal, based on studies of hip prostheses that describe an increase in the incidence rate of hematological tumors and lymphomas.⁶ However, this carcinogenic effect of the implants per se is unknown, or has not been demonstrated.^{4,5} Even though titanium is one of the most inert metallic ions with a very low corrosive rate ($0.003 \mu\text{A}/\text{cm}^2$),² situations of inflammation such as with peri-implantitis could upset the protective layer of the implant (titanium dioxide) favoring a possible corrosion.⁶ This swelling accompanied by an increase in acidity, could release of compounds such as eicosanoids, collagenases and prostaglandins E2 that produce bone resorption.

Other authors defend the idea that implants are a gateway into the bone. Schache et al.¹⁶ published a case of direct association between an osteointegrated implant and a primary tumor, in a patient with no previous history of cancer or other risk factors. The tumor had originated in the bone crest, and followed the direction of the implant, and centered around it. We present a similar case in our series (case 5). With this theory, the placement of implants can contribute to the development of a SCC that has originated in the epithelium, and extends toward the cancellous bone using the implant as a gateway for the malignant cells to the bone.¹ This theory is

Table 2 – Systematic review of articles and case reports where SCC is associated with dental implants.

	Authors (year)	Journal name	Number of cases	Risk factors (tobacco/alcohol)	Past history of OSCC	Premalignant lesion	Location
1	Clapp et al., 1996	Arch Otolaryngol Head Neck Surg	3	Yes (2); no (1)	No (3)	Yes (1 dysplasia); no (2)	Mandible
2	Moxley et al., 1997	J Oral Maxillofac Surg	1	Yes	Yes	No	Mandible
3	Block et Scheufler, 2001	J Oral Maxillofac Surg	1	Yes	Yes (<i>verrucous carcinoma</i>)	Yes (leukoplakia)	Mandible
4	Shaw et al., 2004	Int J Oral Maxillofac Surg	2	No (2)	Yes (2)	Yes (leukoplakia); no (1)	Mandible
5	Czerninski et al., 2006	Quintessence Int	2	Yes (2)	Yes (1); no (1)	Yes (1 lichen); no (1)	Mandible
6	Abu El-Naaj et al., 2007	Rev Stomatol Chir Maxillofac	2	Yes (1); no (1)	No (2)	Yes (lichen); no (1)	Mandible
7	Schache et al., 2008	Br J Oral Maxillofacial Surg	1	No	No	No	Mandible
8	Chimenos-Küstner et al., 2008	Rev Port Estomatol Cir Maxilofac	1	Yes	No	No	Mandible
9	Eguia del Valle et al., 2008	Med Oral Patol Oral Cir bucal	1	No	No	No	Mandible
10	Gallego et al., 2008	J Am Dent Assoc	1	No	Yes	Yes (lichen)	Mandible
11	Kwok et al., 2008	Br Dent J	3	Yes (3)	Yes (1) No (2)	No (3)	Mandible
12	Gallego et al., 2009	Dent Traumatol	1	Yes	No	Yes (lichen)	Mandible
13	Gulati et al., 2009	Ann R Coll Surg Engl	1	Yes	Yes	Yes (leukoplakia)	Mandible
14	De Ceulaer et al., 2010	J Oral Maxillofac Surg	3	? (3)	Yes (3)	No (3)	Mandible
15	Meijer et al., 2010	J Oral Maxillofac Surg	1	?	Yes	No	Mandible
16	Moshref et al., 2011	J Clin Exp Dent	1	No	No	No	Mandible
17	Bhatavadekar 2012	J Oral Implantol	1	No	No	No	Maxilla
18	Jané-Salas et al., 2012	Med Oral Patol Oral Cir Bucal	2	Yes (1); no (1)	No (2)	No (2)	Tongue

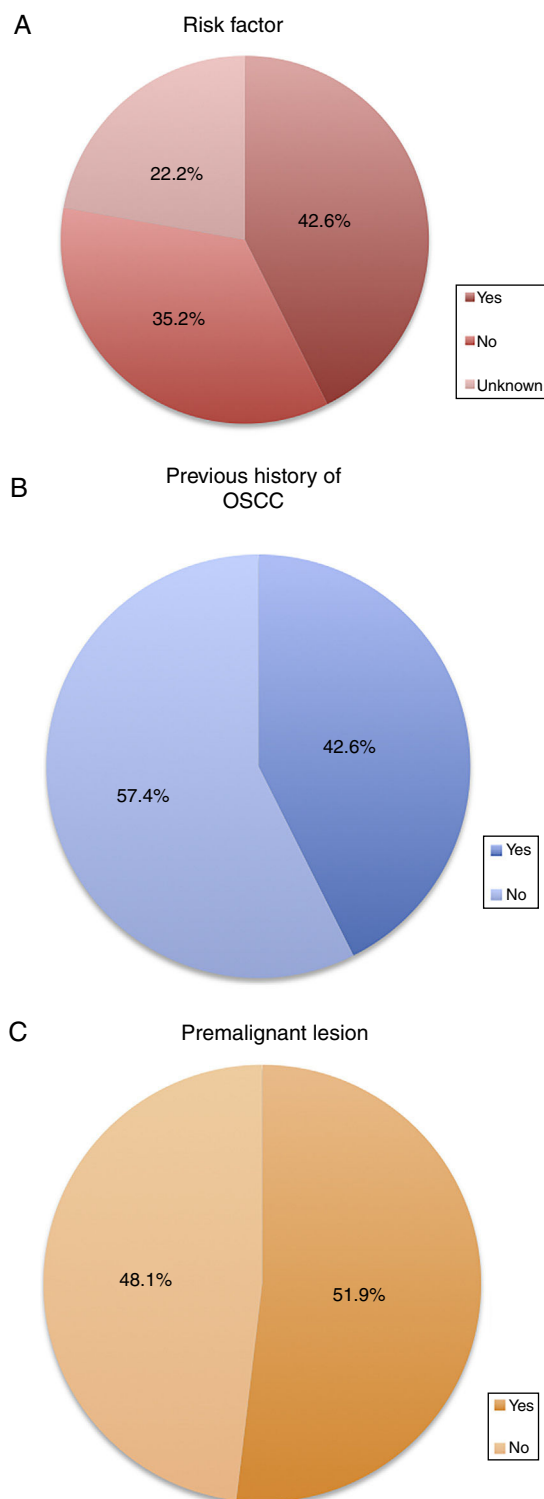

Fig. 8 – There was a total of 54 patients found in the systematic review. **A:** the comparison of risk factors present, **B:** the existence of a previous OSCC and **C:** the presence or not of a premalignant lesion.

difficult to defend as a space exists surrounding natural teeth, and there is no reason to believe that the space surrounding an implant is biologically different and would favor a tumoral invasion.⁶ Another option is that an un-diagnosed malignant or pre-malignant lesion in the area previous to the placement of the implant was present, and that the implant simply carried tumoral cells into the bone. Ultimately, the influence of dental implants in jaw invasion is unknown.⁴

Radiotherapy as the source of malignant degeneration is another theory. Fukumoto et al.³⁰ studied radio-induced tumors, and reached the conclusion that the following conditions had to be met: be histologically different from the primary tumor, have a latency period of at least 5 years but less than 10 years, and be within the radiation field. De Celular et al.²³ published three cases of SCC recurrence surrounding dental implants, in which 2 of them had received radiotherapy after the primary resection. These authors propose a theory of a negative influence of the implant on the radiation field and the dose of radiation, possibly due to the shadow-effect that the implant may have. Of our own series, two patients with a past history of oral tumors had also received radiotherapy after the primary resection. One of them (case 2) had a history of oral SCC, received post-surgical radiation after a second primary tumor, and was diagnosed with a third primary tumor a year later. The other case (case 5) had a second primary tumor in the anterior region of the jaw, after receiving adjuvant radiotherapy after glossectomy due to SCC of the tongue. In both cases, the location of the carcinoma surrounding the implant was within the boundaries of the radiation field that the patient had received.

Chronic swelling appears to be one of the closely associated risk factors to develop OSCC. Virchow in 1863 was the first to describe a possible association between chronic inflammation and cancer. The persistence of this swelling could induce cellular proliferation and cell survival extension by activating oncogenes and inactivating tumor suppressor genes.² There are various studies that defend the relationship between chronic inflammation and the development of a malignant tumor (such as Crohn's disease and colorectal cancer, or Barrett's esophagus and esophageal adenocarcinoma).⁸ One theory is that constant inflammation of the gingival tissue surrounding dental implants could induce carcinogenesis caused by cytokine mediators (such as prostaglandins, interleukin-1, interleukin-6 and tumoral necrosis factor).¹ Implants could be the cause of the initial swelling, especially in sensitized or at-risk tissue (such as in an alcoholic or a smoker), or be implicated in the increase of inflammation.⁴ Other theories establish the cause as a disturbance in the microenvironment of the cell, although in contradiction to this theory is the wide range of timeframes between the placement of the DI and the diagnosis of the tumor.⁸

None of these theories have been proven, but what seems to be clear is that implants can cause a state of chronic inflammation in a patient at risk or with a previous history of cancer, and that this may be associated with the appearance or recurrence of OSCC. Patients with previous intraoral SCC that are operated on and later receive dental rehabilitation require a close follow-up, with a regular physical examination of the peri-implant area, and a biopsy of any suspicious lesion or lesion that does not cure within a reasonable timeframe,

especially in patients in which curettage is used as part of the treatment of PI.

A biopsy can also be useful for the diagnosis of other pathologies surrounding implants. In the systematic review of articles, other malignant lesions concurrent with DI were also found: 5 cases of bone metastasis to the jaw (3 cases of lung cancer and 3 of breast cancer). The literature review also retrieved one case of osteosarcoma and another case of type-B lymphoma (neither patient had any risk factor or past oncological history). Another case of basal cell carcinoma was also identified in a patient that had the same lesion in other intraoral locations.

The presence of intraoral lesions should also be taken in consideration when contemplating dental rehabilitation with implants. Lichen planus is a pre-neoplastic condition with a rate of malignant transformation risk of 1%⁵ (between 0 and 12.5%³¹). That dental implants favor this malignant transformation of premalignant lesions is unknown and should be further studied in the future.

Conclusion

Although there are no studies that prove a direct relationship between the presence of dental implants and the risk of SCC, it appears that chronic inflammation of the tissue surrounding the implant could be an important factor. The incidence rate of SCC surrounding DI seems to be high in patients with previous oral tumors, and very low outside of this group. In conclusion, a surveillance of patients with PI, especially those with risk factors, a previous history of OSCC or presence of leukoplakia or lichen planus, is highly recommended, and a biopsy should be performed of lesions that are similar to PI but do not respond well to regular treatment, have a sluggish or rapid progression, or are accompanied by local anesthesia or paresthesia.

Conflict of interests

The authors declare no conflict of interests.

REFERENCES

- Jané-Salas E, López-López J, Roselló-Llabrés X, Rodríguez-Argueta OF, Chimenó-Küstner E. Relationship between oral cancer and implants: clinical cases and systematic literature review. *Med Oral Patol Oral Cir Bucal*. 2012;17:e23.
- Salgado-Peralvo AO, Arriba-Fuente L, Mateos-Moreno MV, Salgado-García A. Is there an association between dental implants and squamous cell carcinoma? *Br Dent J*. 2016;221.
- Gonzalez-García R, Naval-Gías L, Roman-Romero L, Sastre-Perez J, Rodríguez-Campo FJ. Local recurrences and second primary tumors from squamous cell carcinoma of the oral cavity: a retrospective analytic study of 500 patients. *Head Neck*. 2009;31:1168.
- Nariai Y, Kanno T, Sekine J. Histopathological features of secondary squamous cell carcinoma around a dental implant in the mandible after chemoradiotherapy: a case report with a clinicopathological review. *J Oral Maxillofac Surg*. 2016;74:982-90.
- Marini E, Spink MJ, Messina AM. Peri-implant primary squamous cell carcinoma: a case report with 5 years' follow-up. *J Oral Maxillofac Surg*. 2013;71:322-6.
- Bhatavadekar NB. Squamous cell carcinoma in association with dental implants: an assessment of previously hypothesized carcinogenic mechanisms and a case report. *J Oral Implantol*. 2012;37.
- Raiser V, Abu-El Naaj I, Shlomi B, Fliss DM, Kaplan I. Primary oral malignancy imitating peri-implantitis. *J Oral Maxillofac Surg*. 2016;1-8.
- Kaplan I, Zeevi I, Tal H, Rosenfeld E, Chaushu G. Clinicopathologic evaluation of malignancy adjacent to dental implants. *Oral Surg Oral Med Oral Pathol Oral Radiol*. 2017;123:103-12.
- Bhandari S, Rattan V, Panda N, Vaiphei K, Mittal BR. Oral cancer or periimplantitis: a clinical dilemma. *J Prosthet Dent*. 2016;115:658-61.
- Clapp C, Wheeler JC, Martof AB, Levine PA. Oral squamous cell carcinoma in association with dental osseointegrated implants. An unusual occurrence. *Arch Otolaryngol Head Neck Surg*. 1996;122:1402-3.
- Moxley JE, Stoelinga PJ, Blijdorp PA. Squamous cell carcinoma associated with a mandibular stable implant. *J Oral Maxillofac Surg*. 1997;55:1020-2.
- Block MS, Scheufler E. Squamous cell carcinoma appearing as peri-implant bone loss: a case report. *J Oral Maxillofac Surg*. 2001;59:1349-52.
- Shaw R, Sutton D, Brown J, Cawood J. Further malignancy in field change adjacent to osseointegrated implants. *Int J Oral Maxillofac Surg*. 2004;33:353-5.
- Czerninski R, Kaplan I, Almozni G, Maly A, Regev E. Oral squamous cell carcinoma around dental implants. *Quintessence Int*. 2006;37:707-11.
- Abu El-Naaj I, Trost O, Tagger-Green N, Trouilloud P, Robe N, Malka G, et al. Peri-implantitis or squamous cell carcinoma? *Rev Stomatol Chir Maxillofac*. 2007;108:458-60.
- Schache A, Thavaraj S, Kalavrezos N. Osseointegrated implants: a potential route of entry for squamous cell carcinoma of the mandible. *Br J Oral Maxillofac Surg*. 2008;46:397-9.
- Chimenos-Küstner E, López-López J, Finestres-Zubeldia F. Squamous carcinoma after dental implants: a clinical case. *Rev Port Estomatol Cir Maxilofac*. 2008;49:97-100.
- Eguía del Valle A, Martínez-Conde L, Lamosas R, López Vicente J, Uribarri Etxebarria A, Aguirre Urizar JM. Primary oral squamous cell carcinoma arising around dental osseointegrated implants mimicking peri-implantitis. *Med Oral Patol Oral Cir Bucal*. 2008;13:489-91.
- Gallego L, Junquera L, Baladrón J, Villarreal P. Oral squamous cell carcinoma associated with symphyseal dental implants: an unusual case report. *J Am Dent Assoc*. 2008;139:1061-5.
- Kwok J, Eyeson J, Thompson I, McGurk M. Dental implants and squamous cell carcinoma in the at risk patient-report of three cases. *Br Dent J*. 2008;205:543-5.
- Gallego L, Junquera L, Llorente S. Oral carcinoma associated with implant-supported overdenture trauma: a case report. *Dent Traumatol*. 2009;25:3-4.
- Gulati A, Puthussery FJ, Downie IP, Flood TR. Squamous cell carcinoma presenting as peri-implantitis: a case report. *Ann R Coll Surg Engl*. 2009;91:8-10.
- De Ceulaer J, Magremanne M, van Veen A, Scheerlinck J. Squamous cell carcinoma recurrence around dental implants. *J Oral Maxillofac Surg*. 2010;68:2507-12.
- Meijer GJ, Dieleman FJ, Bergé SJ, Merckx MAW. Removal of an oral squamous cell carcinoma including parts of osseointegrated implants in the marginal mandibulectomy: a case report. *J Oral Maxillofac Surg*. 2010;14:253-6.

25. Moshref M, Jamilian A, Lotfi A, Showkatbakhsh R. Oral squamous carcinoma associated with dental implant—a case report and literature review. *J Clin Exp Dent*. 2011;3:166–8.
26. Moergel M, Karbach J, Kunkel M, Wagner W. Oral squamous cell carcinoma in the vicinity of dental implants. *Clin Oral Invest*. 2014;18:277–84.
27. Norton MR. Dental implants. Potential relationship with cancer. *Br Dent J*. 2016;222 [Letter to the Editor].
28. Da Silva SD, Hier M, Mlynarek A, Kowalski LP, Alaoui-Jamali MA. Recurrent oral cancer: current and emerging therapeutic approaches. *Front Pharmacol*. 2012;3:149.
29. Leemans CR, Tiwari R, Nauta JJ, van der Waal I, Snow GB. Recurrence at the primary site in head and neck cancer and the significance of neck lymph node metastases as a prognostic factor. *Cancer*. 1994;73:187–90.
30. Fukumoto M, Matsumoto Y. Second malignancies after radio-therapy: analysis of cases accumulated by a questionnaire in Japan. *Jpn J Cancer Clin*. 2004;50: 1081.
31. González-Moles MA, Scully C, Gil-Montoya JA. Oral lichen planus: controversies surrounding malignant transformation. *Oral Dis*. 2008;14:229–43.