



Descriptive aspects of odontoma: literature review

Aspectos descriptivos del odontoma: revisión de la literatura

Lucía Thistle Barba,* Daniela Muela Campos,§ Martina M Nevárez Rascón,§
 Víctor A Ríos Barrera,§ Alfredo Nevárez Rascón§

ABSTRACT

Odontoma is the most commonly found odontogenic tumor (35-76%). Odontoma is a benign tumor originating from an alteration of differentiated mesenchymal and epithelial odontogenic cells; it has the capacity of forming enamel, dentin and cement. They are classified into compound and complex, in a 2:1 relationship, the difference between both being dental tissue organization. Etiology is still unknown but relation to infections, hereditary anomalies, odontoblastic hyperactivity and trauma has been explored. Since these tumors are asymptomatic, 75% of all cases are diagnosed before the second decade of life, due to a delay in eruption of permanent teeth. Treatment of choice for these tumors is enucleation, attempting to preserve the tooth; relapse is very uncommon.

Key words: Odontoma, complex odontoma, compound odontoma, odontogenic tumor, impacted retained tooth.

Palabras clave: Odontoma, odontoma complejo, odontoma compuesto, tumor odontogénico, diente retenido.

RESUMEN

Los odontomas corresponden a los tumores odontogénicos más comunes (35-76%). Es un tumor benigno originado a partir de una alteración de células odontogénicas epiteliales y mesenquimatosas diferenciadas con capacidad de formar esmalte, dentina y cemento. Se clasifican en compuestos y complejos en una relación de 2:1, siendo la diferencia entre ambos la organización del tejido dentario. La etiología es desconocida pero se ha explorado la ocasión a infecciones, anomalías hereditarias, hiperactividad odontoblástica y traumatismos. El 75% de los casos se diagnostican antes de la segunda década de vida debido a un retraso en la erupción dental permanente, ya que son asintomáticos. El tratamiento es la enucleación tratando de conservar el diente permanente, siendo las recidivas poco frecuentes.

INTRODUCTION

Presently, the World Health Organization (WHO) classifies odontoma within the category of odontogenic tumors (OT) composed by epithelium and odontogenic ectomesenchyme with or without formation of mineralized dental tissues.¹ The term odontoma was coined by Pierre Paul Broca in 1867, with it he described any tumor created by the excessive transitory or full growth of dental tissues.² Later on, in 1946 Thoma KM and Goldman HM formulated a presently disused odontoma classification.³ Odontoma are classified taking into account organization and degree of alteration of odontogenic cells, there are two classifications: compound (CpO) and complex (CO).^{1,4} Compound odontogenic tumor (CpO) exhibits morphological and histological differentiation, while complex odontogenic tumor (CO) only presents histological differentiation.⁵ In CpO multiple amorphous dental structures are formed (denticles), while in CO a solid mass of dental soft and hard tissues is formed, these tissues are haphazardly arranged and do not resemble the morphology of a tooth.^{4,6,7}

Etiology

Etiology of these tumors is unknown, nevertheless, some authors have described the possible relationship with trauma in primary dentition, Malassez paradental remains, inflammation processes, odontoblastic hyperactivity and hereditary anomalies (Gardner and Herman syndrome).⁸⁻¹²

Epidemiological aspects

Worldwide reported frequency of odontogenic tumors varies to a wide range (1-32%).¹³ Most of these

* Student of Pediatric Stomatology Master's Degree, School of Dentistry, Chihuahua Autonomous University, Mexico.

§ Research Professor at the School of Dentistry, Autonomous University of Chihuahua, Mexico.

Received: January 2015. Accepted: March 2016.

© 2016 Universidad Nacional Autónoma de México, [Facultad de Odontología]. This is an open access article under the CC BY-NC-ND license (<http://creativecommons.org/licenses/by-nc-nd/4.0/>).

This article can be read in its full version in the following page:
<http://www.medigraphic.com/facultadodontologiaunam>

series report odontoma as the most prevalent lesion of odontogenic tumors in an interval of 35 to 76%.¹³⁻¹⁹ Buchner et al,¹³ studied in 2006 a sample of 1,088 odontogenic tumors, of which 76% corresponded to odontoma. Previous to that, in 1997, Mosqueda Taylor et al examined 349 odontogenic tumors, out of which 35% were odontoma.¹⁴ This difference in prevalence among various studies can be due to differences in terminology and classification; possible association to ethnic or genetic aspects is equally suggested.⁸

Odontoma frequency according to gender has been variously reported in several studies, to this date no consensus has been reached, this can be due to the subtle prevalence differences reported between both genders.⁸

Some authors report higher prevalence in females^{17,20-22} while others have reported higher prevalence in males.^{13,23-25} Hidalgo O et al conducted in 2008 a meta-analysis on epidemiological characteristics of odontoma. They studied 3,065 cases and mention in their results that 49.4% were female patients and 50.6% males.⁸ Concluding thus there was no significant difference according to gender; this concurs with different studies.^{14,26-28} According to age diagnosis, odontoma can be identified at wide age ranges, nevertheless a high prevalence peak is reported in the second decade of life.^{21,25,27-30}

Clinical characteristics

In scientific literature, three clinical presentations of odontoma have been recognized: intra-osseous, extra-osseous and erupted. Intra-osseous odontoma are the most frequent.³¹ The most frequently reported location is the incisor-canine area of the upper jaw (67%) followed by lower-anterior and lower-posterior areas of the lower jaw (33%).^{14,26-28,32} CpO clearly appear more frequently than complex odontoma in the anterior section of the upper jaw over the crown of one of more non-erupted teeth, or between roots of erupted teeth (61%) (*Figure 1*), whereas complex odontoma most frequently appears in the posterior section of the mandible (59%) (*Figure 2*).^{8,33,34}

Some other more uncommon isolated cases have been reported in the maxillary sinus, nasal cavity and floor of the orbit.⁸

Odontoma are benign, not very aggressive tumors which usually do not elicit symptoms; over half the cases are discovered as radiographic findings (57%).⁸ Different studies report an association (16-61%) with impacted teeth.^{35,36}

Most odontoma are intra-osseous, nevertheless there are reported cases of odontoma which have erupted into

the oral cavity.⁷ Crespo et al, reported a case of chronic maxillary sinusitis secondary to drain obstruction caused by an odontoma;³⁷ Suenaga et al presented the case of a complex odontoma located in the right nasal fossa which caused nasal obstruction and bleeding.¹⁸

Amado-Cuesta et al conducted a literature review in which they reviewed 38 cases of compound odontoma. In that review denticle numbers varied from 4 to 28. In a case reported by Sharma et al a compound odontoma with 37 denticles was extracted; denticles exhibited concrescence, fusion and laceration.¹¹

Radiographic characteristics

Compound odontoma (*Figure 1*) can be observed as radio-opaque masses with irregular margins adopting a tooth-like configuration; they present radio-lucid peripheral borders, whilst complex odontoma exhibit unique radio-opacity.⁴ According to the degree of odontoma calcification, three stages of development can be identified: in the first stage the lesion appears radio-lucid (due to lack of calcification of dental tissues), the intermediate stage is characterized by partial calcification, and in the final stage the odontoma appears radio-opaque and surrounded by a radio-lucid halo (*Figure 2*).²¹

Histological characteristics

From a histological point of view, compound odontoma (*Figure 3*) are characterized by presence of dental tissue, demineralized enamel, dentin, cement and pulp, arranged in an organized manner of dental structures and partially surrounded by a connective tissue capsule. Conversely, complex odontoma (*Figure 4*) exhibit a disorganized mass of hard dental tissue;⁶ odontogenic epithelium strands can be found in the periphery,²⁰ and sometimes, presence of phantom cells, cementicles and ameloblastic epithelium can be detected.⁴ These tumors can be associated to other odontogenic tumors such as ameloblastoma, ameloblastic fibro-odontoma, odonto-ameloblastoma, calcifying epithelial odontogenic tumor, adenomatoid odontogenic tumor and dentigerous cyst, therefore histopathological study is recommended in all cases.¹⁵ Soluk Tekkesin M et al, conducted a study in 2012 where they assessed histological characteristics of 160 odontoma. Within their results they mention that ameloblastic epithelium was more frequently observed in complex odontoma, whereas mesenchymal odontogenic tissue was mainly observed in compound odontoma; they equally reported that phantom cells were found in up to 20% of examined samples.⁴

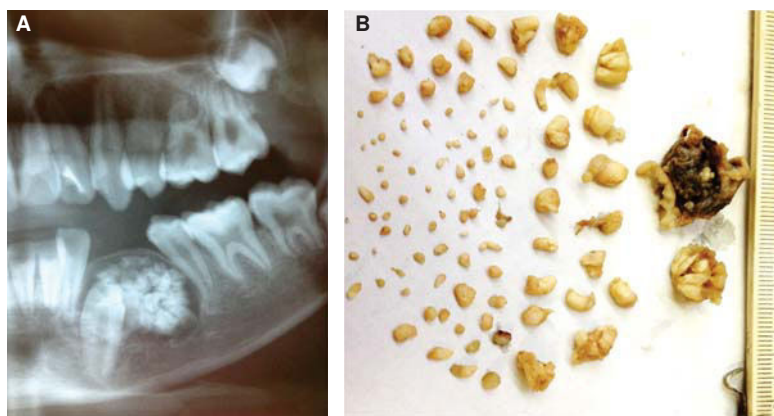

Figure 1.

A) Compound odontoma in lower premolars. **B)** Macroscopic image of compound odontoma constituted by a capsule of fibrous tissue and multiple denticles.

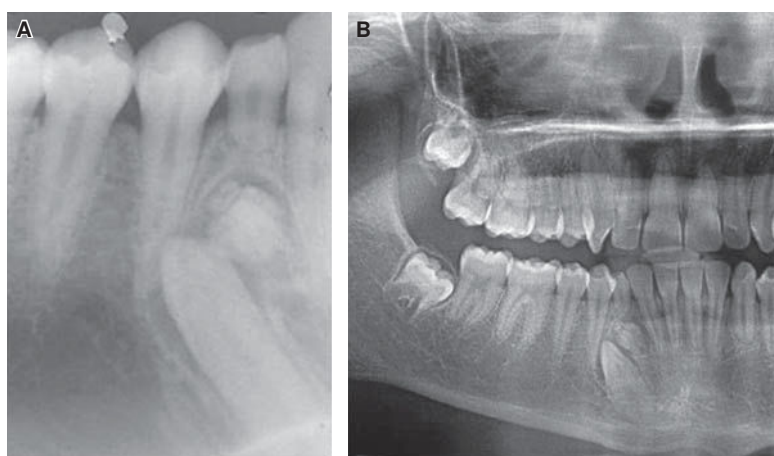

Figure 2.

A) Periapical projection of complex odontoma. **B)** Complex odontoma in the area of lower premolars (orthopantomography).

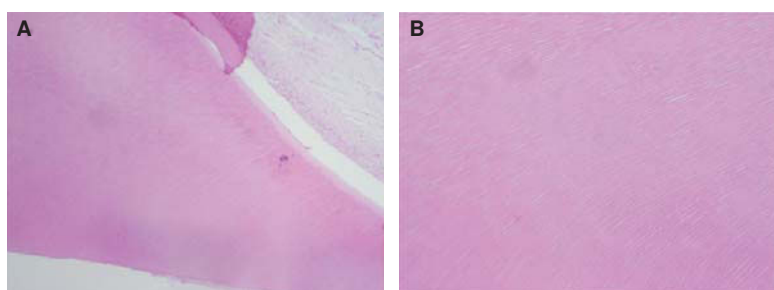

Figure 3.

A) Histopathology of compound odontoma characterized by the presence of dental tissues arranged in an organized manner, dentin and pulp. **B)** Dentin (400x).

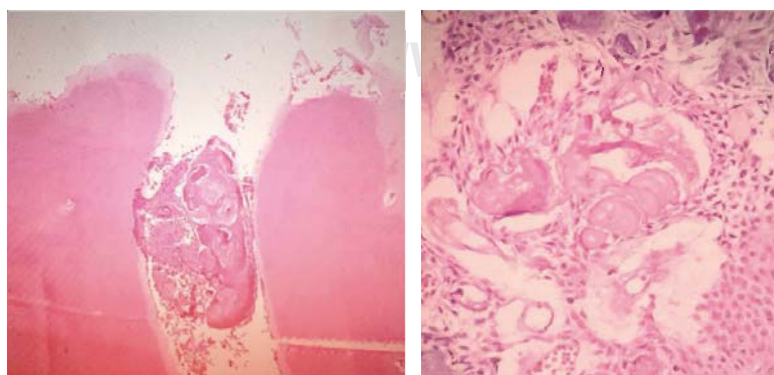

Figure 4.

Histopathology of complex odontoma, disorganized mass of dentin-like material and enamel prisms.

Differential diagnosis

When complex odontoma is in its intermediate phase it resembles other lesions such as fibro-osseous lesions, calcifying cystic odontogenic tumors, fibrous dysplasia and chronic osteomyelitis.²⁰ Odontoma is an odontogenic tumor most frequently associated to calcifying cystic odontogenic tumors, it can be found in up to 24% of all cases.²² Likewise, differential diagnosis must be performed with ameloblastic fibroma, ameloblastic fibro-odontoma, and odonto-ameloblastoma. If they exhibit a radiographic image similar to that of odontoma and are located in the intra-radicular area, a differential diagnosis must be established with lesions such as focal residual osteitis, cementoma, calcifying epithelial odontogenic tumor, adenomatoid odontogenic tumor, supernumerary tooth, cementing fibroma or benign osteoblastoma. When it is found surrounding a crown, it should be differentiated from adenomatoid odontogenic tumors, calcifying epithelial odontogenic tumor, ameloblastic fibrodentinoma or an odonto-ameloblastoma. In the maxillary sinus it could be confused with sinusitis, periapical infection with antral polyps, antral mycosis, displaced root or tooth, foreign body, peripheral osteoma, mesenchymal benign neoplasia, inverted papilloma or antral carcinoma or sarcoma.²⁶

Prognosis

Some of the complications that might arise are the following: impacted teeth, nasal obstruction, otodental syndrome.¹⁵ Odontoma and supernumerary teeth are the main cause of permanent incisors' impaction, due to the existing direct obstruction to their eruption.²⁶ In exceptional cases, spontaneous eruption of odontoma into the mouth occurs, accompanied by possibility of eliciting pain, inflammation of adjacent soft tissues or infection associated to the suppuration. Twenty reports of erupted odontoma were found in literature review, out of which eleven were complex odontoma, and nine were compound odontoma.²⁷ Erupted odontoma can exhibit caries and entail abscess formation.¹¹

Treatment

Treatment of choice consists in conservative surgical enucleation by means of the removal of the conjunctive tissue capsule that surrounds it, suitably preparing the sample for the histo-pathological study which will support an accurate diagnosis.^{15,20} Sometimes, orthodontic treatment will be required to reposition the arch of the retained tooth.¹⁰ Prognosis is

generally favorable, with scarce relapse index; relapse rate increases when enucleation is conducted during the first calcification stage.^{21,26}

Final consideration

Literature review revealed a wide panorama of descriptive aspects for odontoma. Odontoma is one of the most frequently found odontogenic tumors; it is detected through routine radiographic examination, and mainly found in patients in their second decade of life.⁸ It is therefore advisable to conduct a timely and accurate diagnosis in order to avoid subsequent complications.¹¹ It is further recommended to perform histopathological analyses so as to discard the possibility of association to some other type of odontogenic tumor.²²

REFERENCES

1. Barnes L, Eveson JW, Reichart P et al. *Pathology and genetics of head and neck tumors. WHO. Classification of tumors*. Lyon: IARC Press; 2005. pp. 284-327.
2. Philipsen HP, Reichart PA. Classification of odontogenic tumours. A historical review. *J Oral Pathol Med*. 2006; 35 (9): 525-529.
3. Thoma KM, Goldman HM. *Oral pathology*. 5th ed. St Louis: The CV Mosby Company; 1960. pp. 1221-1222.
4. Soluk-Tekkesin M, Pehlivan S, Olgac V, Aksakalli N, Alatlı C. Clinical and histopathological investigation of odontomas: review of the literature and presentation of 160 cases. *J Oral Maxillofac Surg*. 2012; 70 (6): 1358-1361.
5. Sánchez A, Liceaga CJ. Odontoma complejo de tamaño inusual. Revisión de literatura y reporte de un caso. *Rev Mex Cir Bucal Max*. 2012; 8 (3): 103-109.
6. Vázquez DJ, Gandini PC, Carbajal EE. Odontoma compuesto: diagnóstico radiográfico y tratamiento quirúrgico de un caso clínico. *Avances en Odontostomatología*. 2008; 24 (5): 307-312.
7. Yépez J, Castillo JL, Molina M. Odontoma compuesto mandibular. Reporte de caso. *Revista MedULA*. 2009; 18: 138-143.
8. Hidalgo O, Leco MI, Martínez JM. Metaanalysis of the epidemiology and clinical manifestations of odontomas. *Med Oral Patol Oral Cir Bucal*. 2008; 13 (11): 730-734.
9. Iatrou I, Vardas E, Theologie-Lygidakis N, Leventis M. A retrospective analysis of the characteristics, treatment and follow-up of 26 odontomas in Greek children. *J Oral Sci*. 2010; 52 (3): 439-447.
10. Harris J, Díaz A, Carbonell Z. Odontoma compuesto. Una patología oral a considerar. *Revista de la Facultad de Ciencias de la Salud*. 2009; 7 (1): 91-94.
11. Nelson-Filho P, Silva RA, Faria G, Freitas AC. Odontoma-like malformation in a permanent maxillary central incisor subsequent to trauma to the incisor predecessor. *Dent Traumatol*. 2005; 21 (5): 309-312.
12. Da Silva TK, Aroeira C, Pereira M, Farinhas JA, Guimaraes L. Management of permanent maxillary central incisor impacted by odontoma-like malformation: 48 months follow up. *Braz J Health*. 2010; 1: 215-221.
13. Buchner A, Merrell PW, Carpenter WM. Relative frequency of centralodontogenic tumors: a study of 1,088 cases from Northern California and comparison to studies from other parts of the world. *J Oral Maxillofac Surg*. 2006; 64 (9): 1343-1352.

14. Mosqueda-Taylor A, Ledesma-Montes C, Caballero-Sandoval S, Portilla-Robertson J, Ruiz-Godoy Rivera LM, Meneses-García A. Odontogenic tumors in Mexico: a collaborative retrospective study of 349 cases. *Oral Surg Oral Med Oral Pathol Oral Radiol Endod.* 1997; 84 (6): 672-675.
15. Daley TD, Wysocki GP, Pringle GA. Relative incidence of odontogenic tumors and oral and jaw cysts in a Canadian population. *Oral Surg Oral Med Oral Pathol.* 1994; 77 (3): 276-280.
16. Regezi JA, Kerr DA, Courtney RM. Odontogenic tumors: analysis of 706 cases. *J Oral Surg.* 1978; 36 (10): 771-778.
17. Ochsenius G, Ortega A, Godoy L, Peñafiel C, Escobar E. Odontogenic tumors in Chile: a study of 362 cases. *J Oral Pathol Med.* 2002; 31: 415-420.
18. Tawfik MA, Zyada MM. Odontogenic tumors in Dakahlia, Egypt: 12. Analysis of 82 cases. *Oral Surg Oral Med Oral Pathol Oral Radiol Endod.* 2010; 109: 67-73.
19. Luo HY, Li TJ. Odontogenic tumors: a study of 1309 cases in a 16. Chinese population. *Oral Oncol.* 2009; 45: 706-711.
20. Philipsen HP, Reichart PA, Praetorius F. Mixed odontogenic tumours and odontomas. Considerations on interrelationship. Review of the literature and presentation of 134 new cases of odontomas. *Oral Oncol.* 1997; 33 (2): 86-99.
21. Hisatomi M, Asaumi JI, Konouchi H, Honda Y, Wakasa T, Kishi K. A case of complex odontoma associated with an impacted lower deciduous second molar and analysis of the 107 odontomas. *Oral Dis.* 2002; 8 (2): 100-105.
22. García-Consuegra L, Junquera LM, Albertos JM, Rodríguez O. Odontomas. A clinical-histological and retrospective epidemiological study of 46 cases. *Med Oral.* 2000; 5 (5): 367-372.
23. Tomizawa M, Otsuka Y, Noda T. Clinical observations of odontomas in Japanese children: 39 cases including one recurrent case. *Int J Paediatr Dent.* 2005; 15 (1): 37-43.
24. Adebayo ET, Ajike SO, Adekeye EO. A review of 318 odontogenic tumors in Kaduna, Nigeria. *J Oral Maxillofac Surg.* 2005; 63 (6): 811-819.
25. Miki Y, Oda Y, Iwaya N, Hirota M, Yamada N, Aisaki K et al. Clinicopathological studies of odontoma in 47 patients. *J Oral Sci.* 1999; 41 (4): 173-176.
26. Amado-Cuesta S, Gargallo-Albiol J, Berini-Aytés L, Gay-Escoda C. Review of 61 cases of odontoma. Presentation of an erupted complex odontoma. *Med Oral.* 2000; 8 (5): 366-373.
27. Patiño-Illa C, Berini-Aytés L, Sánchez-Garcés MA, Gay-Escoda C. Odontomas complejos y compuestos: análisis de 47 casos. *Arch Odonto Estomatol.* 1995; 11 (8): 423-430.
28. Fernández AM, Duarte EC, Pimenta FJ, Souza LN, Santos VR, Mesquita RA et al. Odontogenic tumors: a study of 340 cases in a Brazilian population. *J Oral Pathol Med.* 2005; 34 (10): 583-587.
29. Tomizawa M, Otsuka Y, Noda T. Clinical observations of odontomas in Japanese children: 39 cases including one recurrent case. *Int J Paediatr Dent.* 2005; 15 (1): 37-43.
30. Olgac V, Koseoglu BG, Aksakalli N. Odontogenic tumours in Istanbul: 527 cases. *Br J Oral Maxillofac Surg.* 2006; 44 (5): 386-388.
31. Junquera L, de Vicente JC, Roig P, Olay S, Rodríguez-Recio O. Intraosseous odontoma erupted into the oral cavity: an unusual pathology. *Med Oral Patol Oral Cir Bucal.* 2005; 10 (3): 248-251.
32. Dávila DA. Enuclación de un odontoma compuesto mandibular. Comunicación de un caso clínico. *Revista de Especialidades Médico-Quirúrgicas.* 2010; 15 (2): 92-96.
33. Maden EA, Altun C, Sencimen M. A case report of compound odontoma associated with an unerupted maxillary central incisor. *Arch Clin Exp Surg.* 2014; 3 (1): 47-51.
34. Bodin I, Julin P, Thomsson M. Odontomas and their pathological sequels. *Dentomaxillofac Radiol.* 1983; 12 (2): 109-114.
35. Da Silva LF, David L, Ribeiro D, Felino A. Odontomas: a clinicopathologic study in a Portuguese population. *Quintessence Int.* 2009; 40 (1): 61-72.
36. Crespo J, Ruiz M, Delgado M, García E, Crespo J. Compound odontoma as a cause of chronic maxillary sinusitis. *Acta Otorrinolaringol Esp.* 2008; 59 (7): 359-361.
37. Suenaga H, Unami M, Hoshi K, Mori Y, Takato T. Ectopic complex odontoma of the nasal cavity: a rare case. *J Oral Maxillofac Surg Med Pathol.* 2014; 26 (3): 347-350.

Mailing address:

Dr. Alfredo Nevárez Rascón

E-mail: alfredonevarez@hotmail.com