

7. Navaneethan U, Njei B, Lourdasamy V, Konjeti R, Vargo JJ, Parsi MA. Comparative effectiveness of biliary brush cytology and intraductal biopsy for detection of malignant biliary strictures: a systematic review and meta-analysis. *Gastrointest Endosc.* 2015;81:168–76.

Mahdieh Ghoddosi^a, Ahmad Hormati^{b,c,*},
Davoud Ouladdamesghi^d, Sajjad Ahmadpour^c

^a Department of Pathology, Shahid Beheshti Medical Centre, Qom University of Medical Sciences, Qom, Iran

^b Gastrointestinal and Liver Diseases Research Center, Iran University of Medical Sciences, Tehran, Iran

^c Gastroenterology and Hepatology Diseases Research Center, Qom University of Medical Sciences, Qom, Iran

^d Clinical Research Development, Qom University of Medical Sciences, Qom, Iran

* Corresponding author.

E-mail address: hormatia@yahoo.com (A. Hormati).

<https://doi.org/10.1016/j.gastrohep.2021.01.005>

0210-5705/ © 2021 Published by Elsevier España, S.L.U.

The advantages of capsule endoscopy in the anemia algorithm for tapeworm recognition



Ventajas de la endoscopia capsular en el algoritmo de la anemia para el reconocimiento de la tenia

Dear Editor:

Taeniasis in humans can be related to two main species for which are the beef tapeworm, *Taenia saginata*, or the pork tapeworm, *Taenia solium*. Infected people excrete the eggs in the feces into the environment, from where those are ingested by an intermediate host (e.g. cattle). Individuals become infected by eating raw or undercooked meat containing cysticerci, leading to the sexual reproduction of the adult tapeworm in the human small bowel.¹

T. solium is endemic in regions of Central and South America, sub-Saharan Africa, India and Asia, and prevalence is higher in non-urbanized areas where pigs are raised and sanitary conditions are suboptimal.² *T. saginata* affects 60–70 million individuals, and is considered the most prevalent zoonotic tapeworm, affecting developing and industrialized countries where consumption of undercooked beef is usual.³ A recent systematic review showed that the prevalence of *T. saginata* in Europe based on meat inspection was generally low (below 6.2% in 95% records) and varied between and within countries.³

The authors present a case of a 68 year-old caucasian male with no relevant medical history, who was admitted to our hospital due to a severe microcytic and hypochromic iron-deficiency anemia (+/–6 g/dL) since 1 year ago. The patient denied visible gastrointestinal bleeding or other gastrointestinal symptoms. Upper endoscopy and colonoscopy were unremarkable. A capsule endoscopy was then attempted, showing from the distal jejunum to the terminal ileum, a long, white living tapeworm, compatible of a *Taenia spp* infestation (video), suggestive of *T. saginata* given the genital pores and the numerous (>12) uterine branches in the proglottids (Fig. 1). He admitted to eat raw or undercooked beef. The patient performed a single dose of praziquantel, resulting in resolution of anemia after therapy.

It is important to distinguish between the two main *Taenia species (spp)*, given the risk of neurocysticercosis related with *T. solium*. *Taenia spp* has a scolex which is the head of the tapeworm, and produces proglottids. When proglottids mature, they become gravid and detach from the tapeworm to pass into stool, releasing the eggs. The scolex and the number of uterine branches on each proglottid are morphologically distinguishable between the two species. *T. saginata* has a scolex with no hooks and proglottids have more than 12 primary uterine branches. On the other hand, *T. solium* has a scolex with hooks and proglottids have less than 10 primary uterine branches.⁴

Patients with taeniasis may be asymptomatic or may present with nonspecific symptoms, namely abdominal pain, nausea, vomiting and weight loss. Iron deficiency anemia is rarely recognized as a manifestation of tapeworm infection (taeniasis, diphyllbothriasis, and hymenolepiasis), and only few reports of anemia have been related to taeniasis itself.⁵

The standard stool microscopy may not be accurate enough to detect mature *Taenia* proglottids and its eggs given the intermittent shedding. Moreover, other methods, as the ELISA detection of fecal *Taenia* coproantigens, are not universally available and may not be able to differentiate from other parasites (e.g. *Ascaris* and *Trichuris*). Although, capsule endoscopy is not the gold-standard to diagnose tapeworm infection, this method has been important for the detection and differentiation among the two species, as occurred with our patient.⁴

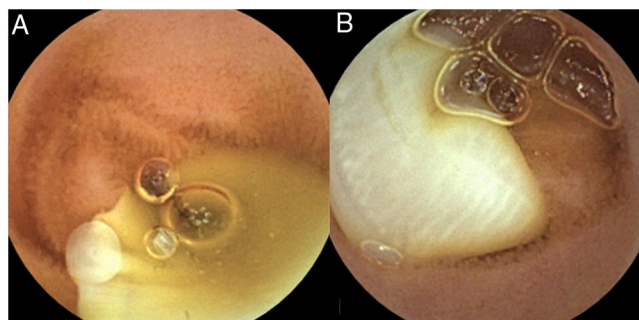

Figure 1 Capsule endoscopy revealing genital pores (A) and numerous (>12) uterine branches (B) in the proglottids, in relation to a *Taenia saginata* infection.

Appendix A. Supplementary data

Supplementary data associated with this article can be found, in the online version, at [doi:10.1016/j.gastrohep.2021.05.004](https://doi.org/10.1016/j.gastrohep.2021.05.004).

References

1. Verran J. Topley and Wilson's microbiology and microbial infections: medical mycology. Br J Biomed Sci. 2008;65:45.
2. Rajshekhar V, Raghava MV, Prabhakaran V, Oommen A, Muliyl J. Active epilepsy as an index of burden of neurocysticercosis in Vellore district, India. Neurology. 2006;67:2135–9.
3. Laranjo-González M, Devleeschauwer B, Gabriël S, Dorny P, Allepuz A. Epidemiology, impact and control of bovine cysticercosis in Europe: a systematic review. Paras Vect. 2016;9:81.
4. Hosoe N, Imaeda H, Okamoto S, Bessho R, Saito R, Ida Y, et al. A case of beef tapeworm (*Taenia saginata*) infection observed by using video capsule endoscopy and radiography (with videos). Gastrointest Endosc. 2011;74:690–1.
5. Barnett K, Emden P, Day AS, Selby WS. Tapeworm infestation: a cause of iron deficiency anemia shown by capsule endoscopy. Gastrointest Endosc. 2007;66:625–7.

Catarina Gomes^{a,*}, Ana Ponte^a, Rita Costa^b,
Manuela Estevinho^a, Carina Silva^b, João Carvalho^a

^a *Gastroenterology Department, Centro Hospitalar Vila Nova de Gaia/Espinho, Portugal*

^b *Internal Medicine Department, Centro Hospitalar Vila Nova de Gaia/Espinho, Portugal*

* Corresponding author.

E-mail address: catarina.rib.gomes@gmail.com (C. Gomes).

<https://doi.org/10.1016/j.gastrohep.2021.05.004>

0210-5705/ © 2021 Elsevier España, S.L.U. All rights reserved.