

Vaginal melanoma

Melanoma de vagina



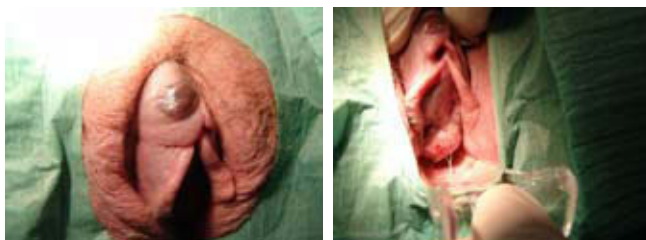

Figures 1 and 2 – Mass on the anterior surface of the vagina, fixed, indurated and violet colored with firm consistency in some areas, measuring about 5-6 cm in size and extending over the anterior vaginal surface and vulvar zone. The urethral meatus appears partially occluded.

I. Fernández García*, L. Rodríguez Villamil,
I. González Rodríguez, R. Gil Ugarteburu,
J.R. Pérez-Carral García, and V. Muruamendiaraz Fernández

*Department of Urology, Hospital de Cabueñes, Gijón,
Asturias, Spain*

**Author for correspondence.*

E-mail: isabelfernandez81@hotmail.com
(I. Fernández García).

Primary melanoma of the female urethra

Melanoma primario de uretra femenina



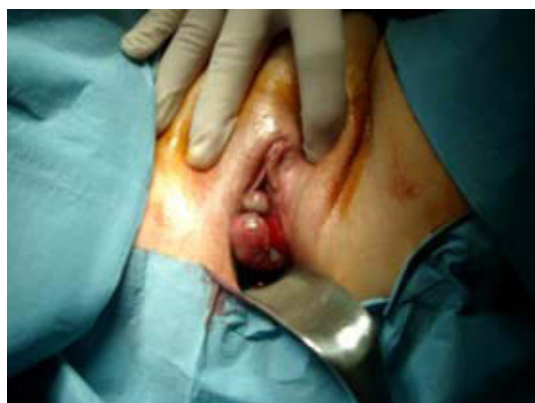

Figure 1 – Presence of an ulcerated vegetating mass measuring about 6 cm in diameter and with a bleeding tendency, dependent upon the urethra.

C. Suárez Fonseca*, A. Maghnie Baydon,
and L. Gómez Tejeda

*Department of Urology, Hospital Nuestra Señora de Sonsoles,
Ávila, Spain*

**Author for correspondence.*

E-mail: csfonseca@yahoo.es (C. Suárez Fonseca).