

- a Spanish university. *Psychiatry Res.* 2020;290:113108, <http://dx.doi.org/10.1016/j.psychres.2020.113108>.
2. Wang C, Pan R, Wan X, Tan Y, Xu L, Ho CS, et al. Immediate psychological responses and associated factors during the initial stage of the 2019 coronavirus disease (COVID-19) epidemic among the general population in China. *Int J Environ Res Public Health.* 2020;17:1729, <http://dx.doi.org/10.3390/ijerph17051729>.
 3. Gallè F, Sabella EA, Ferracuti S, de Giglio O, Caggiano G, Protano C, et al. Sedentary behaviors and physical activity of Italian undergraduate students during lockdown at the time of CoViD-19 pandemic. *Int J Environ Res Public Health.* 2020;17:6171, <http://dx.doi.org/10.3390/ijerph17161711>.
 4. Xie X, Xue Q, Zhou Y, Zhu K, Liu Q, Zhang J, et al. Mental Health Status Among Children in Home Confinement During the Coronavirus Disease 2019 Outbreak in Hubei Province, China. *JAMA Pediatr.* 2020;174:898-900.
 5. Hadinia SH, Carneiro PRO, Fitzsimmons CJ, Bédécarrats GY, Zuidhof MJ. Post-photostimulation energy intake accelerated pubertal development in broiler breeder pullets. *Poult Sci.* 2020;99:2215-29.
 6. Zhang L, Zhang D, Sun Y. Adverse childhood experiences and early pubertal timing among girls: A meta-analysis. *Int J Environ Res Public Health.* 2019;16:2887, <http://dx.doi.org/10.3390/ijerph16162887>.
 7. Gavela-Pérez T, Garcés C, Navarro-Sánchez P, López Villanueva L, Soriano-Guillén L. Earlier menarcheal age in Spanish girls is related with an increase in body mass index between pre-pubertal school age and adolescence. *Pediatr Obes.* 2015;10:410-5.
 8. Brix N, Ernst A, Lauridsen LLB, Parner ET, Arah OA, Olsen J, et al. Childhood overweight and obesity and timing of puberty in boys and girls: Cohort and sibling-matched analyses. *Int J Epidemiol.* 2020;49:834-44.
 9. Verzani M, Bizzarri C, Chioma L, Bottaro G, Pedicelli S, Cappa M. Impact of COVID-19 pandemic lockdown on early onset of puberty: Experience of an Italian tertiary center. *Ital J Pediatr.* 2021;47:52.
 10. Stagi S, de Masi S, Bencini E, Losi S, Paci S, Parpagnoli M, et al. Increased incidence of precocious and accelerated puberty in females during and after the Italian lockdown for the coronavirus 2019 (COVID-19) pandemic. *Ital J Pediatr.* 2020;46:165, <http://dx.doi.org/10.1186/s13052-020-00931-3>.

Ana Belén Ariza Jimenez*,
Francisco Javier Aguilar Gomez-Cardenas
y Carmen de la Camara Moraño

*Sección de Endocrinología Infantil, Unidad de Gestión
Clínica de Pediatría, Hospital Universitario Reina Sofía,
Córdoba, España*

* Autor para correspondencia.

Correo electrónico: micodemas@hotmail.com
(A.B. Ariza Jimenez).

<https://doi.org/10.1016/j.endinu.2021.09.004>
2530-0164/ © 2021 Publicado por Elsevier España, S.L.U. en
nombre de SEEN y SED.

Symptomatic salivary gland choristoma of the pituitary gland



Coristoma de glándula salival sintomático de la hipófisis

Dear Editor,

Choristoma or heteropia is a congenital anomaly consisting of a heterotopic remnant of cells or microscopically normal tissues, i.e., a growth of normal tissue in an abnormal location. This heterotopic remnants can contain different types of cells or tissues in different tissues or organs of the body. Heterotopic remnants are usually of little importance, but can be confused clinically with neoplasms.

Pituitary choristoma is rare. Heterotopic remnants in the pituitary gland have been reported in both anterior and posterior pituitary.¹ Foci of ganglionic cells have been found in the neurohypophysis.² On the other hand, focal squamous epithelia in the anterior pituitary is a common finding but it is rather metaplastic from parenchymal cells than ectopic tissue.³ Lastly, small foci of ectopic salivary gland tissue have been demonstrated in the posterior lobe of pituitary glands.⁴

Intrasellar symptomatic salivary gland is very rare although it could be considered in the differential diagnosis of intrasellar masses.⁵ We report a new case of symptomatic pituitary salivary gland choristoma and discuss the

most relevant aspects of this pathology in relation to the prevalence, clinical diagnosis and therapeutic outcomes.

A 71-year-old man underwent surgery for a sellar-suprasellar lesion after consulting for severe headache for 7 days and binocular diplopia of several hours of evolution. Visual campimetry was consistent with chronic bilateral glaucoma and less likely with incongruous right homonymous hemianopia. Bitemporal hemianopia was ruled out. The fundus was normal. Preoperative hormonal evaluation showed the presence of hypopituitarism (gonadotropins, GH, TSH and ACTH deficiency). PRL was normal (5.8 ng/ml). Pituitary MRI showed a large expansive mass (26 mm × 28 mm × 17 mm) in sellar region suggestive of macroadenoma with extension mainly to the right cavernous sinus and to the left suprasellar region with significant compression of the optic tract and hypothalamic structures (Fig. 1A and B). The postoperative period was favorable with an improvement in headache and previous diplopia. No cerebrospinal fluid fistula or diabetes insipidus was developed. The patient was discharged on replacement hormonal treatment with hydrocortisone, levothyroxine and testosterone. The histopathological study was compatible with sellar choristoma of salivary gland (Fig. 1B-D).

Salivary gland ectopy has been documented in multiple organs and body tissues. The intrasellar location of the salivary glands generally occurs asymptomatic, having been reported in up to 3.4% in autopsy studies.⁴ In exceptional cases, these ectopic embryonic remnants can present symptomatically. To date, fewer than 15 cases have been described.⁵

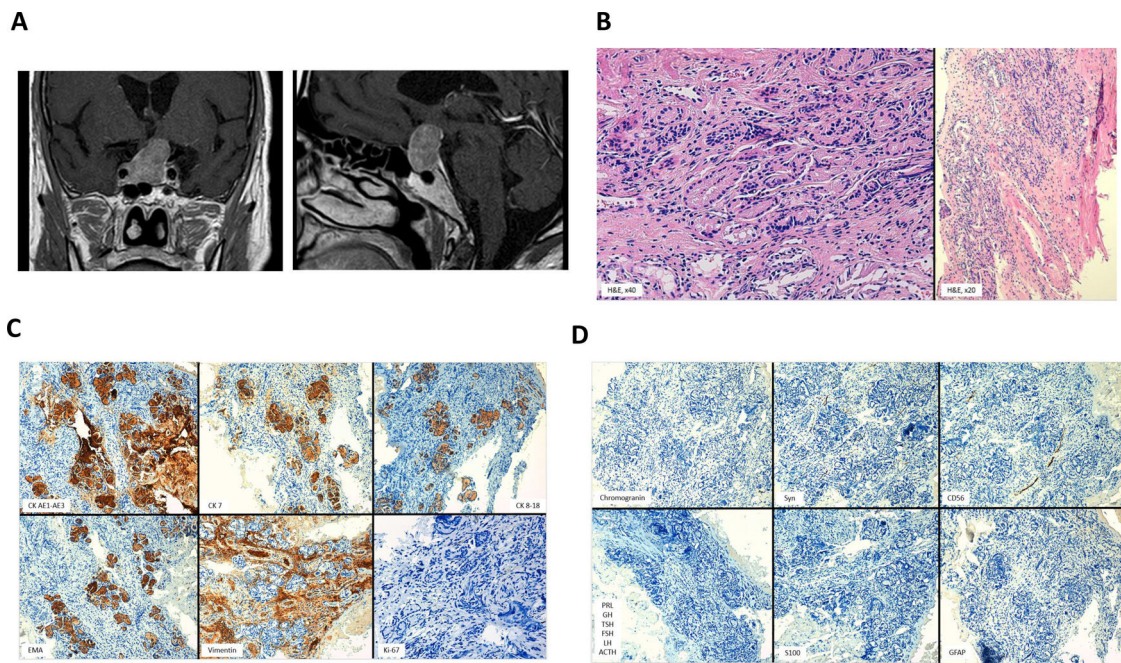

Figure 1 (A) Preoperative MRI showing a large expansive mass in the sellar region suggestive of macroadenoma with extension mainly to the right cavernous sinus and to the left suprasellar region with significant compression of the optic tract and hypothalamic structures on coronal (left) and sagittal (right) contrast-enhanced T1-weighted images. Pathological study: (B) Acinar-patterned seromucosal glands (left: H&E, 40 $\times$) embedded in a dense fibrovascular stroma (right: H&E, 20 $\times$). (C) The epithelium of the glands showed intense immunoreactivity for cytokeratin AE1–AE3, cytokeratin 7, cytokeratin 8–18 and epithelial membrane antigen (EMA) and was negative for vimentin (immunohistochemistry, 20 $\times$). The proliferative index Ki67 was less than 1% (immunohistochemistry, 40 $\times$). (D) Immunoexpression of neuroendocrine markers (chromogranin, synaptophysin and CD56) (immunohistochemistry, 20 $\times$) and of pituitary hormones (immunohistochemistry, 20 $\times$) was not observed. The stroma was negative for S100 and glial fibrillary acidic protein (GFAP) (immunohistochemistry, 20 $\times$).

Two possible explanations have been considered to explain the development of salivary gland tissue in the pituitary.⁵ On the one hand, during embryogenesis, the salivary gland developed from the primitive epithelium of the oral cavity would be transferred to the sellar region within the wall of Rathke's pouch, which migrates from the primitive oral cavity toward the base of the brain and fuses with an extension of the third ventricle to form the pituitary gland. Another possible explanation would be the transformation of the primitive epithelium of the hypophysis into salivary gland tissue during human embryogenesis.

The clinical course of pituitary salivary ectopia is generally benign, although these remnants may show progressive growth due to active mucous secretion within the ectopic glands. In addition, there is the possibility of a neoplastic transformation leading to a salivary gland-like tumor.⁶ In our clinical case, both the neoplastic transformation and the progressive accumulation of mucous secretion could explain the clinical presentation.

Most of the reported clinical cases of symptomatic salivary glandular tissue in the pituitary gland correspond to embryonic remnants of salivary tissue, some of them originated in the thickness of a Rathke cleft cyst; however, salivary gland adenomas and carcinomas have also been described, the latter associated with metastasis. Symptomatic pituitary salivary ectopia is more common in women (female–male ratio: 2.3) with a peak incidence in the second and third decade of life (mean age 28 years). The most

common form of clinical presentation is headache (65%), followed by visual field alterations (bitemporal hemianopia) (35%) and symptoms of hormonal deficiency (hypogonadism) (20%). The most frequently hormonal alteration is hyperprolactinemia (30%) and the typical image on pituitary MRI is that of a pituitary macroadenoma with suprasellar extension. In the clinical course, diabetes insipidus is present in about 30% of patients.^{5–18} The treatment used is transsphenoidal surgery with no associated mortality to date. The imaging study is not enough to establish the diagnosis since it is indistinguishable from pituitary adenoma. The diagnosis of salivary gland ectopy can only be made with the histopathological study after transsphenoidal surgery, which seems to be an adequate therapy in most of the cases reported to date.

Informed consent

Informed consent was obtained from the patient for the publication of this article.

Funding

No funding.

Conflict of interest

None declared.

Bibliografía

1. Saeger W. Ectopia of the pituitary. *Pathologie*. 2018;39:373–8.
2. Horvath E, Kovacs K, Tran A, Scheithauer BW. Ganglion cells in the posterior pituitary: result of ectopia or transdifferentiation? *Acta Neuropathol*. 2000;100:106–10.
3. Carmichael HT. Squamous epithelial rests in the hypophysis cerebri. *Arch Neurol Psychiatry*. 1931;26:966–75.
4. Schochet SS Jr, McCormick WF, Halmi NS. Salivary gland rests in the human pituitary. Light and electron microscopical study. *Arch Pathol*. 1974;98:193–200.
5. Liu Z, Zhang Y, Feng R, Tian Z, Rao Y, Lu Y, et al. Intracellular symptomatic salivary gland: case series and literature review. *Pituitary*. 2019;22:640–6.
6. Takahashi S, Mikami S, Akiyama T, Kawase T. Intracellular salivary gland-like pleomorphic adenoma: case report. *Neurosurgery*. 2011;68:E562–5.
7. Kato T, Aida T, Abe H, Miyamachi K, Hida K, Taneda M, et al. Ectopic salivary gland within the pituitary gland. Case report. *Neurol Med Chir (Tokyo)*. 1988;28:930–3.
8. Dickhoff P, Wallace CJ, MacRae ME, Campbell WN. Adenoid cystic carcinoma: an unusual sellar mass. *Can Assoc Radiol J*. 1993;44:393–5.
9. Tatter SB, Edgar MA, Klibanski A, Swearingen B. Symptomatic salivary-rest cyst of the sella turcica. *Acta Neurochir (Wien)*. 1995;135:150–3.
10. Hampton TA, Scheithauer BW, Rojiani AM, Kovacs K, Horvath E, Vogt P. Salivary gland-like tumors of the sellar region. *Am J Surg Pathol*. 1997;21:424–34.
11. Chimelli L, Gadelha MR, Une K, Carlos S, Pereira PJ, Santos JL, et al. Intra-sellar salivary gland-like pleomorphic adenoma arising within the wall of a Rathke's cleft cyst. *Pituitary*. 2000;3:257–61.
12. Kim TH, Park TJ, Kim HJ, Chung Y, Lee K, Lee TH, et al. A case report of symptomatic salivary gland rest within the pituitary gland. *J Korean Endocr Soc*. 2007;22:436–9.
13. Chen CH, Hsu SS, Lai PH, Lo YS. Intracellular symptomatic salivary gland rest. *J Chin Med Assoc*. 2007;70:215–7.
14. Hwang JH. Pituitary symptomatic salivary gland rest cyst: case report. *Brain Tumor Res Treat*. 2013;1:54–6.
15. Ranucci V, Coli A, Marrucci E, Paolo MP, Della Pepa G, Anile C, et al. Ectopic salivary gland tissue in a Rathke's cleft cyst. *Int J Clin Exp Pathol*. 2013;6:1437–40.
16. Stefanits H, Matula C, Frischer JM, Furtner J, Hainfellner JA, Woehrer A. Innervated ectopic salivary gland associated with Rathke's cleft cyst clinically mimicking pituitary adenoma. *Clin Neuropathol*. 2013;32:171–5.
17. Tanaka Y, Kubo A, Ayabe J, Watanabe M, Maeda M, Tsuura Y, et al. Intracellular symptomatic salivary gland rest with inflammations. *World Neurosurg*. 2015;84:189e13–8.
18. Sakata K, Ono T, Koga M, Kikuchi J, Komaki S, Akiba J, et al. Primary pituitary adenoid cystic carcinoma: a rare salivary gland-like tumor in the sella. *Head Neck Pathol*. 2021, <http://dx.doi.org/10.1007/s12105-020-01256-7>.

Pedro Iglesias^{a,*}, Cecilia Fernández-Mateos^b, Eva Tejerina^c

^a *Department of Endocrinology, Hospital Universitario Puerta de Hierro, Majadahonda, Madrid, Spain*

^b *Department of Neurosurgery, Hospital Universitario Puerta de Hierro, Majadahonda, Madrid, Spain*

^c *Department of Pathology, Hospital Universitario Puerta de Hierro, Majadahonda, Madrid, Spain*

* Corresponding author.

E-mail address: piglo65@gmail.com (P. Iglesias).

<https://doi.org/10.1016/j.endinu.2021.07.007>
2530-0164/ © 2021 SEEN y SED. Published by Elsevier España, S.L.U. All rights reserved.