Revista Colombiana de REUMATOLOGÍA

www.elsevier.es/rcreuma



Letter to the Editor

Persistent neck pain? Consider acute calcific tendonitis of the longus colli

¿Dolor de cuello persistente? Considere la tendinitis calcificada aguda del longus colli

A 44-year-old man presented with a 7-day history of persistent significant neck pain, dysphagia and difficulty with swallowing. The patient reported having moved heavy stuff prior to the beginning of the symptoms. Throughout the last week he sought relief through painkillers, kinesitherapy and acupuncture, none of which yielded any help. Physical examination revealed no obvious swelling neither pus or fever. The patient did not show any findings of paraesthesia nor loss of strength in the arms. Neck flexion was slightly painless but extension and rotation to both sides was very limited. The patient did not have a history of musculoskeletal pain in other locations; therefore, any other potential site of soft tissue or intra-articular calcifications has not been investigated. Cervical CT revealed a soft tissue calcification anterior to C1–C2 vertebrae on the left side. Given the localization of the calcification and the patients symptoms a tentative diagnosis of acute calcific tendonitis of the longus colli (ACTLC) was made.

ACTLC is a very rare cause of severe neck pain and dysphagia and may be easily mistaken for other common causes of neck pain such as retropharyngeal abscess or a neurological disorder.¹ It is characterized by the deposition of calcium hydroxyapatite crystals within the tendons of the longus colli muscle.² The typical presentation of a patient is with symptoms unrelated to the degree of calcification seen on CT. This discordant presentation should raise the clinical suspicion for ACTLC to avoid unnecessary medical or even surgical intervention. The recognition of this condition seems to be increasing lately within various disciplines^{3–6} and we hope

that this paper will further contribute to the familiarity of this rare entity among physicians dealing with neck pain.

The first known cases of acute calcific longus colli tendonitis dates back to the 60s. Hartley⁷ claimed a relationship between the presence of prevertebral calcifications on conventional radiography and acute neck pain, odynophagia, and limited cervical ROM and Fahlgren et al.⁸ described an association between these calcifications and the superior tendon of the longus colli muscle. The confirmation of such an association, however, would only come many years later, in 1994, by Ring et al. who demonstrated the presence of hydroxyapatite crystal deposition in this particular disorder.⁹ Following this achievement, the literature has observed a growing tendency in the published reports over ACTLC with over 100 papers to date, with the majority appearing in radiology and neuro-radiology journals. Of note, only around 10 of these papers have been published in rheumatology journals. Almost all of these papers reported neck pain and limitation of range of motion as the primary complaints of patients. Importantly, more than 1 of every 10 patients received useless antibiotherapy, demonstrating the importance of including ACTLC as a differential in neck pain. In almost 90% of cases NSAIDs provided comfort in symptoms within an average of 2 weeks. The disease is, indeed, accepted to be a self-limiting condition with a treatment duration of an average of 2 weeks. In our specific case, the diagnosis was made using a CT scan and the patient was prescribed NSAID treatment for 10 days, after which he reported complete resolution of symptoms (Fig. 1).

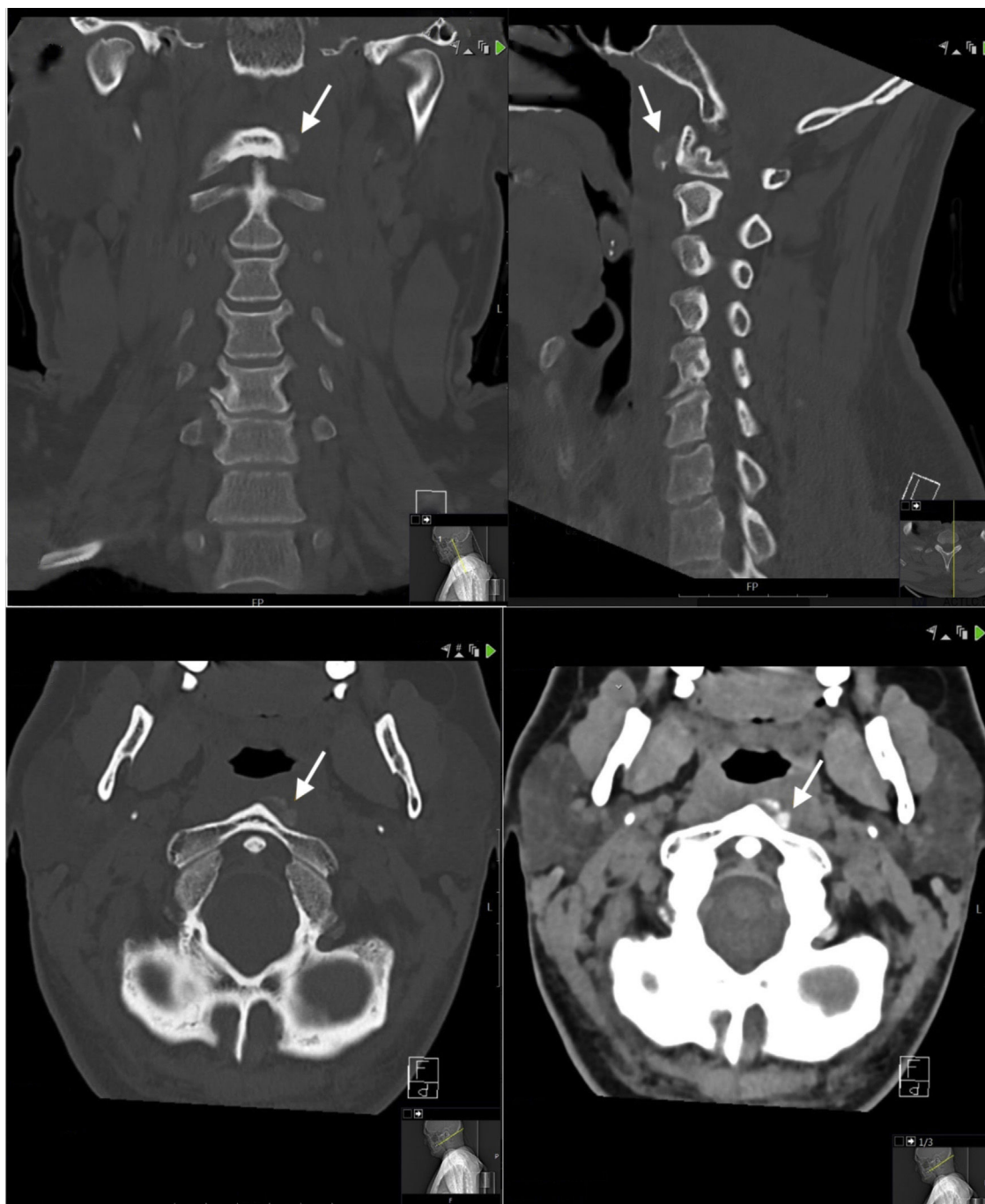

Fig. 1 – Axial, coronal and sagittal bone window and axial soft tissue reconstructions of a computed tomography scan showing an amorphous prevertebral calcification (arrows) anterior to the left side of the C1-C2 vertebrae probably located in the superior tendon of the longus colli muscle.

Conflict of interest

The author declares no conflict of interest.

REFERENCES

1. Offiah CE, Hall E. Acute calcific tendinitis of the longus colli muscle: spectrum of CT appearances and anatomical correlation. *Br J Radiol.* 2009;82:e117-21, <http://dx.doi.org/10.1259/bjr/19797697>.
2. Kaplan MJ, Eavey RD. Calcific tendinitis of the longus colli muscle. *Ann Otol Rhinol Laryngol.* 1984;93:215-9, <http://dx.doi.org/10.1177/000348948409300305>.
3. Kang T, Park SY, Lee SH, Park JH. Acute calcific tendinitis of the longus colli. *Pain Med.* 2020;21:1706-8, <http://dx.doi.org/10.1093/pm/pnaa055>.
4. Alamoudi U, Al-Sayed AA, AlSallumi Y, Rigby MH, Taylor SM, Hart RD, et al. Acute calcific tendinitis of the longus colli muscle masquerading as a retropharyngeal abscess: a case

- report and review of the literature. *Int J Surg Case Rep.* 2017;41:343–6, <http://dx.doi.org/10.1016/j.ijscr.2017.10.063>.
5. Uchiyama D, Nakamura K, Yoshida S, Shimizu K. Calcific tendinitis of the longus colli. *Intern Med.* 2016;55:553, <http://dx.doi.org/10.2169/internalmedicine.55.5846>.
6. Naik PP, Savary N, Kuruvilla L, Nayakar G, Raghul T. Longus colli tendinitis: the lost twin of retropharyngeal abscess. *Indian J Otolaryngol Head Neck Surg.* 2019;71 Suppl. 1:771–5, <http://dx.doi.org/10.1007/s12070-018-1541-y>.
7. Hartley J. Acute cervical pain associated with retropharyngeal calcium deposit: a case report. *J Bone Joint Surg Am.* 1964;46:17534.
8. Fahlgren H, Lofstedt S. Peritendinitis calcarea in the upper cervical region. *Nord Med.* 1963;70:1252. Swedish.
9. Ring D, Vaccaro AR, Scuderi G, Pathria MN, Garfin SR. Acute calcific retropharyngeal tendinitis: clinical presentation and pathological characterization. *J Bone Joint Surg Am.* 1994;76:1636–42, <http://dx.doi.org/10.2106/00004623-199411000-00006>.
- Mesut Mutluoglu*, Ilse Crevits
Department of Radiology, AZ Delta Campus Rumbeke, Roeselare, Belgium
- * Corresponding author.
E-mail address: mesut.mutluoglu@azdelta.be (M. Mutluoglu).
0121-8123/
© 2021 Asociación Colombiana de Reumatología. Published by Elsevier España, S.L.U. All rights reserved.
<https://doi.org/10.1016/j.rcreu.2021.06.002>