

Case report

Janus kinase inhibitor as a therapeutic option in alopecia areata. Case report

Lina María Saldarriaga Rivera^{a,*}, Christian David Marín Giraldo^{b,c},
Fabián Andrés Hernández Velasco^{b,d}

^a Departamento de Medicina Interna, Facultad de Ciencias de la Salud, Universidad Tecnológica de Pereira, Pereira, Colombia

^b Faculty of Medicine, Universidad Tecnológica de Pereira, Pereira, Colombia

^c Hospital Universitario San Jorge, Pereira, Colombia

^d League Against Cancer, Risaralda Sectional, Pereira, Colombia

ARTICLE INFO

Article history:

Received 28 September 2020

Accepted 7 May 2021

Available online 18 May 2023

Keywords:

Alopecia areata

Tofacitinib

Janus kinase

Palabras clave:

Alopecia areata

Tofacitinib

Janus kinasa

ABSTRACT

Alopecia areata (AA) is an autoimmune disease that generates non-scar loss of hair with varying degrees of involvement, including total loss of hair follicles. Despite being a benign entity, it has a great impact on the emotional and psychosocial life of patients. A wide variety of topical and oral treatments are currently available. We present the case of a 24-year-old patient with severe recurrent alopecia areata without response to multiple previous treatments, in which a secondary cause was ruled out and the histological diagnosis was confirmed with biopsy. Treatment with tofacitinib, a JAK inhibitor, was started, showing an excellent clinical response after one month of treatment.

© 2021 Asociación Colombiana de Reumatología. Published by Elsevier España, S.L.U. All rights reserved.

Inhibidor janus kinasa como opción terapéutica en alopecia areata. Reporte de caso

RESUMEN

La alopecia areata (AA) es una enfermedad autoinmune que genera pérdida no cicatrizal de cabello con diferentes grados de afectación, incluyendo la pérdida total de tallos pilosos. A pesar de ser una entidad benigna, tiene un gran impacto en el ámbito emocional y psicosocial de los pacientes. En la actualidad, se dispone de una amplia variedad de tratamientos tanto tópicos como orales. Se presenta el caso de una paciente de 24 años, con alopecia areata recurrente severa, sin respuesta a múltiples tratamientos previamente prescritos, en quien

* Corresponding author.

E-mail address: vasculitisreumato@gmail.com (L.M. Saldarriaga Rivera).

se descartó una causa secundaria y se confirmó diagnóstico histológico con biopsia. Se inició tratamiento con tofacitinib, un inhibidor de la JAK, con una excelente respuesta clínica al mes de iniciado el tratamiento.

© 2021 Asociación Colombiana de Reumatología. Publicado por Elsevier España, S.L.U. Todos los derechos reservados.

Introduction

Alopecia areata (AA) is an autoimmune disease that generates a non-scarring loss of hair, which can range from affecting circumscribed areas of hair (patchy alopecia), the total loss of the scalp (alopecia totalis), up to the total loss of terminal hair shafts (alopecia universalis). It affects 1–2% of the world population, with equal predilection for men or women.¹ It is considered to have a multifactorial etiology and it has been reported its association with multiple inflammatory-mediated entities, such as lichen planus, systemic sclerosis, vitiligo, atopic dermatitis, allergic rhinitis, ulcerative colitis, Hashimoto's thyroiditis and systemic lupus erythematosus, among others,^{2–4} and with psychiatric disorders, mainly mood disorders and anxiety.⁵

Although it is considered a benign entity, it can have a high emotional impact and in the psychosocial sphere.⁶ Treatment depends on the extent of the disease; currently there are multiple pharmacological aids such as topical, oral or intralesional corticosteroids, topical minoxidil and, in more severe cases, topical immunotherapy or Janus kinase (JAK) inhibitors such as tofacitinib, ruxolitinib and baricitinib.⁷ The case of a patient with severe AA treated with tofacitinib, who showed a notable improvement in the first month of treatment is presented.

Case presentation

A 24-year-old female patient who presents to the rheumatology consultation with a clinical picture of four years of poorly defined alopecic areas that extend throughout the scalp, recurrent, managed with multiple treatments that include minoxidil lotion 5%, clobetasol lotion 0.05%, oral corticosteroids at variable doses between 5 and 20 mg/day, intralesional corticosteroids for two years, finasteride 1 mg/day and three sessions of cryotherapy, without improvement and with rapid progression until compromising the entire scalp (Fig. 1a and b). The underlying skin was smooth, with no changes in color or consistency and no scars; there was no involvement of the eyebrows or the hair shafts of the rest of the body. On the review by systems, the patient reported episodes of conjunctival injection with epiphora, polyarthralgias without synovitis, muscle weakness, paresthesia in the hands and feet, and conciliation insomnia; she denied oral ulcers, Raynaud's phenomenon, gastrointestinal or urinary symptoms, or skin lesions.

There was no family history of AA or rheumatic diseases. During the physical examination of the consultation, poorly defined alopecic areas that extended throughout the scalp were observed, no nail involvement, muscle weakness, ocular or otorhinolaryngological involvement, neurological deficit, or

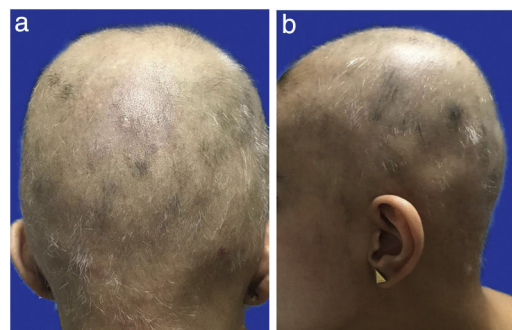

Figure 1 – a) Alopecia areata at the beginning of treatment. Posterior. b) Alopecia areata at the beginning of treatment. Profile.

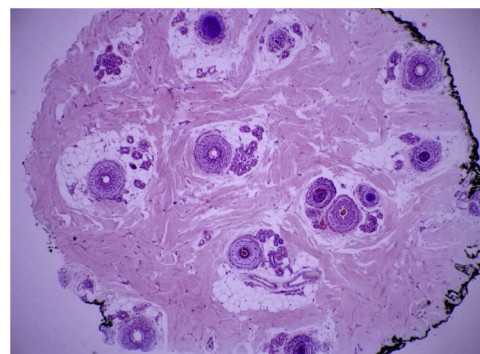

Figure 2 – Panoramic: decrease in the count of terminal follicles. Lymphoid inflammatory infiltrates around the lower segment of the hair follicles. 4x.

other findings were documented. The laboratory tests, which included complete blood count, transaminases, blood glucose, urinalysis, C-reactive protein (CRP), vitamin B12, ferrokinetic profile, creatine kinase (CPK), thyroid-stimulating hormone (TSH), serology for hepatitis B, C, HIV, VDRL, extractable nuclear antibodies (ENA), antiphospholipid antibodies, chest and long bones X-ray, skull tomography and scalp fungal culture were normal, while positive antinuclear antibodies (ANA) in 1:160 with a speckle pattern were documented.

AA of primary origin was suspected, a scalp biopsy was taken by dermatology, finding a decrease in the count of terminal follicles, with lymphoid inflammatory infiltrates around the lower segment of the hair follicles (Figs. 2 and 3), which confirms the diagnosis. Due to the severity of the compromise and the failed previous treatments, tofacitinib was prescribed at a dose of 11 mg per day (presentation of extended release), and a notable improvement was observed after one month of treatment, with repopulation of 80% of the scalp

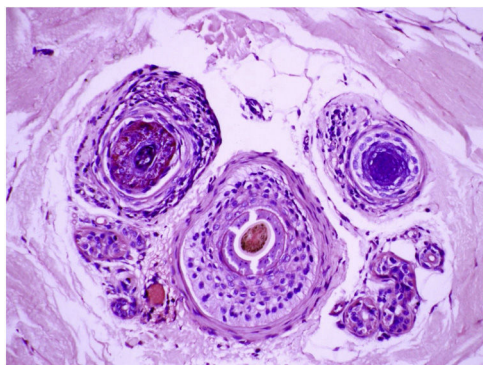

Figure 3 – Higher magnification: peribulbar lymphoid infiltrates in two hair follicles.10x.

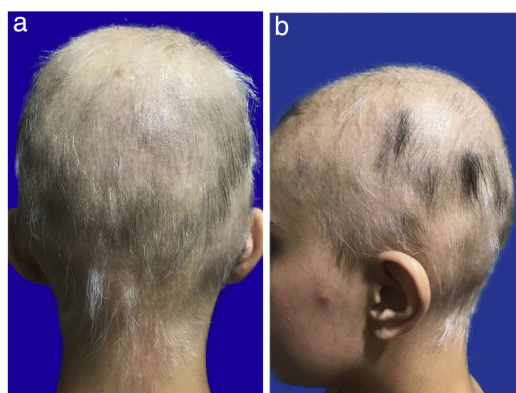

Figure 4 – a) Alopecia areata after one month of treatment. Posterior. b) Alopecia areata after one month of treatment. Profile.

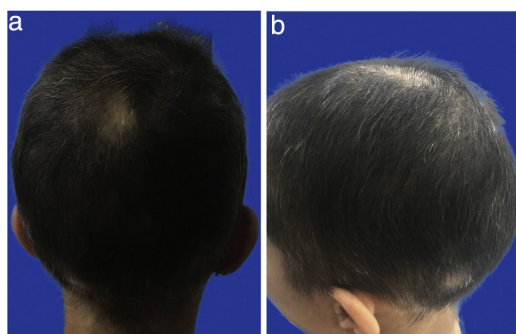

Figure 5 – a) Alopecia areata after two months of treatment. Posterior. b) Alopecia areata after two months of treatment. Profile.

with healthy terminal hair shafts and of normal thickness (Figs. 4-6 Figs. 4-6). After six months of treatment, taking the current medication, the patient persisted without alopecic areas.

Discussion

AA is an entity that, despite not having a wide prevalence and having a benign course, its importance lies in the associated high emotional and social burden in the patients who present



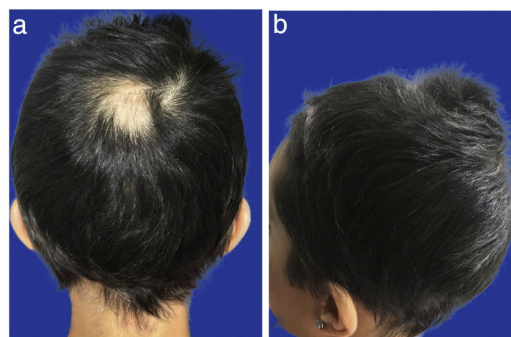

Figure 6 – a) Alopecia areata after three months of treatment. Posterior. b) Alopecia areata after three months of treatment. Profile.

it.^{6,8} In the majority of the cases its origin is primary, although it has also been documented as a clinical manifestation of other pathological entities mediated by inflammation and endocrine disorders²⁻⁴; therefore, for therapeutic purposes, in its presence, and only if the anamnesis or the physical examination suggest it, a possible underlying secondary cause should be studied. In our patient, despite the fact that there were some symptoms reported in the review by systems, it was not possible to document a secondary cause, there were not findings on the physical examination that suggested it, and the extension studies were normal. The only finding was an elevation of ANA, which has been reported in the literature to be elevated in this population, even at titers such as those of our patient, a phenomenon that has been observed especially in women.^{4,9,10}

There are multiple therapeutic options for this entity, several of them used by the patient, without any improvement. Among the current treatments there are topical corticosteroids, especially of high potency; oral at high doses; and intralesional, preferable for those patients with limited patchy alopecia or with involvement of less than 50% of the scalp. For those patients with a greater extension compromised, topical immunotherapy with agents such as dinitrobenzene (DNCB), squaric acid dibutylester (SADBE) or diphenylcyclopropenone (DPCP) is preferred, which have shown good effectiveness in patients with extensive patchy alopecia, although such benefits are less in patients with alopecia totalis.^{7,11}

Thanks to a better understanding of the pathophysiology of this entity, as well as the discovery of the important role played by the activation of cytotoxic T lymphocytes - CD8+, which are necessary and sufficient to trigger the disease through inflammatory pathways that involve a response to interferon gamma and signaling through JAK,¹² JAK inhibitors have been studied, among them tofacitinib, ruxolitinib and baricitinib, used especially in patients with severe alopecia.¹³ The efficacy of these drugs has been reported in different cases and studies to date, with the most recent meta-analysis with a systemic review that included 30 studies and 289 cases of patients treated with JAK inhibitors, in whom a 72.4% of response was observed and 45.7% of the patients had a response greater than 50%, as well as an average of 2.2 months of treatment to obtain this response. In the patients with alopecia totalis o universalis¹⁴ a longer duration was required, a data which is consistent with

the case of our patient, who presented a response greater than 80% in the first month of treatment.

Regarding tofacitinib, the first successful case of treatment in a patient with psoriasis was reported in 2014.¹⁵ In a study of 66 patients treated with 5 mg of tofacitinib, an improvement of more than 50% was observed in 32% of them.¹⁶ In another study of 90 patients with varying degrees of involvement, 77% had a response to treatment with tofacitinib, and of them, 58% had a response greater than 50%.¹⁷ In 2018, in an open study of 12 patients with moderate and severe alopecia, tofacitinib 5 mg was administered and the dose was increased up to 10 mg in those who did not respond; a response was observed in 11 patients, eight of them with a response higher than 50%.¹⁸ In our case, this would be the first report in Colombia on the use of tofacitinib in a patient with AA.

Conclusion

AA and its variants are a pathology with a high impact on the quality of life of the patients and resistance and relapses can occur sometimes despite the use of multiple treatments. Today there is important evidence on the use of JAK inhibitors in this entity, especially in cases that are difficult to control. Our case is the first reported in the literature on the successful use of tofacitinib in a patient with AA in Colombia.

Ethical considerations

Informed consent was requested and the research complies with the current bioethical regulations.

Funding

None.

Conflict of interest

None.

Acknowledgments

Thanks to Dr. Julia Inés Mesa Villegas, MD, specialist in Dermatology and Dermatopathology, for performing and interpreting the histological images.

REFERENCES

- Pratt CH, King LE Jr, Messenger AG, Christiano AM, Sundberg JP. Alopecia areata. *Nat Rev Dis Primers*. 2017;3:17011, <http://dx.doi.org/10.1038/nrdp.2017.11>.
- Thompson D, Robinson T, Lennard-Jones J. Alopecia areata, vitiligo, scleroderma and ulcerative colitis. *Proc R Soc Med*. 1974;67:1010-2.
- Thomas EA, Kadyan R. Alopecia areata and autoimmunity: a clinical study. *Indian J Dermatol*. 2008;53:70-4, <http://dx.doi.org/10.4103/0019-5154.41650>.
- Huang KP, Mullangi S, Guo Y, Qureshi AA. Autoimmune, atopic, and mental health comorbid conditions associated with alopecia areata in the United States. Alopecia areata and associated comorbid conditions. *JAMA Dermatol*. 2013;149:789-94, <http://dx.doi.org/10.1001/jamadermatol.2013.3049>.
- Ghanizadeh A, Ayoubzadehshirazi A. A review of psychiatric disorders comorbidities in patients with alopecia areata. *Int J Trichology*. 2014;6:2-4, <http://dx.doi.org/10.4103/0974-7753.136746>.
- Liu LY, King BA, Craiglow BG. Health-related quality of life (HRQoL) among patients with alopecia areata (AA): a systematic review. *J Am Acad Dermatol*. 2016;75:806-12.e3, <http://dx.doi.org/10.1016/j.jaad.2016.04.035>.
- Strazzulla LC, Wang EHC, Avila L, Lo Sicco K, Brinster N, Christiano AM, et al. Alopecia areata: an appraisal of new treatment approaches and overview of current therapies. *J Am Acad Dermatol*. 2018;78:15-24, <http://dx.doi.org/10.1016/j.jaad.2017.04.1142>.
- Rencz F, Gulácsi L, Péntek M, Wikonkál N, Baji P, Brodsky V. Alopecia areata and health-related quality of life: a systematic review and meta-analysis. *Br J Dermatol*. 2016;175:561-71, <http://dx.doi.org/10.1111/bjd.14497>.
- Okamoto M, Ogawa Y, Watanabe A, Sugiura K, Shimomura Y, Aoki N, et al. Autoantibodies to DFS70/LEDGF are increased in alopecia areata patients. *J Autoimmun*. 2004;23:257-66, <http://dx.doi.org/10.1016/j.jaut.2004.07.004>.
- Choi WJ, Kim JE, Kang H. Frequency of antinuclear antibody positivity in patients with pattern hair loss. *Ann Dermatol*. 2015;27:210-2, <http://dx.doi.org/10.5021/ad.2015.27.2.210>.
- Messenger A, McKillop J, Farrant P, McDonagh A, Sladden M. British Association of Dermatologists' guidelines for the management of alopecia areata 2012. *Br J Dermatol*. 2012;166:916-26, <http://dx.doi.org/10.1111/j.1365-2133.2012.10955.x>.
- Xing L, Dai Z, Jabbari A, Cerise JE, Higgins CA, Gong W, et al. Alopecia areata is driven by cytotoxic T lymphocytes and is reversed by JAK inhibition. *Nat Med*. 2014;20:1043-9, <http://dx.doi.org/10.1038/nm.3645>.
- Damsky W, King BA. JAK inhibitors in dermatology: the promise of a new drug class. *J Am Acad Dermatol*. 2017;76:736-44, <http://dx.doi.org/10.1016/j.jaad.2016.12.005>.
- Phan K, Sebaratnam DF. JAK inhibitors for alopecia areata: a systematic review and meta-analysis. *J Eur Acad Dermatol Venereol*. 2019;33:850-6, <http://dx.doi.org/10.1111/jdv.15489>.
- Craiglow BG, King BA. Killing two birds with one stone: oral tofacitinib reverses alopecia universalis in a patient with plaque psoriasis. *J Invest Dermatol*. 2014;134:2988-90, <http://dx.doi.org/10.1038/jid.2014.260>.
- Crispin MK, Ko JM, Craiglow BG, Li S, Shankar G, Urban JR, et al. Safety and efficacy of the JAK inhibitor tofacitinib citrate in patients with alopecia areata. *JCI Insight*. 2016;1:e89776, <http://dx.doi.org/10.1172/jci.insight.89776>.
- Liu LY, Craiglow BG, Dai F, King BA. Tofacitinib for the treatment of severe alopecia areata and variants: a study of 90 patients. *J Am Acad Dermatol*. 2017;76:22-8, <http://dx.doi.org/10.1016/j.jaad.2016.09.007>.
- Jabbari A, Sansaricq F, Cerise J, Chen J, Bitterman A, Ulerio G, et al. An open-label pilot study to evaluate the efficacy of tofacitinib in moderate to severe patch-type alopecia areata, totalis, and universalis. *J Invest Dermatol*. 2018;138:1539-45, <http://dx.doi.org/10.1016/j.jid.2018.01.032>.