

UPDATE IN RADIOLOGY

Traumatic injury of the petrous part of the temporal bone: Keys for reporting a complex diagnosis[☆]



M. Varo Alonso^{*}, C. Utrilla Contreras, Á. Díez Tascón, P.S. García Raya, M. Martí de Gracia

Departamento de Radiología, Hospital Universitario La Paz, Madrid, Spain

Received 6 October 2018; accepted 26 December 2018

Available online 16 February 2019

KEYWORDS

Temporal bone injuries;
Facial nerve trauma;
Ear ossicles injuries;
Inner ear injuries;
Hearing loss;
Basilar skull fracture;
Emergency department;
Carotid artery trauma;
Diagnostic imaging

Abstract Fractures of the petrous part of the temporal bone are a common lesion of the base of the skull; most of these fractures result from high-energy trauma. In patients with multiple trauma, these injuries can be detected on CT scans of the head and neck, where the direct and indirect signs are usually sufficient to establish the diagnosis. It is important to these fractures because the temporal bone has critical structures and the complexity of this region increases the risk of error unless special care is taken. This article reviews the key anatomical points, the systematisation of the imaging findings, and the classifications used for temporal bone fracture. We emphasise the usefulness of identifying and describing the findings in relation to important structures in this region, of looking for unseen fractures suspected through indirect signs, and of identifying anatomical structures that can simulate fractures. We point out that the classical classifications of these fractures are less useful, although they continue to be used for treatment decisions.

© 2019 SERAM. Published by Elsevier España, S.L.U. All rights reserved.

PALABRAS CLAVE

Hueso temporal/lesiones;
Traumatismos del nervio facial;
Osículos del oído/lesiones;

Patología traumática de peñascos, un diagnóstico complejo. Claves para el informe

Resumen La fractura de peñascos constituye una lesión común de la base del cráneo, y la mayoría son el resultado de traumatismos de alta energía. Su reconocimiento en politraumatizados puede realizarse en las tomografías computarizadas de cráneo y cervicales. Los hallazgos directos e indirectos suelen ser suficientes para establecer el diagnóstico. Su identificación es importante debido a que el hueso temporal contiene estructuras críticas, y es posible error debido a la complejidad de esta región, y su insuficiente vigilancia. Este trabajo revisa los

[☆] Please cite this article as: Varo Alonso M, Utrilla Contreras C, Díez Tascón Á, García Raya PS, Martí de Gracia M. Patología traumática de peñascos, un diagnóstico complejo. Claves para el informe. Radiología. 2019;61:204–214.

^{*} Corresponding author.

E-mail address: manuelvaro91@gmail.com (M. Varo Alonso).

Oído
interno/lesiones;
Pérdida auditiva;
Fractura craneal
basilar;
Servicios médicos de
urgencia;
Traumatismos de las
arterias carótidas;
Diagnóstico por
imagen

puntos clave anatómicos, la sistematización de los hallazgos radiológicos y las clasificaciones usadas en fracturas de hueso temporal. Cobra relevancia la identificación y descripción de los hallazgos relativos a estructuras importantes de esta región, la búsqueda de fracturas no visibles sospechadas por signos indirectos, y la identificación de estructuras anatómicas que pueden simular fracturas. Pierden valor las clasificaciones clásicas, aunque siguen condicionando el manejo terapéutico.

© 2019 SERAM. Publicado por Elsevier España, S.L.U. Todos los derechos reservados.

Introduction

Fracture of the petrous portion of the temporal bone is a common base of skull fracture and usually the result of high-energy trauma. In patients with multiple trauma, these injuries can be detected on computed tomography (CT) scans of the head and neck, where the direct and indirect signs are usually sufficient to establish the diagnosis. Except in specific situations, performing other specific imaging tests is not usually necessary. It is important to identify these fractures because the temporal bone contains critical structures and the complexity of this region increases the risk of error unless special care is taken in the radiological examination.

Our aim was to review the key anatomical points and the systematisation of radiological findings, and verify the validity of the different classifications used in temporal bone fractures. We carried out a systematic search in scientific article search engines, taking publications from the last eight years into account, and a non-systematic consultation of classic articles and chapters of well-known books.

Anatomy

Components of the temporal bone

The vestibulocochlear organ is embedded in the temporal bone, which has complex anatomy. The temporal bone is

formed of five portions: the *squama*, which forms the lateral wall of the middle cranial fossa; the *mastoid*, which is the aerated posterolateral portion, and most frequently affected by trauma; the *petrous*, which is the medial triangular portion that houses the inner ear, the internal auditory canal (IAC) and the petrous apex; the *tympanic*, which forms the U-shaped bony external auditory canal (EAC); and the *styloid* (Fig. 1).¹⁻⁵

Components of the ear

The ear is in turn divided into the three parts, the outer ear, middle ear and inner ear.

The *outer ear* (OE) is composed of the pinna and the EAC.⁵ The wall of the lateral third of the EAC is formed by fibrocartilage, and that of the medial two thirds by the tympanic portion of the temporal bone. The medial limit of the EAC is the tympanic membrane, which is inserted into the *scutum* (bony spur in the superior/medial portion of the bony EAC) and the tympanic ring. Its anterior limit is the posterior wall of the glenoid fossa.¹⁻³

The *middle ear* (ME) is composed of the tympanic cavity (in the petrous portion of the temporal bone) and the mastoid antrum. In turn, the tympanic cavity is formed by the epitympanum, the mesotympanum and the hypotympanum (Fig. 2).¹⁻³

The lower limit of the epitympanum is an imaginary line from the *scutum* to the tympanic portion of the seventh

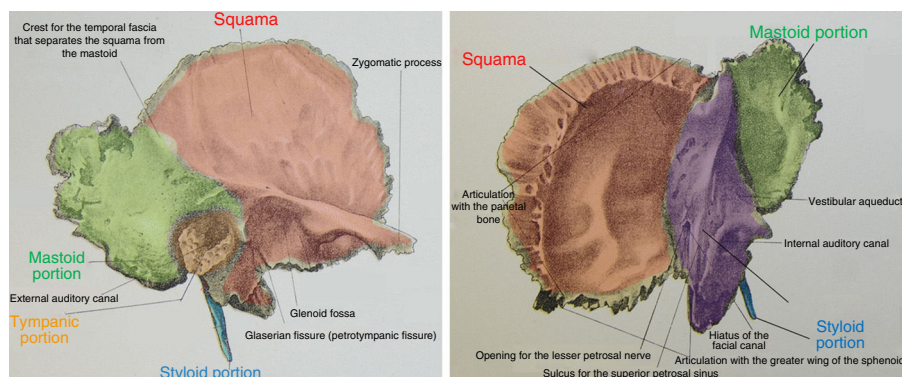

Figure 1 Illustration of the temporal bone, lateral (A) and superior (B) views.

Taken from Cathcart CW and Caird FM. Temporal bone. In: Johnston's Students' Atlas of Bones and Ligaments. Edinburgh: Johnston; 1885. Available at: <https://flic.kr/p/hu3kCn>, modified, <https://creativecommons.org/licenses/by-sa/2.0/>.

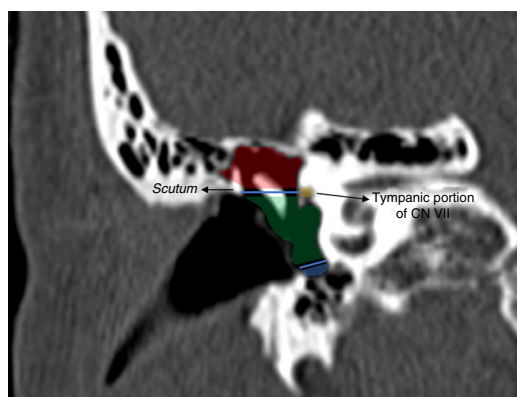

Figure 2 Coronal computed tomography of petrous portion in which the division of the tympanic cavity is represented: the epitympanum (red), whose inferior limit is formed by an imaginary line drawn from the *scutum* to the tympanic portion of CN VII; the mesotympanum (green); and the floor, the hypotympanum (blue).

cranial nerve (CN VII), and its roof is the *tegmen tympani*. The epitympanum has the following important structures:

- The *tegmen tympani*, which forms the bony roof of the ME and separates it from the dura mater in the middle cranial fossa.
- The head of the malleus, and the body and short branch of the incus, with the incudomalleolar joint which, in the absence of pathology, has a similar shape to an ice-cream cone.³⁻⁶
- The *aditus ad antrum*, which communicates the tympanic cavity with the mastoid antrum.
- Prussak's space, a lateral epitympanic recess, relevant in cases of cholesteatomas as it is often involved.

The mesotympanum is below the epitympanum and above the hypotympanum and also has important structures. On its posterior wall are the pyramidal eminence, from whose vertex the stapedius muscle arises; the sinus tympani, the most hidden recess in the middle ear; and the mastoid segment of the facial nerve. In its medial wall are the oval window, which connects to the base of the stapes, the round window, and the tympanic segment of the facial nerve.¹⁻³

The hypotympanum forms the floor of the tympanic cavity and does not contain any structures of interest.

The chain of ossicles is located in the tympanic cavity and is formed by the malleus, the incus and the stapes. The handle of the malleus is attached to the tympanic membrane. The head of the malleus articulates with the short apophysis of the incus, lateral to the malleus, in the epitympanum (shaped like an ice-cream cone). Lastly, the incus' lenticular process articulates with the head of the stapes, and the footplate of the stapes, with the oval window.^{3,5} The incus is the heaviest of the three bones and has less ligamentous support, which makes it the most vulnerable in the chain in the event of trauma.^{3-5,7}

The *inner ear* is located in the petrous portion of the temporal bone and contains the labyrinth, which in turn has two parts, the bony labyrinth or otic capsule, and the membranous labyrinth.

The bony labyrinth is divided into the vestibule, the cochlea and the three semicircular canals: the superior, which forms the arcuate eminence on the roof of the petrous bone; the lateral, caudal to which runs the tympanic portion of CN VII^{1,2}; and the posterior.

The IAC is a canal on the medial side of the petrous bone that contains CN VII and CN VIII, and its lateral portion shares a border with the labyrinth.⁵

The facial nerve (CN VII)

In traumatic injury to the petrous portion, it is essential to understand the anatomy of the path of the facial nerve. It has six segments: the cisternal, from the pons to the IAC; the intracanalicular, along the IAC; the labyrinthine, from the entrance to the aqueduct of Fallopius or facial canal to the geniculate ganglion; tympanic, from the geniculate ganglion to the pyramidal eminence of the facial; the mastoid, from the pyramidal eminence to the stylomastoid foramen; and the extracranial/parotid foramina.^{1,3}

The segments that cross the petrous portion are the labyrinthine, the tympanic and the mastoid (Fig. 3), and the easiest way to locate the facial nerve in the temporal bone is to look for the stylomastoid foramen between the styloid and the mastoid and follow it cephalically. The labyrinthine and tympanic segments are practically in the same axial plane.

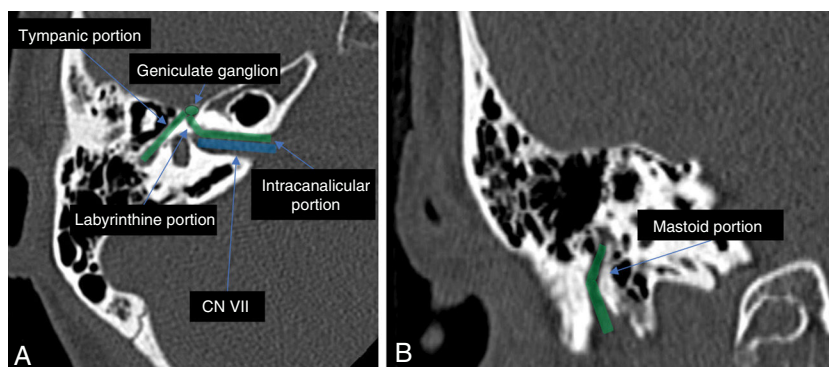

Figure 3 Representation in axial (A) and coronal (B) computed tomography of the path of the facial nerve (green) through the temporal bone. The vestibulocochlear nerve or CN VIII is represented in blue, on its way through the IAC.

Table 1 Radiological findings according to symptoms.

Symptom	Associated imaging findings
Conductive hearing loss	Tympanic membrane perforation Usually temporary Haemotympanum
Sensorineural hearing loss	Ossicular injury (suspect if air-bone gap of more than 30 dB, over 6 weeks) Otic capsule injury IAC lesion
Vertigo	Brainstem or nerve root injury Pneumolabyrinth, intralabyrinthine haemorrhage Otic capsule injury IAC lesion
Perilymphatic fistula (vertigo + conductive + sensorineural hearing loss ± otorrhoea, onset 24–72 h after the injury)	Brainstem or nerve root injury Pneumolabyrinth, intralabyrinthine haemorrhage Fracture/dislocation of the base of the stapes/oval window/round window
Otorrhoea/rhinorrhoea	Involvement of the round window Fluid in ME with no apparent explanation Pneumolabyrinth CSF leakage due to fracture of the <i>tegmen</i> ± tympanic injury Fracture/dislocation of the base of the stapes/oval window
Facial nerve signs and symptoms	Involvement of the round window Facial canal involvement due to fracture, bone spicule or haemorrhage

CSF: cerebrospinal fluid; IAC: internal auditory canal; ME: middle ear.

Translated and adapted from Kennedy TA et al.¹⁴

Traumatic injury

Temporal bone injuries can be caused by a number of mechanisms of action, such as penetrating (shots, branches, etc.), bruising (traffic accidents, etc.) or barotrauma.

The most common fractures of the base of the skull,⁸ present in 14–22% of all cases of skull fractures, are temporal bone or laterobasal fractures resulting from high-energy blunt-force trauma, and are most often caused by road traffic accidents (45–47%), falls (31–33%) and assault (11%).^{3,8–12} According to the 2016 Schub series, the most common cause now would be falls, with the change being explained by improvements in road safety.¹³

The clinical manifestations can be very diverse and may be masked by the critical condition and low level of consciousness of many patients on arrival at hospital. The manifestations are listed in Table 1 along with possible associated imaging findings. These findings will be discussed later.

Technical considerations

In most cases, as the fractures are caused by high-energy trauma, the temporal bone *is studied by CT as part of the serious or potentially serious trauma protocol*, which includes thin slices (<1 mm) of the cervical spine, and sometimes skull, in which the petrous portion can be included in the case of suspected fracture, and this is usually sufficient for diagnosis.^{3,14} Multiplanar reconstructions are important,

and it is not necessary to perform specific CT of the temporal bone.^{3,13,15}

However, there are specific situations in which it is necessary to perform a CT angiography or high resolution CT of the petrous portion, whether as an emergency or planned^{3,10,13,14}:

- Suspected carotid canal injury.
- High clinical suspicion of fracture, not seen in initial images.

There are also situations where magnetic resonance imaging is necessary^{4,9,16}:

- Some cases of paralysis of CN VII with normal CT.
- Persistent sensorineural hearing loss without abnormalities on CT.
- Suspected intra-labyrinthine bleeding (important finding due to the legal repercussions in identifying this, rather than due to possible changes in associated therapeutic approach).
- Suspected meningocele or associated encephalocele.

Classifications

They should provide *indications* on the mechanisms of production, the extension, severity and prognosis, but in practice no classification meets all these requirements.^{3,9}

Table 2 Findings associated with the traditional classification. After several reassessments of the classification, these findings were found not to be so related.

	Longitudinal	Cross-sectional
Frequency	70%	20%
Perforation	Common	Rare
Otorrhagia	Common	Rare
Haemotympanum	Rare	Common
CSF otorrhoea	Common	Rare
Hearing loss	Conductive	Sensorineural
Facial paralysis	Temporary (10–20%)	Permanent (50%)
Vertigo	Rare and mild (positional)	Common and serious

Apart from the traditional classification, new classifications have recently emerged, such as otic capsule violating/sparing, petrous portion violating/sparing^{3,7,10} and involvement of the four components of the temporal bone.¹⁷

Traditional classification

The traditional classification is still *the most used by clinicians*.⁹ It divides fractures into longitudinal (the most common^{3,5,9,13,14}), transverse and oblique or mixed.

Longitudinal fractures are parallel to the long axis of the petrous bone^{3,14} and, depending on their location with respect to the *labyrinthine structures* (or the EAC⁴), may be either anterior or posterior.^{5,7,9}

Transverse fractures are perpendicular to the long axis of the petrous bone^{3,14} and, depending on their location with respect to the *arcuate eminence*, may be either lateral or medial.^{4,5,7,9}

The oblique or mixed category is because many fractures include both components and so cannot be classified as strictly longitudinal or transverse.

The traditional classification has good correlation with the production mechanisms and certain clinical signs (Table 2), but is *poor for predicting complications and prognosis* and is not therefore representative of the fractures seen in daily clinical practice.^{3,4,9,10} This is because it was developed from experiments in the first half of the 20th century on cadaveric skulls hit with blunt objects.^{3,4,14,18} It is also considered arbitrary, as it only takes into account the axial plane of the fracture and not the other planes of the space for assessment.^{3,14}

New classifications

The new classifications, described below, seem to show better correlation with the development of serious sequelae.^{3,14}

In the classification according to violation/sparing of the otic capsule or bony labyrinth there are two situations³:

- Fractures involving the otic capsule, which represent 2–7% of fractures and are associated with a higher rate of complications such as sensorineural hearing loss, leakage of cerebrospinal fluid (CSF), vascular injury and facial nerve paralysis.^{11,14}
- Fractures sparing the otic capsule, which represent 93–98% of fractures and are more commonly

associated with intracranial lesions (epidural haematomas, subarachnoid haemorrhage, etc.).

In the classification according to violation/sparing of the petrous bone, there are³:

- Fractures involving the petrous bone, i.e. the otic capsule and the petrous apex have greater correlation with sensorineural hearing loss, facial nerve paralysis and CSF leakage.
- Fractures sparing the petrous bone but involving the OE, the ME, and/or the mastoid: due to their greater tendency to extend to the ME, they are more prone to causing conductive hearing loss.¹⁰

Classification of fractures *according to involvement of the four components of the temporal bone* divides it into four portions (squama, tympanic, mastoid and petrous), and classifies the fractures according to whether they involve one, two, three or more of the components. Unlike the other new classifications, no good correlation has been shown with the development of clinical symptoms and sequelae.¹⁷

In conclusion, the new classifications seem to provide better guidance in terms of predicting the clinical prognosis and choosing the most appropriate therapeutic approach, with the *otic capsule-violating/sparing* classification being the most relevant for these purposes.^{3–5,9,10} Despite this, not all authors agree with the new classifications,⁹ and it is still important to include the direction of the traditional classification in the report, as it provides the otorhinolaryngology specialist with a conceptual idea of the fracture pattern.^{3,14}

More important than classifying the fractures are identification and description of the findings and possible complications, and multiplanar reconstructions are very useful for that purpose. Including that information increases the clinical relevance of our report, helping improve the management and prediction of the patient's prognosis.^{3,10,14}

Structures to be reviewed

Because of the different possible repercussions, there are a series of elements which have to be studied in cases of injury of the temporal bone, and these are explained below.

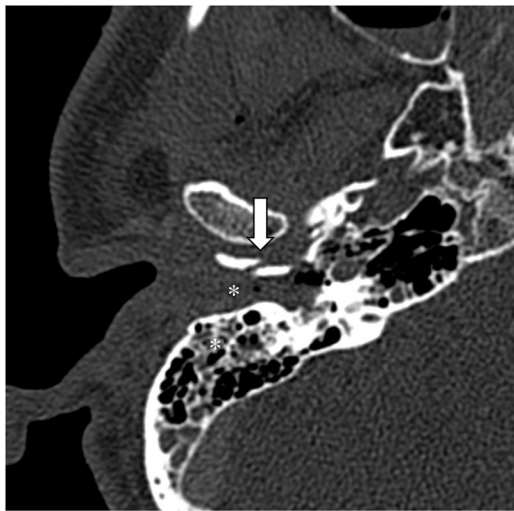

Figure 4 Axial computed tomography (CT) with fracture of the anterior wall of the external auditory canal (arrow) and presence of soft tissue attenuation content in the duct and in the mastoid cells (*).

External auditory canal

It is important to detect fractures in this area (Fig. 4), as if they are not detected and treated, they can lead to stenosis of the EAC; a situation which can be prevented by temporary tamponade.³ Patient follow-up is also important, in order to assess potentially treatable long-term complications.¹⁹

The relationship of the anterior wall of the EAC with the glenoid fossa explains the different fracture mechanisms; by impaction of the mandibular condyle at the posterior portion of the temporomandibular joint or direct extension of the fracture to the EAC.^{3,19}

It is important to assess the axial and coronal slices of the EAC along its entire length, as well as its relationship with the temporomandibular joint.³

Ossicular chain

The continuity of the ossicular chain can best be assessed from axial slices.^{3,4} Dislocation of the ossicles is more common than fracture^{3,4,6,9} and the incus is the element of the chain most frequently affected in both types of injury, because it is the largest and heaviest ossicle and, as mentioned previously, it has less ligamentous support.

The most common causes of conductive hearing loss after traumatic injury of the temporal bone are haemotympanum and rupture of the tympanic membrane. Persistence of the hearing loss for more than six weeks after healing of the tympanic membrane and/or resorption of the haemotympanum is suspicious of ossicular injury.^{3,4,6,10,14,15}

The different types of dislocation include the following^{3,6,9,14}:

- **Separation of the incudomalleolar joint.** The incus usually becomes displaced from the malleus, which is more fixed, and the joint loses its ice-cream cone shape (Fig. 5A and B). It is easy to visualise in axial slices, although coronal slices are useful in cases of slight lateral displacement of the incus, which can lead to the *broken heart sign*.

- **Separation of the incudostapedial joint.** The lentiform process of the incus becomes separated from the head of the stapes, and it is difficult to visualise at the acute post-traumatic stage due to haemotympanum (Fig. 5C). It shows up well in axial slices.
- **Incus dislocation.** Involves simultaneous separation of the incus from the malleus and the stapes (Fig. 5D). The incus may remain in the epitympanum, prolapse to the lower part of the tympanic cavity or the EAC, or even disappear. This needs to be assessed in axial and coronal slices in order to identify the exact position of the incus with respect to the other two ossicles.
- **Dislocation of the malleoincudal complex.** Block displacement with sparing of the incudomalleolar joint outward, inward or downward, which may also involve displacement of the incudostapedial joint.
- **Stapediovestibular dislocation.** This is very rare due to the strong ligament attachment between the stapes and the oval window. The dislocation may be internal (the stapes displaced towards the vestibule) or external (the base of the stapes displaced towards the tympanic cavity), and it is a possible cause of perilymphatic fistula.

Of these injuries, the most common are *dislocations of the incudostapedial joint* and the *incudomalleolar joint*.^{3,5,6,8,10,14,20}

The most common fractures of the ossicular chain are of the long branch of the incus, which show up well in axial and coronal slices, and of the branches of the stapes, especially the posterior branch. In the malleus, the most common fracture is of the neck, and this is studied in axial and coronal slices, oblique to the long axis of the malleus.³

The carotid canal

The line of the fracture involves the carotid canal (Fig. 6), which increases the risk of damage to the internal carotid artery. This needs to be assessed in the axial, coronal and sagittal planes.³ Approximately 24% of skull base fractures involve the carotid canal, 11% of which have associated vascular complications. CT angiography is therefore indicated if skull base fracture is identified or suspected.^{3,9,14}

There are different types of vascular injury associated with these fractures depending on which layers of the vessel wall are affected, including: dissection; pseudoaneurysm formation; complete vascular occlusion; vascular section; or the formation of a carotid-cavernous fistula.^{3,4,10,14}

Venous drainage

The fracture line affects venous sinuses and/or jugular foramen, which increases the risk of vascular injury in the form of transections or thrombosis.³ If identified or simply suspected, venous CT angiography or venous MR angiography is indicated.¹⁴

According to some authors, the identification of fracture lines that affect the jugular foramen is very rarely accompanied by venous complications.⁹

Facial nerve

Facial nerve injury occurs in 5–10% of temporal bone fractures, and the portion most commonly affected is the geniculate ganglion^{3,4,7,8,14,21,22} (Fig. 7). The facial nerve

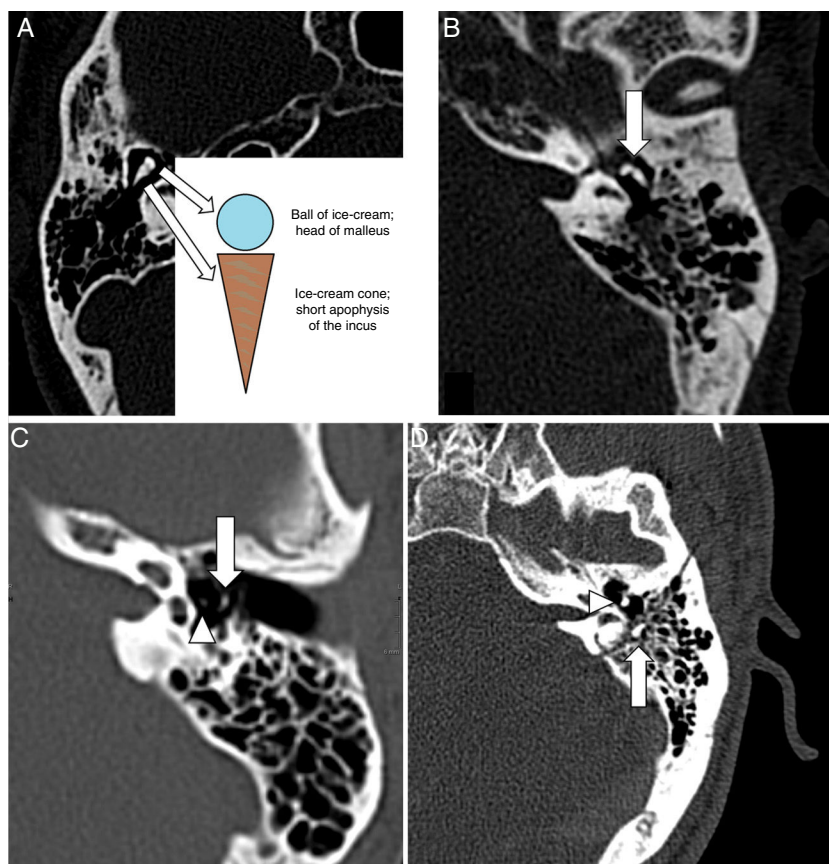

Figure 5 (A) Axial CT showing the incudomalleolar joint with the shape of an ice-cream cone. (B) The loss of this typical shape suggests incudomalleolar separation (arrow). (C) Delayed oblique axial CT after a road traffic accident, which shows incudostapedial separation. Lenticular apophysis of the incus (arrow). Head of the stapes (arrowhead). (D) Axial CT with dislocation of the incus from both the malleus (arrowhead) and the stapes (arrow), lodged in the *aditus ad antrum*/mastoids.

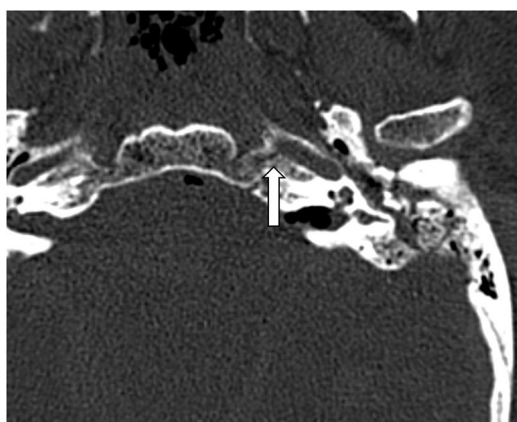

Figure 6 Axial CT with complex fracture of the left petrous portion, showing a fracture line involving the carotid canal.

canal has to be examined along its entire length in the axial plane, using oblique sagittal reconstructions to assess the integrity and continuity of the tympanic and mastoid segments in a single image.³

Immediate post-traumatic onset of symptoms usually indicates a serious injury to the facial nerve, by transection or compression by a bone fragment, and may indicate the

need for urgent surgical exploration. In contrast, delayed symptom onset, i.e. 1–16 days after the injury, usually occurs due to oedema, swelling or intra- or peri-neural haematoma, and can be managed with observation and corticosteroids, considering surgical exploration if there is a clear bone fragment invading the facial canal.^{3–5,10,14}

Otic capsule

Involvement of the cochlea due to fracture or contusion can cause sensorineural hearing loss. The otic capsule is examined with axial slices, and planes parallel to the long and short axis of the petrous portion of the temporal bone, to assess the integrity of the cochlea in its short and long axis respectively.^{3,14}

Fracture or contusion of the vestibule or semicircular canals causes vertigo (Fig. 8). The vestibule is examined with axial and oblique coronal slices, to identify its relationship with the cochlea and the semicircular canals. The semicircular canals are assessed individually in coronal, axial and sagittal orthogonal planes.³ Despite that, we need to bear in mind that the most common form of imbalance after a head injury is benign paroxysmal positional vertigo, which is usually self-limiting in 6–12 months.^{3,14}

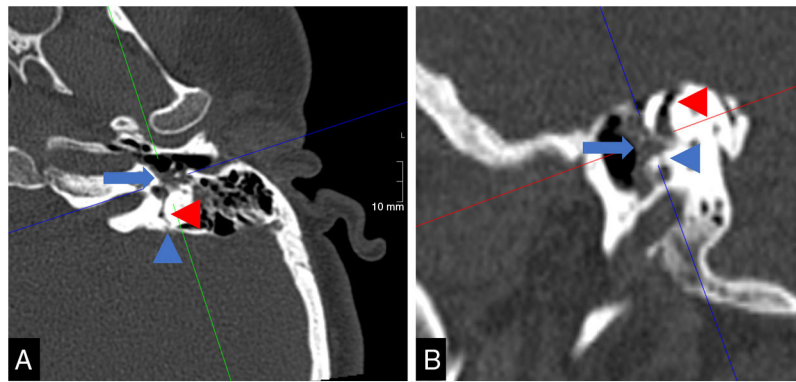

Figure 7 Axial CT (A) and oblique sagittal CT (B) with complex fracture (blue arrowhead) of the petrous portion involving the otic capsule (red arrowhead) and the tympanic portion of the facial nerve – geniculate ganglion (blue arrow).



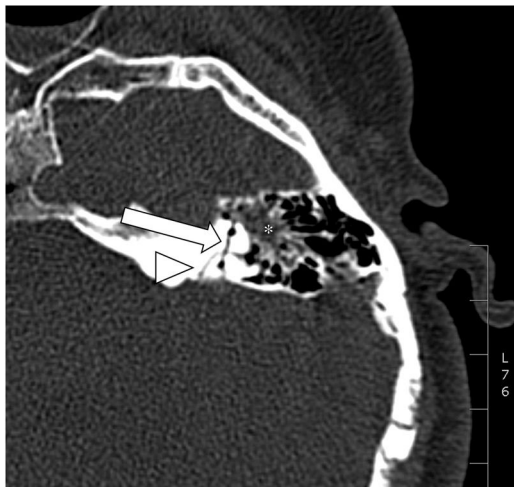

Figure 8 Axial CT with fracture involving the otic capsule; in this case, the superior semicircular canal (arrow). The image shows how the fracture line crosses the petromastoid canal (arrowhead), an important “pitfall” to take into account. Occupation of mastoid cells (*).

However, labyrinthitis ossificans can be a serious after effect of otic capsule-violating fractures, leading to fibrosis and ossification of the labyrinthine structures.^{9,10}

Tegmen tympani/mastoideum

Traumatic perforation in the roof of the eardrum and the mastoid cells can be accompanied by CSF leaks, as well as meningoceles, encephaloceles and/or meningitis. It should be assessed with coronal slices, and it is important to describe the location and size of the fracture, as well as the presence and orientation of displaced fragments and the existence of encephalocele.^{4,9,10,14,16}

Indirect imaging signs without visualisation of fracture lines

Indirect radiological signs are independent imaging findings that may be present in a specific diagnostic context and can

be useful clues in terms of suggesting the diagnosis, even though it is not plain to see²³:

- Mastoid cell occupation of ME (Fig. 9A) and/or the EAC (Fig. 4).^{3,4,14}
- Pneumocephalus adjacent to the temporal bone (Fig. 9A).^{3,14} According to some studies, pneumocephalus is associated with a greater likelihood of a complex fracture.²³
- Air in the glenoid fossa (Fig. 9B).^{3,14}
- Air-fluid level in the sphenoid sinus (Fig. 9C).³
- Extra-axial collection of blood.³
- Brain injury.³
- Pneumolabyrinth (Fig. 9D). This is an indirect sign of perilymphatic fistula, even virtually pathognomonic according to some articles,^{4,9,24,25} which can occur as a result of stapediovestibular dislocation or extension of the fracture to the otic capsule.¹⁴ It is often transitory.^{24,26}

Table 3 shows a suggested order of investigation for suspected temporal bone injury.

“Pitfalls” and pseudo-fractures

Anatomical structures or variants that can be confused with fracture lines, and which have to be recognised to avoid mistaken diagnoses. The most important are listed below^{4,5,8,27}:

- *Extrinsic suture lines of the temporal bone.* These are between the temporal bone and the rest of the skull, and they differ from fractures in that they follow a non-linear course and have sclerotic borders (Fig. 10A).
- *Intrinsic fissures of the temporal bone.* These are in between the components of the temporal bone:
 - Tympanosquamous suture: ventral to the EAC, it continues in the petrotympanic and petrosquamous fissures (Fig. 10B).
 - Petrotympanic (or glaserian) fissure: provides the exit for the chorda tympani from the ME to the infratemporal fossa and also allows the passage of the anterior tympanic artery.
 - Petrosquamous fissure: continuous with Koerner’s *septum*. It is best seen in coronal slices as a small defect



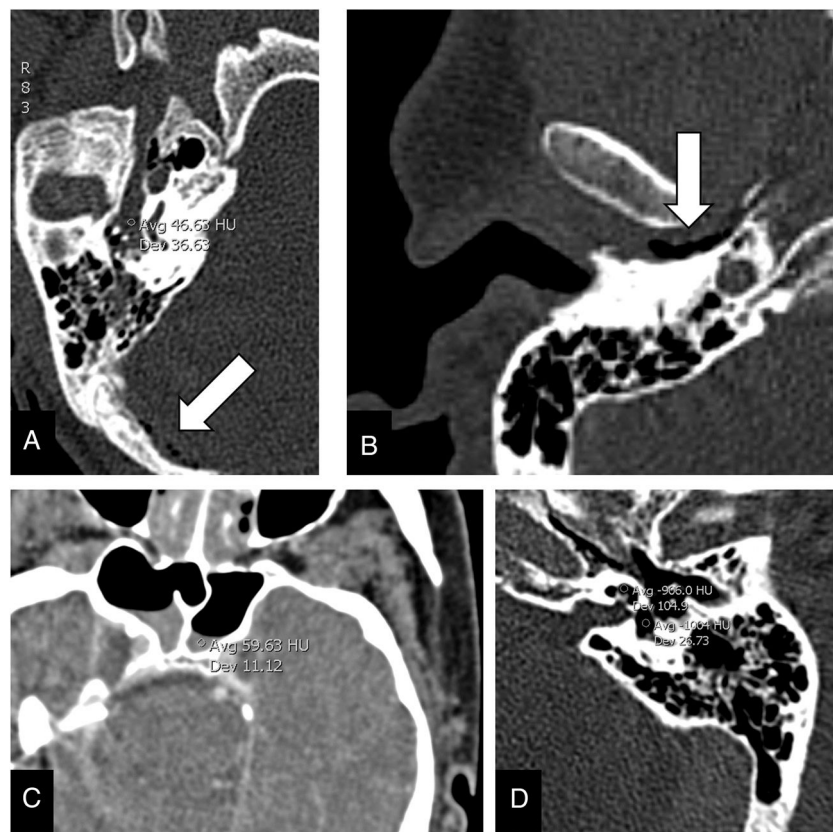

Figure 9 Indirect signs of fracture. (A) Axial computed tomography (CT) with evidence of high attenuation content in the middle ear and mastoid cells. Pneumocephalus bubbles can also be seen (arrow). (B) Axial CT showing air in the glenoid fossa (arrow). (C) Axial CT showing blood-air level (haemosinus) in the sphenoid sinus. (D) Axial CT showing pneumolabyrinth (ROI in cochlea and vestibule: -906 HU and -1004 HU, respectively) without clear evidence of fracture lines.

Table 3 Search systematics.

Order to be followed in the examination in the event of suspected trauma to the temporal bone:

1. Indirect signs of fracture: opacification of pneumatised structures, air-fluid level in the sphenoid sinus, pneumocephalus/labyrinth, air in the glenoid fossa, extra-axial collection, brain injury
2. Location and direction of the fracture: affected bone portions (tympanic, mastoid, squama, petrous and/or styloid), longitudinal (anterior/posterior), transverse (medial/lateral) or oblique
3. Otic capsule involvement: cochlea, vestibule, semicircular canals, vestibular aqueduct
4. External auditory canal involvement
5. Ossicular chain involvement
6. Facial nerve involvement
7. Vascular involvement: carotid canal and venous drainage (sinuses and jugular foramen)
8. Involvement of the *tegmen tympani* and *mastoideum*

Translated and adapted from Kennedy TA et al.¹⁴

in the *tegmen tympani*, but in axial it is seen as a crack orientated anteromedially from the glenoid fossa.

- Tympanomastoid fissure: posterior to the EAC. Inconstant, Arnold's nerve, branch of the vagus nerve runs through it.
- Petromastoid canal, connecting the mastoid antrum to the cranial cavity, which runs an anterior convex route between the arms of the superior semicircular canal, and has an approximate diameter of 0.5 mm. This can

be a route for the spread of mastoid infections towards intracranial components (Fig. 8).

- Hiatus of the facial canal (Fig. 10C). Its path is in the anterior surface of the petrous bone communicating with the geniculate ganglion, and the greater (superficial) petrosal nerve runs through it.
- Foramen singulare (Fig. 10D). Its trajectory goes from the IAC (from the vestibular nerve) to the posterior semicircular canal, and the posterior ampullary nerve (singular nerve) runs through it.

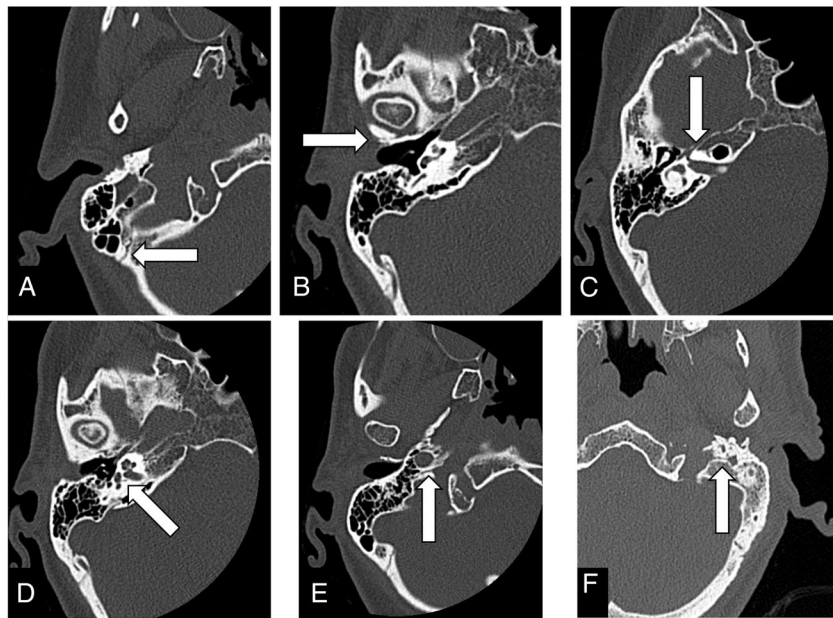

Figure 10 Some “pitfalls” and pseudo-fractures, indicated by arrows. (A) Extrinsic suture (occipitotemporal). (B) Intrinsic suture (tympanosquamous). (C) Hiatus of the facial canal. (D) Foramen singulare. (E) Inferior tympanic canaliculus. (F) Mastoid canaliculus.

- Vestibular aqueduct. Contains the endolymphatic duct. Increases in size at its distal end, becoming the endolymphatic sac.
- Cochlear aqueduct. It connects the perilymph in the basal turn of the cochlea (close to the round window) to the subarachnoid space.
- Inferior tympanic canaliculus (Fig. 10E). Situated between the carotid canal and the jugular foramen. Jacobson’s nerve runs through it (from CN IX in the pars nervosa of the jugular foramen) to the ME, along with the inferior tympanic artery.
- Mastoid canaliculus (Fig. 10F). Connects the pars vascularis of the jugular foramen and the mastoid portion of the facial canal, a few millimetres above the stylomastoid foramen. Arnold’s nerve runs through the mastoid canaliculus.

Conclusion

Knowledge of the different classification systems for petrous portion fractures provides us with information about the characteristics of the fractures. The general trend among clinicians is to prefer the use of the new classifications because they are better at predicting the prognosis, while continuing to use the traditional nomenclature in our reports. Nonetheless, greater importance is given to identification and description of the findings and their possible complications.

The system of investigation we suggest begins with indirect signs, to then be guided towards and focus on the injuries with prognostic impact. There are radiological signs whose significance may be uncertain nowadays, such as pneumolabyrinth. However, examination of such signs in successive studies may be beneficial for predicting patient prognosis.

Authorship

1. Responsible for the integrity of the study: MVA.
2. Study conception: MVA and CUC.
3. Study design: MVA, CUC and ADT.
4. Data acquisition: MVA.
5. Analysis and interpretation of the data: MVA.
6. Statistical processing: N/A.
7. Literature search: MVA, CUC and PSGR.
8. Drafting of the paper: MVA.
9. Critical review of the manuscript with relevant intellectual contributions: MVA, CUC, ADT, PSGR and MMG.
10. Approval of the final version: MVA, CUC, ADT, PSGR and MMG.

Conflicts of interest

The authors declare that they have no conflicts of interest. Supplementary data

Supplementary data associated with this article can be found, in the online version, at [doi:10.1016/j.rxeng.2019.03.007](https://doi.org/10.1016/j.rxeng.2019.03.007).

References

1. Harnsberger HR. Hueso temporal. In: MacDonald AJ, Harnsberger HR, Osborn AG, Ross JS, Moore KR, Salzman KL, et al., editors. *Diagnostic and surgical imaging anatomy: brain, head & neck, spine*, vol. 1, 1.^a ed. Madrid: Marbán; 2012. p. 46–61. p. II.
2. Harnsberger HR. Temporal bone anatomy imaging issues. In: Harnsberger HR, Wiggins RH, Hudgins PA, Michel MA, Swartz J, Davidson HC, et al., editors. *Diagnostic imaging: head and neck*, vol. 2, 1.^a ed. Salt Lake City: Amirsys; 2004. p. 2–5. p. I.

3. Zayas JO, Feliciano YZ, Hadley CR, Gómez AA, Vidal JA. Temporal bone trauma and the role of multidetector CT in the emergency department. *RadioGraphics*. 2011;31:1741–55.
4. Collins JM, Krishnamoorthy AK, Kubal WS, Johnson MH, Poon CS. Multidetector CT of temporal bone fractures. *Semin Ultrasound CT MR*. 2012;33:418–31.
5. Young C. Temporal bone CT: anatomy, technique, and associated pathophysiology. *Radiol Technol*. 2015;86:535CT–55CT.
6. Meriot P, Veillon F, García JF, Nonent M, Jezequel J, Bourjat P, et al. CT appearances of ossicular injuries. *RadioGraphics*. 1997;17:1445–54.
7. Phillips GS, LoGerfo SE, Richardson ML, Anzai Y. Interactive web-based learning module on CT of the temporal bone: anatomy and pathology. *RadioGraphics*. 2012;32:E85–105.
8. Swartz JD. Temporal bone fractures. In: Harnsberger HR, Wiggins RH, Hudgins PA, Michel MA, Swartz J, Davidson HC, et al., editors. *Diagnostic imaging: head and neck*, vol. 2, 1.^a ed. Salt Lake City: Amirsys; 2004. p. 196–9. p. I.
9. Kösling S, Noll A. Temporal bone trauma. In: Lemmerling M, De Foer B, editors. *Temporal bone imaging*. 1.^a ed. Berlin, Heidelberg: Springer-Verlag; 2015. p. 97–105.
10. Juliano AF, Ginat DT, Moonis G. Imaging review of the temporal bone: Part II. Traumatic, postoperative, and noninflammatory nonneoplastic conditions. *Radiology*. 2015;276:655–72.
11. Song SW, Jun BC, Kim H. Clinical features and radiological evaluation of otic capsule sparing temporal bone fractures. *J Laryngol Otol*. 2017;131:209–14.
12. Yalçiner G, Kutluhan A, Bozdemir K, Cetin H, Tarlak B, Bilgen AS. Temporal bone fractures: evaluation of 77 patients and a management algorithm. *Ulus Travma Acil Cerrahi Derg*. 2012;18:424–8.
13. Schubl SD, Klein TR, Robitsek RJ, Trepeta S, Fretwell K, Seidman D, et al. Temporal bone fracture: evaluation in the era of modern computed tomography. *Injury*. 2016;47:1893–7.
14. Kennedy TA, Avey GD, Gentry LR. Imaging of temporal bone trauma. *Neuroimaging Clin N Am*. 2014;24:467–86.
15. Li STT, Baxter AB. Traumatic ossicular disruption. *AJR Am J Roentgenol*. 2000;174:1296.
16. Casselman JW, Beale TJ. Diseases of the temporal bone. In: Hodler J, Kubik-Huch RA, von Schulthess GK, editors. *Diseases of the brain, head and neck, spine 2016–2019*. 1.^a ed. Zürich: Springer International Publishing; 2016. p. 154–5.
17. Kang HM, Kim MG, Boo SH, Kim KH, Yeo EK, Lee SK, et al. Comparison of the clinical relevance of traditional and new classification systems of temporal bone fractures. *Eur Arch Otorhinolaryngol*. 2012;269:1893–9.
18. Dunklebarger J, Branstetter B, Lincoln A, Sippey M, Cohen M, Gaines B, et al. Pediatric temporal bone fractures: current trends and comparison of classification schemes. *Laryngoscope*. 2014;124:781–4.
19. Burchhardt DM, David J, Eckert R, Robinette NL, Carron MA, Zuliani GF. Trauma patterns, symptoms, and complications associated with external auditory canal fractures. *Laryngoscope*. 2015;125:1579–82.
20. Maillot O, Attyé A, Boutet C, Boubagra K, Perolat R, Zanolla M, et al. The relationship between post-traumatic ossicular injuries and conductive hearing loss: a 3D-CT study. *J Neuro-radiol*. 2017;44:333–8.
21. Rajati M, Pezeshki Rad M, Irani S, Khorsandi MT, Motasaddi Zarandy M. Accuracy of high-resolution computed tomography in locating facial nerve injury sites in temporal bone trauma. *Eur Arch Otorhinolaryngol*. 2014;271:2185–9.
22. Chen Y, Zhang K, Xu Y, Che Y, Guan L, Li Y. Reliability of temporal bone high-resolution CT in patients with facial paralysis in temporal bone fracture. *Am J Otolaryngol*. 2018;39:150–2.
23. Ulano AC, Vedantham S, Takhtani D. Revisiting the indirect signs of a temporal bone fracture: air, air, everywhere. *Emerg Radiol*. 2017;24:497–503.
24. Achache M, Sanjuan Puchol M, Santini L, Lafont B, Cihanek M, Lavieille JP, et al. Late pneumolabyrinth after undiagnosed post-traumatic perilymphatic fistula. Case report illustrating the importance of systematic emergency management. *Eur Ann Otorhinolaryngol Head Neck Dis*. 2013;130:283–7.
25. Prisman E, Ramsden JD, Blaser S, Papsin B. Traumatic perilymphatic fistula with pneumolabyrinth: diagnosis and management. *Laryngoscope*. 2011;121:856–9.
26. Choi HG, Lee HJ, Lee JS, Kim DH, Hong SK, Park B, et al. The rates and clinical characteristics of pneumolabyrinth in temporal bone fracture. *Otol Neurotol*. 2015;36:1048–53.
27. Kwong Y, Yu D, Shah J. Fracture mimics on temporal bone CT: a guide for the radiologist. *AJR Am J Roentgenol*. 2012;199:428–34.