

Treatment during the acute phase consists in controlling pain and administration of prednisone to accelerate the resolution of symptoms; the drug is typically dosed at 60 mg/day orally for one week and subsequently tapered. Intravenous corticosteroids or immunoglobulins may also be used in the event of symptom recurrence or very intense pain⁴.

In conclusion, vaccines against COVID-19, like other vaccines, may be associated with cases of amyotrophic neuralgia; nonetheless, the reported cases of amyotrophic neuralgia following SARS-CoV-2 infection outnumber those associated with vaccination. In order to ensure proper treatment, we must be alert to the possibility of phrenic nerve involvement in all patients presenting amyotrophic neuralgia.

Funding

This study received no funding of any kind.

References

1. Parsonage MJ, Turner JWA, Aldren Turner JW. Neuralgic amyotrophy; the shoulder-girdle syndrome. *Lancet*. 1948;1:973–8.
2. Gstoettner C, Mayer JA, Rassam S, Hruby LA, Salminger S, Sturma A, et al. Neuralgic amyotrophy: a paradigm shift in diagnosis and treatment. *J Neurol Neurosurg Psychiatry*. 2020;91:879–88.
3. van Alfen N, van Engelen BGM. The clinical spectrum of neuralgic amyotrophy in 246 cases. *Brain*. 2006;129:438–50.
4. Paul S. Neuralgic amyotrophy. An update. *Joint Bone Spine*. 2017;84:153–8.
5. Mahajan S, Zhang F, Mahajan A, Zimnowodzki S. Parsonage Turner syndrome after COVID-19 vaccination. *Muscle Nerve*. 2021, <http://dx.doi.org/10.1002/mus.27255>.
6. Siepmann T, Kitzler HH, Lueck C, Platzek I, Reichmann H, Barlinn K, et al. Neuralgic amyotrophy following infection with SARS-CoV-2. *Muscle Nerve*. 2020;62:E68–70.

7. Cacciavillani M, Salvalaggio A, Briani C. Pure sensory neuralgic amyotrophy in COVID-19 infection. *Muscle Nerve*. 2021;63:E7–8.
8. Mitry MA, Collins LK, Kazam JJ, Kaicker S, Kovanlikaya A. Parsonage-turner syndrome associated with SARS-CoV2(COVID-19) infection. *Clin Imaging*. 2021;72:8–10.
9. Ismail II, Abdelnabi EA, Al-Hashel JY, Alroughani R, Ahmed S. Neuralgic amyotrophy associated with COVID-19 infection: a case report and review of the literature. *Neurol Sci*. 2021;20:1–5.
10. van Alfen N, Doorduyn J, van Rosmalen MHJ, van Eijk JJJ, Heijdra Y, Boon AJ, et al. Phrenic neuropathy and diaphragm dysfunction in neuralgic amyotrophy. *Neurology*. 2018;91:e843–9.
11. Podnar S. Idiopathic phrenic neuropathies: a case series and review of the literature. *Muscle Nerve*. 2015;52:986–92.
12. Tsao BE, Ostrovskiy DA, Wilbourn AJ, Shields RW Jr. Phrenic neuropathy due to neuralgic amyotrophy. *Neurology*. 2006;66:1582–4.

J.A. Crespo Burillo^{a,*}, C. Lorienté Martínez^b,
C. García Arguedas^a, F.J. Mora Pueyo^a

^a Servicio de Neurología, Hospital de Barbastro, Barbastro, Spain

^b Servicio de Urgencias, Hospital de Barbastro, Barbastro, Spain

* Corresponding author.

E-mail address: [josanjose@hotmail.com](mailto:josanjoseli@hotmail.com)
(J.A. Crespo Burillo).

<https://doi.org/10.1016/j.nrleng.2021.05.002>
2173-5808/

© 2021 Sociedad Española de Neurología. Published by Elsevier España, S.L.U. This is an open access article under the CC BY-NC-ND license (<http://creativecommons.org/licenses/by-nc-nd/4.0/>).

Acute transverse myelitis following SARS-CoV-2 infection[☆]



Mielitis transversa aguda asociada a infección por SARS-CoV-2

Dear Editor:

SARS-CoV-2, the virus that causes the disease COVID-19, was first described in Wuhan in December 2019. The typical symptoms of COVID-19 are fever, dry cough, dyspnoea, and general discomfort.^{1–9} The most severe cases

involve massive release of proinflammatory cytokines that cause alveolar damage associated with respiratory insufficiency and multi-organ failure, leading to the death of the patient.² Neurological manifestations of SARS-CoV-2 infection include headache, dizziness, impaired level of consciousness, and anosmia.³ We present the case of a patient with acute transverse myelitis associated with SARS-CoV-2 infection.

The patient is a 53-year-old man with no relevant medical history who was diagnosed 2 days earlier with SARS-CoV-2 infection; he consulted due to dysaesthesia in the lower limbs and inability to walk independently. He presented no respiratory symptoms or lung involvement at any time.

Neurological examination revealed preserved motor strength, vibratory and tacto-algesic hypoaesthesia at the T9-T10 sensory level, exaggerated deep tendon reflexes in

[☆] Please cite this article as: Jauregui-Larrañaga C, Ostolaza-Ibáñez A, Martín-Bujanda M. Mielitis transversa aguda asociada a infección por SARS-CoV-2. *Neurología*. 2021;36:572–574.



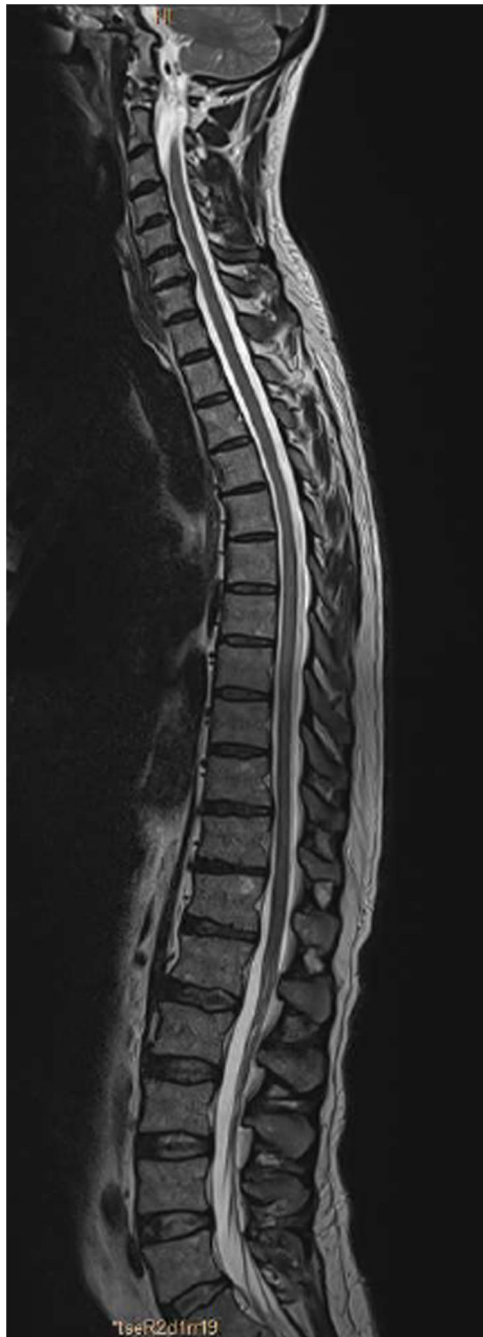

Figure 1 Sagittal T2-weighted MRI sequence of the spinal cord, showing slight hyperintensity of the T6-T11 segments, compatible with longitudinally extensive transverse myelitis.

the lower limbs, bilateral Babinski sign, ataxic gait, and urinary retention.

Head and lumbar spine CT studies revealed no abnormal findings. A blood analysis detected mildly elevated levels of acute-phase reactants. Autoimmune test results were normal. Suspecting acute transverse myelitis, we performed a CSF analysis, which revealed pleocytosis with mononuclear cells and high protein levels, with no glucose uptake. A



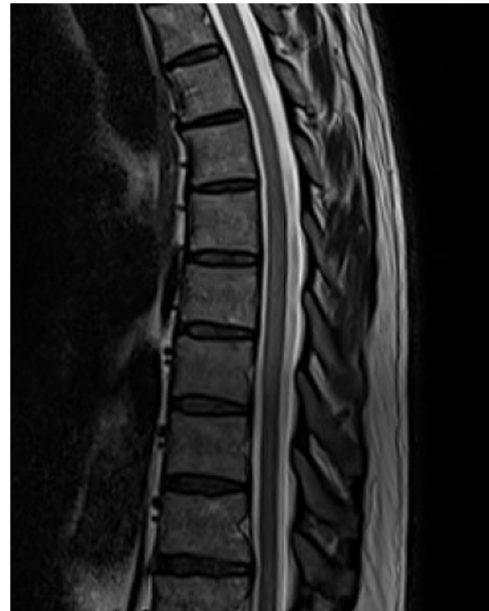

Figure 2 A close-up of the sagittal T2-weighted MRI sequence, showing hyperintensity of the T6-T11 segments.

microbiological study of the CSF sample yielded negative results.

The neurological symptoms significantly worsened during hospitalisation, with progression to severe paraparesis, and a urinary catheter had to be placed.

An MRI study (Figs. 1 and 2) revealed a slight signal alteration in the T6-T11 segments, with hyperintensity on T2-weighted sequences; the lesion did not present gadolinium uptake or mass effect. These findings are compatible with longitudinally extensive transverse myelitis of the thoracic spinal cord.

We administered a 5-day cycle of methylprednisolone dosed at 1000 mg per day, observing no improvement. Due to the ineffectiveness of the treatment, we administered intravenous immunoglobulins dosed at 0.4 g/kg/day for 5 days. Progression was satisfactory, and the patient was able to walk independently at discharge, although impaired proprioception persisted.

The neurological manifestations of SARS-CoV-2 infection described to date are diverse, and present in up to one-third of patients.⁴ The most frequent symptoms are headache, dizziness, altered level of consciousness, and anosmia. Isolated cases have been reported of seizures, acute encephalitis, stroke, Guillain-Barré syndrome, and transverse myelitis.^{3,4}

The diagnostic criteria for transverse myelitis include the presence of bilateral sensory, motor, and autonomic dysfunction at a defined sensory level, progression to the maximal level of disability between 4 hours and 21 days, evidence of spinal cord inflammation due to pleocytosis, elevated CSF IgG levels, and gadolinium uptake on MRI, with compressive, neoplastic, vascular, and post-radiation causes having been ruled out.^{5,6} SARS-CoV-2 infection is diagnosed with PCR testing of a nasopharyngeal swab, given the low sensitivity of PCR testing of CSF.⁷ The treatment of choice

for transverse myelitis is high-dose methylprednisolone; if this is ineffective, intravenous immunoglobulins should be considered.^{8,9}

SARS-CoV-2 can affect the nervous system by direct invasion or through an exaggerated systemic inflammatory response to the virus. The latter mechanism causes increased permeability of the blood-brain barrier and massive release of proinflammatory cytokines, which in turn cause oedema and immune-mediated damage to the spinal cord.³ SARS-CoV-2 has been shown to invade human cells by binding to the angiotensin-converting enzyme 2 (ACE2) receptor.^{8,10} Microarray studies have demonstrated ACE2 expression in the cerebral cortex, basal ganglia, hypothalamus, brainstem, and brain capillary endothelium.¹⁰ This marked ACE2 receptor expression in the human brain may explain the neuroinvasive capacity of the virus.^{11,12} The virus may also spread through the central nervous system via the olfactory bulb; studies of intranasal inoculation with SARS-CoV-2 in mice have shown that the virus is able to penetrate the brain, brainstem, and spinal cord.¹³

Currently, the mechanisms of SARS-CoV-2 virulence and the pathophysiology of COVID-19 are not fully understood. Despite this, it seems plausible that the abundant expression of ACE2 receptors in the brain parenchyma favours interaction with the virus, increasing the risk of neurological complications.

Funding

This study received no funding of any kind.

Conflicts of interest

The authors have no conflicts of interest to declare.

References

1. Wang D, Hu B, Hu C, Zhu F, Liu X, Zhang J, et al. Clinical characteristics of 138 hospitalized patients with 2019 novel coronavirus-infected pneumonia in Wuhan, China. *JAMA*. 2020;323:1061–9, <http://dx.doi.org/10.1001/jama.2020.1585>.
2. Li G, Fan Y, Lai Y, Han T, Li Z, Zhou P, et al. Coronavirus infections and immune responses. *J Med Virol*. 2020;92:424–32.
3. Ahmad I, Rathore FA. Neurological manifestations and complications of COVID-19: a literature review. *J Clin Neurosci*. 2020;77:8–12.

4. Arriola Torres LF, Palomino Taype KRP. Manifestaciones neurológicas de COVID-19: Una revisión de la literatura. *Neurol Arg*. 2020;12:271–4, <http://dx.doi.org/10.1016/j.neuarg.2020.07.005>.
5. Beh SC, Greenberg BM, Frohman T, Frohman EM. Transverse myelitis. *Neurol Clin*. 2013;31:79–138.
6. Gómez-Argüelles JM, Sánchez-Solla A, López-Dolado E, Díez-De la Lastra EJ, Florensa J. Miélitis transversa aguda: revisión clínica y algoritmo de actuación diagnóstica. *Florens Rev Neurol*. 2009;49:533–40.
7. Valiuddin H, Skwirsk B, Paz-Arabo P. Acute transverse myelitis associated with SARS-CoV-2: a case report. *Brain Behav Immunity Health*. 2020;5:100091.
8. Zhao K, Huang J, Dai D, Feng Y, Liu L, Nie S. Acute myelitis after SARS-CoV-2 infection: a case report. *medRxiv*. 2020, <http://dx.doi.org/10.1101/2020.03.16.20035105>.
9. Águila-Gordo D, Flores-Barragán JM, Ferragut-Lloret F, Portela-Gutiérrez J, LaRosa-Salas B, Porras-Leal L, et al. Acute myelitis and SARS-CoV-2 infection. A new etiology of myelitis? *J Clin Neurosci*. 2020;80:280–1.
10. Zou X, Chen K, Zou J, Han P, Hao J, Han Z. Single-cell RNA-seq data analysis on the receptor ACE2 expression reveals the potential risk of different human organs vulnerable to 2019-nCoV infection. *Front Med*. 2020;14:185–92, <http://dx.doi.org/10.1007/s11684-020-0754-0>.
11. Li W, Sui J, Huang IC, Kuhn JH, Radoshitzky SR, Marasco WA, et al. The S proteins of human coronavirus NL63 and severe acute respiratory syndrome coronavirus bind overlapping regions of ACE2. *Virology*. 2007;367:367–74, <http://dx.doi.org/10.1016/j.virol.2007.04.035> (Oct).
12. Matías-Guiu J, Gomez-Pinedo U, Montero-Escribano P, Gomez-Iglesias P, Porta-Etessam J, Matías-Guiu JA. Should we expect neurological symptoms in the SARS-CoV-2 epidemic? *Neurologia*. 2020;35:170–5, <http://dx.doi.org/10.1016/j.nrl.2020.03.001>.
13. Desforges M, Le Coupanec A, Dubeau P, Bourgouin A, Lajoie L, Dubé M, et al. Human coronaviruses and other respiratory viruses: underestimated opportunistic pathogens of the central nervous system? *Viruses*. 2019;12:14, <http://dx.doi.org/10.3390/v12010014>.

C. Jauregui-Larrañaga*, A. Ostolaza-Ibáñez,
M. Martín-Bujanda

Servicio de Neurología, Complejo Hospitalario de Navarra (CHN), Navarra, Spain

* Corresponding author.

E-mail address: carlota_l13@hotmail.com
(C. Jauregui-Larrañaga).

<https://doi.org/10.1016/j.nrleng.2021.05.003>
2173-5808/

© 2021 Sociedad Española de Neurología. Published by Elsevier España, S.L.U. This is an open access article under the CC BY-NC-ND license (<http://creativecommons.org/licenses/by-nc-nd/4.0/>).