

- and nonproducing bacteria: a comparative study. *J Pediatr*. 2013;163:1417–21.
8. Kizilca O, Siraneci R, Yilmaz A, Hatipoglu N, Ozturk E, Kiyaki A, et al. Risk factors for community-acquired urinary tract infection caused by ESBL-producing bacteria in children. *Pediatr Int*. 2012;54:858–62.
  9. Rezaee MA, Abidin B. Etiology and antimicrobial susceptibility pattern of pathogenic bacteria in children subjected to UTI: a referral hospital-based study in northwest of Iran. *Medicine (Baltimore)*. 2015;94:e1606.
  10. Mishra MP, Sarangi R, Padhy RN. Prevalence of multidrug resistant uropathogenic bacteria in pediatric patients of a tertiary care hospital in eastern India. *J Infect Public Health*. 2016;9:308–14.
  11. Hernández Marco R, Guillén Olmos E, Bretón-Martínez JR, Giner Pérez L, Casado Sánchez B, Fújková J, et al. Community-acquired febrile urinary tract infection caused by extended-spectrum beta-lactamase-producing bacteria in hospitalised infants [Article in Spanish]. *Enferm Infecc Microbiol Clin*. 2016; S0213-005X(16)00072-0.
  12. Shaikh N, Hoberman A, Keren R, Ivanova A, Gotman N, Chesney RW, et al. Predictors of antimicrobial resistance among pathogens causing urinary tract infection in children. *J Pediatr*. 2016;171:116–21.

Diana Salas-Mera<sup>a,\*</sup>, Talía Sainz<sup>a</sup>, María Rosa Gómez-Gil Mira<sup>b</sup>, Ana Méndez-Echevarría<sup>a</sup>

<sup>a</sup> Servicio de Pediatría Hospitalaria, Enfermedades Infecciosas y Tropicales, Hospital Universitario La Paz, Madrid, Spain

<sup>b</sup> Servicio de Microbiología, Hospital Universitario La Paz, Madrid, Spain

\* Corresponding author.

E-mail address: [diasalmer@gmail.com](mailto:diasalmer@gmail.com) (D. Salas-Mera).

2529-993X/

© 2016 Elsevier España, S.L.U. and Sociedad Española de Enfermedades Infecciosas y Microbiología Clínica. All rights reserved.

## Micafungin in the treatment of invasive fungal infection in an infant with extracorporeal



### Micafungina como tratamiento de la infección fúngica invasiva en un paciente con oxigenación por membrana extracorpórea

The use of extracorporeal membrane oxygenation (ECMO) life support systems has increased in recent years. They can be colonized by several microorganisms, particularly fungi, giving rise to nosocomial infections, such as invasive fungal infection (IFI), in the form of central line-associated bloodstream infection (CLABSI) and circuit infection. These microorganisms, moreover, can develop a biofilm that perpetuates their existence.

When IFI is confirmed in a patient on ECMO, the circuit should be changed or even removed, depending on the patient's condition. The use of antifungal drugs with activity against biofilm could allow IFI treatment to continue without removing the circuit.

We present the case of an infant on ECMO support who suffered a CLABSI when the circuit was infected by *Candida*. The patient was treated with micafungin without ECMO being changed or removed.

A female infant of 20 months of age, weighting 12 kg, with a body mass index of 0.6, with no relevant personal or family history, was admitted to the pediatric intensive care unit (PICU), following referral from another center to receive ECMO support. Diagnosis was necrotizing pneumonia by *Streptococcus pneumoniae*, with acute respiratory distress syndrome and septic shock.

Initial symptoms on admission were a 5-day history of fever up to 40 °C, accompanied by respiratory and heart failure.

Community-acquired left lobar pneumonia was diagnosed, with ipsilateral pleural effusion and septic shock, requiring intubation and mechanical ventilation. Broad-spectrum antimicrobial treatment was started with cefotaxime and vancomycin. Vancomycin was withdrawn following isolation of cephalosporine-susceptible serotype 7F/A from culture.

After day 6, her respiratory symptoms worsened, with pneumothorax, which was drained, and serious respiratory destabilization. As a result, high-frequency ventilation was started, with poor response. A new broad-spectrum antimicrobial treatment was started with piperacillin-tazobactam and amikacin, due to the possibility of ventilator-associated pneumonia, and inotropic support (consisting of dopamine up to 16 mcg/kg/min and adrenaline up to 0.8 mcg/kg/min) was required.

On day 7, due to poor evolution and response to treatment given so far, she was transferred to our PICU. Considering the seriousness of the patient, who had a Pediatric Risk Score of Mortality III (PRISM-III) of 25, oxygenation index of 38, an alveolar arterial difference of 590, 15 mmol/L lactate and echocardiographic signs of severe pulmonary hypertension (60–70 mmHg), ECMO was started.

The previously started inotropic therapy was maintained, and a steroid treatment for relative supranal insufficiency in the context of septic shock was started. Other treatments were sedation with fentanyl and midazolam, neuromuscular blockade and parenteral nutrition with gastric protection. Fig. 1 shows radiologic examination at the time of starting ECMO.

The patient made good progress, with removal of inotropic support after 4 h on ECMO. Respiration also improved, and she was gradually weaned from ventilator support, with radiologic and analytical improvements.

However, after 5 days after admission to our PICU, the patient's condition deteriorated, with febricula and altered analytical parameters (leukocytosis 16,000/mm<sup>3</sup>, C-reactive protein 148.7 mg/L and procalcitonin 1.5 ng/mL, normal lactate). Several cultures were taken from the patient (blood, urine and



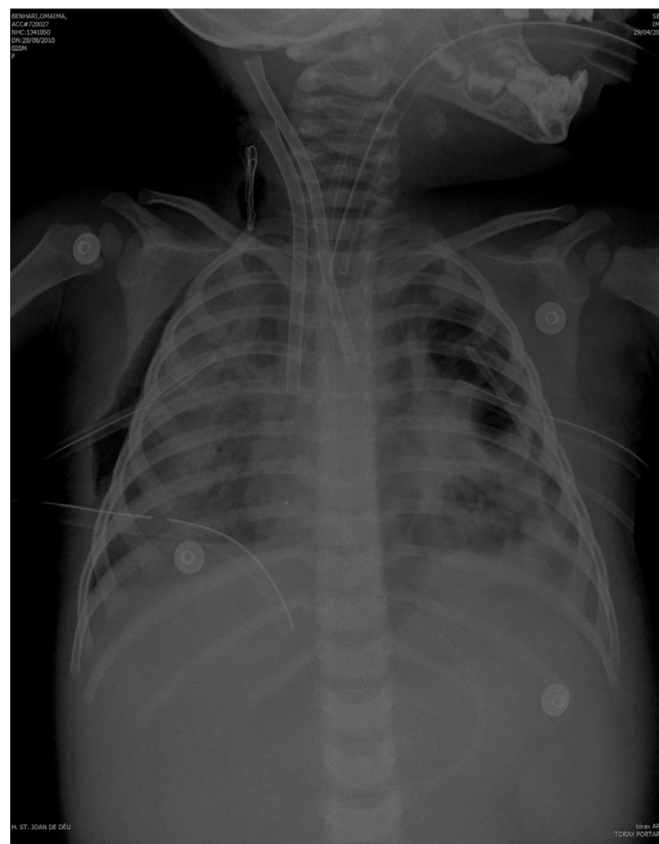

Fig. 1. Radiologic examination at day 7, at the time of starting ECMO.

bronchoalveolar lavage fluid) and from the ECMO circuit connections, and micafungin (4 mg/kg/day) was added to previous antibiotic treatment.

At 24 and 72 h, *Candida tropicallis* was found in cultures from day 1 and 3 post IFI (from all patient samples and ECMO circuit culture), with the microorganism proving susceptible to all antifungal drugs tested (fluconazole, itraconazole, voriconazole, amphotericin B, caspofungin and micafungin).

Owing to improvement of clinical and analytic parameters, we decided to watch and wait. Cultures taken at day 5 and 7 post IFI were negative. Studies to evaluate the spread of IFI were also negative (fundoscopy, echocardiogram and abdominal ultrasound).

The patient evolved favorably, with removal of ECMO support 12 days after admission to PICU, and extubation after 15 days.

The antibiotic therapy lasted 7 days in the case of piperacillin-tazobactam, 12 days for amikacin and 12 days for vancomycin. IFI was treated with micafungin during the 12 days the patient was on ECMO, following which it was de-escalated to fluconazole, which was maintained for a further 7 days. Micafungin therapeutic levels were not monitored because in this moment the technique was not available.

The patient was discharged from hospital with no complications.

According to clinical practice guidelines, such as IDSA,<sup>1</sup> empirical treatment of IFI depends on the clinical condition of the patient.

In our case, administration of echinocandins was chosen due to patient severity and the anti-biofilm action of the drug, an important factor to consider in patients ECMO support.

Among anti-fungal drugs and among echinocandins, micafungin seems to be the most effective against the biofilm caused by *Candida* spp, as shown by Tawara,<sup>2</sup> by Jacobson<sup>3</sup> and by Cateau.<sup>4</sup> Fluconazole is commonly indicated for pediatric patients, although in ECMO cases higher doses are needed because of the increase in the volume of distribution. For prophylaxis, the fluconazole recommended dosage is 25 mg/kg weekly, but even doses of 30–40 mg/kg may be needed for treatment.<sup>5</sup>

At a clinical level, the European Society of Clinical Microbiology and Infectious Diseases (ESCMID) recommends that the catheter should be removed in catheter-related *Candida* infections.<sup>6</sup> In contrast, the study by Nucci questioned the need to remove the central catheter in patients with CLABSI by *Candida*,<sup>7</sup> since overall results show no significant benefit regarding fungal eradication, recurrence or survival in patients with early catheter removal. The authors hypothesize that the lack of benefit from catheter removal could be due to the antibiofilm activity of the antifungal treatment received (micafungin, caspofungin or liposomal amphotericin B). Ramage et al. recently summarized the significant role of *Candida*

biofilm in infections and its difficult diagnosis and management. In addition to catheter removal, antifungal lock therapy (even with ethanol) and antifungal drugs with antibiofilm activity are recommended for *Candida* biofilm infections.<sup>8</sup>

The case presented here supports earlier findings that catheter removal may be avoided in some cases when highly anti-biofilm active drug, such as micafungin, are administered.

## Conflict of interest

Nothing declared.

## References

1. Pappas PG, Kauffman CA, Andes D, Benjamin DK Jr, Calandra TF, Edwards JE Jr, et al. Clinical practice guidelines for the management of candidiasis: 2009 update by the Infectious Diseases Society of America. *Clin Infect Dis*. 2009;48:503–35.
2. Tawara S, Ikeda F, Maki K, Morishita Y, Otomo K, Teratani N, et al. In vitro activities of a new lipopeptide antifungal agent, FK463, against a variety of clinically important fungi. *Antimicrob Agents Chemother*. 2000;44:57–62.
3. Jacobson MJ, Steckelberg KE, Piper KE, Steckelberg JM, Patel RAT. In vitro activity of micafungin against planktonic and sessile *Candida albicans* isolates. *Antimicrob Agents Chemother*. 2009;53:2638–9.
4. Cateau E, Berjeaud JM, Imbert C. Possible role of azole and echinocandin lock solutions in the control of *Candida* biofilms associated with silicone. *Int J Antimicrob Agents*. 2011;37:380–4.
5. Watt KM, Massaro MM, Smith B, Cohen-Wolkowicz M, Benjamin DK Jr, Laughon MM. Pharmacokinetics of moxifloxacin in an infant with *Mycoplasma hominis* meningitis. *Pediatric Infect Dis J*. 2012;31:197.
6. Cornely O, Bassetti M, Calandra T, Garbino J, Kullberg BJ, Lortholay O, et al. ESCMID guideline for the diagnosis and management of *Candida* diseases 2012: non-neutropenic adult patients. *Clin Microbiol Infect*. 2012;18:19–37.
7. Nucci M, Anaissie E, Betts RF, Dupont BF, Wu C, Buell DN, et al. Early removal of central venous catheter in patients with candidemia does not improve outcome: analysis of 842 patients from 2 randomized clinical trials. *Clin Infect Dis*. 2010;51:295–303.
8. Ramage G, Robertson SN, Williams C. Strength in numbers: antifungal strategies against fungal biofilms. *Int J Antimicrob Agents*. 2014;43:114–20.

Iolanda Jordan<sup>a</sup>, Mónica Balaguer<sup>a</sup>, Lluïsa Hernandez-Platero<sup>a</sup>, Miquel Villaronga<sup>b,\*</sup>

<sup>a</sup> Pediatric Intensive Care Unit, Hospital Sant Joan de Déu, Barcelona, Spain

<sup>b</sup> Pharmacy Service, Hospital Sant Joan de Déu, Barcelona, Spain

\* Corresponding author.

E-mail address: [ijordan@hsjdbcn.org](mailto:ijordan@hsjdbcn.org) (M. Villaronga).

<http://dx.doi.org/10.1016/j.eimc.2016.10.005>

0213-005X/

© 2016 Elsevier España, S.L.U. and Sociedad Española de Enfermedades Infecciosas y Microbiología Clínica. All rights reserved.

## Low prevalence of *mcr-1* positive *Enterobacteriaceae* isolates in a health area<sup>☆</sup>



## Baja prevalencia de aislados *mcr-1* positivos en enterobacterias en nuestra área

Dear Editor,

A new, plasmid-encoded colistin resistance determinant (*mcr-1*) has recently been described in *Enterobacteriaceae* in China.<sup>1</sup> The

*mcr-1* gene was detected in *Escherichia coli* and *Klebsiella pneumoniae* isolates from pigs, chicken and pork meat, and even in clinical isolates.<sup>1</sup> Subsequently, this gene has been detected in Europe, Africa and South America,<sup>2–4</sup> also including isolates of *Salmonella enterica* ser. *Typhimurium*.<sup>2</sup> In an epidemiological context where an infection emergency caused by carbapenemase-producing *Enterobacteriaceae* and multidrug-resistant Gram-negative bacilli is unfolding, the presence of a colistin resistance determinant capable of horizontal transfer poses a threat to global health, as this antibiotic is one of the few therapeutic options available. The objective of this study was to find out the prevalence of this new determinant in our catchment area.

In April–May 2016, a total of 1260 *Enterobacteriaceae* isolates were studied at the Microbiology Department of the Hospital Virgen Macarena (a catchment area comprising 481,263 inhabitants).

DOI of refers to article: <http://dx.doi.org/10.1016/j.eimc.2016.09.004>

<sup>☆</sup> Please cite this article as: Heras-Cañas VJ, López-Cerero L, Díaz de-Alba P, Pascual Á. Baja prevalencia de aislados *mcr-1* positivos en enterobacterias en nuestra área. *Enferm Infecc Microbiol Clin*. 2017;35:467–468.