

Cystic adrenal lymphangioma

Linfangioma quístico de origen adrenal

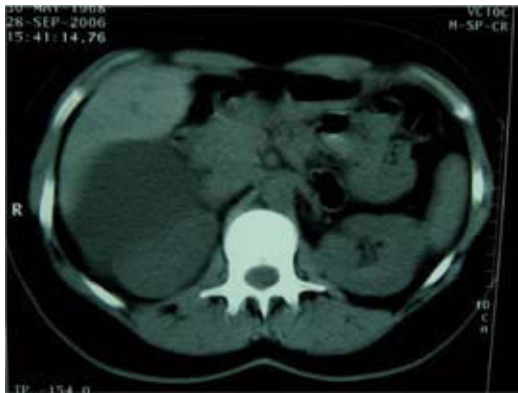

Figure 1 – CT scan: Cross section at the level of the kidneys showing the displacement of the right kidney by a cystic image with homogeneous content.



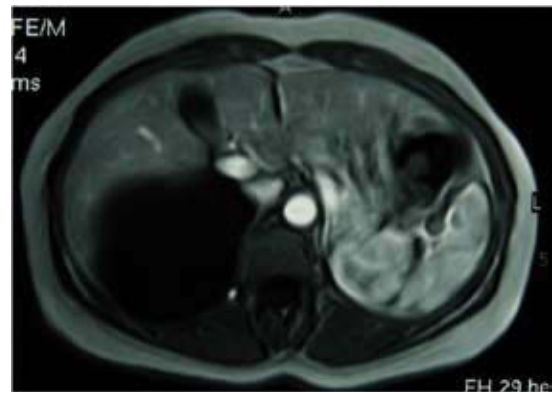

Figure 2 – MRI: Cross section and longitudinal views. Well-delimited image with liquid content.

J. Navarro Gil*, J. Subirá Ríos, J. García Magarino,
D. García Calero, J.M. Sánchez Zalabardo
and J.G. Valdivia Uría

Urology Service, Hospital Clínico Universitario «Lozano Blesa»,
Zaragoza, Spain

*Author for correspondence.

E-mail: telonman@hotmail.com (J. Navarro Gil)

Gun shot injury

Heridas por perdigones



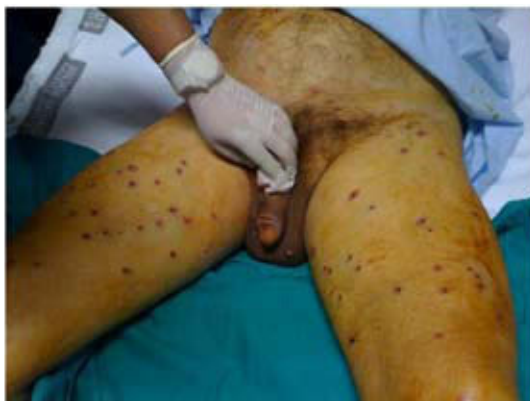

Figure 1 – Small superficial burns caused by gunshots in the pelvic region and upper thighs.

Figure 2 – Simple X-rays showing shotgun pellets in the dorsal aspect of the base of the penis, anterior aspect of the scrotum, and glans penis.

C. Pérez Tomás*, J.A. Galán Llopis,
E. Herrero Polo and J.J. Lobato Encinas

Urology Service, Hospital General Universitario de Alicante,
Alicante, Spain

*Author for correspondence.

E-mail: Carlotilla@yahoo.com (C. Pérez Tomás).