## Cystic adrenal lymphangioma

### Linfangioma quístico de origen adrenal



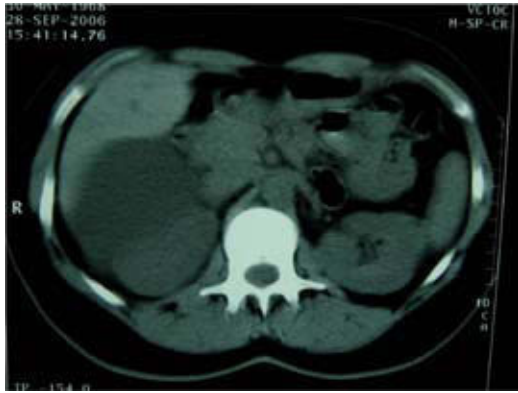

**Figure 1 – CT scan:** Cross section at the level of the kidneys showing the displacement of the right kidney by a cystic image with homogeneous content.



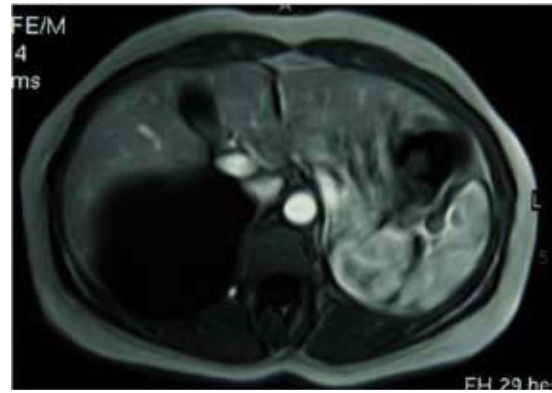

**Figure 2 – MRI:** Cross section and longitudinal views. Well-delimited image with liquid content.

J. Navarro Gil\*, J. Subirá Ríos, J. García Magarino,  
D. García Calero, J.M. Sánchez Zalabardo  
and J.G. Valdivia Uría

Urology Service, Hospital Clínico Universitario «Lozano Blesa»,  
Zaragoza, Spain

\*Author for correspondence.

E-mail: telonman@hotmail.com (J. Navarro Gil)

## Gun shot injury

### Heridas por perdigones



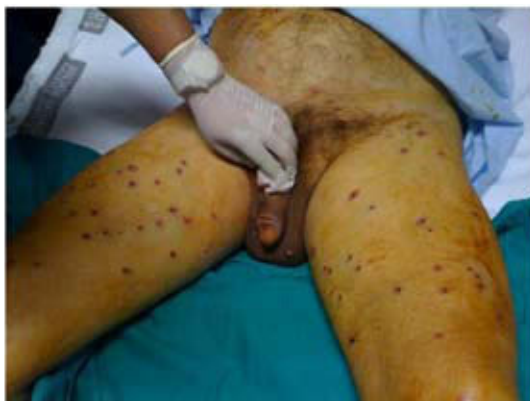

**Figure 1 – Small superficial burns** caused by gunshots in the pelvic region and upper thighs.

**Figure 2 – Simple X-rays** showing shotgun pellets in the dorsal aspect of the base of the penis, anterior aspect of the scrotum, and glans penis.

C. Pérez Tomás\*, J.A. Galán Llopis,  
E. Herrero Polo and J.J. Lobato Encinas

Urology Service, Hospital General Universitario de Alicante,  
Alicante, Spain

\*Author for correspondence.

E-mail: Carlotilla@yahoo.com (C. Pérez Tomás).