

Actas Urológicas Españolas

www.elsevier.es/actasuro

Images in Urology

Bladder rupture by pubic bony spicule

Rotura vesical por esquirra ósea púbica



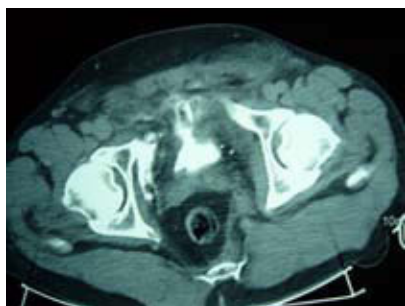

Figure 1 – Fistula in the bladder neck caused by a pubic bone splinter.



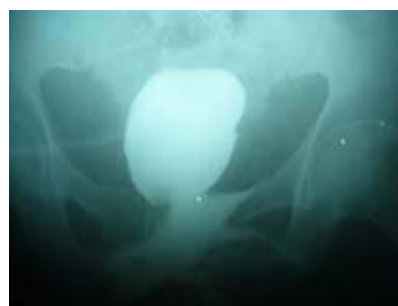

Figure 2 – Cystogram showing the persisting bladder fistula at the neck.

S. Martín Martín*, S.A. Menéndez, R. Calvo González, A. Sanz Ruiz, J.R. Cortiñas González and E. Fernández del Busto

Urology Service, Hospital Clínico Universitario de Valladolid, Valladolid, Spain

**Author for correspondence.*

E-mail: risimartin7@hotmail.com (S. Martín Martín).

Gigant vesical inguinoscrotal hernia

Hernia vesical inguino-escrotal gigante

Figures 1 and 2 – Scintigram with MDP Tc 99 m: Retention of the radiotracer in the left inguinoscrotal region that seems to correspond to an inguinal hernia containing the bladder.

J. Navarro Gil*, J.M. Sánchez Zalabardo, C. Murillo Pérez, J.A. López López and J.G. Valdivia Uría

Urology Service, Hospital Clínico Universitario Lozano Blesa, Zaragoza, Spain

**Author for correspondence.*

E-mail: telonman@hotmail.com (J. Navarro Gil).