



## Image of the month

## Cephalic duodenopancreatectomy in a patient with preduodenal portal vein and SADI-S bypass



## Duodenopancreatectomía cefálica en paciente con vena porta preduodenal y bypass SADI-S

Enrique Rojo Villardón,<sup>a,\*</sup> Víctor Domínguez Prieto,<sup>a</sup> Siyuan Qian Zhang,<sup>a</sup> Santos Jiménez-Galanes Marchán<sup>b</sup>

<sup>a</sup> Hospital Universitario Fundación Jiménez Díaz, Madrid, Spain

<sup>b</sup> Hospital Universitario Infanta Elena, Valdemoro, Madrid, Spain

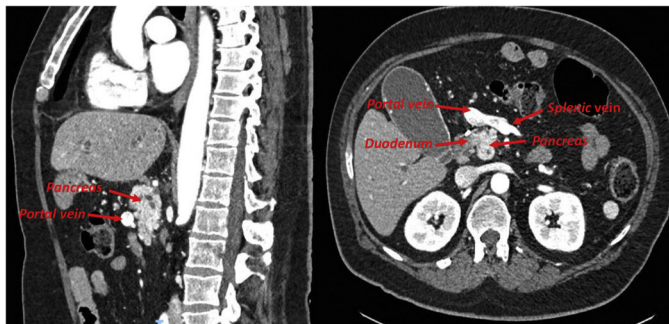

Figure 1

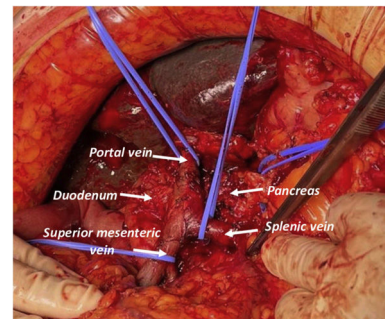

Figure 2

A 64-year-old male with history of SADI-S bypass was admitted due to jaundice, constitutional syndrome and hyperbilirubinemia. Abdominal CT scan showed bile ducts dilation due to a resectable pancreatic head adenocarcinoma and an incidental finding of a preduodenal portal vein (Fig. 1), an extremely rare anatomical variant with about 100 cases described worldwide. Cephalic duodenopancreatectomy was performed with double-loop reconstruction and pancreatico-jejunal anastomosis without incidents. Predudodenal spleno-porto-mesenteric confluence was observed (Fig. 2). The biliopancreatic limb of SADI-S was used as biliopancreatic limb in double-loop reconstruction. The postoperative period was uncomplicated, and the patient was discharged with nutritional follow-up and exocrine pancreatic support.

## Funding

This research has not received specific funding from public sector agencies, commercial sector, or non-profit entities.

## Conflicts of interest

The authors declare no conflicts of interest.

\* Corresponding author.

E-mail address: [enrique.rojo@quironasalud.es](mailto:enrique.rojo@quironasalud.es) (E. Rojo Villardón).

<http://dx.doi.org/10.1016/j.cireng.2023.10.010>

2173-5077/© 2023 AEC. Published by Elsevier España, S.L.U. All rights reserved.