

showed that the cyst wall had a respiratory epithelial lining with partial calcification and transitional mucosa of the esophagogastric junction in continuity with the mass, but no signs of malignancy (Fig. 2). The definitive diagnosis was a GDC, with no evidence of malignancy in the 17 isolated lymph nodes.

Abdominal computed tomography and MRI are able to identify GDC, but diagnostic errors are frequent in solid lesions. Most authors report that endoscopic ultrasound offers greater diagnostic efficacy for these tumors, while allowing for needle aspiration to obtain histological material, which is essential for the differential diagnosis and to rule out malignancy.⁴ In our case, the 2 endoscopic ultrasounds performed suggested an incorrect diagnosis.

The definitive diagnosis requires histological confirmation according to Rowling's criteria: proximity to the digestive tract, common blood supply, smooth muscle layer shared with the gastrointestinal wall and digestive epithelium lining.⁵ However, cases have been described with heterotopic mucosa, such as pancreatic mucosa and respiratory epithelium, as in the case we present.

The differential diagnosis should include cystic lesions and GIST, and the definitive diagnosis is reached by excision of a surgical piece.⁶

At present, there is no consensus regarding treatment. In symptomatic cases, the recommendation of surgery is undisputed. In asymptomatic cases, there are authors who also advocate surgical excision due to the risk of malignization (adenocarcinomas,⁷ squamous cell carcinoma and neuroendocrine tumor with different degrees of malignancy) or complications (superinfection, hemorrhage, fistula, etc.), although these are infrequent.⁸

In mediastinal cysts, Zambudio et al. propose criteria for surgical excision (symptomatic, progressive growth, infection, atypical characteristics, etc.) that could be extrapolated to GDC.⁹

Conflict of Interests

The authors have no conflict of interests to declare.

REFERENCES

1. Abdulla M, Al Saeed M, Ameer SA, Nabar U. Adenocarcinoma arising from a gastric duplication cyst: A case report and literature review. *Int Med Case Rep J.* 2017;10:367-72.
2. Kim DH, Kim JS, Nam ES, Shin HS. Foregut duplication cyst of the stomach. *Pathol Int.* 2000;50:142-5.
3. Seijo Ríos S, Lariño Noia J, Abdulkader Nallib I, Lozano Leon A, Pérez-Quintanella V, Iglesias García J, et al. Quiste de duplicación gástrico: diagnóstico por punción-aspiración guiada por eco-endoscopia. *Rev Esp Enferm Dig.* 2008;9:586-90.
4. Takenori Y, Makto F, Sayaka N, Tomonori W. An adult gastric duplication cyst mimicking a gastrointestinal stromal tumor. *Internal Med.* 2016;55:2401-4.
5. Rowling JT. Some observations on gastric cysts. *Br J Surg.* 1959;46:441-5.
6. Caballero-Díaz Y, Centeno-Haro M, Turégano-García A, Hernández-Hernández JR. Adult gastric duplication: An unknown condition within the spectrum of gastric submucosal lesions. *Rev Esp Enferm Dig.* 2017;109:589-91.
7. Zheng J, Jing H. Adenocarcinoma arising from a gastric duplication cyst. *Surg Oncol.* 2012;21:e97-101.
8. O'Donnell PL, Morrow JB, Fitzgerald TL. Adult gastric duplication cysts: a case report and review of literature. *Am Surg.* 2005;71:522-5.
9. Zambudio AR, Lanzas JT, Calvo MJ, Fernández PJ, Paricio PP. Non neoplastic mediastinal cysts. *Eur J Cardiothorac Surg.* 2002;22:712-6.

María García Nebreda^{a*}, Gloria Paseiro Crespo^a,
Eduardo Álvaro Cifuentes^a, Elia Marqués Medina^a,
Ana Burdaspal Moratilla^b

^aCirugía General, Hospital Universitario Infanta Leonor, Madrid, Spain

^bAnatomía Patológica, Hospital Universitario Infanta Leonor, Madrid, Spain

*Corresponding author.

E-mail address: nebreda_maria@hotmail.com
(M. García Nebreda).

2173-5077/

© 2018 AEC. Published by Elsevier España, S.L.U. All rights reserved.

Stimulation the Efferent Limb Before Loop Ileostomy Closure With Short Chain Fatty Acids[☆]

Estimulación preoperatoria del asa eferente de la ileostomía con ácidos grasos de cadena corta



We present a study whose objective is to determine whether stimulating the defunctionalized segment of an ileostomy

(efferent limb) with a short-chain fatty acid solution prior to reconstruction could improve postoperative results, specifi-

[☆] Please cite this article as: Fernández López F, González López J, Paz Novo M, Ladra González MJ, Paredes Cotoré J. Estimulación preoperatoria del asa eferente de la ileostomía con ácidos grasos de cadena corta. *Cir Esp.* 2019;97:59-61.

Fig. 1 – Short-chain fatty acids used.

cally by decreasing the duration of postoperative paralytic ileus (defined as the time between surgery and the first stool).

Protective ileostomy is a surgical procedure used in colorectal surgery to protect high-risk pelvic anastomoses, not so much from the anastomotic dehiscence itself, but above all from the catastrophic consequences of pelvic sepsis.¹

Ileostomies have significant associated morbidity (18%-40% of complications) that sometimes requires readmission due to dehydration and renal failure. Although the effects of their closure are less known, these procedures also present high morbidity (20%) and mortality (2%) rates.² The most common complication (40% of cases) is postoperative paralytic ileus, which causes delayed initiation of oral intake, abdominal distension, prolonged hospital stay and greater patient discomfort.³ This is explained by the loss of activity of the defunctionalized intestinal segment causing structural changes (villous atrophy, with the consequent loss of intestinal absorptive capacity) and an absence of contractility, causing atrophy of the intestinal muscles that can take up to 6 months to recover.⁴

This is why all efforts and actions aimed at improving the absorptive and muscular functionality of the intestine excluded before ileostomy reversal should improve postoperative results.

Abriqueta et al.⁵ present a study in which the morbidity associated with the closure of the ileostomy could be attenuated by previously stimulating the efferent loop with serum and thickener, which reduced postoperative paralytic ileus from 20% to 3%. This point was recently proven in a multicenter randomized study.⁶

Short-chain fatty acids (SCFA) are known to be the main source of energy for colonocytes. These include acetate, propionate and, most importantly, butyrate: a short-chain fatty acid that favors homeostasis of the colon mucosa by its antioxidant and anti-inflammatory effects, promoting the absorption of sodium and potassium with important anti-diarrheal properties⁷ (Fig. 1).

Given these data, we decided to initiate a study to assess the effects of stimulating the efferent ileostomy loop with SCFA prior to closure. The criterion for patient inclusion in the

study was having been ileostomized for rectal cancer; patients with ileostomies for other indications were excluded. All patients who participated followed the same preoperative protocol and signed informed consent for the study (which was requested simultaneously when consent for the ileostomy reversal was given).

A specific nursing protocol was designed for SCFA administration because it must be stored in a refrigerator, then taken out and warmed 30 min before use (otherwise, it may cause pain and colic spasms). One week before surgery, the stoma nurse trained the patient or a family member; for this purpose, an instruction sheet was designed and validated, which patients also received at the consultation. Enema vials were also given to the patients at this time to be administered at home the 7 days before the ileostomy was closed.

An 18-Fr Foley catheter was inserted into the efferent loop of the ileostomy, which was then infused with 300 mL of SCFA solution (propionate, butyrate and acetate) (Fig. 2).

In all cases, antibiotic prophylaxis was administered and the procedures were performed by a surgeon of the coloproctology unit under general anesthesia. The surgical technique consisted of a peristomal incision and restoration of intestinal continuity with side-to-side mechanical ileo-ileal anastomosis.

In the postoperative period, the stoma therapy nurse/therapist recorded the hours of postoperative ileus, the presence or absence of diarrhea, the need for rescue analgesia, the day on which enteral nutrition was initiated and the length of hospital stay.

At the time of this writing, 16 patients had been included in the stimulation study. The mean time of postoperative paralytic ileus, defined as the number of hours that elapsed until the patient's first stool, was 17 h, and the introduction of oral intake was one or two days. The patients were hospitalized for an average of 4 days (compared to 10 for the control subjects in the retrospective series).

Despite the obvious advantages of SCFA in the homeostasis of the intestinal mucosa, especially colonocytes, its clinical oral use is limited due both to its short half-life, as it is metabolized very rapidly, and to its side effects, especially headache, nausea and vomiting. Rectal administration in the



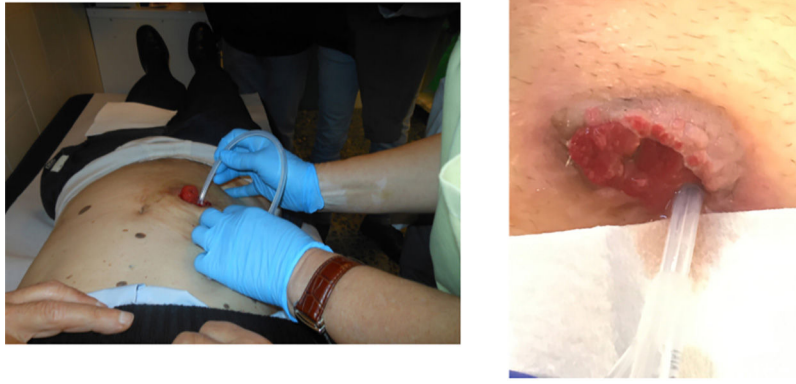

Fig. 2 – Catheterization of the efferent limb of the ileostomy.

form of enemas is better accepted, and in patients with ulcerative proctitis there have been conflicting results, since high doses of butyrate are necessary for prolonged periods of time to maintain its efficacy.⁸

With the limited sample size of the study, it is not possible to infer statistical studies or scientifically valid conclusions, but there was less need for analgesia and shorter hospital stay than in the retrospective series. Patients who were stimulated and presented a somewhat longer postoperative ileus had undergone ileostomy more than 8 months before reversal. In terms of safety, we have observed no adverse effects either with the technique itself or with the administration of AGCC enemas through the efferent loop.

The functional stimulation of the efferent loop before ileostomy reversal is an easily understood concept, free of adverse effects and associated with benefits in patient recovery. Similar to preparatory and antithrombotic prophylaxis, efferent loop stimulation could be included as part of the protocols for bowel reconstruction.

REFERENCES

- Åkesson O, Syk I, Lindmark G, Buchwald P. Morbidity related to defunctioning loop ileostomy in low anterior resection. *Int J Colorectal Dis.* 2012;27:1619–23. <http://dx.doi.org/10.1007/s00384-012-1490-y>.
- Saha AK, Tapping CR, Foley GT, Baker RP, Sagar PM, Burke DA, et al. Morbidity and mortality after closure of loop ileostomy. *Colorectal Dis.* 2009;11:866–71. <http://dx.doi.org/10.1111/j.1463-1318.2008.01708.x>.
- Baig MK, Wexner SD. Postoperative ileus: a review. *Dis Colon Rectum.* 2004;47:516–26.
- Williams L, Armstrong M, Finan P, Sagar P, Burke D. The effect of faecal diversion on human ileum. *Gut.* 2007;56:796–801. <http://dx.doi.org/10.1136/gut.2006.102046>.
- Abrisqueta J, Abellan I, Lujan J, Hernandez Q, Parrilla P. Stimulation of the efferent limb before ileostomy closure: a randomized clinical trial. *Dis Colon Rectum.* 2014;57:1391–6.
- Garfinkle R, Trabulsi N, Morin N, Phang T, Liberman S, Feldman L, et al. Study protocol evaluating the use of bowel stimulation before loop ileostomy closure to reduce postoperative ileus: a multicenter randomized controlled trial. *Colorectal Dis.* 2017;19:1024–9. <http://dx.doi.org/10.1111/codi.13720>.
- Leonel AJ, Alvarez-Leite JI. Butyrate: implications for intestinal function. *Curr Opin Clin Nutr Metab Care.* 2012;15:474–9.
- Cottone M, Renna S, Modesto I, Orlando A. Is 5-ASA still the treatment of choice for ulcerative colitis? *Curr Drug Targets.* 2011;12:1396–405.

Fernando Fernández López^{a*}, Jaime González López^b,
Manuel Paz Novo^a, María Jesús Ladra González^a,
Jesús Paredes Cotoré^a

^aUnidad de Coloproctología, Servicio de Cirugía G y Digestiva, Hospital Clínico Universitario de Santiago, Santiago de Compostela, Spain

^bServicio de Farmacia Hospitalaria, Hospital Clínico Universitario de Santiago, Santiago de Compostela, Spain

*Corresponding author.

E-mail address: 40fernando@gmail.com (F. Fernández López).

2173-5077/

© 2018 Published by Elsevier España, S.L.U. on behalf of AEC.