

## IgG4-related sclerosing cholangitis

Terumi Kamisawa,\* Taku Tabata\*

\* Department of Internal Medicine, Tokyo Metropolitan Komagome Hospital, 3-18-22 Honkomagome, Bunkyo-ku, Tokyo 113-8677, Japan.

Autoimmune pancreatitis (AIP) is a unique form of inflammatory disorders that affect this organ.<sup>1,2</sup> Histopathology reveals dense infiltration of T lymphocytes and IgG4-positive plasma cells with fibrosis and obliterative phlebitis, termed lymphoplasmacytic sclerosing pancreatitis (LPSP).<sup>1-3</sup> Various extrapancreatic lesions associated with AIP have similar histological features.<sup>4,5</sup> Therefore, AIP is currently considered a pancreatic manifestation of an IgG4-related systemic disease. In some cases, there is clinical involvement of only 1 or 2 organs, while in others 3 or 4 are affected.<sup>2,5,6</sup> However, precise pathogenetic mechanisms, including the role of IgG4, remain unclear.

Stenosis of the bile duct is frequently observed in AIP patients; histologically, IgG4-related sclerosing cholangitis, a bile duct lesion of the systemic disease, is revealed.<sup>2,6</sup> Stenosis is seen most frequently (70-79%)<sup>7,8</sup> in the lower bile duct of AIP patients, but this may be due in part to compression caused by pancreatic edema, in addition to biliary wall thickening.<sup>9</sup> When stenosis develops in the hilar or intrahepatic bile duct, the cholangiographic appearance is similar to that of primary sclerosing cholangitis (PSC).<sup>7,8</sup> PSC is a progressive disease that eventually involves intra- and extra-hepatic bile ducts, and which sometimes leads to liver cirrhosis.<sup>10,11</sup> The value of steroid therapy is questionable, and liver transplantation is the only effective curative treatment. Since IgG4-related sclerosing cholangitis responds well to steroid therapy, it is necessary to differentiate this from PSC in order to provide the most appropriate treatment regimen.

IgG4-related sclerosing cholangitis and PSC can be discriminated clinically, serologically, radiologi-

cally, and histopathologically. Average age of clinical onset for IgG4-related sclerosing cholangitis is approximately two decades older than for PSC, which occurs during in 30 to 40-year-olds.<sup>7,8,12</sup> Obstructive jaundice is the most frequent chief complaint, seen in 75-77%<sup>13,14</sup> of patients with IgG4-related sclerosing cholangitis, whereas many PSC patients are asymptomatic, presenting after liver injury is identified on routine physical examination. Inflammatory bowel disease is sometimes comorbid with (41-63%),<sup>13,14</sup> while various sclerosing lesions (such as sclerosing cholecystitis, sclerosing sialadenitis, and retroperitoneal fibrosis) are sometimes seen in patients with IgG4-related sclerosing cholangitis. Serum IgG4 levels are frequently and significantly elevated in patients with IgG4-related sclerosing cholangitis<sup>7,8,13,14</sup> (Table 1). Mendes, *et al.*<sup>15</sup> reported elevated serum IgG4 levels in 9% (12 of 127) of PSC patients, who experienced a more severe disease course, including shorter time to liver transplantation. However, some may have had IgG4-related sclerosing cholangitis without pancreatic involvement. According to Nakazawa's classification<sup>16</sup> of cholangiograms in IgG4-related sclerosing cholangitis, type 1 stenosis, located exclusively in the lower part of the common bile duct, can often lead to a misdiagnosis of pancreatic cancer; type 2 stenosis, diffusely distributed throughout the intra- and extrahepatic bile ducts, is similar to that seen in PSC; while it is type 3 stenosis, of the hilar hepatic region and the lower part of the common bile duct, and type 4 stenosis, detected only in the hilar hepatic region, that should be differentiated from cholangiocarcinoma. As revealed by cholangiogram, IgG4-related sclerosing cholangitis involves lower bile duct stenosis and a relatively long stricture extending from the hilar to intrahepatic biliary system with simple distal dilatation, whereas PSC produces characteristic findings, including band-like stricture, beaded appearance, pruned tree appearance, and diverticulum-like outpouching<sup>16</sup> (Figure 1). In IgG4-related sclerosing cholangitis, intraductal or endoscopic ultrasonography can detect wall thickening of

Correspondence and reprint request: Terumi Kamisawa, M.D., Ph.D.  
Department of Internal Medicine, Tokyo Metropolitan Komagome Hospital  
3-18-22 Honkomagome  
Bunkyo-ku, Tokyo 113-8677, Japan  
Tel.: +81-3-3823-2101. Fax: +81-3-3824-1552  
E-mail: kamisawa@cick.jp

Manuscript received: June 20, 2011.  
Manuscript accepted: June 20, 2011.

**Table 1.** Differences between IgG4-related sclerosing cholangitis and primary sclerosing cholangitis (PSC).

	IgG4-related sclerosing cholangitis	PSC
• Age	Elderly	Young
• Initial symptom	Obstructive jaundice	Liver dysfunction
• Associated diseases		
° Inflammatory bowel disease	Rare	Sometimes
° Sclerosing diseases	Frequent	Rare
• Elevation of serum IgG4	Frequent	Rare
• Infiltration of IgG4-positive cells	Many	Scarce
• Steroid responsiveness	Good	Poor
• Prognosis	Good	Progressive

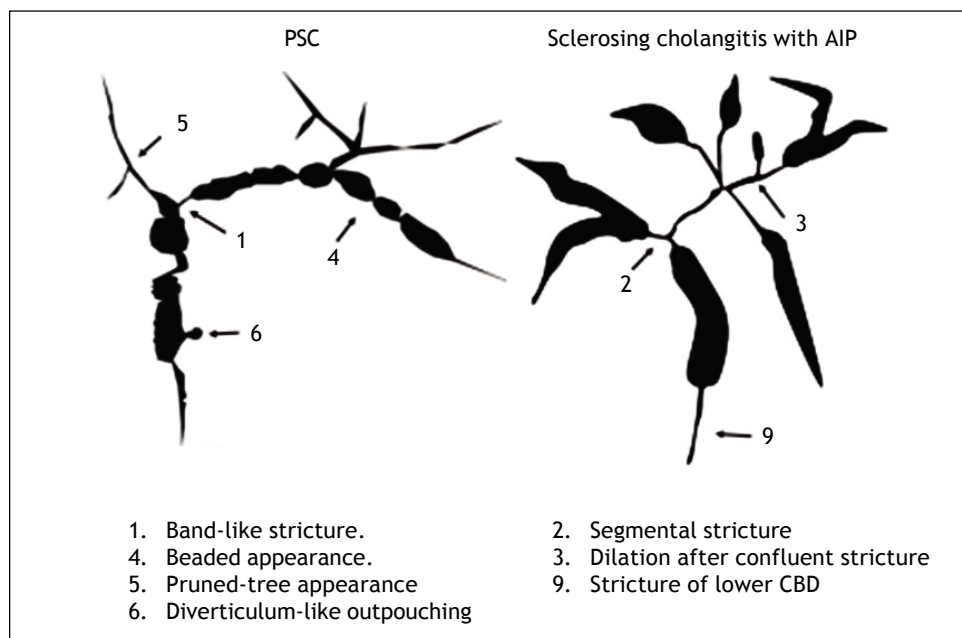

**Figure 1.** Schematic illustration of cholangiographic differences between primary sclerosing cholangitis and IgG4-related sclerosing cholangitis.<sup>16</sup>

intra- or extrahepatic bile ducts in areas without stenosis on cholangiogram.<sup>8,17</sup> On pancreatography, patients with IgG4-related sclerosing cholangitis frequently show irregular narrowing of the main pancreatic duct which is characteristic finding of AIP, but pancreatograms of PSC patients are usually normal. As the histological findings of IgG4-related sclerosing cholangitis include transmural fibrosis and dense lymphoplasmacytic infiltration of the bile duct wall as well as periportal areas of the liver, positive abundant IgG4 immunostaining of bile duct or liver biopsy specimens supports this diagnosis.<sup>18</sup> However, the positive rate was not high due to the small specimens.<sup>17</sup> Positive IgG4 immunostaining of biopsy specimens taken from the major duodenal papilla is useful to support the diagnosis of AIP or IgG4-re-

lated sclerosing cholangitis.<sup>19,20</sup> Since, unlike PSC, IgG4-related sclerosing cholangitis responds dramatically to steroid therapy, rapid steroid responsiveness reassures by confirming the diagnosis. If a diagnosis cannot be obtained using the procedures described above, a steroid trial may be useful. However, to avoid delaying necessary surgery, a short-term (usually 2 weeks)<sup>21</sup> trial should be performed carefully, and only by clinicians specializing in pancreatic and biliary disease. Routine steroid trials conducted by general practitioners should be strongly discouraged.

In this issue, Clendenon, *et al.*<sup>22</sup> report a 54-year-old female who twice underwent orthotopic liver transplant for recurrent sclerosing cholangitis after pancreaticoduodenectomy performed for AIP on sus-

picion of pancreatic cancer. Because the correct diagnosis was not made for 11 years, she did not have steroid therapy until receiving the second liver transplant. Surprisingly, her explanted liver allograft revealed many IgG4 positive plasma cells similar to those seen in her native liver. We suggest that this case demonstrates the natural course of IgG4-related sclerosing cholangitis. Although the prognosis of this disease is generally good due to good steroid responsiveness, its natural behavior may be aggressive, leading to progressive end-stage liver cirrhosis, if appropriate therapy is not administered. In contrast, Koyabu, *et al.*,<sup>23</sup> recently reported a series of PSC cases having elevated serum IgG4 levels and infiltration of abundant IgG4-positive plasma cells in the hepatic portal area who did not respond to steroid therapy.

Recently, IgG4-associated autoimmune hepatitis (AIH) has been reported. Umemura, *et al.*<sup>24</sup> proposed provisional diagnostic criteria for this entity, as follows:

- Definitive presence of AIH, according to the International Autoimmune Hepatitis Group (IAIHG) scoring system.
- Serum IgG4 concentration > 135 mg/dL.
- Abundant infiltration of IgG4-positive plasma cells in the portal tract.

Using these criteria, they found 2 IgG4-associated AIH patients among 60 AIH patients. Interestingly, one such patient who was given low-dose steroid therapy developed IgG4-related sclerosing cholangitis after 5 years of follow-up. An AIH/PSC overlap syndrome has been reported,<sup>25</sup> and this patient might fall into that category.

Further study is needed to clarify the true nature of IgG4-related sclerosing cholangitis.

## REFERENCES

1. Okazaki K, Kawa S, Kamisawa T, Ito T, Inui K, Irie H, et al. Japanese clinical guidelines for autoimmune pancreatitis. *Pancreas* 2009; 38: 849-66.
2. Kamisawa T, Takuma K, Egawa N, Tsuruta K, Sasaki T. *Nat Rev Gastroenterol Hepatol* 2010; 7: 401-9.
3. Kawaguchi K, Koike M, Tsuruta K, Okamoto A, Tabata I, Fujita N. Lymphoplasmacytic sclerosing pancreatitis with cholangitis: a variant primary sclerosing cholangitis extensively involving pancreas. *Hum Pathol* 1991; 22: 387-95.
4. Kamisawa T, Funata N, Hayashi Y, Tsuruta K, Okamoto A, Ame-miya K, et al. Close relationship between autoimmune pancreatitis and multifocal fibrosclerosis. *Gut* 2003; 52: 683-7.
5. Kamisawa T, Funata N, Hayashi Y, Eishi Y, Koike M, Tsuruta K, et al. A new clinicopathological entity of IgG4-related autoimmune disease. *J Gastroenterol* 2003; 38: 982-4.
6. Kamisawa T, Okamoto A. Autoimmune pancreatitis: proposal of IgG4-related sclerosing disease. *J Gastroenterol* 2006; 41: 613-25.
7. Nakazawa T, Ando T, Hayashi K, Naitoh I, Ohara H, Joh T. Diagnostic procedure for IgG4-related sclerosing cholangitis. *J Hepatobiliary Pancreat Sci* 2011; 18: 127-36.
8. Kamisawa T, Takuma K, Anjiki H, Egawa N, Kurata M, Honda G, et al. Sclerosing cholangitis associated with autoimmune pancreatitis differs from primary sclerosing cholangitis. *World J Gastroenterol* 2009; 15: 2357-60.
9. Hirano K, Tada M, Isayama H, Yamamoto K, Mizuno S, Yagioka H, et al. Endoscopic evaluation of factors contributing to intrapancreatic biliary stricture in autoimmune pancreatitis. *Gastrointest Endosc* 2010; 71: 85-90.
10. LaRusso NF, Wiesner RH, Ludwig J, MacCarty RL. Current concepts. Primary sclerosing cholangitis. *N Engl J Med* 1984; 310: 899-903.
11. Wiesner RH, Grambsch PM, Dickson ER, Ludwig J, MacCarty RL, Hunter EB, et al. Primary sclerosing cholangitis: natural history, prognostic factors and survival analysis. *Hepatology* 1989; 10: 430-6.
12. Takikawa H, Takamori Y, Tanaka A, Kurihara H, Nakanuma Y. Analysis of 388 cases of primary sclerosing cholangitis in Japan. Presence of a group without pancreatic involvement in older patients. *Hepatol Res* 2004; 29: 153-9.
13. Nakazawa T, Ohara H, Sano H, Ando T, Aoki S, Kobayashi S, et al. Clinical differences between primary sclerosing cholangitis and sclerosing cholangitis with autoimmune pancreatitis. *Pancreas* 2005; 30: 20-5.
14. Nishino T, Oyama H, Hashimoto E, Toki F, Oi I, Kobayashi M, et al. Clinicopathological differentiation between sclerosing cholangitis with autoimmune pancreatitis and primary sclerosing cholangitis. *J Gastroenterol* 2007; 42: 550-9.
15. Mendes FD, Jorgensen R, Keach J, Katzmann JA, Smyrk T, Donlinger J, et al. Elevated serum IgG4 concentration in patients with primary sclerosing cholangitis. *Am J Gastroenterol* 2006; 101: 2070-5.
16. Nakazawa T, Ohara H, Sano H, Aoki S, Kobayashi S, Okamoto T, et al. Cholangiography can discriminate sclerosing cholangitis with autoimmune pancreatitis from primary sclerosing cholangitis. *Gastrointest Endosc* 2004; 60: 937-44.
17. Naitoh I, Nakazawa T, Ohara H, Ando T, Hayashi K, Tanaka H, et al. Endoscopic transpapillary intraductal ultrasonography and biopsy in the diagnosis of IgG4-related sclerosing cholangitis. *J Gastroenterol* 2009; 44: 1147-55.
18. Ghazale A, Chari ST, Zhang L, Smyrk TC, Takahashi N, Levy MJ, et al. Immunoglobulin G4-associated cholangitis: clinical profile and response to therapy. *Gastroenterology* 2008; 134: 706-15.
19. Kamisawa T, Tu Y, Egawa N, Tsuruta K, Okamoto A. A new diagnostic endoscopic tool for autoimmune pancreatitis. *Gastrointest Endosc* 2008; 68: 358-61.
20. Kubota K, Kato S, Akiyama T, Yoneda M, Fujita K, Ogawa M, et al. Differentiating sclerosing cholangitis caused by autoimmune pancreatitis and primary sclerosing cholangitis according to endoscopic duodenal papillary features. *Gastrointest Endosc* 2008; 68: 1204-8.
21. Moon SH, Kim MH, Park DH, Hwang CY, Park SJ, Lee SS, et al. Is a 2-week steroid trial after initial negative investigation for malignancy useful in differentiating autoimmune pancreatitis from pancreatic cancer? A prospective outcome study. *Gut* 2008; 57: 1704-12.
22. Clendenon JN, Aranda-Michel J, Krishna M, Taner CB, Willingham DL. Recurrent liver failure caused by IgG4 associated cholangitis. *Ann Hepatol* 2011; 10 (4): 562-4.

23. Koyabu M, Uchida K, Fukata N, Kusuda T, Ikeura T, Sakaguchi Y, et al. Primary sclerosing cholangitis with elevated serum IgG4 levels and/or infiltration of abundant IgG4-positive plasma cells. *J Gastroenterol* 2010; 45: 122-9.
24. Umemura T, Zen Y, Hamano H, Joshita S, Ichijo T, Yoshizawa K, et al. Clinical significance of immunoglobulin G4-associated autoimmune hepatitis. *J Gastroenterol* 2011; 46(Suppl. 1): 48-55.
25. Abdo AA, Bain VG, Kichian K, Lee SS. Evolution of autoimmune hepatitis to primary sclerosing cholangitis: A sequential syndrome. *Hepatology* 2002; 36: 1393-9.