LETTERS TO THE EDITOR 445

13. Chao CC, Sun HY, Chang YC, Hsieh ST. Painful neuropathy with skin denervation after prolonged use of linezolid. J Neurol Neurosurg Psychiatry. 2008;79:97—9.

M.P. Gil Villar<sup>a,\*</sup>, C. García Arguedas<sup>a</sup>, S. Santos Lasaosa<sup>a</sup>, P. Cía Blasco<sup>b</sup>

<sup>a</sup> Servicio de Neurología, Hospital Clínico Universitario Lozano Blesa, Zaragoza, Spain <sup>b</sup> Unidad de Dolor, Hospital Clínico Universitario Lozano Blesa, Zaragoza, Spain

\* Corresponding author.

E-mail address: mapi.gil.villar@gmail.com (M.P. Gil Villar).

## Agenesis of posterior inferior cerebellar arteries in an asymptomatic adult with Dandy—Walker malformation\*

Agenesia de arterias cerebelosas postero-inferiores en adulto asintomático con malformación de Dandy Walker

## Dear Editor:

Dandy—Walker malformation (DWM) is an uncommon condition characterised by agenesis or hypoplasia of the cerebellar vermis, the cerebellar hemispheres, and cystic dilation of the fourth ventricle. There are very few records of asymptomatic adults with DWM. Hypotonia and motor and mental developmental delay, together with supratentorial hydrocephalus, malformation of the corpus callosum, and macrocephaly, appear in children. This case history describes arterial agenesis associated with abnormal brain embryogenesis.

A 61-year-old female visited due to syncope. She had been taking medication for high blood pressure for 5 years (25 mg/day atenolol). Her medical history reported no motor or cognitive abnormalities. She was able to work and perform daily living activities normally. Blood tests, a 24-hour

ECG, 24-hour blood pressure monitor test, a tilt test to measure response in terms of heart rate and blood pressure, and the EEG all delivered normal results. Findings from the neurological and cognitive tests were normal. Brain neuroimaging studies were performed. In Fig. 1, the sagittal brain MR image on the A side showed DWM. The supratentorial ventricles, cerebral cortex, corpus callosum, brainstem, and mesencephalic duct all appeared to be normal. On the medial slice of side A, Arrow 1 points to the entire length of the basilar artery. The cerebellar vermis is absent, and we see a small wing-shaped part of the upper cerebellum. In a paramedial slice on side B, arrows 2 and 3 indicate the anterior, superior, and inferior cerebellar parenchyma, respectively.

Angio-RM revealed that neck and supratentorial arteries were normal. Side C of Fig. 2 shows a frontal view, and side D, an oblique view, of the arteries of the posterior fossa. Arrow 1, along the final segment of the vertebral arteries, shows the lack of posterior inferior cerebellar arteries (PICA). Arrow 2 indicates the basilar trunk; Arrow 3 shows the posterior cerebral terminal branches; Arrow 4 shows the superior cerebellar colateral branches; and Arrow 5, the anterior inferior cerebellar arteries (AICA).

One year after the syncopic episode, the patient had not experienced symptom recurrence, and was able to carry out daily activities normally.

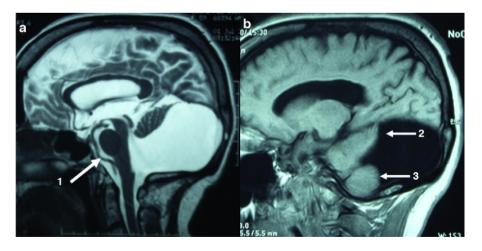

Figure 1 MR images in a sagittal slice (see description in text).

<sup>\*</sup> Please cite this article as: Domínguez RO, et al. Agenesia de arterias cerebelosas postero-inferiores en adulto asintomático con malformación de Dandy Walker. Neurología. 2012; 27:445—6.

446 LETTERS TO THE EDITOR

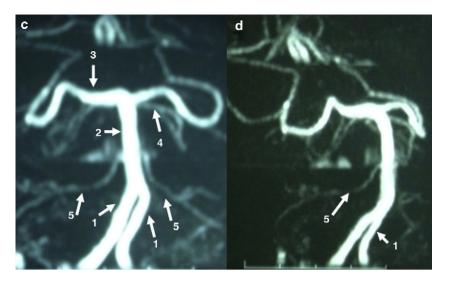

Figure 2 MR angiography images in the posterior fossa (see description in text).

Descriptions of DWM state that children hardly ever reach adulthood without clinical neurological signs of the syndrome. There are fewer than a dozen published accounts of asymptomatic adults, most of which describe females.

One article provides a case history of a woman with asymptomatic DWM who died of breast cancer at the age of 52. This was the first published anatomical pathology study in asymptomatic DWM. Macroscopic examination revealed hypoplasia of the vermis and both cerebellar hemispheres, cystic dilation of the fourth ventricle, and no supratentorial hydrocephalus. The external and medial walls of the cyst were formed by arachnoidal cells and internal ependymal cells. The cerebellar cortex had only 2 small areas with dysplasia. The cerebral cortex showed no neural losses, ectopias, vascular lesions, or degenerative lesions. In our case, the lack of other structural brain lesions concomitant with DWM could explain the patient's lack of symptoms in adulthood.

Other published articles on DWM present 4 women and 1 man aged 30–65 years with a normal ability to engage in activities of daily life who rapidly developed symptoms compatible with vascular lesions, including headache, nausea, vomiting, ataxic gait, diplopia, and reduced awareness.<sup>4–8</sup>

As we are well aware that stroke complications may arise in DWM, we ordered an MR angiography study to assess large cervical and intracranial arteries. The most relevant finding was agenesis in both PICAs, and this coincided with the absence of the bilateral posterior and inferior areas of the cerebellum. Cerebellar parenchyma was present in the AICA and superior cerebellar arterial territories. Pascual-Castroviejo's study on cutaneous vascular malformations and hemangiomas with other concomitant abnormalities mentions DWM in the context of variations in the arteries of the brain.<sup>9</sup>

We wished to highlight the well-illustrated PICA agenesis in our patient. No published articles report bilateral absence of these arteries, but the abnormality may be linked to the same embryogenic defect found in regions of the cerebellum. It is very surprising that the patient has reached an advanced age without displaying specific symptoms.

## References

- Hirsch JF, Pierre-Kahin A, Reinier D, Sainte-Rose C, Hoppe-Hirsch E. The Dandy Walker malformation: a review of 40 cases. J Neurosurg. 1984;61:515–22.
- Peterson DI, Stirling K, Pena AM. Dandy—Walker syndrome without hydrocephalus in an adult. Bull Clin Neurosci. 1983;48:115–21.
- 3. Notaridis G, Ebbing K, Giannakopoulos P, Bouras C, Kövari E. Neuropathological analysis of an asymptomatic adult case with Dandy—Walker variant. Neuropathol Appl Neurobiol. 2006;32:344—50.
- 4. Yamamoto Y, Waga S. Asymptomatic Dandy—Walker variant in an adult. Surg Neurol. 1984;22:241—2.
- Matsumaru Y, Noguchi S, Egashira T, Takano S, Yamada Y, Maki Y, et al. A case of asymptomatic Dandy—Walker syndrome with cerebellar hemorrhage. No Shinkei Geka. 1992;20: 1103-6.
- Engelhard HH, Meyer JR. Adult-onset presentation of Dandy—Walker variant in siblings. Surg Neurol. 1995;4: 43-7.
- 7. Sato K, Kubota T, Nakamura Y. Adult onset Dandy Walker syndrome. Br J Neurosurg. 1996;10:109–12.
- Warwick CT, Reyes BJ, Ayoob MR, Subit M. Adult diagnosed Dandy Walker malformation presenting as an acute brainstem event. A case report and review of the literature. W V Med J. 2008;104:25-7.
- Pascual-Castroviejo I, Pascual-Pascual SI, Velázquez-Fragua R, García L, López-Gutiérrez JC, Viaño-López J, et al. Hemangiomas y malformaciones vasculares cutáneas y patología asociada (síndrome de Pascual-Castroviejo tipo II). Presentación de 41 pacientes. Rev Neurol. 2005;41:223—36.

R.O. Domínguez<sup>a,\*</sup>, S.E. González<sup>a</sup>, A. Saenz Valiente<sup>a</sup>, E. Pinkala<sup>b</sup>

- <sup>a</sup> Departamento de Neurología, Hospital Sirio Libanés, Buenos Aires, Argentina
- <sup>b</sup> Departamento de Medicina Interna, Hospital Sirio Libanés, Buenos Aires, Argentina

\* Corresponding author.

*E-mail address:* neuroldominguez@yahoo.com.ar (R.O. Domínguez).