LETTERS TO THE EDITOR 57

- Benarroch EE, Smithson IL, Low PA, Parisi JE. Depletion of catecholaminergic neurons of the rostral ventrolateral medulla in multiple systems atrophy with autonomic failure. Ann Neurol. 1998;43:156–63.
- Minguez-Castellanos A, Chamorro CE, Escamilla-Sevilla F, Ortega-Moreno A, Rebollo AC, Gomez-Rio M, et al. Do alphasynuclein aggregates in autonomic plexuses predate Lewy body disorders?: a cohort study. Neurology. 2007;68:2012—8.
- 11. Benarroch EE, Schmeichel AM, Parisi JE. Involvement of the ventrolateral medulla in Parkinsonism with autonomic failure. Neurology. 2000;54:963–8.
- 12. Miyamoto T, Miyamoto M, Inoue Y, Usui Y, Suzuki K, Hirata K. Reduced cardiac I-MIBG scintigraphy in idiopatic REM sleep behavior disorder. Neurology. 2006:2236—8.
- 13. Fantini ML, Postuma RB, Montplaisir J, Ferini-Strambi L. Olfactory deficit in idiopathic rapid eye movements sleep behavior disorder. Brain Res Bull. 2006;70:386—90.
- 14. Shishido T, Ikemura M, Obi T, Yamazaki K, Terada T, Sugiura A, et al. Alpha-synuclein accumulation in skin nerve fibers

- revealed by skin biopsy in pure autonomic failure. Neurology. 2010:74:608—10.
- 15. Iranzo A, Lomena F, Stockner H, Valldeoriola F, Vilaseca I, Salamero M, et al. Decreased striatal dopamine transporter uptake and substantia nigra hyperechogenicity as risk markers of synucleinopathy in patients with idiopathic rapid-eyemovement sleep behaviour disorder: a prospective study [corrected]. Lancet Neurol. 2010;9:1070—7.
- B. Tijero*, J.C. Gómez-Esteban, K. Berganzo, J.J. Zarranz Servicio de Neurología, Hospital de Cruces, Baracaldo, Bilbao, Spain
- * Corresponding author.

E-mail address: beatriz_tijero@hotmail.com (B. Tijero).

doi:10.1016/j.nrleng.2011.03.008

Comments on the published Letter to the Editor by Martínez-Lapiscina et al.: "Epileptic seizure and lipoma of the corpus callosum: Cause or finding"

Comentarios a la carta del editor publicada por Martínez-Lapiscina et al: «Crisis epiléptica y lipoma del cuerpo calloso: causa o hallazgo»

Sir.

We read with great interest the recent article by Martinez-Lapiscina et al., "Epileptic seizures and lipoma of the corpus callosum: cause or finding". As the authors demonstrate, "intracranial lipomas can cause epileptic seizures and their correct diagnosis has prognostic and therapeutic implications".

Some years ago we published a case of lipoma of the corpus callosum in a 42-year-old male who died suddenly due to food aspiration as a result of an epileptic seizure while he was dining. A neuropathological study revealed two curvilinear lipomas located at the top of the genu of the corpus callosum (2.5 cm \times 0.7 cm and 1.5 cm \times 0.5 cm, respectively). These consisted of mature adipose tissue and were very well vascularised. They were not associated with developmental abnormalities of the corpus callosum. 2

It is noteworthy that our patient had presented two previous seizures at 28 and 40 years of age, so he had undergone EEG, CT and MRI scans; these showed "brain fat", as reported by the family (we did not have access to medical records). The patient was not following anticonvulsant therapy, since no clinical indication was considered.

This fact was confirmed by a negative result in the chemical—toxicological analysis performed.

Recently, we had another case of lipoma of the corpus callosum as an incidental finding during the autopsy of a 41-year-old woman who died suddenly due to digestive pathology. It was a tubulonodular lipoma measuring $2 \text{ cm} \times 4 \text{ cm}$, of interhemispheric location, situated in the anterior corpus callosum. It was not associated to any dysgenesis or other neuronal migration abnormalities (Fig. 1). Although the patient had not presented epileptic seizures, she had a history of headache and mild psychomotor retardation. The facies was somewhat coarse, with frontal prominence and low-set ears, suggesting a defect in the development of the midline, as other authors have mentioned.³⁻⁵ Intracranial lipomas are rare congenital malformations, representing only 0.03-0.08% of all intracranial masses. 2,3 In the past 6-1/2 years, we have performed a total of 6011 legal autopsies at our department and found

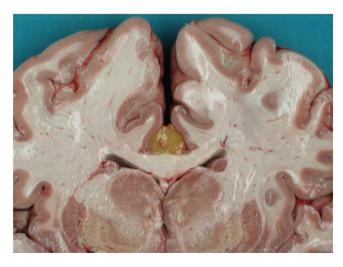

Figure 1 Fresh coronal section of the brain at the level of the basal ganglia. It is possible to observe an interhemispheric lipoma located in the anterior part of the corpus callosum.

[☆] Please cite this article as: Lucena Romero JS, et al. Comentarios a la carta del editor publicada por Martínez-Lapiscina et al: «Crisis epiléptica y lipoma del cuerpo calloso: causa o hallazgo». Neurología. 2011;27:57—8.

58 LETTERS TO THE EDITOR

only 2 exposed cases of lipomas of the corpus callosum (an incidence of 0.03%).

We completely agree with the view expressed by the authors when they mention that intracranial lipomas can cause epileptic seizures, so a higher prevalence of lipomas should be considered in the epileptic population. On the other hand, anticonvulsant therapy may be necessary in these cases, especially in symptomatic patients.

Finally, we consider that, in addition to diagnosing the cause of death, a forensic pathologist is required to explain the pathophysiological mechanisms of the disease, as well as any possible aetiologies and risk factors involved. This is the philosophy that we attempt to apply during our daily work.

References

- Martinez-Lapiscina EH, Moreno García MP, Bujanda Alegría M. Crisis epiléptica y lipoma del cuerpo calloso: causa o hallazgo. Neurologia. 2010;25:331-7.
- Lucena J, Barrero E, Salguero M, Rico A, Blanco M, Marín R, et al. Lipoma del cuerpo calloso con crisis convulsiva

- que ocasiona broncoaspiración alimentaria mortal. Cuad Med Forense. 2004;37:59–63. Available from: http://scielo.isciii.es/pdf/cmf/n37/atlas.pdf.
- Gómez-Gosálvez FA, Menor-Serrano F, Téllez de Meneses-Lorenzo M, Aleu Pérez-Gramunt M, et al. Lipomas intracraneales en pediatría: Estudio retrospectivo de 20 pacientes. Rev Neurol. 2003:37:515–21.
- Alzoum MA, Alorainy IA, Husain MA, Ruhaimi KA. Multiples pericallosal lipomas in two siblings with frontonasal dysplasia. Am J Neuroradiol. 2002;23:730—1.
- Flores-Barragan JM, Del Real-Francia MA, Gallardo-Alcañiz MJ. Lipoma del cuerpo calloso. Rev Neurol. 2008;47:380.

J.S. Lucena Romero*, M. Santos Rodríguez, A. Rico García, R. Marín Andrés, M.R. Blanco Rodríguez

Servicio de Patología Forense, Instituto de Medicina Legal, Sevilla, Spain

*Corresponding author.

E-mail address: joaquin.lucena@gmail.com
(J.S. Lucena Romero).

doi:10.1016/j.nrleng.2010.09.003

Reply to the letter to the editor by Lucena Romero et al. on the article "Epileptic seizure and lipoma of corpus callosum: Cause or incidental finding":

Respuesta a la carta al editor de Lucena Romero et al en relación con el artículo «Crisis epiléptica y lipoma del cuerpo calloso: causa o hallazgo»

Dear Sir,

We wish to thank Dr. Lucena et al. for their interest in the review "Epileptic seizures and lipoma of the corpus callosum: Cause or finding", in which they have contributed their experience with intracranial lipomas. We would also like to clarify some of the comments made.

The incidence reported by the authors (0.03%) is similar to that reported by other authors in autopsy cases.¹

The authors describe two clinical cases with discovery of lipoma of the corpus callosum in the midline. The first case² describes a patient who died due to bronchoaspiration after an episode of generalised tonic-clonic epileptic seizure. The clinical history mentioned that the patient had suffered two previous episodes of epileptic seizures, which led to an aetiological study being conducted. This pointed to the existence of an intracranial

lipoma ("brain fat"), which was confirmed during the autopsy by the finding of two lipomas located in the genu of the corpus callosum. Intracranial lipomas can be the cause of epileptic seizures. The prevalence of lipomas in the epileptic population is higher than that among the general population.³ For this reason, the finding of an intracranial lipoma in epileptic patients does not necessarily indicate a causal association, but it should invite us to consider other possible aetiologies. In addition, we should conduct a study to assess whether there is adequate correlation between the location of the mass and the clinical-EEG characteristics of the epileptic seizures, thus allowing us to consider a causal association.³ According to the authors, it was not possible to access the test results (especially the EEG) and no information was provided on the semiology of the epileptic seizures (primarily generalised or focal with secondary generalisation?); consequently, the association between lipomas and epileptic seizures should be taken with particular caution in this case, as it is not possible to ensure that lipomas are a causal factor. The second patient did not have a history of epileptic seizures, although she did suffer headache and psychomotor retardation, as well as the phenotypic traits characteristic of a congenital malformation. As we mentioned before, headache is the symptom most frequently reported in association with lipomas of the corpus callosum in adults4; whereas it is psychomotor retardation in children.⁵ We agree with the authors that, in the second case, the presence of lipoma of the corpus callosum might be in the context of a congenital malformation of the midline.

In conclusion, intracranial lipomas can be regarded as the cause for epileptic seizures as long as there is adequate correlation between the location of the mass and the clinical-EEG characteristics of the epileptic seizures, and if other alternative aetiologies have been excluded.

^{*} Please cite this article as: Martínez-Lapiscina EH, et al. Respuesta a la carta al editor de Lucena Romero et al en relación con el artículo «Crisis epiléptica y lipoma del cuerpo calloso: causa o hallazgo». Neurología. 2011;27:58–59.