

CIRUGÍA ESPAÑOLA

www.elsevier.es/cirugia



Letters to the Editor

Response to "Emphysematous cholecystitis in suspected SARS-CoV-2 infection"^{*}



Respuesta a «Colecistitis enfisematosa en un paciente con sospecha de infección por SARS-CoV-2»

To the Editor,

We have read with special interest the case report and image of the patient described by Bernabeu García et al.¹, which provided details about a case of emphysematous cholecystitis with suspected SARS-CoV-2 infection. We have recently treated a similar clinical situation.

To provide a brief description, we present the case of an 87-year-old patient with a pacemaker due to atrial fibrillation and hypertensive heart disease, treated with acenocoumarol, digoxin and antihypertensives. He reported one week of general malaise, difficulty breathing and abdominal pain, mainly focused in the right hypochondrium. He denied having had fever, nausea or vomiting.

In the emergency room, blood work was done, which showed: creatinine 3.18 mg/dL, bilirubin 3.03 mg/dL, LDH 288 U/L, ferritin 474 ng/mL, p-dimer 3.45 mg/L, as well as leukocytosis 29.6 \times 109/L (92% neutrophilia) and C-reactive protein 455 mg/dL.

Given the pandemic situation in which we find ourselves, the first diagnostic suspicion that was established was respiratory failure in the context of decompensated heart failure, with possible superinfection by SARS-CoV-2 virus. However, PCR determination from nasopharyngeal and oropharyngeal swab smears was negative.

We decided to complement the study with a chest X-ray, which showed hilar congestion and a small left pulmonary effusion (Fig. 1). Thoracoabdominal scan revealed peribronchial thickening and some bibasilar laminar atelectasis, as well as a gallbladder with significant parietal emphysema, pericholecystic fluid, and rarefaction of the adjacent fat suggestive of emphysematous cholecystitis (Fig. 2). Although in our patient, unlike the case of Bernabeu García et al.¹, surgical treatment was posed in addition to antibiotic coverage, the outcome was just as fatal.

Analyzing recent studies, such as the national survey on the treatment of cholelithiasis,² an annual risk of 1%–3% was estimated for complications related to cholelithiasis due to the suspension of elective surgeries in the present pandemic situation. Many of these complications will lead to cholecystitis requiring urgent treatment. Our patient also seems to highlight the fact that there are more evolved cases,^{3,4} perhaps for fear of in-hospital infection or delay in the consultation of symptoms or hospital access. But what also impresses us, subjectively, is the variation in the diagnostic approach in elderly patients with previous cardiorespiratory disease, where the first diagnostic suspicion now falls on SARS-CoV-2 infection if the abdominal

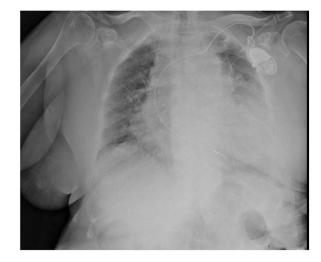

Fig. 1 – Urgent thoracic radiograph showing congestive pulmonary hilum, a small left pulmonary effusion and important cardiomegaly.

^{*} Please cite this article as: Gómez Sánchez J, Ubiña Martínez JA, Expósito Sequera F. Respuesta a «Colecistitis enfisematosa en un paciente con sospecha de infección por SARS-CoV-2». Cir Esp. 2021;99:167–168.

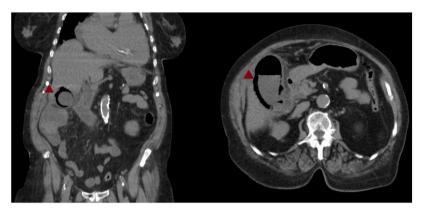

Fig. 2 – Coronal and transversal thoracoabdominal scans with evidence of emphysematous cholecystitis, rarefaction of the adjacent fat, and significant wall emphysema.

symptoms are not very evident. Although we have not currently found studies or data that specifically support this perception, it would be interesting analyze as it may be another factor that increases the delay in surgical treatment, and our being faced with increasingly complex clinical cases.

REFERENCES

- 1. Bernabeu García A, de la Cruz Verdun J, Suñol Sala X. Colecistitis enfisematosa en sospecha de infección por SARS-CoV-2. Cir Esp. 2020. http://dx.doi.org/10.1016/j.ciresp.2020.07.015.
- Ielpo B, Prieto M, Ortega I, Balibrea JM, Rubio-Pérez I, Juvany M, et al. National survey on the treatment of cholelitiasis in Spain during the initial period of the COVID-19 pandemic. Cir Esp. 2020. http://dx.doi.org/10.1016/j.ciresp.2020.07.001.
- Virosta MG, Ortega I, Ferrero E, Picardo AL. Retraso diagnóstico durante la pandemia por COVID-19, absceso hepático secundario a colecistitis aguda litiásica. Cir Esp. 2020. http://dx.doi.org/10.1016/j.ciresp.2020.04.010.

 Cano-Valderrama O, Morales X, Ferrigni CJ, Martin-Antona E, Turrado V, García A, et al. Reduction in emergency surgery activity during COVID-19 pandemic in three Spanish hospitals. BJS. 2020;107:e239.

Javier Gómez Sánchez*, Juan Alfredo Ubiña Martínez, Fernando Expósito Sequera

Servicio de Cirugía General y del Aparato Digestivo, Hospital de Baza, Baza, Granada, Spain

*Corresponding author. E-mail address: Javiergomezsanchez.jg@gmail.com (J. Gómez Sánchez).

2173-5077/ © 2020 AEC. Published by Elsevier España, S.L.U. All rights reserved.

Response to «National survey on the treatment of acute appendicitis in Spain during the initial period of the COVID-19 pandemic»^{*}



Respuesta a «Encuesta nacional sobre el tratamiento de la apendicitis aguda en España durante la fase inicial de la pandemia por COVID-19»

To the Editor:

We have read with interest the article by Prieto et al.¹ about the survey on the treatment of acute appendicitis during the

COVID-19 pandemic, to which we would like to add the experience of our hospital.

Our perception was that urgent surgical disease presented during this period in more advanced phases, which was attributed to the state of confinement and the fear of possible

^{*} Please cite this article as: Giménez Francés C, Ruiz Marín M, López Morales P, Albarracín Marín-Blázquez A. Respuesta a «Encuesta nacional sobre el tratamiento de la apendicitis aguda en España durante la fase inicial de la pandemia por COVID-19». Cir Esp. 2021;99:168–169.